

SURGEON GENERAL'S OFFICE LIBRARY.

Section ...

No. 254176

RETURN TO NATIONAL LIBRARY OF MEDICINE BEFORE LAST DATE SHOWN

FEB 03 1983

WV 340 S628c 1923

51630810R

NLM 05270028 2

NATIONAL LIBRARY OF MEDICINE

THE CATARRHAL AND SUPPURATIVE DISEASES

OF

THE ACCESSORY SINUSES OF THE NOSE

Вч

ROSS HALL SKILLERN, M.D.

Professor of Laryngology Medico-Chirurgical College, Post-Graduate School of Medicine, University of Pennsylvania; Late Lieutenant-Colonel, M.C.U.S.A.; Fellow of American Laryngological Association; Fellow of the American College of Surgeons;

Fellow of the American Laryngological, Rhinological and Otological Society; Fellow of the American Acadamy of

Ophthalmology and Oto-Laryngology; Fellow

of the College of Physicians,

Philadelphia; etc., etc.

300 ILLUSTRATIONS

FOURTH EDITION, THOROUGHLY REVISED AND ENLARGED



J. B. LIPPINCOTT COMPANY

FII)

56286

COPYRIGHT, 1916, By J. B. LIPPINCOTT COMPANY COPYRIGHT, 1920, By J. B. LIPPINCOTT COMPANY COPYRIGHT, 1923, By J. B. LIPPINCOTT COMPANY

Electrotyped and Printed by J. B. Lippincott Company The Washington Square Press, Philadelphia, U.S.A.

> OCT 25, 1923 © C1 A 7 5 9 5 6 5



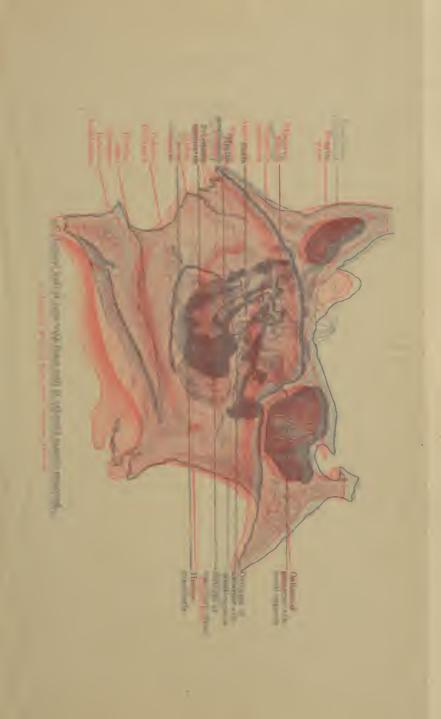

WV 340 \$6286

F./, 3 6 2 6 ... 3 COPYRIGHT, 1913, By J. B. LIPPINCOTT COMPANY

COPYRIGHT, 1913, By J. B. LIPPINCOTT COMPANY COPYRIGHT, 1916, By J. B. LIPPINCOTT COMPANY COPYRIGHT, 1920, By J. B. LIPPINCOTT COMPANY COPYRIGHT, 1923, By J. B. LIPPINCOTT COMPANY

Electrotyped and Printed by J. B. Lippincott Company The Washington Square Press, Philadelphia, U. S. A.

OCT 25 1923 Pm.

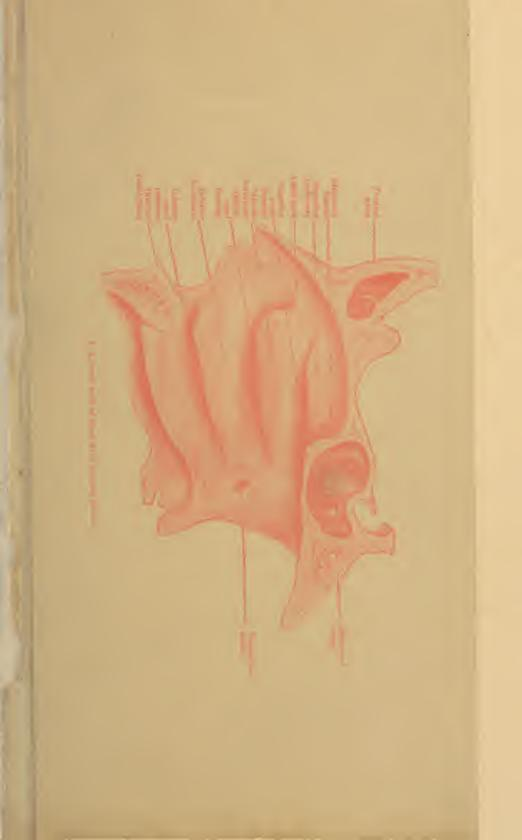

C, Lateral wall of nose with inner wall of ethmoid capsule removed.





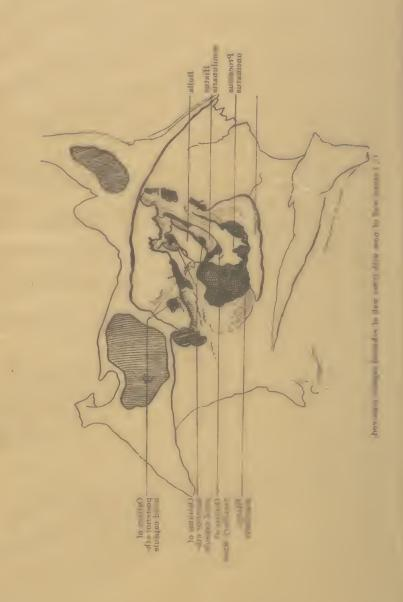

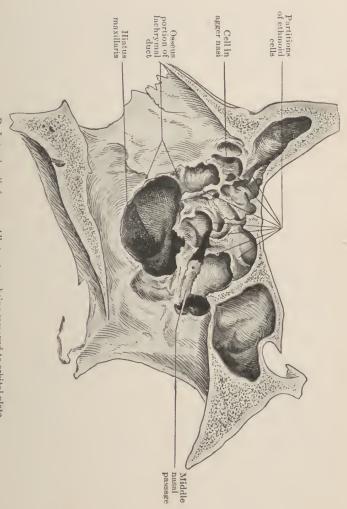

D. Lateral wall of nose. All structures being removed to orbital plate.



PREFACE TO FOURTH EDITION

The study of the Accessory Sinuses has ceased to be regarded as a specialty within a specialty but has now become definitely recognized as an integral part of rhinology. It has not been long since the term laryngology embraced everything pertaining to the upper air passages and a Laryngologist was a specialist who treated affections of the nose, throat and appendages. The term Rhinologist then came to designate one who specialized in diseases of the nose and now Sinuology and Sinuologist are recognized entities in the vocabulary of medicine. In revising the previous edition, as nothing revolutionary in sinuology had occurred, the thought was to improve the new edition more by a process of refining rather than accretion and with this in mind the description of the methods which have been successful have been augmented while the procedures which have proven impractical and matter which had become obsolete have been deleted. Certain illustrations have been treated likewise, notably certain instruments while the Denker method on the maxillary sinus is depicted in steps instead of the previous single illustration. Additions have been made to many important sections which represent the latest ideas and opinions of mainly American investigators; in short it has been our endeavor to make this edition the collaboration and digest of more important studies on sinuology up to the present writing.



PREFACE TO THIRD EDITION

Since the appearance of the second edition of this work some three years ago, the medical world of Europe has been so convulsed by the great conflict of nations that little which did not pertain to war surgery (at least as far as our subject was concerned) found a place of publication. Even before the United States entered the struggle the effects of the war were felt to such an extent in our country as to discourage scientific research in medicine by the very tenseness of the times, and after the die was cast, the medical profession as a whole devoted itself to the successful furtherance and eventual termination of the war. During this period but little was thought of or accomplished in this country except to improve the general condition of the recruit, in order to fit him for the physical and mental hardships incident to combat service, while behind the lines of battle it was the surgical reconstruction of the human parts torn by shot and shell. Much was learned through both these activities. While in the service, the author was particularly interested in the influence of diseased sinuses on the general system, especially the amount or degree of incapacity produced in the individual and later, while with the American Expeditionary Forces, with the injuries and wounds of the sinuses themselves. These, as far as they are of interest in civil life, have been incorporated in the new edition as well as additions of new treatments and surgical procedures which have proven of sufficient merit.



PREFACE TO SECOND EDITION

It is with no small sense of gratification, when one compiles a work, to note that his colleagues have placed their approval upon his efforts. This treatise was printed to supply a work on the sinuses of the nose in the English language, but it was not anticipated that the first edition would so speedily become exhausted. In the interim, however, much has intervened, many corrections had to be made and not a little new matter to become incorporated. The greater part of the changes consist of amplification, of which the most important are the following:

The treatment of sinus disease in children; the use of the naso-pharyngoscope in diagnosis of obscure conditions in the posterior ethmoid and sphenoid region; the diagnostic needle puncture of the maxillary sinus more fully explained, with possible dangers and how to avoid them; Canfield's operation on the maxillary sinus compared with the preturbinal method, with instructions for and illustrations of both the immediate and ultimate effects of operations on the sinuses; a compilation of the American mortalities following the Killian operation on the frontal sinus; complete revision of the chapter on the sphenoid sinus, with description and illustrations of Halle's new operation; a chapter on combined empyema or multiple sinusitis, etc. In addition to this, the entire work has undergone a systematic revision. Certain statements which seemed obscure have been rearranged and amplified with especial reference to their clarity.

Considerable attention has been given to that phase of the treatment which deals with the judgment of the attending surgeon as to what procedures shall be followed under different circumstances, such as the proper moment to operate and what form of operation is indicated. This is especially discussed in connection with the maxillary and frontal sinuses.

The after-treatment of sinuses upon which an operation has been performed, a subject which has hitherto been almost neglected, is also thoroughly discussed, with measures to meet any untoward complication that may arise.

I am especially indebted to my friend and classmate, George

Morrison Coates, M.D., for his thorough review and correction of the initial work, as well as for his many wise suggestions for the betterment of this edition.

In conclusion, I wish to express my appreciation for the friendly manner in which the work has been received by my colleagues, and especially to those reviewers who in their kindness have possibly permitted their friendship to prejudice their better judgment (Am. Jour. Med. Sciences, Interstate Med. Jour., Central. für Laryngologie).

PREFACE

DURING courses of teaching the treatment of accessory sinus diseases very frequently students have made inquiry regarding the proper handbook to aid their studies in this direction.

In the German language Hajek and Zarnico would instantly rise to the minds of the well-equipped teacher as admirable works, both from the viewpoint of scientific accuracy and that of practical application.

In the French language Luc, and Sieur and Jacob, have contributed works of decided merit.

In the English language Logan Turner has displayed a commendable spirit of research and has collected much valuable information of a general character, but it cannot be claimed that his work is adaptable as a general text book.

Several excellent works of American and English authors, embracing the Nose, Throat and Ear as a whole, have appeared, but their general scope has not permitted the consideration in minute detail of nasal accessory sinus disease.

To set forth in the English language a thorough and exclusive treatment of this subject has been the inspiration of this work. It will be noted that repetitions occur in several places. These have been intentional, not only to thoroughly impress these parts on the mind of the student, but to obviate the necessity of continually referring to other portions.

Extensive references have been made and every effort has been exerted to give credit where it belongs, nevertheless errors of omission and commission must necessarily have crept into a book of this description. I trust that my American colleagues will apprise me of any such that may come under their notice. In collaboration of this work I have been ably assisted by Messrs. E. F. and Ludwig Faber, Erwin Faber making the anatomical illustrations and Ludwig Faber the operations. Several of the rarer anomalies have been drawn from specimens prepared by Dr. M. H. Cryer and kindly loaned to me for this purpose. I am also greatly indebted to George F. Martin, M.A., for his painstaking and thorough revision and in many instances correction of the manuscript.



CONTENTS

PART I.

GENERAL CONSIDERATIONS.

	AGE
Examination of the Nose for Sinus Disease	1
Anatomy of the Lateral Wall of the Nose	3
Basic Structure of the Lateral Nasal Wall	4
Anatomy of the Nose in Frontal Section	13
Topographical Anatomy of the Hiatus Semilunaris	17
Mucosa of the Lateral Nasal Wall	21
The Development of the Accessory Sinuses (Post-Embryonic)	22
RATIONALE OF THE PHYSIOLOGICAL DEVELOPMENT OF THE ACCESSORY SINUSES	24
Physiology of the Accessory Sinuses	25
Rôle of the Sinuses During Respiration.	26
Normal Mechanism of Drainage	26
Bacteriology of the Accessory Sinuses	28
Conclusions	34
General Ætiology	34
Through Direct Invasion of the Healthy Sinus by Pathogenic Bacteria	35
Through Extension of Inflammation from Neighboring Parts	39
Tuberculosis, Syphilis, Neoplasms, and Latent Empyema	39
Through the Blood- and Lymph-channels	41
Through Traumatism	41
Through Foreign Bodies	41
Through Contamination by the Pus from an Overlying Sinus. Sinusitis and	
Sinuitide	43
CAUSE OF CHRONICITY	43
Interference with Normal Drainage	44
Especial Virulence of the Infecting Micro-organism	44
Inflammatory Changes in the Mucous Membrane of the Sinus	44
Recurrence of the Attacks	44
Continuation of the Irritation	45
The Consistency of the Secretion	45
The Individual Susceptibility of the Patient	45
Secretion Flowing in from Another Sinus	45
Statistics	46
PATHOLOGICAL CHANGES IN THE MUCOUS MEMBRANE OF THE SIMUSES	47
The Microscopic Appearance of the Mucous Membrane in Acute Conditions	48
Hyperplastic Type.	49
Differential Diagnosis.	50
Ulcerative Type	50
Unusual Pathological Complications or Sequelæ of Chronic Inflammation:	00
New Formation and Ulceration of Bone, Caries, and Necrosis	50
New Bone Formation	50
Ulceration of the Bone	51
Caries and Necrosis	51
	OI

CONTENTS.



DILATATION OF SINUS WALL BY INTERNAL PRESSURE OF SECRETION (MUCOCELE,	
PYOCELE AND LATENT EMPYEMA)	51
Mucocele	5.
METAMORPHOSIS OF THE SECRETION INTO A CHEESY MASS (VERKASUNG)	
Cholesteatoma Formation	53
Calcareous Formation	
CARCINOMA	
RELATIVE IMPORTANCE OF THE SECRETION IN CHRONIC EMPYEMA	
LATENT EMPYEMA	54
SYMPTOMS OF SINUS INFLAMMATION.	54
Localized Headache	54
Cause	55
Lack of Constancy.	55 55
Character	56 56
	57
Periodicity	
Variations in Intensity	57
Localization	57
Tenderness over the Sinuses	59
Purulent Secretion in the Nose	60
Cacosmia	62
Changes in the Nasal Mucosa Depending upon Sinus Discase	62
THE RELATION OF POLYP FORMATION TO NASAL SUPPURATION	63
Solitary Choanal Polyps	66
Other Changes in the Nasal Mucosa Depending upon Sinus Disease	67
Erysipelas	67
Changes in the Mucosa of the Upper Respiratory Tract	68
The Nasopharynx and Pharynx	68
Pharyngitis Sicca	68
Pharyngitis Lateralis	68
Laryngeal Affections	68
Pharyngeal Affections	70
Remote Local Symptoms	70
Dizziness and Vertigo	70
Psychical and Intellectual Disturbances	71
GENERAL SYMPTOMS	72
Rheumatism and Rheumatic Pains.	72
Fever	72
Circulatory Disturbances	72
Nervous Disturbances	73
Sexual Apparatus	73
Diagnosis:	10
First Series	73
Second Series	
DIAGNOSIS BY MEANS OF (1) TRANSILLUMINATION, (2) RÖNTGEN RAY, (3) SUCTION,	
AND (4) TUNING-FORK:	-
Transillumination	78
Maxillary Sinus	78
Frontal Sinus	80
Ethmoid Cells	80
The Röntgen Ray	81
Frontal Sinus	82
Anterior Ethmoid Cells	83
Maxillary Sinus	83
Posterior Ethmoid and Sphenoid	84

CO	NT	EN	TS.
----	----	----	-----

CONTENTS.	xiii
Bier's Hyperæmia as Applied to the Nasal Sinuses	84
The Tuning-fork	85
TREATMENT	86
Acute	86
Negative Pressure	88
General Treatment	89
Local Treatment	89
Chronic Inflammation	90
Vaccine Therapy	91
Complications	91
Relation to the Orbital Cavity	92
Relation to the Optic Nerve	92
Relation to the Brain	92
Vessels and Nerves	93
Causes of Complications	
Auatomical	93
Pathological	94
Manner of Occurrence	94
By Continuity—Dehiscence	94
By Contiguity	94
Mechanical Pressure	96
Pathological Conditions	96
Orbital Complications	97
Disturbances in Circulation	97
Intoxication	97
Purulent Inflammation	97
Orbital Symptoms	98
Those Caused by Inflammation	98
Those Caused by Pressure (Mechanical)	99
Those Caused by Toxins	
Cerebral Symptoms	
Empyema of the Accessory Sinuses in Children	
Treatment	105
PART II.	
MAXILLARY SINUS.	
ANATOMY	107
Relative Importance of the Walls	
Congenital Defects or Dehiscences	
The Alveolar Boundary	
The Relation of the Structures Forming the Lateral Wall of the Nose to	109
the Base of the Sinus from Without Inward	111
Normal Position of Ostium	112
Accessory Ostiums	112
ABNORMALITIES AND ANOMALIES OF THE MAXILLARY SINUS	
Anomalous Position of Walls	114
Formation of Partitions in the Maxillary Sinus	117
Relation of the Maxillary Sinus to the Lachrymo-nasal Canal	119
Blood Supply	119
SURGICAL ANATOMY OF THE LATERAL WALL OF NOSE IN REFERENCE TO THE MAXIL-	
LARY SINUS	119
Sounding the Maxillary Ostium	120
ÆTIOLOGY	
Idiopathic	122
Direct Extension from the Nasal Mucosa	100

Infectious Disease	
From the Alveolus	
Through Contamination from Overlying Sinuses	
Foreign Bodies	
Traumatism—Direct and Indirect	
Osteomyelitis, Syphilis, Tuberculosis, and Malignant Tumors	
Chronic or Latent Empyema	130
SEQUELE AND UNUSUAL CONDITIONS FOUND IN THE MAXILLARY SINUS:	3.00
Cysts	
The Mucoid Cyst	
Dentigerous Cysts Caseous Metamorphosis (Verkasung)	
Mucous Polyps Membranous Formation in the Maxillary Sinus	
Stone Formation in the Maxillary Sinus	
Mucocele of Maxillary Sinus	
Cholesteatoma Formation	
DIAGNOSIS	
Closed Empyema of Maxillary Sinus.	
Adjuncts to Diagnosis:	140
Transillumination	1.10
Mechanism of Transillumination	
Actual Cause of Shadow Formation.	
Value as to Reliability	
Röntgen Rav	
Snetion or Negative Pressure	
Symptoms	
Nasal Symptoms	
General Disturbances	
Complications	
Chronic Empyema	
Pain	
Secretion	
Constancy of the Flow of Pus.	
Periodicity of Emptying	
Changes in Consistency	
Nasopharynx and Larynx	
Disturbances in Olfaction	
Nervons Manifestations	
Complications:	
Caries of the Osseous Walls of the Antrum, with Rupture into the Neighboring	
Parts, with Abscess Formation	153
Dilatation of the Antrum	
Empyema Complicated or Caused by Cyst Formation	
Differential Diagnosis	
Prognosis and Indications for Treatment	
When Shall We Operate	156
TREATMENT:	
Technique of Sounding and Catheterizing the Maxillary Sinus	
	167
Technique of Needle Puncture with Lavage	
Conservative Treatment After-treatment	171
After-treatment	
Dahmer's Method	
After-treatment	

Canfield's Operation	185
After-treatment	
After-treatment	
RADICAL OPERATIVE TREATMENT	
Caldwell-Luc Method	190
Technique of the Operation	190
Operation under Local Anæsthesia	194 195
Denker's Method	195
Modification of the Caldwell-Luc Method.	198
Results and Untoward Sequelæ of the Radical Operation	199
Immediate and Ultimate Effects of the Radical Operation on the Maxillary	100
Sinus	200
PART III.	
FRONTAL SINUS.	
Anatomy	201
Thickness of Walls	203
Dehiscence of the Walls	204
Interior of Sinus	
Relation of the Hiatus Semilunaris to the Frontal Sinus	208
Relation of the Frontal Sinus to the Ethmoid Labyrinth	
Bulla Frontalis	
Mucosa of Sinus, Blood Supply	
Sounding the Frontal Sinus.	
Technique of Sounding the Frontal Sinus	
Natural Difficulties Encountered in Sounding the Frontal Sinus	
Pathology	
Acute Catarrhal	
Microscopical	
Acute Purulent	
Microscopical	
Diagnosis	
Symptoms—Acute:	
Tenderness on Pressure and Percussion	223
Secretion	
Locality of Secretion	
Appearances of the Nose	
Internal	
External	
External Appearance of the Sinus	
Disturbances in Olfaction	225
General Disturbances PROGNOSIS	$\frac{226}{226}$
Complications	227
Periostitis and Ostitis	227
Caries and Necrosis.	227
Osteomyelitis	228
Circumscribed	
70 LM	228

	228 229
	229
	230
	230
	233
14-2-14-2-14-2-14-2-14-2-14-2-14-2-14-2	235
	236
	237
	238
	239
•	
	239
21102 0000 p. Car	240
Symptoms	
Location	
Constancy	
Edema of Upper Eyelid	
Secretion	
- Tr	
Disturbances in Olfaction	
Appearance of the Nose	
Rhinoscopy	
Appearances of the Throat	
Dizziness and Vertigo	
Diagnosis	
External Symptoms	
Dilatation of Anterior Wall and Fistula Formation	
Cause of the Fistula Formation	251
Adjuncts to Diagnosis:	
	252
Röntgen Ray	
·	253
Prognosis:	
	255
* 1	255
	256
	256
1	259
	260
TREATMENT	
Resection of the Anterior Portion of the Middle Turbinate	
Resection of the Uncinate Process	
Ingals's Intranasal Operation	
Halle's Intranasal Operation	
Halle's Improved Method	
Thomson's Modification of Good's Method	
Comparative Value of the Intranasal Operation	
Indications for External Radical Operation	
Evolution of the External Operation on Frontal Sinus	278

~	_	 		 	-~
C	()	41	18		S.

CONTENTS.	xvii
Exploratory or Conservative Opening	277
Knapp's Operation	285
Radical or Modified Killian Operation	
Osteoplastic Resection	293
Lothrop's Operation	294
Beck's Method of Osteoplastic Resection	
Watson Williams Osteoplastic Method	
Citelli's Method	
Comparison of Methods	
The Ogston-Luc Operation	
Kuhnt's Method for Obliterating the Sinus	
Killian's Method Untoward Results Following the Killian Radical Operation	
The Ultimate and Permanent Condition of the Operated Frontal Sinus	
The Offimate and Permanent Condition of the Operated Frontal Sinus	302
PART IV.	
ETHMOID LABYRINTH.	
Anatomy	305
Lateral Nasal Aspect	
Lamella of Uncinate Process	
Lamella of the Bulla	308
Lamella of Middle Turbinate	308
Lamella of Superior Turbinate	309
Relation of Anterior Ethmoid Labyrinth to Frontal Sinus	
Anomalies of Ethmoid Labyrinth	313
Blood Supply	
Venous Anastomoses	
Relation of Posterior Ethmoidal Cells to Optic Nerve	
Physiology of the Ethmoid	
ÆTIOLOGY AND PATHOLOGY	
Acute Purulent Inflammation	
Symptoms	
Diagnosis and Prognosis.	
Treatment	
Acute Suppurative Ethmoiditis	
CHRONIC INFLAMMATION OF THE ETHMOID LABYRINTH	328
Etiology	
Pathology	328
Microscopic Examination	329
Symptoms	
Diagnosis	331
Treatment	
Sluder's Method	
CHRONIC SUPPURATIVE INFLAMMATION (EMPYEMA)	
Ætiology Pathology	335 336
Symptoms	
Secretion	
Olfaetory Disturbances	337
Rhinoscopic Examination	338
Diagnosis	338
Transillumination	339
Differential Diagnosis	340
CLOSED-IN OR LATENT EMPYEMA	340

CONTENTS.

CHROMIC HYPERPLASTIC INFLAMMATION WITH SUPPURATION	344
Complications	345
Orbital: Acute and Chronic Rupture into the Bulbar Cavity	346
Illimitation of the satelli familia and the satelli familia	348
CCI COL WILL INDICATE COMPANY THE COMPANY	348
Prognosis	348
Conservative Treatment	349
	350
	350
Mosher's Method of Complete Exenteration of the Ethmoid Capsule	353
	353
Sluder's Method	354
Hajek's Method for Removing Posterior Ethmoid Cells	355
Slight Complications Sometimes Following Intranasal Operation	355
Emphysema of the Upper Eyelids on Blowing the Nose	
EXTERNAL OPERATION	
Method of Guisez	
	360
	360
Diagnostic Indications	361
Ultimate Results from Operative Procedures	
PART V.	
SPHENOID SINUS.	
Anatomy	369
Peculiar Anomalies and Formations	
Mucosa of Sphenoid	377
ACUTE INFLAMMATION:	
Ætiology	378
Pathology	379
Microscopic Histo-pathology	
Symptoms	379
Diagnosis	379
Treatment	380
CHRONIC INFLAMMATION:	
Ætiology	
Pathology	380
Microscopic Histo-pathology	
Symptoms	
Headache	
Mental Symptoms	
Secretion	384
Ocular Symptoms	385
Objective Symptoms	386
Diagnosis	387
Mucocele	390
Sounding the Sphenoid Sinus	390
Technique of Sounding	391
Grayson's Operation	393
Differential Diagnosis	394
Empyema of a Sphenoid-ethmoidal Cell	397
Empyema of the Posterior Half of a Double Maxillary Sinus	397

CONTENTS.	xix
Prognosis	397
Complications	398
Thrombosis of Cavernous Sinus	400
Symptoms	401
Ophthalmic Manifestations	401
Treatment	
Technique of Catheterization and Irrigation	403
Technique of Enlarging the Normal Ostium	
Indications for the Radical Operation	406
Radical Operation of Sphenoid	408
After-treatment	412
Halle's Operation	413
Ultimate Condition of the Operated Sinus	413
Maxillary Route	414
Jansen's Method	414
PART VI.	

COMBINED EMPYEMA OR MULTIPLE SINUSITIS. PANSINUSITIS. Pansinusitis 421

* 40.5

CONTENTS



ILLUSTRATIONS

FIG.		AGE
	Lateral wall of nose showing relation of pendulous portion to intercranial	1
2.	Direction and extent of light rays in examination of the anterior portion of	
	the nares	1
	Killian's nasal speculum	2
	Lateral wall of nose with mucosa intact	3
	Ethmoid, superior maxilla, and palate bone	4
6.	Scheme showing articulation of inferior turbinate	5
	(a, b) Right inferior turbinate	5
8.	Superior maxilla lachrymal, inferior turbinate, and palate bone in normal	
	position	6
9.	Ethmoid, superior maxilla, and palate bone in normal position	7
10.	Lateral wall of nose with a portion of middle and inferior turbinates removed	8
11.	Lateral wall of nose showing processus uncinatus and pars membranacea	9
	Lateral wall of nose showing accessory ostium	10
13.	Ethmoid, superior maxilla, and palate bone in normal position	11
	Relation of ethmoid capsule to surrounding structures	13
	Cross section behind uncinate process	14
	Diagrammatic illustration of the ethmoid capsule	14
17.	Section through ethmoid capsule posterior to the hiatus semilunaris	15
	Frontal, ethmoidal, and superior maxilla disarticulated	15
	Frontal, lachrymal, ethmoidal, and superior maxillary, in normal position	16
	Lateral wall of the nose with ethmoid labyrinth opened	18
	Relation of sinuses and hiatus semilunaris to lateral wall of the nose	18
	Transverse section through the middle of the uncinate process and bulla	19
	24. Schematic illustration of the two formations of the hiatus semilunaris	20
	Direct connection between the frontal and maxillary sinuses	20
	Lateral wall of the nose with anterior half of the middle turbinate removed	21
	Section through head of fectus at birth	22
	29. Superior maxilla of fœtus at birth	23
	. Specimen from a child, eight years, eight months, and one day old	24
	Distribution of the three branches of the trigeminus nerve	56
	Schematic illustration of pain areas due to sinus disease	58
	Method of holding the lamp against the inferior wall of the frontal sinus	
	for transilluminating	79
33.	Relation of the optic nerves to the posterior ethmoid cells	91
	Relations of frontal, sphenoidal and ethnoidal sinuses to the brain	91
	The veins of the orbital, ethmoidal and sphenoidal regions from above downward	92
	37. Showing extent and shape of maxillary sinus in the superior maxillary	104
	Various structures entering into the base of the maxillary sinus	104
	Section through anterior portion of the antrum looking forward	105
	Section through the anterior third of the antrum	
	Nasal packing forceps	
	Relation of the roots of the teeth to the floor of the maxillary sinus	
		111
	Thick cancellated bone between the apex of the tooth root and the sinus floor	
	Roots of teeth projecting into the maxillary sinus cavity	
	* * * * * * * * * * * * * * * * * * * *	

xxi

ILLUSTRATIONS.

46. Lateral view of tooth root projecting into the maxillary sinus	111
47. View of maxillary sinus from without	111
48. Ostium divided by ridge of mucous membrane	111
49. Showing situation of accessory ostium in relation to that of the normal ostium	112
50. Several accessory ostiums	112
51. Excessive overdevelopment of maxillary sinuses on left with formation of orbital	
fossa	112
52. Excessive development of sinus due to over-reabsorption of cancellous tissue	110
53. Marked asymmetry of maxillary sinuses	
54. Reabsorption of bone into the hard palate	114
55. Underdevelopment of maxillary sinuses with compact alveolar processes	114
56. Narrowing of the antrum due to sinking in of the anterior wall	
57. Narrowing of the antrum due to bulging outward of lateral nasal wall	
58. Sinking out of lateral nasal wall	
59. Complete septum dividing antrum into an anterior and posterior compartment	
60. Ostiums of a double maxillary sinus	118
61. Maxillary ethmoid eell at posterior superior angle of antrum	120
61a. Relation of the lachrymal duet to the maxillary sinus	120
62. Unusually large bulla ethmoidalis	120
	120
64. Cross section through both maxillary sinuses	131
65. Large glandular mucoid cyst almost filling antrum of left side	
66. Dentigerous or true bone cyst of an antrum on right side	
67. (a, b, c, d) Section through a tooth and root eysts	
68. Position and bending of sound necessary in attempting to sound the maxillary	20.,
sinus	166
69. Position of needle when introduced in relation to inferior turbinate, maxillary	100
sinus and nasal septum	100
sinus and nasai septum. 69a. Lichtwitz needle for puncture of the maxillary sinus	100
70. Position of needle in puncture of the maxillary antrum	108
71. Position of the hands in introducing the Lichtwitz needle into the right maxil-	
lary sinus	170
72. Antral trocar with cannula	170
73. Fletcher's needle for puncture of the maxillary sinus	
74. Guarded Hartmann borer	
75. Enlarging the opening in the Cowper operation through the alveolar process	179
76. Prothese for closing opening in the alveolus after the Cowper operation	
77. Wilhelmski's antral trocar	
78. Wagener's antrum punch	
79. Freeman's syringe	182
80. Privat's subperiosteal syringe for local anæsthesia	183
81. Dalmer's method. First step	
82. Dahmer's method. Second step	
83. Dahmer's method. Third step	
84. Right-angle knife	
85. Dahmer's method. Fourth step	
86. Dahmer's method. Fifth step	
87. Dahmer's method. Sixth step	
88. Dahmer's method. Seventh step	
88a. Initial incision along lateral wall of pyriform opening	185
88a. Initial incision along lateral wall of pyriform opening	185
886 Submucous resection of linerior turbinate. Anterior view	185

88c. Showing how antrum is exposed fully to view. Side view	
89. The pre-turbinal method. First step	
90. The pre-turbinal method. Second step	
91. The pre-turbinal method. Third step	
91a. Anterior crest of bony wall exposed	
92. Pre-turbinal method. Fourth step	
93. Pre-turbinal method. Fifth step	
94. Pre-turbinal method. Sixth step	
95. Size of opening into antrum at conclusion of operation	189
96. Hajek's retractor for holding up the lip in the external operation on the maxil-	
lary sinns	
97. The mouth in position for the Caldwell-Luc operation on the maxillary sinus	190
98. Ineision made through soft parts and periosteum elevated, exposing underlying	
bone of the anterior wall	
99. Anterior wall removed	
100. Mucosa of maxillary sinus removed	
101. The bony wall separating the sinus from the nose removed	
102. The mucosa is ineised and the flap turned into the antrum	
103. Caldwell-Luc operation completed	
104. Denker operation complete	
104a. Denker operation. Incision through mucosa and periosteum	
104b. Denker operation. After elevation of mueosa	
104d. Denker operation. Superior cut	
104f. Denker operation. Removing	
104g. Denker operation. Bony ridge	
104h. Denker operation. Removing portion of nasal wall	100
104i. Denker operation. Probe in nose showing mucosa	100
104j. Denker operation. After mucosa has been resected	106
105. Completed Denker and Caldwell-Lue operations on skull	100
106. Hajek-Claus bone foreeps	100
107. Lateral view of a medium-sized frontal sinus.	201
108. Diagrammatic representation of the form and extent of the frontal sinus	201
109. Extreme lateral extension of the frontal sinus into the malar hone	202
110. Extreme superior extension of the right frontal sinus	202
111. Extension of frontal sinus posteriorly into lesser wings of sphenoid	202
112. Right and left frontal sinuses of the same size and conformation	203
113. Asymmetry of frontal sinuses	203
114. Absence of left frontal sinus	203
115. Irregularity of frontal sinuses	203
116. Extreme lateral extension of frontal sinus	205
117. Frontal sinus sending projections high up into the frontal bone	205
118. Left frontal sinus opened from above	206
119. Direct communication of the frontal sinus with an anterior ethmoid cell	207
120. Formation of ductus nasofrontalis	207
121. Lateral wall of nose with marked nasofrontal duct	208
122. Lateral view of a medium-sized frontal sinus	209
123. Lateral wall of nose with anterior portion of middle turbinate removed	210
124. Frontal bone and ethmoid capsule disarticulated	210
125. Frontal bone and ethinoid eapsule in place	211

ILLUSTRATIONS.

125a. Prolongation of frontal sinus into crista galli		
126. Sound bent for frontal sinus		213
127. Sounding the frontal sinus after removal of the anterior portion of t	he middle	
turbinate		214
128. Measuring the distance the sound has penetrated against the sid	de of the	
patient's nose		015
patient's nose		210
129. Anterior ethmoid eell situated beneath the uncinate process		
130. Extension of entire ethmoidal labyrinth		216
131. Lateral wall of nose with middle turbinate removed		
132. External table of skull removed, showing the canals of Breschet		229
133. Thompson's nasal scissors		233
134. Severing the middle turbinate at its anterior attachment to the lat-	eral nasal	
wall		234
135. Infracting the middle turbinate with a blunt elevator		234
136. Position of snare in removing the anterior portion of the middle turk	inata	23.1
137. Hartmann's cutting forceps	mate	201
138. Cannula for irrigation of the frontal sinus		040
100. De 't' and le le 't' t' t' t' and a telescons		240
139. Position of the hands in irrigating the frontal sinus		249
140. Venous anastomoses of the nose and orbit (eolored)		258
141. Enormous mueocele of the frontal sinus		
142. Burrell's nasal shave		
143. Removing the uncinate process with the nasal shave		268
144. Using Lange's forceps to enlarge the nasofrontal passages		268
145. Operation completed		270
146. Ingals's operation		
147. Ingals's gold tube for intranasal insertion into the frontal sinus		
148. Halle's operation		
148a. Halle's operation completed		
149. Halle's method. A. Preliminary incision. B. Flap turned back. C		414
149. Hatte's method. A. Fremminary incision. B. Flap turned back. C	. Opening	
sinus with pear-shaped breve. D. Floor of sinus removed.	s. Cutting	
interior of sinus. F. Flap replaced		
150. Rasp in place for enlarging the frontal ostium		
150a. Sullivan's frontal sinus rasps		
150b. Incision for exploratory opening of frontal sinus		280
150c. Incision through periosteum and opening in frontal sinus		280
151. Line and extent of incision in the Killian operation on the frontal si	nus	282
152. Two periosteal incisions		
153. Killian's V-shaped ehisel		
154. Illustrating grooves made in the ascending process of the superior	movillory	200
and below lachrymal bone in order to resect this portion		004
155. Killian operation completed		284
155. Killian Operation completed	• • • • • • • • •	284
156. Knapp's incision		
157. First step		
158. Seeond step		287
159. Third step		288
160. Fourth step		288
161. Alexander's hollow chisel		289
162. Bone-eutting forceps for removing the anterior wall of the frontal s	sinus	289
163. Fifth step		200
164. Sixth step		200
165. Seventh step	• • • • • • • • •	290

166. Eighth step	290
zon zamen beep and an	291
168. Tenth step	291
	292
The state of the s	292
	294
- I - I - I - I - I - I - I - I - I - I	294
	294
170c. Lothrop's operation, probe passed through sinus emerging from nose	294
	294
1, our and a production, deposit of separation	
171. Beck's method of osteoplastic resection of the frontal sinus	296
172 Schematic reproduction of the construction of the ethmoid capsule	
173. Small bulla ethmoidalis	
174. Unusually large ethmoidalis	307
175. Formation of ductus nasofrontalis	308
176. Cross section through the ethmoid close to the cribiform plate	309
177. Entire ethmoid capsule is composed of three cells	310
178. Extension of entire ethmoidal labyrinth	310
179. Ethmoid labyrinth opened from the orbit	311
180. Another labyrinth opened from the orbit	311
181. Diagrammatic representation of infundibular cells	312
182. Section through ethmoid labyrinth	312
183. Frontal sinus and hiatus semilunaris forming a straight passage	313
184. Frontal bulla formed by the upward and forward displacement of the lamella	
of bulla ethmoidalis onto the posterior wall of the frontal sinus	314
185. Anomalous situation of the uncinate process	314
186. Anterior ethmoid cell situated beneath the uncinate process	315
187. Frontal bulla formed by encroaching of an infundibular cell into the frontal	0.7.5
sinus	315
	316
	316
190. Formation of a frontal bulla through the upward extension of the lamella of	0.17
the uncinate process	311
191. Backward displacement of the ethmoidal bulla with the formation of a pre-	017
ethmoidal recess	317
192. Lamella of middle turbinate displaced forward	318
193. Showing reduced size of ethmoid labyrinth in the absence of the frontal and	910
and sphenoidal sinuses	318
galli	210
galli	918
195. Fronto- or orbito-ethmoid cell	321
196. Anomalously situated ethinoid cert	321
optic nerve	202
optic nerve	323
198. Normal relation of optic nerves to sphenoid sinus and posterior ethmoid cells 199. Direction of air currents through the nose	205
200. Lange's frontal sinus and ethmoid punch	220
200. Lange's frontal sinus and ethmoid punch	224
200a. Sluder's method, knife incision	224
200b. Sluder's method, removal of turbinate with share	
ZUL Bahenger's elimon knives	994

ILLUSTRATIONS.

202. Exenterating ethmoid capsule en masse with the Ballenger right-angle knife	
203. Cell in middle turbinate filled with pus	342
204. Middle turbinate and superior lying eells filled with pus	342
205. Bulla filled with pus	342
206. Marked exophthalmos due to rupture of an ethmoidal empyema through the	
lamina papyraeea into the orbit	
207. Hajek's instruments for removing the ethmoid cells	350
208. Opening the ethmoidal bulla with Hajek's hook	351
208a. Removal of the bulla with the Grünwald conchotome	
209. Mosher's operation. A. First step: eurette in place. B. Third step: middle	001
turbinate borne through. C. Fourth step: curetting away processus unci-	
nateus. D. Ethmoid cells removed with eurette underneath middle turbi-	0.50
nate. E. Middle turbinate being removed with seissors. F. Completed	
210. Seizing and twisting the middle turbinate from its anterior attachment	
210a. Sluder's method, superior knife ineision	
210b. Sluder's method, inferior knife incision	
211. The hook behind the posterior portion of the middle turbinate in position for	
severing the turbinate from its attachment	
211c. Sluder's method, removing turbinate with snare	355
211d. Sluder's method, removing debris with foreeps	355
212. The ethmoid hook in position for reducing the superior turbinate to fragments	354
213. Finishing the stroke	
214. Removing the fragments and shreds	
215. Position and length of ineision for external radical exenteration of the anterior	
and posterior ethmoid cells	
216. Periosteum retraeted and bone bared	357
217. Point of election for opening the ethmoid labyrinth	250
218. The operation completed	350
219. Sphenoid bone and ethmoid eapsule disarticulated	360
220. Sphenoid bone and ethmoid capsule in position	370
221. Section through both sphenoid sinuses	270
222. Sphenoid sinus enlarged anteriorly.	071
223. Section behind the uneinate processes.	
224. Position of sphenoidal ostium.	372
225 Varied conformations of superior walls of the sphenoid sinus	
226. Entire sphenoid sinus surrounded by cancellated bone tissue	
227. Relation of internal earotid arteries to posterior sphenoidal wall	
228. Reabsorption of sphenoid sinus into the lesser wings of sphenoid bone	
229. Reabsorption into palatine fossa	376
230. Reabsorption into pterygoid process	
231. Spheno-ethmoidal eell formation	
232. Sounding the sphenoid sinus	392
233. Jaeob's method of sounding and eatheterizing the sphenoid sinus	
233a. Grayson's operation	393
234. Position of the hands of patient and surgeon in irrigating the sphenoid sinus	402
235. Faraei's bone-cutting forceps for enlarging the sphenoidal ostium	404
236. Enlarging the natural ostium of the sphenoid sinus without removal of middle	
or superior turbinate	405
237. Severing the middle turbinate in the centre prior to the removal of the poste-	
rior half	405
238. Radical intranasal operation on sphenoid	408

ILLUSTRATIONS.	xxvii
239. Radical intranasal operation on sphenoid	408
240. Radical intranasal operation on sphenoid	
241. Radical intranasal operation on sphenoid	
242. Radical intranasal operation on sphenoid	411
243. Evulsor for sphenoid	
244. Hajek's modified sphenoid forceps	
245. Radical intranasal operation on sphenoid	414
246. Relation of an unusually large sphenoid sinus to the maxillary antrum	415
247. Relation of a small sphenoid sinus to the maxillary antrum	415
COLORED PLATES.	
A. Lateral wall of nose with mucosa intact. B. Lateral wall of nose with mucosa removed. C. Lateral wall of nose with inner wall of ethmoid cap sule removed. D. Lateral wall of nose. All structures being removed to orbital plate	-
1. A. Blood supply of lateral nasal wall. B. Nerve supply of lateral nasal wall	. 22
2. A. Normal mucosa of ethmoid. B. Acute inflammation. C. Chronic inflam	-
mation	50
2a. Large polyp extending into pharynx. Uvula retracted	66
2b. View through the nasophrayngoscope of the sphenoidal region	76
3. Transillumination of maxillary sinus. Right side normal. Left side diseased.	
4. Röntgen ray photograph showing position of sphenoid sinuses	
5. Röntgen ray photograph showing lateral position of sphenoid sinus	. 84



THE ACCESSORY SINUSES OF THE NOSE

PART I.

GENERAL CONSIDERATIONS.

EXAMINATION OF THE NOSE FOR SINUS DISEASE.

The nose may be likened unto a square box opened behind by a large aperture in the posterior wall but practically closed in front except for a small opening at the inferior margin. This anterior opening is not really in the nose itself but rather in a triangular addition which closes it in from the front. (Fig. 1.)

It will be noted that every structure of importance as far as the sinuses are concerned lies behind the line a-b. Therefore, the

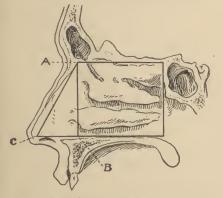

Fig. 1.—Lateral wall of nose showing relation of pendulous portion to intereranial.

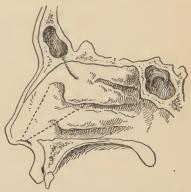

Fig. 2.—Direction and extent of light rays in examination of the anterior portion of the nares.

triangular portion a-b, b-c, c-a, corresponding to the external nose must be eliminated when studying the accessory cavities. We must also bear in mind that the rays of light thrown in by the mirror will illuminate but a small portion of the entire area lying posterior to line a-b on account of the narrow aperture (nares) through which they must pass; therefore, it will be necessary to turn the head of the patient in a number of positions before every part can be seen by anterior rhinoscopy. Examination of the nose with the light directed in this position will bring out clearly

1

the anterior end and inferior surface of the middle turbinate. (Fig. 2.)

The relative position of this structure is misleading, as it appears as though the cribriform plate must be but a very short distance above. As a matter of fact, the inferior margin of the middle turbinate corresponds approximately to the half-way line between the cribriform plate and floor of the nose (see Frontispiece). In other words, the distance between the cribriform plate and the inferior margin of the middle turbinate is as far as the distance between the floor of the nose and the inferior margin of the middle turbinate. The middle turbinate usually lies so close to the nasal wall that the uncinate process and bulla ethmoidalis are entirely hidden from view. As it is absolutely necessary to obtain some knowledge of the underlying conditions when a sinus

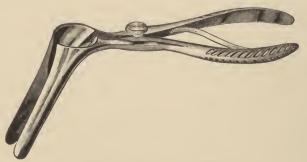

Fig. 3.—Killian's nasal speculum (medium size).

disease is suspected, we must employ some means whereby these parts may be inspected. This is best accomplished by the Killian method of median rhinoscopy.¹ A Killian speculum (Fig. 3) is introduced so that the blades come between the bulla and the middle turbinate. By gently but firmly springing the branches apart, the underlying parts (processus uncinatus, hiatus semilunaris and bulla) are brought into view. If pus is present in any of the sinuses of the first series (those emptying into the hiatus) it will be disclosed by this procedure.

It frequently occurs while performing median rhinoscopy, a sudden snap is heard and the middle turbinate is fractured at its base or juncture with the ethmoid capsule. Absolutely no harm can result from this, and indeed it is rather an advantage, especially if sinus trouble is present, as it allows a much better drainage from the hiatus. Kirstein,² Uffenorde ³ and the author frequently perform this intentionally as a therapeutic measure in acute sinusitis.

^{1.} Killian: Ueber rhinoscopia media. Münch med. Wochenscrift, S. 768, 1896. 2. Kirstein: Rhinoscopia nach Killian. Berl. lary. Ges., Bd. 7, S. 13; Bd. 8, S. 9. 3. Uffenorde; Erkrankungen des Siebbeins, S. 150, 1907, Jena.

The range of vision by anterior rhinoscopy as far as the depth of the nose is concerned can hardly be more than two-thirds of the inferior margin of the middle turbinate, except in atrophic noses, when the anterior wall of the sphenoid and occasionally the ostium may be observed. The long Killian speculum placed with the branches between the middle turbinate and septum gives one a slit-like view in the depths, but for general purposes is unsatisfactory, at least as far as the author is concerned. It is better to rely upon the nasopharyngoscope or posterior rhinoscopy for information regarding the condition of the sinuses of the second series (posterior ethmoid and sphenoid).

ANATOMY OF THE LATERAL WALL OF THE NOSE.

For rhinological purposes this wall may be divided into three portions. 1. The inferior turbinal portion. 2. The middle nasal passage. 3. The ethmoidal portion. (Fig. 4.)

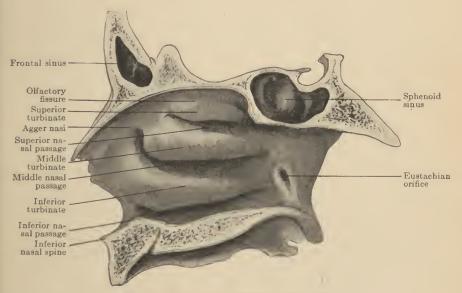

Fig. 4.—Lateral wall of nose with mucosa intact.

1. The inferior turbinal portion extends from the superior insertion of the inferior turbinate in the maxillary bone to the floor of the nose, thereby including the turbinate in its boundaries.

2. The middle nasal passage includes that portion of the lateral nasal wall lying above the inferior turbinate and below the ethmoidal bulla and posterior attachment of the middle turbinate.

It is, therefore, bounded above, anteriorly, by the bulla, above posteriorly by the attachment of the middle turbinate, externally by the uncinate process, hiatus semilunaris and pars membranacea, below by attachment of inferior turbinate, and internally, partially by the middle turbinate and partially by the septum. The ostiums of the sinuses of the first series empty into this passage (Frontispiece).

3. The ethmoidal portion of the lateral wall of the nose includes all of those structures situated above the inferior margin of the middle turbinate, *i.e.*, bulla ethmoidalis, middle turbinate, ethmoid capsule including superior turbinate (Frontispiece).

BASIC STRUCTURE OF THE LATERAL NASAL WALL.

Two structures form the principal component parts: 1. Superior maxillary bone (inferior portion). 2. Ethmoidal capsule (superior portion). (Fig. 5.)

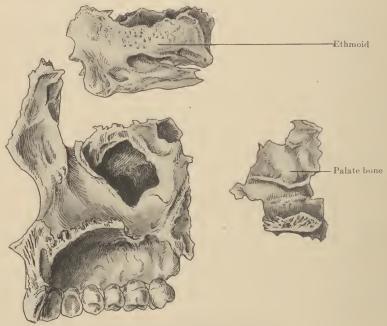

Fig. 5.—Ethmoid, superior maxilla and palate bone.

The entire structure is completed by the addition of the palate and inferior turbinate and lachrymal bones. The internal aspect of the superior maxillary bone or inferior portion presents conspicuously a large opening (hiatus maxillaris) leading into a crater-like cavity which is partially closed in by the overlapping edges of bone (maxillary sinus). In the recent state this sinus is entirely closed in, with the exception of one (rarely more) small ostium, hidden by the lip-like projection of the uncinate process. How, then, is this hiatus maxillaris walled up and what structures enter into the formation of this partition between the maxillary sinus and the nasal cavity?

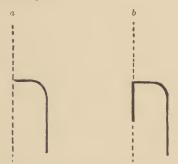

Fig. 6.—Scheme showing articulation of inferior turbinate.

We note that the opening is not round but rather takes on the character of a broad V at its inferior margin (see Fig. 5). This portion is closed in by serving as a place of articulation for the maxillary process of the inferior turbinate in the following manner. The inferior turbinate does not articulate with the lateral nasal wall as a pendulous body (Fig. 6a), but by a comparatively broad base which forms a distinct portion of that wall (Fig. 6b, 7b.)



Fig. 7, a, b.—Right inferior turbinate. a, internal surface. b, external surface showing maxillary process which contributes toward formation of internal antral wall.

This base fits snugly into the **V** shaped edge of the maxillary hiatus and with the latter completely encloses the lower fourth of the maxillary antrum. (Fig. 8.) The wall of bone at the floor of the nose is comparatively thick, gradually becoming thinner until it articulates with the maxillary process. The maxillary process, however, is much thinner, forming the thinnest portion of the lateral wall below the inferior turbinate; therefore,

it is plain to see why this part is chosen as the point of election for exploratory needle puncture of the maxillary sinus.

Here we have the lower fourth of the partition completed, but no more. What structures then enter into the formation of the remaining three quarters? A glance at Fig. 9 and Fig. 10 will at once show how largely the ethmoid enters into formation of the lateral wall of the nose. If one draws a straight line from the floor of the nose to the cribriform plate it will be seen that the ethmoid capsule occupies practically one-half of the entire distance. In spite of this fact, even with the ethmoid in position on the superior maxillary we note that a large portion of the max-

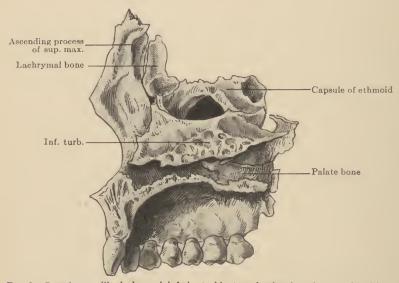

Fig. 8.—Superior maxilla, lachrymal, inferior turbinate and palate bone in normal position.

illaris hiatus remains, only the superior part of the V being completely closed; however, as the middle turbinate more or less screens the underlying structures which enter into the formation of the partition between the nose and antrum, it will be necessary to partially remove this structure in order to intimately study the relations of those parts (Fig. 11).

After the middle turbinate has been removed we immediately note that the orifice leading into the antrum is considerably smaller, being for the most part closed in by a long flat curved strip of bone coming from above and extending downward and backward, practically dividing the space (Frontispiece). The shape of this process of bone is similar to the blade of a scimiter. This

process, however, does not hang free in the cavity, but is held in position by several projections articulating from the adjacent bones. On tracing it to its origin in front we note that it arises from the ethmoidal capsule; therefore, it is a portion of the ethmoid, being known as the uncinate process (processus uncinatus) (Figs. 10, 11).

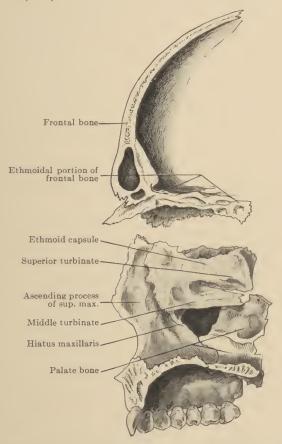

Fig. 9.—Ethmoid, superior maxilla and palate bone in normal position. Frontal in section disarticulated.

Immediately above, the uncinate process covering the superior margin of the maxillary hiatus in a similar manner as the maxillary process of the inferior turbinate covers the inferior, is situated a smooth, hollow, semispherical bony projection, which is the bulla of the ethmoid (bulla ethmoidalis). (Fig. 10.) The entire slit or aperture between the uncinate process and bulla appears to lead into the maxillary sinus, but such is not the case, as it is completely enclosed by thin bone with the exception of a small

hidden ostium at its posterior third. On account of the shape of this channel it is described as the hiatus semilunaris, and is of interest and importance from the fact that all the sinuses of the first series (frontal, anterior ethmoidal, and maxillary) have their ostiums associated with or draining into it.

The orifice between the lateral wall of the nose and the antrum is now greatly reduced in size, the remaining opening having the shape of a fish-hook, but broken up into smaller segments by the various processes of the bone emanating from the uncinate process (Frontispiece).

The communication between the (1) uncinate process and inferior turbinate and the (2) uncinate process and bulla appears to be constant, while that between the (3) uncinate process and palate bone is frequently lacking, due to rudimentary development.

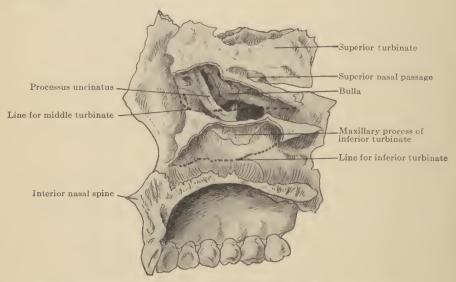

Fig. 10.—Lateral wall of nose with a portion of the middle and inferior turbinates removed.

This still leaves rather a considerable opening even though it is intersected by several bony bridges. In the skeleton this opening is always present, because no more bony tissue enters into the foundation of this wall. In the recent state, however, this defect in the bony structural development is replaced by the mucoperiosteum of both the nose and the maxillary sinus in the following manner: The mucous membrane and periosteum of the nose are so intimately interwoven that it is almost impossible to separate them, consequently they form a continuous covering for the osseous structure beneath. This membrane in the region of the

uncinate process does not dip down into the empty spaces but bridges them over, thereby forming an unbroken wall except in one small space between the posterior third of the uncinate process and bulla, where an aperture is constant (ostium of the maxillary sinus*). Precisely the same condition prevails in the lining membrane of the antrum, and, as a consequence, we have the spaces around the uncinate process covered in by two layers of mucoperiosteum, thereby completing the partition between the nose and the maxillary sinus. This part of the nasal wall is known as the membranous portion (pars membranacea) and is of surgical im-

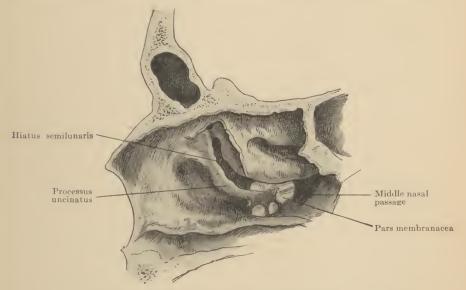

Fig. 11.—Lateral wall of nose showing processus uncinatus and pars membranacea.

portance on account of its being the thinnest and most resilient part of the wall.

The pars membranacea is bounded above by the bulla, behind by the palate bone, below by the insertion of the inferior turbinate and in part by the uncinate process, and thereby enclosing the posterior portion of the uncinate process in its boundaries (Fig. 11). When accessory ostiums are present they are situated between the processes of the uncinate, usually between that body and the inferior turbinate. In this position they are quite accessible to sounding and the introduction of a catheter, as they lie at or below the inferior margin of the middle turbinate (Fig. 12).

^{*}In making this statement accessory ostiums are not considered.

These portions of membrane which lie between the projections of the uncinate process are known as nasal fontanelles and when the continuity of the membrane is broken, form accessory ostiums. The structural configuration of the uncinate process is quite inconstant, particularly regarding its prolongations (any or all of them may partially fail), and on this account the fontanelles assume irregular shapes in different individuals. The posterior, or that portion lying behind the end of the uncinate process, appears always to be constant.

The completion of the lateral wall of the nose is accomplished by the addition of the palate and lachrymal bones. The palate bone (Figs. 5 and 8) forms the posterior portion of the lateral

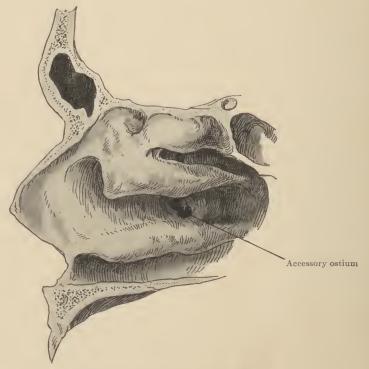

Fig. 12.—Lateral wall of nose showing accessory ostium.

nasal wall as well as the hard palate. It presents crests for the attachment of the inferior and middle turbinates, but is of little importance as far as the accessory sinuses are concerned. The purpose of this bone seems to be that of further strengthening the posterior chambers of the nares.

The lachrymal bone occupies a space between the (Fig. 19) frontal process of the superior maxillary and the lamina papyracea of the ethmoid. This bone is of great surgical importance

^{4.} Onodi: Fontanelle des mittleren Nasenganges. Arch. f. Lary., Bd. 18, S. 488, 1906.

chiefly as a landmark in the operation on the ethmoidal cells by the orbital route, as the posterior ridge corresponds approximately to the anterior boundary of the ethmoidal capsule.

The posterior portion of the lateral nasal wall, that part lying behind the extremities of the middle and inferior turbinates and below the sphenoid sinus, is formed by the articulation of the palate bone with the pterygoid process of the sphenoid (Fig. 13).

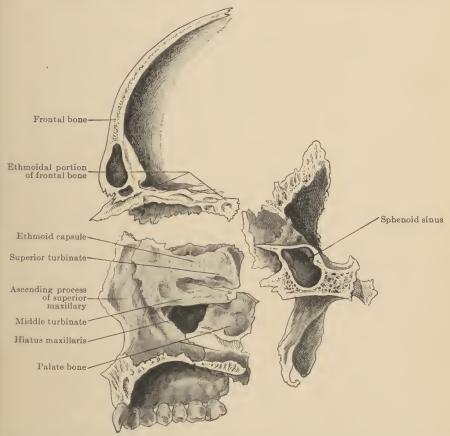

Fig. 13.—Ethmoid, superior maxilla and palate bone in normal position. Frontal and sphenoid in section disarticulated.

The lateral nasal wall as now built up, together with the mucous membrane, represents three nasal passages and three turbinates (inferior, middle and superior).

- 1. The inferior nasal passage is limited above by the insertion of the inferior turbinate and below by the floor of the nose.
- 2. The middle nasal passage lies between the junction of the middle turbinate with the ethmoid capsule and the insertion of

the inferior turbinate and contains the bulla, hiatus and uncinate process. Secretion in this passage indicates disease of the sinuses of the first series.

3. Superior nasal passage: In the strictest sense of the term this is really not a true passage, as it is blind in front, being formed by an indenture practically dividing the ethmoidal capsule in half at its posterior aspect, thus forming two turbinates. Neither the middle nor the superior turbinates are separate bones or true turbinates, but are dependences of the ethmoid capsule. The middle turbinate often takes the form of a semi-solid bone, but the superior is but the internal wall of the ethmoid capsule containing the posterior ethmoid cells.

Frequently in the middle turbinate there exist cells which formerly were supposed to be connected with some pathological process, but the authorities of to-day have disapproved of this theory, demonstrating that they are merely misplaced normal ethmoid cells. Under certain conditions they are subject to disease and dilatation or enlargement in precisely the same manner as any other normal ethmoid cell under similar conditions.

This passage is then but a slit in the ethmoid capsule directly over the insertion of the middle turbinate, being from one-eighth to three-eighths of an inch in height, gradually becoming wider as it approaches the choana. It is approximately three-quarters the length of the middle turbinate, consequently but half that of the middle and inferior nasal passages. The superior nasal passage is of importance, as it contains the ostiums of the sinuses of the posterior ethmoid cells and is so formed that any secretion issuing from these ostiums must find its way over the posterior end of the middle turbinate into the choana.

The olfactory fissure extends from the anterior superior insertion of the middle turbinate to the anterior wall of the sphenoid sinus, embracing the internal wall of the superior turbinate in its boundaries. It is of surgical importance from the fact that its superior boundary is formed by the cribriform plate (lamina cribrosa), and the ostium of the sphenoid sinus is constant in its posterior superior boundary.

It has constantly been the custom to consider the ostium of the sphenoid sinus as belonging to, and emptying into, the superior nasal passage. This is anatomically incorrect, as the examination of several thousand specimens shows that it is the exception rather than the rule to find direct communication between these two structures. This direct communication can only occur when the recessus sphenoethmoidalis is excessively deep and the superior turbinate poorly developed.

It should be borne in mind that the cribriform plate is thinnest at its anterior portion, where it is pierced by the olfactory nerves, but becomes gradually thicker as it extends backward, as it joins the sphenoid it is composed of hard cancellated bone which would require considerable force to injure with the ordinary nasal instruments. The olfactory nerves during their passage through the cribriform plate are enveloped in a prolongation of dura mater, which connects more or less intimately with the nasal mucosa. This anatomic formation favors the ready transmission of infection from the nasal cavities to the meninges.

The supreme turbinate (concha suprema) has been described by various anatomists, but further than for descriptive purposes it is of little importance, being formed by a very shallow furrow in the posterior part of the superior turbinate. (Fig. 4.)

ANATOMY OF THE NOSE IN FRONTAL SECTION.

It will be remembered that the superior maxillary and ethmoid capsule formed the chief structures of the lateral nasal wall. What is now their precise relation to the formation of the nose in coronal section? This question can be more easily explained by taking

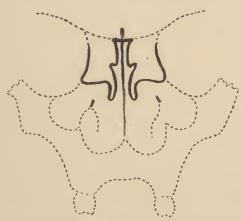

Fig. 14.-Relation of ethmoid capsule to surrounding structures. (After Hajek.)

the accompanying schematic drawing as an illustration (Fig. 14), and comparing it with a specimen taken from life (Fig. 15).

We recall that the structures of the lateral nasal wall lying above the inferior margin of the middle turbinate on the one hand and the uncinate process on the other, belonged to the ethmoid capsule. The boundaries of the entire capsule are emphasized by heavy lines in the schematic drawing. Noting this well it will be observed that the right and left capsules hang down on

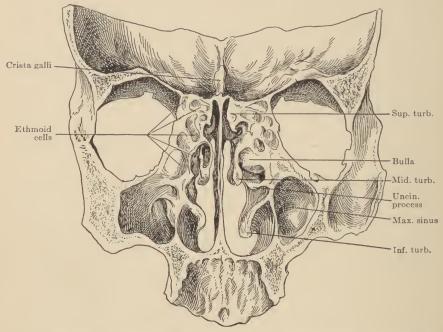

Fig. 15.—Cross section behind uncinate process showing relation of ethmoid capsule to surrounding parts.

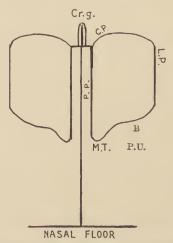

Fig. 16.—Diagrammatic illustration of the ethmoid capsule. Cr. g., crista galli; C. P., cribriform plate; P. P., perpendicular plate; L. P., lamina papyracea; M. T., middle turbinate.

each side of the nasal septum similar to bags, the inner or septal corner projecting downward like a slender process. The entire structure occupies at least half the entire distance between the floor of the

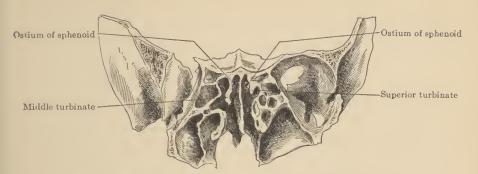

Fig. 17.—Section through ethmoid capsule posterior to the hiatus semilunaris.

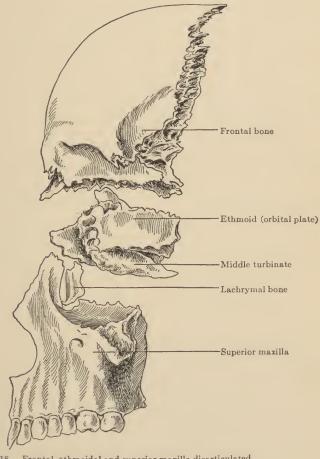

Fig. 18.—Frontal, ethmoidal and superior maxilla disarticulated.

nose and the cribriform plate. On analyzing and comparing this drawing we find that the superior boundary c. p. (Fig. 16) corresponds to the cribriform plate, the projection dividing this plate cr. g., the crista galli, the continuation of this process downward; p. p. corresponds to the perpendicular plate of the ethmoid (nasal septum). The external orbital boundary, l. p., represents the lamina papyracea.

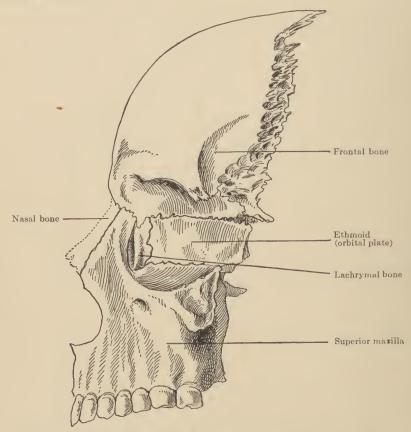

Fig. 19.—Frontal, lachrymal, ethmoidal and superior maxillary, in normal position.

It will be noted that the lamina papyracea does not meet with or touch the lamina cribrosa, being separated by cone-shaped dotted lines. These lines represent the articulation of the frontal bone with the ethmoid and will be fully treated upon in the section on the anatomy of the ethmoid labyrinth. (Fig. 14.)

The inferior boundary (b) corresponds to the bulla and the long and short projections on the inner side, the middle turbinate and superior turbinate respectively. The short heavy line below the bulla (p. u.) represents the posterior extremity of the uncinate

process. When one recalls that this process issued from the anterior portion of the ethmoid capsule in the form of a blade running backward beneath the bulla and having no connection with it, the seeming peculiar position of this line will be apparent. The boundaries of the ethmoid capsule are then the following:

Above by the frontal bone and sphenoid.

The lamina cribrosa has hitherto shared the superior boundary with the frontal in the anatomy of this region. As a matter of fact the roof of the superior anterior ethmoidal cells is formed by the orbital portion of the frontal bone (fovea ethmoidalis), the posterior superior by the sphenoid (lesser wing). The lamina cribrosa leads directly into the olfactory fissure and if a fine wire is passed downward through one of the foramina it will always emerge in the nasal fossa and never into an ethmoidal cell unless dehiscence of the bone is present. This statement is borne out by the examination of hundreds of specimens.

Externally by the lamina papyracea (orbital plate).

Below by the bulla ethmoidalis.

Internally by the inner wall of the middle and superior turbinates.

A cross section further back, behind the end of the uncinate process, shows little change in the configuration of the parts. (Fig. 17.)

We note that the superior turbinate is more conspicuous, the middle turbinate shorter, the bulla and uncinate process absent, but the size and shape of the ethmoid capsule proper remain about the same.

The ethmoid capsule then occupies all that space lying between the inner wall of the orbit and the inner wall of the middle and superior turbinate. Its exact relationship to the orbital wall is shown in Figs. 18, 19.

Topographical Anatomy of the Hiatus Semilunaris.

It has been previously shown that the hiatus semilunaris is a more or less shallow curved duct situated in the middle nasal passage between the processus uncinatus and bulla and in normal cases is always covered by the anterior third of the middle turbinate. (Figs. 20, 21.) The hiatus is not of constant width, but has a larger diameter in the depth than superficially, *i.e.*, on cross section it is pear-shaped. (Fig. 22.) It also gradually becomes wider as it extends downward, as its widest part is in direct relation to the maxillary ostium. From this fact the depth of the

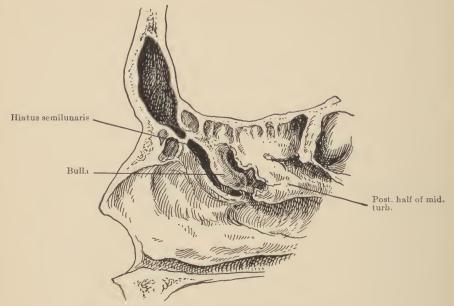

Fig. 20.—Lateral wall of the nose with ethmoid labyrinth opened.

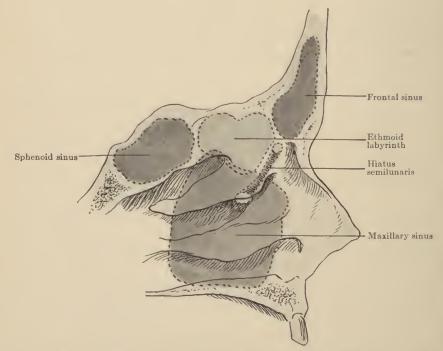

Fig. 21.—Relation of sinuses and hiatus semilunaris to lateral wall of the nose. (Modified after Hajek.)

structure has been termed the infundibulum, while the whole structure, including the depth, the hiatus semilunaris.

This division of the nomenclature has been the source of endless confusion. Heymann and Ritter but recently have attempted to elucidate the entire subject by applying the term infundibulum to that portion of the hiatus which directly communicates with the frontal sinus. Hajek has taken exception to this classification and clings to the old accepted meaning of the term.

The anterior and superior end of the hiatus leads into the frontal sinus in two ways, which Hajek terms the typical and atypical. (Figs. 23 and 24.)

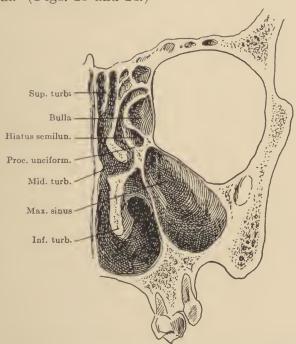

Fig. 22.—Transverse section through the middle of the uncinate process and bulla, showing pear shape of hiatus semilunaris.

1. By direct continuation without the intervention of any hindering structure. (Fig. 23.)

2. By the hiatus ending blind but the continuation of the canal occurring above and immediately to the inside. (Fig. 24.)

The author would be inclined to refer to the latter as the typical, as the vast majority of specimens show this blind ending of the hiatus. Uffenorde has demonstrated two further ways by which the hiatus may end anteriorly, but as they are distinct anomalies they will be referred to later (see Anatomy of ethmoid labyrinth).

^{5.} Heyman & Ritter: Zur Morphologie und Terminologie des mittleren Nasenganges. Zeitschr. f. Laryngologie, Bd. l, S. 1, 1909. 6. Hajek: Die Nebenhöhlen der Nase., S. 39, Note, 1909. 7. Uffenorde (3), S. 4.

The posterior end of the hiatus usually ends in a deep furrow, the maxillary ostium coming in, as it were, from the side and usually at an appreciable distance from the posterior extremity. Much has been said regarding the direct passage of purulent



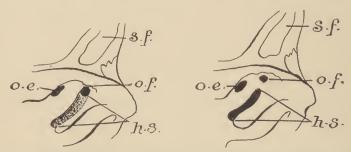

Figs. 23 and 24.—Schematic illustration of the two formations of the hiatus semilunaris. s.f., frontal sinus; o.e., ethmoid ostium; o.f., frontal ostium; h.s., hiatus semilunaris. (After Hajek.)

materials from the frontal sinus into the maxillary. That this can and does occur under certain circumstances must not be denied, but it depends entirely upon the anatomical configuration of the uncinate process. If this structure is broad and obliquely situated

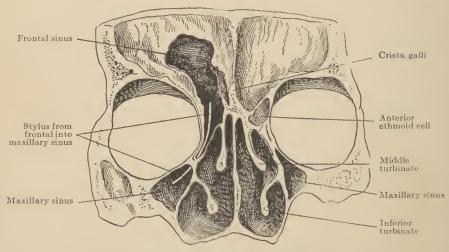

Fig. 25.—Direct connection between the frontal and maxillary sinuses through an abnormally deep hiatus semilunaris.

so that it forms a trough with the lateral wall, the maxillary ostium being at the end of this passage, naturally any fluid coming from above must be directed along the line of least resistance and find its way to this ostium. The size of the ostium also exerts no little influence in allowing the passage of liquids. (Fig. 25.) The ostiums of the anterior ethmoid cells are variously situated. One, however, is practically constant, being situated directly between the bulla and attachment of the middle turbinate. (Fig. 26.) The length of the hiatus is variable, depending upon the configuration of the parts in the frontal region.

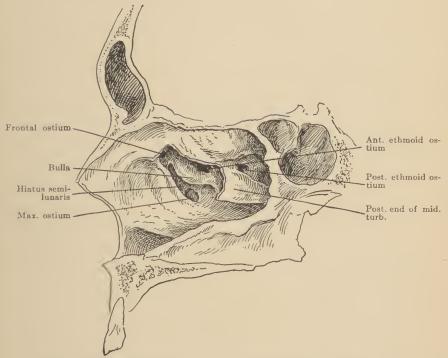

Fig. 26.—Lateral wall of the nose with anterior half of the middle turbinate removed.

MUCOSA OF THE LATERAL NASAL WALL.

The mucous covering of the ethmoidal capsule and inferior turbinate is continuous and similar in appearance, but presents different characteristics. Over the inferior turbinate it is tough and may be several mm. thick, owing to the presence of numerous muciparous glands, swell bodies and connective tissue, while that portion that covers the ethmoid capsule and middle turbinate is tender and quite thin. The blood supply is derived from the sphenopalatine branch of the internal maxillary artery and the anterior and posterior ethmoidal arteries. (Plate 1a.) The spheno-palatine artery supplies the floor of the sphenoid sinus. The ethmoidal arteries supply the ethmoid capsule and the anterior portion of the lateral nasal wall.

THE DEVELOPMENT OF THE ACCESSORY SINUSES (POST-EMBRYONIC).*

Maxillary Sinus.—In the new-born the antrum is present, although in miniature proportions, occupying a space internally to and not below the orbit.8 (Fig. 27.) Its actual shape and size devoid of membrane are approximately those of a small bean. (Figs. 28, 29.) In the recent state, however, the lining membrane is very thick in proportion to the size of the cavity, almost filling its lumen and giving it a slit-like appearance. The floor is relatively high, as it barely reaches the attachment of the inferior turbinate.

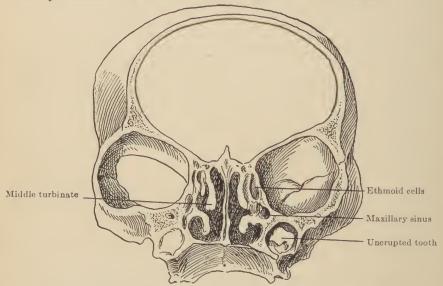

Fig. 27.—Section through head of fœtus at birth, showing relation of maxillary sinus to orbit and alveolus, also development of ethmoid.

It would appear that the sinus lies in closer relation to the orbit than to the nose. Such is not the case. Even in the nine-month embryo a needle can be passed through the inferior nasal passage into the sinus if the point be sufficiently elevated. The alveolus occupies the same relation inferiorly as does the orbit superiorly.

The subsequent growth of the antrum occurs through the downward development of the alveolar process, and lateral infra-orbital absorption of cancellous bone through the walls of the cavity, and does not assume its permanent shape until after the eruption of the permanent teeth, with complete development of the upper jaw. It, therefore, reaches its full size between the fifteenth and eighteenth years.

^{*}For an exhaustive treatise on this subject see Onodi: Die Nebenhöhlen der Nase beim Kinde. Wurzburg, 1911. In this work the successive stages of sinus development from the six and a half months' fœtus to adult life are depicted in 102 plates. 8. Reschreiter: Zur Morphologie des Sinus Maxillaris. Stuttgart, 1878.



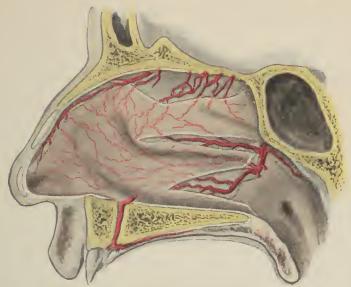

A, Blood supply of lateral nasal wall. Spheno-palatine artery posteriorly. Anterior nasal and ethmoidal arteries above. (After Sobotta.)



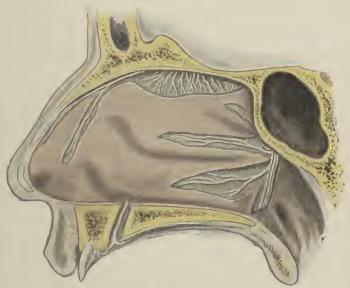

B, Nerve supply of lateral nasal wall. (After Sobotta.)



Frontal Sinus.—This cavity is not present in the newly born, but makes its appearance in the orbital plate between the end of the first and beginning of the third year,⁹ and up to the sixth or seventh year reaches only the size of a pea.¹⁰ It does not commence by direct reabsorption of the frontal bone, but by an upward expansion of an air passage from the anterior ethmoidal labyrinth, which gradually forces its way into the diploë of the squamous portion of this bone. At the end of the seventh to ninth years this sinus may be recognized as a distinct separate cavity above the root of the nose internal to the supra-orbital ridge. (Fig. 28.)



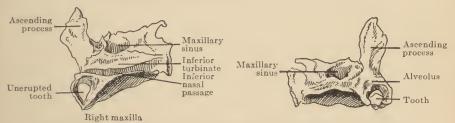

Figs. 28 and 29.—Superior maxilla of fœtus at birth, showing size of maxillary sinus.

Ethmoid Labyrinth.—These cells are also present at birth (Fig. 27), being hollowed out in the fœtus at the third embryonal month and develop simultaneously with the frontal sinus. The latter is but an offshoot from the ethmoid, which forces its way into the diploë of the nasal portion of the frontal boue. Curran has shown that all of the cells are present at birth as well as those which afterward go to form the sphenoid and ethmoid. He dissected fœtuses from three and one-half months until birth and was able to form a continuous picture, thereby drawing reliable conclusions. In fourteen heads about the same number of cells were present that are found in the adult (nine to fourteen).

Sphenoid.—At birth this structure is but a faint depression in the cancellated tissue of the body of the sphenoid. It begins to develop about the fourth month, and is fully formed about the sixteenth year.

Coffin of says it is a distinct cavity at the end of the first year. While this may be true in certain instances, it is usually not well marked until the second year, when reabsorption of the body of the sphenoid bone commences, and by the time the sixth year is reached

^{9.} Coffin: The Development of Acc. Sin. of Nose. Am. Jr. of Med. Sciences, Feb., 1905.
10. Steiner: Ueber d. Entwick. d. Stirnhöhle. Langenbeck's Arch. f. klin. Chir., Bd. 13, S. 144, 1872. 11. Spiess: Die Untersuchungsmethoden der Nase und ihrer Nebenhöhlen. Heymann's Handbuch, S. 238, 1900. 12. Curran: The Ethmoid Cells at Birth and their Development during Fetal Life. Boston Med. and Surg. Journ., vol. 59, p. 565, 1908.

the sinus cavity has extended well posteriorly towards the sella turcica.¹³ (Fig. 29a.)

RATIONALE OF THE PHYSIOLOGICAL DEVELOPMENT OF THE ACCESSORY SINUSES.

Many theories have from time to time been advanced to explain this process. Among others the following appear to be the more feasible: 1. Reabsorption of the bone due to variations in air pressure, particularly that of expiration.

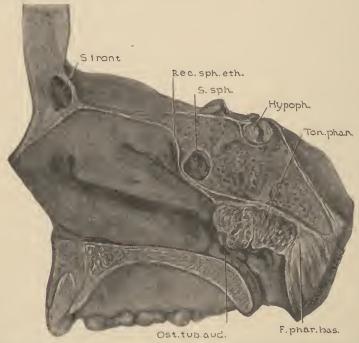

Fig. 29a.—Specimen from a child, eight years, eight months and one day old. Sagittal section cut 1 mmto the right of median line. Pneumatization of the sphenoid bone is less extensive than is usually found at this age. S. front., sinus frontalis; Rec. sph. eth., recessus sphenoidalis; S. sph., sinus sphenoidalis; Hupoph., hypophysis; Ton. phar., tonsilla pharyngea; F. phar. bas., fascia pharyngobasilaris; Ost. tub. aud., ostium pharyngeum tubæ auditivæ.—(Davis's "Nasal Accessory Sinuses in Man.")

Coffin of appears to have been the first one to advance this theory when he stated that the development of the sinuses may be due to expansion under pneumatic pressure causing resorption of the cancellous tissue, as this development manifests itself at the age at which children begin blowing the nose. Frees, apparently independent of Coffin, comes to the same conclusion, basing his assertion on the following reasons:

- 1. The principal growth of the sinuses occurs after respiration sets in.
- 2. According to the law of nature, organs which cease to functionate, atrophy.
- 3. The sinuses show similarity to the other cavities which are influenced by air pressure (alveoli of lungs).

^{13.} W. B. Davis: Development and Anatomy of the Nasal Accessory in Man (Fig. 27). Saunders, Philadelphia, 1914. 14. Frers: Studien über die postembryonale Entwickelung der Nebenhöhlen der Nase. Vehr. d. Vereins. deutscher Laryn., S. 191, 1909.

4. The constant presence of changing pressure in the sinuses. (Inspiration negative, expiration positive.)15

5. The direction of the inspiratory and expiratory streams in relation to the

anatomical formation of the nose.

Both Coffin and Frers refer to the fact that the sinuses are poorly developed in children with adenoids; they consider this due to the lack of normal air pressure in the nose during expiration.

Killian 16 does not agree with Frers in any of his points, and says the secondary enlargement of the sinuses must result from some deeper lying phylogenetic influence.

PHYSIOLOGY OF THE ACCESSORY SINUSES.

Numerous theories have been advanced regarding the precise function of these cavities, and even at the present moment many authorities will hold almost directly opposite views as to their significance. The theories which have been advanced from time to time and have the most semblance of probability are:

1. Remains of certain rudimentary structures which in lower animals serve as important adjuncts to the sense of olfaction. 17

Certain of the lower animals possess an exceedingly keen sense of smell. This has been shown to be due to accessory olfactory ridges (Reichwulste) situated in the frontal, sphenoid, and maxillary sinuses.17 The ethmoid labyrinth cannot enter into the question, as it is found only in man and the anthropoid apes.

2. An adjunct to olfactory function by evenly distributing the inspired air in the olfactory region.

This theory was advanced by Braune and Clasen.18 Paulson (1882) and Hartz 19 do not accept this theory, stating that those animals which do not possess any power of olfaction often have the large sinuses. Preyer (1884) also combats this theory with the argument that small children and the lower apes have practically no sinuses, yet possess the keenest sense of smell.

3. To lighten the bones of the skull in order that proper balance may be maintained—Vesalino (1542), Schneider (1655), Bartholimus (1658), Highmore (1861), Muller (1840).*

Braune and Clasen 18 object to this theory, on the ground, if the sinuses were filled with spongy bone, the total weight would be raised only one per cent. Schwalbe (1887) answers this argument by stating that the head is so evenly balanced that this slight increase would tend to interfere with the proper equipoise. Zarnico (p. 82) rejects the theory as unsound, by pointing out that children have no sinuses but still are perfectly able to balance their heads.

Braune and Clasen 18 have computed the loss of weight which the skull would undergo by substituting air cavities for solid bone and found that the total weight loss was one per cent. Schwalbe (1887) claims, however, that this small loss of weight

of the Nose and Throat, p. 165.

^{15.} Neumayer: Ueber den Luftwechsel in den Nebenhöhlen. Mon. f. Ohrenhk., S. 504, 1901. 16. Killian: Discussion zu Frers (14). 17. Ingersoll: The Function of the Accessory Cavities of the Nose. Ann. Otol., Rhin. & Laryng., p. 757, 1906. 18. Braune & Clasen: Die Nebenhöhlen der Menschlichen Nase in ihre Bedeutung für den Mechanismus des Riechens. Zeit. f. Anat., Bd. 2, S. 1, 1877. 19. Hartz: Physiology of Nose and Sinuses. Laryngoscope, p. 958, 1909.

*For the complete literature of the ancients and older writers see J. Wright's History

considerably influences the poise and counterpoise of the head, as it was entirely limited to the anterior portion (mostly in the bones of the face).

4. Imparting resonance to the voice—Speigel (1645), Voltini (1888).

This was at first disapproved, but later authorities are becoming more and more inclined to accept this as one of the definite functions of the sinuses. Howell^{19a} states that the Maori of New Zealand possess peculiarly dead voices which researches show is due to an under-development of the accessory sinuses.

5. Secreting mucus for the purpose of keeping the nasal chambers moist—Haller (1763), Bidder (1845).

This theory has now largely fallen into abeyance since it was shown that the mucous membrane lining of the sinuses is practically devoid of glandular tissue so that sufficient mucus for this purpose cannot possibly be secreted, moreover, the unfavorable situations of the ostia (except the frontal) for the outflow of the secretion precludes the possibility of their having this function. (Luschka, 1867.)

6. Adjunct to respiration. Moistening the inspired air.

Rôle of the Sinuses During Respiration.

Schaeffer^{19b} rejects these theories and states that until further information is obtained the function of these cavities must remain more or less obscure.

The extensive experiments of Braune and Clasen¹⁸ have definitely shown that a certain amount of air change takes place in the sinuses during respiration. The volumetric changes are not in ratio to the amount of inspired air passing through the nasal chambers, but depend more upon the degree of one inspiration, thus, for example, in the maxillary sinus during ordinary respiration the air change is relatively small, while in forced inspiration, particularly as the alæ of the nose are more or less sucked in, the rarefaction of the air in this sinus will equal that in the nasal passages. Polyps, polypoid hypertrophies and swellings around the ostia naturally exert considerable influence on this physiological exchange of air.²⁰

INTRA-NASAL AIR PRESSURE DURING INSPIRATION AND EXPIRATION.

NORMAL MECHANISM OF DRAINAGE.21

Under normal conditions the accessory sinuses of the nose are capable of self drainage for the following reasons:

1. The lining mucous membrane is composed of ciliated epi-

¹⁹a. Howell: Voice Production from the Standpoint of the Laryngologist. Ann. of Otol., Rhin. and Laryn., p. 643, September, 1917. 19b. Schaeffer: The Nose and Olfactory Organ, p. 350. Blackiston's, 1920. 20. Eckley: On the Accessory Sinuses. Chicago Med. Recorder, vol. 26, p. 245, 1904. 21. Yankhauser: The Drainage Mechanism of the Normal Accessory Sinuses. Laryngoscope, p. 518, 1908.

thelium, the motion wave of the cilia being always directed toward the ostium of the sinus.

2. At every position of the body certain of the ostia are at the lowest portion of the sinus, thus in standing or sitting the ostium of the frontal sinus is low, on lying down the maxillary sinus.

This accounts for the dissimilarity of the subjective symptoms often noted in affections of individual sinuses; thus a frequent symptom of chronic frontal sinusitis is neuralgia over the orbital region regularly appearing at a certain time in the morning, continuing several hours, then ceasing as suddenly as it appeared. The explanation of this phenomenon is as follows: During the night while the patient is in the recumbent position the frontal ostium lies in an unfavorable position to allow the continually forming secretion to escape, therefore, it accumulates in situ. In the morning, when the erect position is assumed, the mucous membrane around the ostium is more or less swollen and congested from the irritation of the secretion as well as the equalization of blood pressure, consequently stagnation and engorgement result in the sinus. As soon as actual pressure occurs, neuralgia appears and continues until the ostium, either through pressure of the secretion or amelioration of the congestion, becomes sufficiently patulous to allow the partial or full escape of the secretion. Drainage is thus established with instant cessation of the neuralgia. The size of the sinus, profuseness of secretion and virulence of the infection can exercise great influence on the severity or duration of the neuralgic attack.

The maxillary sinus under the same circumstances may exhibit totally different characteristics. Thus, a patient presents himself on a morning for examination with the classical symptoms of maxillary sinusitis except no secretion is seen by rhinoscopy; however, the history of a profuse discharge in the nasopharynx is obtained. This must usually be drawn backward and expectorated. The explanation of this peculiarity lies in the drainage mechanism. During the day the sinus secretes an amount which fills the cavity, and, as the ostium is situated at the superior portion, the secretion only escapes drop by drop, while the patient is in the upright position. As the patient lies on the sound side during the night, the ostium lies in the most favorable situation for drainage, and this, together with the action of the cilia, in a greater or lesser period of time depending upon the consistency of the secretion, enables the sinus to rid itself of its pathological contents, frequently by a system of siphonage, especially if the secretion be viscid. On awakening in the morning, this mass, being free in the nasal passages, is either blown or hawked out *en masse*, and at the examination, a few hours later, no trace of secretion is to be found in the nose, as in the meantime the mucous membrane of the antrum has not had the opportunity to secrete a sufficient amount to fill and overflow.

The drainage of the sphenoid is similar to that of the antrum, but on a much smaller scale. The drainage mechanism of the ethmoid cells may be either the simplest or the most complicated of the accessory cavities of the nose,—the simplest when the ostium is situated in the lowest portion of the cell and empties directly into one of the nasal passages; the most complicated when one cell empties into another and into a third or fourth and, finally, empties into the nose.

BACTERIOLOGY OF THE ACCESSORY SINUSES.

Before considering this phase of the subject it is necessary to ascertain whether the sinuses under normal circumstances act as a habitat for micro-organisms. It was formerly considered that such was the case, but later investigations have proved this assumption false.²² ²³

Torne ²⁴ demonstrated that the healthy sinuses of cadavers which had not been dead over two hours were without exception sterile, as the following table shows:

Examination of the Maxillary and Frontal Sinuses at Various Times
After Death.

Time of examination after death.	No. of cases.	Bacteriological findings
45 minutes	1	None
50 minutes	1	None
1 hour	5	None
1 hour 10 minutes	3	None
1 hour 15 minutes	4	None
1 hour 30 minutes	2	None
1 hour 45 minutes	2	None
1 hour 50 minutes	2	None
2 hours 20 minutes	1	None
3 hours 5 minutes	1	Bacteria in left maxillary

^{22.} Törne: Das Vorkommen von Bakterien und die Flimmer-bewegung in den Nebenhöhlen der Nase. Central. f. Bakteriologie, etc., Bd. 33, No. 4, 1903. 23. Lewis and Logan Turner: Suppuration in the Accessory Sinuses of the Nose. A Bacteriological and Clinical Research. Edinburgh Mcd. Journ., Nov., 1905. 24. Törne: Die Bakteriellen Verhältnisse der Nebenhöhlen und über ihre Schutzmittel gegen Bakterien. Nord. Mcd. Arkiv., H. 1, No. 2, 1904.

Examination of the Maxillary and Frontal Sinuses at Various Times AFTER DEATH.—Continued

Time of examination after death.	No. of cases.	Bacteriological findings.
4 hours 15 minutes	1	Bacteria in left maxillary
4 hours 30 minutes		Bacteria in right and left frontals
6 hours 20 minutes	1	Bacteria in right maxillary
9 hours 10 minutes	1	Bacteria in right and left maxillary
25 hours	1	Bacteria in right and left maxillary and
		frontals.

In consideration of these findings one must naturally infer that bacteria do not find their way into healthy sinuses during life. Such, however, is not the case, as the further experiments of the same author confirm.22

The heads of freshly-slaughtered calves were opened in such a manner that the nasal wall of the maxillary sinus with the ostium was exposed. Small portions of finely-powdered lampblack were strewn over the mucosa of the sinus and results noted by means of a strong reading-glass. The lampblack particles were seen to slowly move toward the ostium (at the speed of 1 cm. per minute) and finally disappear into the nose. This was found to be due to the motion of the ciliated epithelium lining the sinus, as after a short time the motion became more and more feeble and finally ceased altogether.

It has been proved by physiologists that the sinuses are aërated during every nasal respiration. It stands to reason that during these respirations some micro-organisms must find their way into and become lodged upon the mucosa of the sinuses. As soon as this occurs the cilia of the healthy sinus immediately begins its expulsion, as the presence of this minute foreign body stimulates it into great activity.

Törne carried his investigations further by experiments with the normal secretion of the maxillary sinus as to its germicidal action. This was accomplished by opening the antra of cadavers immediately after death under antiseptic precautions and gently scraping the antral mucosa with a dull, spoon-shaped curette, thus obtaining a small portion of mucoid secretion. A freshly-prepared growth of anthrax bacilli was added to this and results noted. After some eighteen experiments it was conclusively proved that if the secretion did not possess strong bactericidal power it was distinctly inhibitory to the further growth of the micro-organisms.

We must then accept that the normal sinuses are protected against the invasion of bacteria in two distinct ways: 1. By the action of the cilia of the mucosa, which continually wave toward the sinus ostium. 2. By the secretion of the glands situated in the mucosa, which possesses a decided inhibitory power to the further growth of the invading germ. Both of these conditions must be overcome before infection of the sinuses can occur.

Suppurative inflammations of the sinuses are the direct result of bacterial invasion, but whether these micro-organisms act primarily directly on the healthy mucous membrane or whether they require that the vitality of the mucous membrane first be lowered by some general systemic disease appears to be more or less of a mooted question.

Both of these theories appear to be tenable. The first seems to have been proven correct by the investigations of Weichselbaum, 25 E. Frankel, 26 and Dmochowsky, 27 who demonstrated the presence of true diphtheritic membrane on the mucous membrane of the maxillary sinus in cases of diphtheria. The second theory is substantiated by the numerous cases occurring after certain infections to which one can assign no definite cause. The findings of E. Frankel and Wertheim 28 of evidences of non-tubercular sinus disease in every third phthisical corpse would also add to the probability of this theory.* E. Frankel also found the diplococcus pneumoniæ as the predominating organism in pus from the sinuses of individuals who had died of influenza. Zarnico 20 lays particular stress on secondary infection occurring in the accessory sinuses, and states that one can readily conceive how a sinus affection may occur even in the course of influenza without being dependent upon the specific organism of the disease (influenza).

The point of infection seems to play an important rôle in this condition, as the bacillus of influenza has long been considered a frequent causative factor from purely a local point of view. This theory of local infection in all cases was generally accepted until Killian 30 conclusively demonstrated that in scarlet fever infection resulted through the blood or lymph-channels. Since that time other observers have confirmed his findings. Since Weichselbaum first began his investigations, in 1888, up to the present time, it seems to have been the general endeavor to associate one particular micro-organism with all sinus suppuration. Thus the pneumococcus of Frankel and the influenza bacillus for a long time held sway: other micro-organisms, as the diplococcus pneumoniæ, were soon added to these, until now practically all those of suppuration have been found and described as causative factors of this disease.

According to Hajek 31 and Zarnico, 29 they appear as follows in their relative frequency to the causation of disease:

^{25.} Weiehselbaum: Ueber seltenere Loealization des pneumonisehen Virus. Wien. klin. Woch., S. 573, 659, 1888. 26. E. Frankel: Beitr. z. Path. u. Ætiol. d. Nasennebenhöhlen-Erkrankungen. Virehow's Areh., Bd. 143, S. 92, 1896. 27. Dmochowski: Beitrag. z. path. Anat. u. Ætiol. d. entz. Proeesses im Antrum Highmori. Areh. f. Laryng., Bd. 3, S. 255, 1895. 28. Wertheim: Tubereulosis. Beitrage z. Path. u. klin. d. Erkrank. d. Nasennebenhöhlen. Arch. f. Lary., Bd. 11, S. 169, 1901. 29. Zarnieo: Die Krank. der Nase und des Nasenraehens, S. 605, 1910. 30. Killian: Die Erkrankung der Nebenhöhlen bei Scharlach. Zeit. f. Ohrenhk., Bd. 56, S. 189, 1908. 31. Hajek (6), S. 3, 1909.

* This is not substantiated by investigations upon the living. See R. H. Skillern: Exploratory Needle Puneture of the Maxillary Sinus upon One Hundred Tubercular Individuals. Journ. A. M. A., Sept. 21, 1912, Part 2.

Hajek.

- 1. Influenza bacillus.
- 2. Diplococcus pneumoniæ.
- 3. Staphylococcus pyogenes aureus and albus.
- 4. Streptococcus pyogenes.
- 5. Bacterium coli.
- 6. Pseudo-diphtheria bacillus.
- 7. Bacillus pyocyaneus.
- 8. Bacillus Friedländer.
- 9. Meningococcus intracellularis.

Zarnico.

- 1. Diplococcus lanceolatus (pneumo-coccus).
- 2. Staphylococcus and streptococcus.
- 3. Influenza bacillus.
- 4. Pseudo-diphtheria bacillus.
- 5. Friedländer's capsule bacillus.
- 6. Meningococcus intracellularis.
- 7. Bacterium coli.
- 8. Bacillus pyocyaneus.
- 9. Bacillus pyogenes fætidus.

Lewis,³² in a much later investigation, gives the following, but not especially in their order of occurrence: 1. Staphylococci pyogenes, aureus, citreus, and albus. 2. Streptococci. 3. Pneumococci. 4. Micrococcus catarrhalis. 5. Coliform bacilli. 6. Diphtheroid bacilli. 7. Mesenteric group. 8. Dental organisms. 8. Obligate anaërobes. 10. Miscellaneous group. The Bacillus fusiformis of Plaut-Vincent has recently been reported as the cause of ethmoid abscess by Brandt.^{32a}

Babcock ^{32b} in a comprehensive investigation reports the following findings:

ACUTE CASES.

Pneumococcus:
Type not determined 5
Group II 9
Group III 3
Group IV
Streptococcus:
Hæmolytic 3
Non-hæmolytic
Staphylococcus:
Aureus13
Albus
B. Influenza
M. Catarrhalis 2
A. Diphtheroid Bacillus 2
B. Coli Communis 2
B. Fecalis Alkaligenes 3
B. Aureus 1
B. Proteus 3
B. Subtilis 1
No growth 4

^{32.} Lewis: The Micro-organisms Present in Suppuration of the Accessory Sinuses of the Nose. Journ. of Path. and Bacteriol., vol. 16, p. 29, 1911. 32a. F. H. Brandt: Ethmoidal Abscess Caused by the Bacillus fusiformis of Plaut-Vincent. Laryngoscope, p. 1136, 1913. 32b. Babcock: Bacteriological and Clinical Aspects of Infection of the Accessory Sinuses of the Nose. Laryngoscope, p. 527, 1918.

CHRONIC CASES.

Pneumococcus:		
Type not determined 1		
Group II 1		
Group IV 4	Tota	al 6
Streptococcus:		
Hæmolytic		
Non-hæmolytic	Tota	al 19
Staphylococcus:		
Aureus		
Albus20	Tota	al 38
B. Influenza		2
B. Mucosus Capsulatus		ō
A. Diphtheroid Bacillus		
B. Coli Communis		2
B. Fecalis Alkaligenes		3
B. Aureus		3
B. Proteus		1
M. Tetragenus		3
B. Subtilis		1
No growth		1
Pure growth of one organism was as follows:		
ACUTE CASES.		
Pneumococcus		94
Streptococcus Staphylococcus		
1 0		
B. Aureus		
Diphtheroid Bacillus M. Catarrhalis		
M. Catarrians		1
CHRONIC CASES.		
Pneumococcus		3
Streptococcus		4
Staphylococcus		15
B. Mucosus Capsulatus		
Diphtheroid Bacillus		1
M. Tetragenus		

According to the investigations of the author, these micro-organisms do not continue the course of the disease uncontaminated, as it is the exception rather than the rule to obtain pure cultures from the pus secreted by the sinuses in subacute and chronic cases, as the following table will show. Lewis and Logan Turner state that in recent cases virulent organisms are met with twice as often as in cases of chronic suppuration.

The reason that one so rarely obtains pure cultures is that most of the chronic cases are the result of mixed or secondary infection. In this class of cases it is difficult, and often impossible, to definitely state which particular organism has been the primary cause of the suppuration, granted that the infection has been one of purely local origin. Another difficulty lies in the fact that certain organisms grow well on one medium, while others require a different kind; thus to cultivate the influenza bacillus, a culture of agar smeared with fresh blood is necessary. Neither the meningococcus nor the pseudo-diphtheria bacillus will thrive well on this substance, therefore different media are required. As the various inoculations should be made

ليوا	^	_	70			_)—d		ш	1	
Paul	Gill	Gallagher	Schoenthaler	Willett	Kelly	Powell	Ross	Bliss	Freeman	Matlack	Name.
Ethmoid	Sphenoid	Frontal	Ethmoid	Ethmoid	Maxillary	Maxillary	Maxillary	Ethmoidal	Sphenoid	Frontal	Sinus.
Many	20 years		Several	13 years	3 years	1½ years	1 year	Several	2 years	Years	Chronicity.
Discharge	charge Not marked	Profuse dis-	Discharge	Discharge	None	Not marked; odor present	Constant	Constant	Intermittent	Always present, but only marked in a cute exacerbations	Objective Symptoms.
Discharge	Cacosmia, oc- ular		Postnasal discharge, Cacosmia	Discharge	Postnasal dis- charge	Cacosmia and postnasal	Not marked	Constant	Intermittent	Intermittent. Severe in acute exac- erbations	Subjective Symptoms.
Sterilized cotton	Sterilized cotton	Sterile platinum	Postnasal dis- charge, Ca- cosmia	Ethmoid region	Inferior nasal passage	Through canine fossa	Sterilized cotton	Sterilized cotton	Sterilized cotton	Sterilized cotton in frontal	Culture.
Bacillus lactis aërogenes pure culture	Staphylococcus pyogenes aureus pure culture	Streptococcus pyogenes	Staphylococcus pyogenes aureus Staphylococcus pyogenes albus	Bacillus lactis aërogenes (Staphylococcus pyogenes aureus	Staphylococcus pyogenes aureus pure culture	Staphylococcus pyogenes aureus pure culture	Bacillus cercus Staphylococcus pyogenes aurcus Bacterium striatum Bacillus	Micrococcus dissimilis Staphylococcus pyogenes albus Micrococcus	Bacillus alkaliginus Micrococcus lactineus Staphylococcus pyogenes aureus	Staphylococcus pyogenes aureus pure culture	Micro-organisms.
Bacillus lactis aërog- enes		Streptococcus pyo-	Staphylococcus pyo- genes aureus	Bacillus lactis aërog- enes	Staphylococcus pyo- genes aureus	Staphylococcus pyo- genes aureus	Staphylocoecus pyo- genes aureus Bacterium stria- tum	Staphylococcus pyo- genes albus	Staphylococcus pyogenes aureus	Staphylococcus pyo- genes aureus	Predominating Pathological Organism.



with the fresh material, and as the technique is so tedious and varied, one can readily appreciate the difficulties of making accurate observations, much less of obtaining reliable conclusions.

As before mentioned, only in isolated instances were pure cultures obtainable. This fact would raise the following question: If the disease was primarily caused by one specific micro-organism, when and why did secondary infection take place, and what effect has the secondary infection had on the growth and toxicity of the primary or infective germ and subsequently the process of the disease? This seems to be the key-note of the course of sinus affections, and one must revert to the ætiological pathology of the disease in order to elucidate this complex problem.

As influenza (la grippe) is one of the commonest of the infectious diseases which predispose to sinus affections, let us suppose that the patient has recently recovered from an acute attack of this malady. The mucous membrane of the upper respiratory tract is swollen, congested, and lowered in vitality. The swelling interferes with the action of the cilia by mechanical obstruction, and the congestion prevents the glands from properly secreting, thus leaving the mucosa in a condition for favorable micro-organismal invasion.

The invading bacillus of influenza has found suitable soil for growth in one or more of the sinuses, depending upon the virulence of the attacking germ, and causes an acute inflammation, with all its attending phenomena. The sinus mucous membrane being already swollen and ædematous, there is an outpouring of leucocytes and formation of pus, which may or may not drain out, depending upon the position and patulency of the drainage canals (ostia). This attack may end in one of two ways. 1. The drainage mechanism (ciliated epithelium) of the sinus may continually functionate, thus draining off the accumulating secretion, inhibiting secondary infection until the natural opsonins of the body conquer the invading bacillus and result in a cure of the disease; or 2. Either through swelling of the mucous membrane, or unfavorable situations of the ostiums, some interference with the drainage occurs. The accumulating secretions can only find intermittent or insufficient escape; thus partial or complete stagnation results. Through the action of the invading bacillus or its toxins, more or less permanent changes result in the deeper layers of the mucous membrane. At this point the primary infective germ may diminish in virulence and disappear, either through the natural resistance of the individual (opsonins having been formed) or from some loss of substance in the sinus which is necessary for the growth of that particular bacillus. The sinus now offers a suitable soil for secondary infection, which immediately occurs; the secondary infective organism overpowers the already enfeebled initial micro-organism, re-attacking the tissue and causing the disease to become chronic. This same phenomenon is observed in sinus disease following an acute coryza by substituting the coryza for the influenza and the ordinary microorganisms of suppuration for the influenza bacillus.

It would be of decided advantage, so far as treatment is concerned, if one could draw reliable conclusions from the clinical appearances as to the particular species of the infecting microorganism present. Unfortunately, this is not the ease, for, as E. Frankel ²⁶ has pointed out, the clinical picture depends less upon the particular species of the organism causing the disease than upon its virulence, the resisting powers of the tissues, and the presence of other forms of bacteria. Peculiar symptoms, however, may be indicative of a certain strain, thus, when fœtid crust and scale formation seem to be predominant, the Bacillus mucosus cap-

sulatus is undoubtedly playing an important rôle. The table facing page 32, of our own compilation, would also endorse this view.

CONCLUSIONS.

- 1. Pathogenic micro-organisms are never continually present in normal sinuses, the mucous membrane, under ordinary normal conditions, being able to render inert and expel the germs.
- 2. The primary or infective germ may disappear, allowing the germ of secondary infection to continue the disease.
- 3. Pure cultures of one variety of micro-organism are rarely found in chronic cases of sinus suppuration.
- 4. The commonest organisms found are the staphylococcus and streptococcus.
- 5. Three to five separate and distinct micro-organisms can usually be isolated from the same culture.
- 6. The culture is nearly always contaminated by one or more of the so-called nonpathogenic micro-organisms.
- 7. In these cases where several pus-producing germs are found it is obviously impossible to definitely state which one has been the primary cause of the suppuration.
- 8. The type of the micro-organism will often change in the course of the disease. During the author's observations it was frequently observed, particularly in the maxillary sinus, that as the disease gradually diminished the character of the organisms would also change; thus, in the beginning, when the sinus was first opened and drainage established, the fetid, cheesy pus contained saphrophytic germs and even individual species (Bacterium coli, etc.). These disappeared in the course of a few weeks, leaving the more common organisms of suppuration (staphylococcus and streptococcus). In acute exacerbations of chronic sinus affection it is extremely probable that a fresh infection has occurred, possibly from a different species.

GENERAL ÆTIOLOGY.

There exist several distinct processes by which the mucous membrane of the accessory sinuses may become diseased.

- 1. Through direct invasion of the healthy sinus by pathogenic bacteria.
 - 2. Through extension of inflammation from neighboring parts.
 - 3. Through the blood and lymph-channels.
- 4. Through traumatism—exposure to cold, sea bathing, automobile riding, etc.
 - 5. Through foreign bodies.
 - 6. Through contamination from the pus of overlying sinuses.

1. THROUGH DIRECT INVASION OF THE HEALTHY SINUS BY PATHOGENIC BACTERIA.

Under this heading we understand that the mucous membrane of the sinus is primarily affected by micro-organisms which find their entrance either through the ostiums or through the circulatory system, the mucous membrane of the nasal cavity being apparently unaffected.

When considering this theory of entrance through the ostiums it is well to bear in mind that the number of pathogenic micro-organisms momentarily present in the nasal cavities and sinuses depends upon the environment of the individual; thus, in dusty places large numbers may be present, while in great altitudes and on the sea the nares are comparatively free. As sinus diseases do not appear to be more frequent with individuals who follow occupations necessitating the more or less uniform presence of dust-laden air, one must of a necessity give little credence to the theory that sudden introduction of pathogenic bacteria into a healthy sinus will usually create disease in that sinus.

D. B. Kyle 33 states that primary involvement of the nasal accessory cavities is a very rare condition, although he considers the subjugation of the individual to irritating dust vapors or fumes to be an important predisposing factor. He

undoubtedly refers to the action of these irritants upon the nasal mucosa.

There are but four diseases to which this condition can be attributed.

- (1) Influenza; (2) croupous pneumonia; (3) diphtheria, and possibly (4) erysipelas.
- 1. Influenza.—Since the investigations of Lindenthal 34 this disease has generally been considered the most potent factor in the causation of sinus affections. The precise rationale why the bacillus shows especial predilection for the mucous membrane of these structures has not yet definitely been explained. Whether the infecting organisms gain entrance through the air passages or through the blood appears also to be an undetermined question. Weichselbaum 35 states that the sinuses are always diseased at some time during the course of influenza. Hajek is of the opinion that the sinus disease is rather a sequela than a complication of influenza.

The recent great epidemic (1918) appeared to affect the sinuses as a complication, the symptoms, however, not being severe enough to draw especial attention to the local infections. 35a It would therefore appear that many cases apparently existed which remained unrecognized, as in most of those cases which came to the autopsy table the sinuses were found to contain purulent material although during life no symptoms were referable to them. 35b Robertson 35c saw inflammatory processes in the sinuses of fifteen out of sixteen cases due to the invasion of the influenza bacillus.

The epidemic, however, has not been followed by sinusitis even approaching the extent of former years. Reports from the different portions of the United

^{33.} Kyle: Acute Inflammations of the Accessory Sinuses, etc. Journ. Am. Med. Ass'n, vol. 53, p. 1020, 1909. 34. Lindenthal: Ueber die sporadische Influenza. Wien. klin. Wochenschr., April 15, S. 353, 1897. 35. Weichselbaum: Influenza. Wien. med. Wochenschr., S. 222, 1890. 35a. Fetterolf: Observations during an epidemic of influenza. Trans. Am. Laryng. Ass'n. 1919. 35b. Greene, Coates: Discussion to 35a. 35c. Robertson: Influenzal Sinus Disease and its Relation to Epidemic Influenza. Journ. Am. Med. Ass'n. p. 1533, 1918.

States and Army Hospitals confirm this fact. Bryan and Howard ⁸⁵d found about thirty cases of active sinus involvement in 1534 influenza patients. This would appear to be fairly representative of the whole country.

2. Croupous Pneumonia. ^{26, 36, 37, 38}—There is no longer any question that acute

2. Croupous Pneumonia.^{20 30 37 38}—There is no longer any question that acute inflammatory diseases of the inferior air passages (with the possible exception of tuberculosis) strongly predisposed to inflammations within the nasal sinuses. This connection has been observed too often to admit any doubt of their association. Bacteriological examinations of the diseased sinuses in patients succumbing to this affection practically always showed cultures of the diplococcus pneumoniæ.³⁶

- 3. Diphtheria. ⁵⁰ ⁴⁰—Judging from the examinations of these authors, it is certain that the accessory sinuses, particularly the maxillary, are commonly infected during the course of diphtheria. Pearce ⁴⁰ demonstrated the presence of inflammatory changes in 25 out of 39 cases examined post mortem, the bacillus of diphtheria being present on both sides in all but three instances. The inflammation usually presents the same characteristics as that following infection from other varieties of micro-organisms, *i.e.*, serous, mucopurulent, and purulent, and only in rare instances does it present evidences of the formation of a false membrane. There is every reason to suppose that all these cases were secondary to nasal or pharyngeal lesions, as no sufficient proof has yet been brought forward that primary sinus disease resulting from the invasion of the Klebs-Loeffler bacillus has ever existed.
- 4. Erysipelas. 41 42 43—That sinus disease is often associated with erysipelas has been well shown by numerous observers. Some doubt still exists as to the precedence of one over the other, but clinical investigations seem to indicate possibilities of erysipelas as a primary lesion. Several cases of erysipelas around the alæ of the nose have also been reported which permanently healed as soon as the previously-overlooked maxillary sinus disease was operated upon. Unfortunately, the bacteriological examinations do not give sufficient data to enable one to arrive at reliable conclusions. However, Weichselbaum 41 believed he was able to conclusively demonstrate, at several autopsies, the initial lesion in the sinus.

In these four diseases the sinus affection takes the character of the primary disease, while the sinus affections following the other infectious diseases are principally due to other microorganisms than those responsible for the primary affection (secondary infection).

It is extremely doubtful that a sinus affection is set up by the direct invasion of pathogenic micro-organism into a healthy sinus, other things being equal, except in very rare instances. The mucous membrane of the sinus is normally able to withstand the

³⁵d. Bryan and Howard: The relation of the ear and accessory sinuses to influenza during the recent epidemic, as observed at the Walter Reed General Hospital, Takoma Park, D. C. Trans. Sec. on Laryng. A. M. A., 1919. 36. Darling: The Accessory Nasal Sinuses and Pneumococcus Infections. Journ. Am. Med. Ass'n, Nov. 10, 1906. 37. Winckler: Bakteriologische Befunde bei Erkrankungen der oberen Luftwege, etc. Vcr. Süddeutsch. Lary., S. 109, 1906. 38. Weischselbaum: Ueber schenere Localisationen des Pneumonischen Virus. Wien. klin. Wochenschr., S. 573, 659, 1888. 39. Wolff: Die Nebenhöhlen der Nase bei Diphtheric, Masern und Scarlatina. Zeitschr. f. Hygiene, Bd. 19, S. 225, 1895. 40. Pearce: Bacteriology of the Accessory Sinuses of the Nose in Diphtheria and Scarlet Fever. Journ. of Boston Soc. of Med. Sciences, p. 215, 1898–99. 41. Weichselbaum: Die Phlegmonöse Entzündung der Nebenhöhlen der Nase. Wiener med. Jahrbücher, 1881. 42. Luc: Ein Fall von Empycme durch Erysipelas streptococcus verursacht. Deutsch. med. Woch., No. 8, S. 167, 1892. 43. Holmes: Erysipelas and its Relation to Purulent Inflammations of the Nasal and Oral Cavities. Trans. Am. Lary. Ass'n, p. 48, 1907.

presence of such germs and expel them through the action of the cilia, and infection results only when this power has become enfeebled or lost, through extrinsic causes (swelling of the mucous membrane in infectious diseases, occlusion of drainage channels, traumatic injury, etc.).

Killian "has compared the ætiology of sinus disease to that of the middle ear, where the secretion is driven, under pressure, through the eustachian tube to the middle ear. This comparison does not appear to be entirely apropos, because a medium in the form of a long canal (eustachian tube) exists between the nasopharynx and the middle ear. The sinus ostium, a formation corresponding to an aperture, can hardly be compared with such a structure.

It appears to be a mooted question whether the sinus mucosa is concomitantly affected with the Schneiderin membrane in, for example, an attack of acute coryza, or whether the inflammation secondarily follows, being transmitted through the ostium. All things being equal, it would seem that the former condition prevails, and that the nasal mucosa, together with its offshoots into the accessory cavities, are affected at one and the same time. The sinus mucosa, however, need not necessarily be affected to the same degree as that of the nasal chambers.

The mucous membrane, being already inflamed through extrinsic causes, furnishes a suitable soil for micro-organisms which would otherwise prove harmless.²⁸ This ætiological factor may result from two distinct conditions: (1) infectious diseases (including those enumerated above); (2) certain non-bacteriological diseases of the nasal mucosa which cause swelling and intermittently occlude the sinus ostiums.

(1) Scarlet fever, measles, smallpox, tuberculosis, typhoid fever, and cerebrospinal meningitis are frequently complicated, or more often followed, by accessory sinus empyema.

The direct connection between these diseases and local sinus affection is not at all clear, but probabilities seem to point to some devitalization of the sinus mucous membrane, thereby causing it to be unable to resist the attacks of pathogenic pus-producing micro-organisms.

Singularly enough, in those cases reported the bacteria found in the sinus did not necessarily correspond to those causing the general infection, and thus the meningococcus has been found in individuals with sinus empyema who never had cerebrospinal meningitis. Secondary infection was undoubtedly responsible for these apparently anomalous conditions. This is further illustrated by the fact that the course and severity of the sinus disease in no way depend upon the general condition of the individual nor the particular species of the infecting microorganisms. The irreparable missing link in these cases is that a bacteriological examination of the purulent secretion from the sinuses was not made during the acute period of the attack.

It is perfectly clear that any condition which would cause general inflamma-

^{44.} Killian: Die Erkrank. der Nebenhöhlen der Nase. Heymann's Handbuch, "Die Nase," S. 992, 1900.

tion of the nasal mucosa must of a necessity affect the sinuses, for as Zuckerkandl ⁴⁵ first pointed out, the nasal mucosa communicates directly with that of the sinuses, and the mucous membranes of the nose and sinuses receive their blood supply from the same source. This being true, it necessarily follows that any disease causing general acute rhinitis must cause acute general sinusitis. This, however, does not explain the fact that all the sinuses are not purulently affected after a certain acute infectious disease causing sinusitis, instead of one or two being purulently involved, as is, one can almost say, invariably the case.

Scarlet fever seems to work some particularly malignant influence on the sinuses, especially in children, as has been referred to by Hajek, Nager, Herzfeld, and Killian. In this disease a great tendency has been observed to affect the bone, which often ulcerates entirely through. Kyle states that infection due to the pueumonococcus, streptococcus, or bacillus of influenza shows a marked ten-

dency to bony necrosis.

(2) Under the heading of non-bacteriological diseases may be considered various chronic hyperplasias and hypertrophies of the nasal mucosa. These are frequently responsible for disease, particularly in the frontal and maxillary sinuses. The rationale of this is as follows: From repeated attacks of colds or other causes, certain portions of the nasal mucosa in the neighborhood of the sinus ostium are left ædematous and hyperplastic. At various times, particularly when the patient is reclining, the blood-pressure is higher in this locality, with consequent swelling and temporary occlusion of that partiular ostium. The sinus mucosa. in the meantime, is absorbing the oxygen which is contained in the sinus, but, as no more can enter, there results within a condition of negative pressure, with swelling of and transudation through the mucous membrane. Let us accept that, in a longer or shorter period of time, the ostium again becomes patulous with resolution of the swollen sinus mucosa. The membrane, however, does not have time to fully regenerate before the ostium again becomes occluded through the same causes. This constant swelling and irritation of the mucosa produces inflammatory tissue changes which deprive it of a certain amount of vitality, thus causing it to offer a suitable culture medium for pyogenic bacteria the first time the individual contracts a severe acute corvza.

Killian does not believe that sinus affections can result through occlusion of the ostium, and states that if it does occur the process must be reckoned as a non-inflammatory affection. He does not mention that this condition strongly predisposes to primary infection. Chiari, on the contrary, firmly believes that this is one of the most frequent causes of chronic sinus disease, and says, when this occlusion continues for some length of time with no infection, the mucous mem-

^{45.} Zuckerkandl: Normale und pathologische Anatomie der Nasenhöhle, Band 1, S. 128, 1893. 46. Hajek (6), S. 2, Note. 47. Nager: Ueber die Mitbetheiligung der Nasennebenhöhlen im Verlauf des Scharlachfebers. Medic. Klinik No. 25, S. 938, 1909. 48. Herzfeld and Herrmann: Bakteriol. Befund. in 10 Fällen von Kieferhöhleneiterung. Arch. f. Larv., Bd. 3, S. 143, 1895. 49. Kyle: General Pathologic Processes Associated with or Following Infections of the Accessory Sinuses. Ann. Otol., Rhin. and Lary., p. 775, 1906. 50. Chiari: Die Krankheiten der Nase, S. 215, 1902.

brane swells and becomes hypertrophic with the formation of polypoid tissues. Kyle ⁴⁹ also says the mucous membrane of a sinus is less capable of reproduction than the nasal, which accounts for the disease often following rhinitis.

2. Through Extension of Inflammation from Neighboring Parts.

This can occur in two ways: a. By direct extension of inflammation from the nasal mucosa to the sinus. (Continuity.) b. By extension of inflammation from the bone to the same mucosa. (Contiguity.)

Extension by Continuity.—Hajek considers this the greatest causative factor of sinus disease,⁵¹ and states, even in those cases where no trace of inflammation is visible in the nose, it is probable that the nasal mucosa primarily was affected.

The so-called grippal cold (which may or may not be associated with the influenza bacillus) is undoubtedly the most potent factor in the causation of sinus disease, at least in our country. The ethmoid cells seem particularly susceptible to this disease, and many cases of ordinary acute rhinitis are in reality acute exacerbations of chronic ethmoid cellulitis which the individual suffers every winter. The presumption of the primary affection of the mucosa is assumed.

Killian ⁴⁴ believed that in the majority of cases associated with acute coryza the sinuses are primarily diseased, as in influenza. This opinion is endorsed by Zarnico. ⁵² It seems to me this matter may be elucidated if one accepts that the nasal musosa is primarily affected, the inflammation of the sinus mucosa closely following. The nasal mucous membrane finally throws off the disease while the inflammation continues in the sinus because of its unfavorable anatomical configuration.

Extension by Contiguity.—This form is principally observed in the maxillary sinus, and results from carious roots of the teeth causing periosteal and subperiosteal abscesses, particularly those which come into nearest contact with the floor of the sinus (second premolar and first molar). Formerly this condition was considered a most prolific cause of maxillary sinus empyema, but later years have shown that only a small percentage of cases (about twenty-five per cent.) are due to this origin.

3. Tuberculosis, Syphilis, Malignant Neoplasms, and Latent Empyema.

Tuberculosis. 53 54 55—Although suppurative sinusitis occurs quite frequently in individuals suffering with pulmonary tuberculosis, yet only in isolated instances has it been possible to attribute

^{51.} Hajek (6), S. 6. 52. Zarnico (29), S. 609. 53. Gleitsmann: Tuberculosis of the Accessory Sinuses. Laryn., p. 445, 1907. 54. Neufeld: Tuberculose, Syphilis und Kieferhöhleneiterung. Arch. f. Lary., Bd. 17, S. 215, 1905. 55. Keckwick: Antral Empyema of Tuberculous Order. Brit. Journ. of Dental Science, p. 433, 1895.

the sinus condition to the tubercle bacillus.* Primary infection of the sinus mucosa was apparently an unheard-of condition until Keckwick reported a case in the maxillary sinus, in which, however, the element of doubt was not entirely removed. When tuberculosis attacks the sinuses it is through the medium of the bone and extends by contiguity to the mucosa of the neighboring sinus. Infection through the ostium seems almost never to occur. Nevertheless that this is possible, and it is not necessary for an individual to have tuberculosis elsewhere, is shown by the case reported by Schech, 55a where a woman contracted tubercular sinus infection from using a handkerchief belonging to her husband, who was a consumptive. All of the sinuses have been reported affected, the frontal ethmoid, 55b sphenoid, 55c and maxillary. Tuberculosis of the maxillary antrum, however, occurs more frequently than all of the other sinuses combined.

Osteomyelitis, syphilis, and breaking-down of malignant neoplasms have also been reported as producing sinus disease. 56-57 With these diseases the sinus affection is nearly always secondary, being due to the caries and necrosis of the osseous walls. The primary disease usually occurs outside of the cavity, working its way inward; therefore, attention must have been called to it before affection of the accessory cavity existed.

Hajek 57a does not believe that a genuine syphilitic infection of the sinus mucosa that is not of a gummous character has ever been positively demonstrated.

Gerber 58 believes syphilitic infections of the sinuses can occur in the following manner: a. Through continuity. b. Through entrance of syphilitic secretions; and c. Through the blood and lymph. As a matter of practical importance, specific infections of the sinuses must be rare, despite this author's statement that ten to fifteen per cent. of all syphilitics have specific sinusitis.

Should doubt exist as to the diagnosis, the Wassermann test is to be applied.

Syphilis in the third stage shows a marked predilection to

*In 51 phthisical corpses examined on the section table no tubercular inflammation or ulceration of the nasal or sinus mucosa was present, although (25) 49 per cent. showed accessory sinus disease. (Oppikofer, A. f. L., Bd, xix, 1907.)

⁵⁵a. Schech: Quoted by Dörner (55b). 55b. Dörner: Ueber Tuberkulose der Nasennebenhöhlen. Archiv: für Laryng., Bd. 27, S. 446, 1913. 55c. Kernan: A case of Tuberculosis of the Sphenoid Sinus. Laryngoscope. May, 1919. 55c-1. Kurzak: Die Tuberkulose des Keilbeins und ihre Beziehungen zur Hypophyse—Zeitsehr. für Tuberkulose Bd. 34, H. 6, 1921. 55d. Coeks: Tuberculosis of Maxillary Antrum, with Presence of Tubercle Bacillus in Washings. Laryngoscope, p. 766, 1914. 56. Kuttner: Die Syphilis der Nebenhöhlen der Nase. Arch. f. Lary., Bd. 24, S. 266, 1911. 57. Harke: Beitrag. z. Pathol. u. Therap. d. Oberen Athmungswege, 1895, S. 144. 57a. Hajek: Lehrbuch, IV Auflage, S. 10. 58. Gerber: Die Syphilis d. Nase u. d. Halses, 1895.

**In 51 phthisical corpses examined on the section table no tubercular inflammation or

attack the nose, particularly the osseous septum. If prompt treatment is not instituted the disease will often embrace the ethmoid capsule and encroach upon the lateral nasal wall, causing extensive necrosis of these structures.

3. THROUGH THE BLOOD AND LYMPH-CHANNELS.

This mode of infection is not entirely proved beyond all objection. While several observers have noted purulent sinusitis associated with systemic diseases such as typhoid fever,⁵⁷ chronic nephritis,²⁶ cirrhosis of liver,³⁷ etc., there is nothing to prove that it was in any way dependent upon the primary general affection. As a matter of fact, under the same circumstances, any severe constitutional disease would have produced like results.

4. Through Traumatism.⁵⁹

Direct injuries usually affect the more superficial sinuses (frontal and maxillary), but numerous cases have been reported in which the ethmoid has suffered injury, either by the way of the nose or orbit, which resulted in secondary empyema. The sphenoid sinus, in spite of its depth of situation and protection, has also been the recipient of traumatic empyema in several reported cases. In milder cases without actual penetration, blood exudes into the sinus from the injured mucous membrane. The resisting powers of the sinus being now greatly lowered, a secondary infection is the result of the attacks of the inspired germs, with the ultimate production of true inflammatory changes, formation of pus, and, finally, empyema.

Experiences in the war zone were in accord with the above statements. The maxillary sinuses were injured even more than the frontal, totalling about seventy-five per cent. of all cases. This is probably explained by the fact that the steel helmets protected the frontal sinuses. The frontal, ethmoid and even sphenoid sinuses constituted the other twenty-five per cent. These were mostly the result of shrapnel and high explosive and frequently entered through the cheek and sub-maxillary region. Unless there was wide-spread destruction of surrounding tissue these recovered on removal of the missile and application of a 10 per cent. iodine solution.

5. THROUGH FOREIGN BODIES.

Empyema of the sinuses through the introduction of foreign bodies is not so rare as is generally supposed. This may occur by the hand of the physician, *i.e.*, tampons, broken sounds, etc.⁶⁰

^{59.} Röpke: Die Verletzungen der Nase und deren Nebenhöhlen. Wiesbaden, 1905.

Such an accident occurred in the practice of the author. After a Cooper operation on the maxillary sinus, the patient had been treated a number of times and all suppuration had ceased. One day, while cleansing the wound with a cotton pledget, it slipped off the carrier and was lost in the sinus. The following day the patient had a profuse purulent discharge from the antrum, which continued for several days. I had about decided upon a radical operation, when fortunately, during irrigation, the cotton was expelled through the ostium with the outflowing solution. Betz⁶¹ reports a case of sphenoid empyema in an officer which was caused by a short piece of straw penetrating the sinus during a cavalry charge. Foreign bodies may, however, remain for years innocuous in a sinus, as has been mentioned by Moore.⁶²

A curious case has recently been reported of a snare wire in the ethmoidal bulla which had^{62a} been in position for three years and had caused a maxillary sinusitis accompanied by severe headaches. After a radical operation on the antrum, the headache did not subside. An X-ray showed the snare wire in the ethmoidal region which, after opening the bulla, was easily removed with immediate cessation of the headache.

Chiari⁶³ reports a most remarkable case of a man who, in attempting suicide, shot himself through the right temple with a revolver. The wound was situated at a level with the eye and about one inch posterior to the external orbital rim. Examination by the X-ray showed the location of the ball to be in the right sphenoidal sinus. Twenty-five days after the reception of the wound the ball was removed from the sinus by the intranasal operation, with complete recovery to the patient.

Gastric contents forced into the sinuses through vomiting, and causing sinusitis, must be classed under foreign bodies.²⁸ That such a condition can occur has been shown by Harke⁶⁴ and Wertheim²⁸ although their cases were only discovered on the autopsy table. Lack,⁶² however, reports a patient who was subject to attacks of acute antral sinusitis, which were always due to pieces of food that had found their way into the sinus.

Oppikofer, 66 in a post-mortem examination of 200 sinuses, demonstrated the presence of gastric contents in 16 cases, or 8 per cent. The total number of sinuses, however, which contained this matter was 44; in only 19 was the mucous membrane in any way irritated. This would seem the condition occurred post mortem.

^{60.} Krebs (Foreign Bodies in the Nasal Cavity as a Cause of Empyema, Archives of Otology, p. 226, 1908) reports two cases of maxillary empyema caused by foreign bodies in the nasal cavity. 61. Betz: Ein Fall von Fremdkörper in der Keilbeinhöhle. Verh. d. Ver. Süddeutsch. Lary., S. 13, 1894. 62. Moore: Foreign body in right maxillary antrum for twenty-five years, causing facial neuralgia, discovered by X-rays and removed by operation through canine fossa, with some remarks on foreign bodies in the maxillary antrum. Journal of the Laryngology, p. 386, Dec. 1917. 62a. Schlemmer: Schlingendraht (Krauseschlinge), drei Jahre im tittleren Nasengang links verkeilt. Chronisches Empyem der Kieferhöhle; Eröffnung der Bulla; Freindkörperextraktion. Heilung. Cent. für Laryng. S. 348, 1921. 63. Chiari: Extraction d'Une Ballc du Sinus Sphenoidal par voie Endonasale. Arch. Internat. de Laryng., T. 31, No. 2, 1911. 64. Harke (57), S. 15. 65. Lambert Lack: Diseases of the Nose and its Accessory Sinuses, p. 285, 1906, London. 66. Oppikofer: Beitrage zur Normalen und pathologischen Anatomie der Nase und ihrer Nebenhöhlen. Arch. f. Lary., Bd. 19, S. 28 1907. 67. Grünwald: Beitr. z. chirurgie der oberen Luftwege und Adnexa, Munch. med. Wochenschr., S. 699, 1891. 68. Grünwald (die klinische Bedeutung der Derivate des Hiatus Semilunaris, Arch. f. Laryn., Bd. 23, S. 183, 1910) has taken up this subject in detail, and shows how, under different anatomical formations, this sinus may or may not receive secretion from overlying structures. 69. Killian: Meine Erfahrungen über des Kieferhöhleneiterungen. Munch. med. Wochenschr., No. 4, 1892.

6. Through Contamination by the Pus from an Overlying Sinus.⁶⁷ Sinusitis e Sinuitide (Killian⁶⁹).

That the maxillary sinus often acts as a reservoir for purulent secretion which comes from the frontal is a well-established fact, and its occurrence depends upon the anatomic configuration of the uncinate process and semilunaris hiatus. 68 (See Anatomy.) Hajek⁶ is also of the opinion that in certain positions of the head the sphenoid can receive pus which has been secreted by the posterior ethmoid cells, and vice versa. The experience of the author, together with that of many others, has substantiated this in the first instance. That this pus will ultimately set up an inflammation in the receiving sinus is also possible, but in the majority of cases the induced inflammation is so slight that one or two lavages will affect a cure. This fact I have been able to demonstrate to my own satisfaction time and time again; therefore, it would seem that the secondary or receiving sinus possesses more or less power to retain the inflammatory products which have been secreted by other membranes without itself becoming seriously affected.

In reviewing the ætiological factors it is difficult, and even impossible, to state definitely thus and so has been the cause of a certain sinus affection. We do not know that all these circumstances can contribute toward the existence of the disease either singly or combined, but how great a rôle a certain condition played, and how small another, must be, for the present at least, largely a matter of conjecture.

CAUSE OF CHRONICITY.

As before mentioned, the sinuses exhibit a marked tendency toward resolution after having become infected; however in a certain number of cases the infection overcomes this tendency and the disease becomes chronic. This may be due to a number of conditions, the following of which are the most important:

1. Interference with normal drainage (congenital or acquired).
2. Especial virulence of the infecting micro-organisms. 3. Inflammatory changes occurring in the mucous membrane. 4. Recurrence of the attacks. 5. Continuation of the irritation. 6. Consistency of the secretion. 7. Individual susceptibility of the patient. 8. Secretion flowing in from another sinus.

1. INTERFERENCE WITH NORMAL DRAINAGE. 70

Congenital.—Under this heading may be placed variations in situation and size of ostia, high deviations of the septum, close approximation of the middle turbinate to the lateral nasal wall, enlarged ethmoidal bulla, or, in fact, any anatomical condition which predisposes to interference with drainage.

Acquired.—The acquired conditions (except traumatic) are usually confined to the mucous membrane. Among these are classed active and passive hyperemias, polypoid swellings, hypertrophies, etc. In the majority of these cases, both the congenital and acquired predispositions are associated in the causation of the disease.

When empyema is present in these conditions, there results, naturally, more or less obstruction to the outflow of the secretion. This pressure of the pent-back secretion, according to Dmochowski,²⁷ is the exciting cause of the permanent tissue changes in the mucous membrane, with the resulting chronicity.

2. ESPECIAL VIRULENCE OF THE INFECTING MICRO-ORGANISM.

Why individuals exposed to precisely the same contamination will exhibit totally different reactions is a matter that will yet bear considerable explanation. So far as the sinuses are concerned, the idiosyncrasy of the individual probably depends largely upon the favorable or unfavorable drainage possibilities of the sinus, as well as upon the virulence of the attacking germ or the personal susceptibility of the patient.

3. Inflammatory changes in the mucous membrane of the sinus.

Killian⁴⁴ is especially favorable to this cause, giving, however, no definite grounds for his belief except that ædematous swellings show but slight tendencies to spontaneous regeneration.

Killian also rather discredits the theory that the unfavorable situation and size of the sinus ostium have any particular influence on the course of the disease, and says if this were true it would be impossible to understand the spontaneous healing of an acute sinusitis.

4. RECURRENCE OF THE ATTACKS.

Under this heading we understand that the patient has been subject to recurring attacks with intervening periods of health, but, as a consequence of these repeated attacks, permanent inflammatory changes resulted in the mucous membrane. In these cases complete regeneration of the mucous membrane after a given attack did occur. Certain inflammatory changes followed each recurrence until chronicity was established.

^{70.} These conditions have been thoroughly discussed in a most satisfactory article by Ballenger, "Ætiology of Inflammatory Diseases of Nose and Accessory Sinuses." Laryngoscope, p. 181, 1907.

5. CONTINUATION OF THE IRRITATION.

An empyema may be entirely healed and yet an inflammation of the sinus mucous membrane still exist, as it is possible for a sinus to be inflamed without any trace of exudate being thrown off. Chiari ⁵⁰ believes that a certain amount of the secretion may remain in the sinus after inflammation has subsided and continue to irritate the mucosa, thus giving rise to hypertrophic and cystic degeneration, with permanent glandular changes. In this manner the sinus inflammation may continue long after the nasal inflammation has disappeared and finally take on the form of chronic purulent catarrh.

6. THE CONSISTENCY OF THE SECRETION.

The consistency of the secretion can also play an important part in the chronicity of the disease. It follows reason that the thicker the secretion, the more difficult is the establishment of drainage.

7. THE INDIVIDUAL SUSCEPTIBILITY OF THE PATIENT.

8. SECRETION FLOWING IN FROM ANOTHER SINUS.

As has been elsewhere mentioned, this condition is noted particularly in the maxillary sinus, but can possibly occur also in the posterior ethmoid and sphenoid. It does not always follow, though, that the receiving sinus itself becomes affected, as it is possible for it to act merely in the capacity of a reservoir for an undetermined length of time. Whether or not infection ultimately occurs depends upon the above-mentioned factors.

Zarnico a differentiates two conditions when dealing with this subject: 1. When the underlying sinus acts as a reservoir and does not become affected—pyosinus. 2. When the underlying sinus acts as a reservoir and ultimately becomes infected—sinusitis e sinuitide.

When reviewing these various conditions which predispose to chronicity it would seem to be impossible to state with certainty in each individual case that particular factor which has been the cause of the disease becoming chronic. When one takes into consideration that the line of demarcation between the acute and chronic stadia is exceedingly variable (the time being variously

^{71.} Zarnico (29), S. 610.

given at from four to ten weeks), it must necessarily follow that the pathogenic processes operating within the sinuses must vary in manner, degree and intensity; therefore the occurrence of chronicity would depend more upon certain combinations of the above conditions than upon one individual tendency.

STATISTICS.

The postmorten observations from various clinics would seem to show that sinus disease is much more prevalent than formerly supposed. Examinations made in the autopsy room of all cases, regardless of the cause of death, give varying percentages in which the sinuses were found affected. Thus Gradenigo⁷² found sinus suppuration present in forty-five out of two hundred and three examinations, or 22 per cent.; Harke,⁵⁷ one hundred and thirty-eight out of four hundred, or 34.5 per cent.; Frankel,²⁶ sixty-three out of one hundred and forty-six, or 43.1 per eent.; Lapalle, 73 fifty-five out of one hundred and sixty-nine, or 32 per cent.; Wertheim,28 ninety-five out of three hundred and sixty, or 26 per cent.; Minder,74 fourteen out of fifty, or 28 per cent.; Kirkland,75 thirty-five out of one hundred. or thirty-five per cent.; Törne,24 fourteen out of seventy-three, or 17 per cent.; and Oppikofer,66 ninety-four out of two hundred, or 47 per cent. It was found in those cases of pneumonia and influenza the percentage rate ran high above these figures. In ninety-two cases of influenza coming to autopsy, it was found that in seventy-one the mucosa of the sphenoid sinus showed distinct signs of infection. Generally speaking, sinus disease was most prevalent in conditions associated with inflammation of the respiratory system.

Comparing these statistics with those of clinical experience, it will be noted that there exists a marked discrepency—Chiari, for example, gives two per cent. as the total proportion of sinus disease occurring in his clinic in five years, which, in view of the refined technique of the present, is probably a trifle low. Under the best circumstances, however, it is impossible to reconcile the wide disproportion in the figures without an adequate explanation. Törne,²² by his observations and experiments on the living ciliary epithelium of animal sinuses, has gone far to clucidate this problem.

Having shown that the cilia not only are capable of but actually do remove extrinsic substances from the sinuses by way of the ostium, it stands to reason that anything interfering with ciliary motion would predispose to the accumulation of material within the cavity. The sinuses contain mucoid glands which continually secrete, the secretion being taken up both by the nose and by evaporation in the sinus. During the last hours of the individual the cilia may become enfeebled and cease to perform their function. In this manner we can readily have a postmortem accumulation of secretion in the sinuses. Lack⁷⁶ has also accepted this theory, and calls attention to the fact that the only true criteria of sinus inflammation are definite pathological changes in the sinus mucosa. The mere presence of scrous or mucoid fluid may be the result of a slight catarrh or even postmortem seepages from the nose through the ostium. That body fluids can readily find their way into the sinuses after death is a matter too well recognized to deserve further comment.

^{72.} Gradenigo: Sur l'Empyeme Latent du Sinus Maxillaire. Ann. d. Mal. de l'orielle, No. 20, p. 451, 1894. 73. Lapalle: Tableau statistique de 169 autopsies de sinus de la face, Arch. internat. de Laryn., T. 12, p. 225, 1899. 74. Minder: 50 Sections befund d. Nase und deren Nebenhöhlen, etc. Arch. f. Lary., Bd. 12, S. 328, 1902. 75. Kirkland: The Pathological Conditions of the Cranial Sinuses. Journ. of Lary., vol. 17, Nov., 1902. 75a. Prym: Erkrankungen der Nasennebenhöhlen bei Influenza. Deutsch. Med. Wochens, No. 32, S. 880, 1919. 76. Lack (65), p. 268.

PATHOLOGICAL CHANGES IN THE MUCOUS MEMBRANE OF THE SINUSES.

Before taking these changes up in detail it might be well to briefly review the normal histology. The normal histology of the lining membrane of the sinuses is, to all intents and purposes, one and the same; *i.e.*, the microscopic appearance of the antral mucous membrane is practically identical with that of the sphenoid or frontal sinus; the ethmoid cells present some slight difference, chiefly on account of their structural peculiarities. (See Pathology of Ethmoid Labyrinth.)

A cross-section of the mucous membrane of the maxillary sinus, together with the bone, will show, under the low power of the microscope, the following structures (Plate 2a): The epithelium is composed of the ciliated variety similar to that found in the respiratory portion of the nose (basement layer). Sub-epithelial layer contains the blood-vessels and the glands, the latter occurring as isolated clusters scattered here and there. This layer is so intimately associated with the periosteum that it is not possible to distinguish a dividing line. These tracts resemble those of the respiratory surface, but may be distinguished by the scarcity of glandular tissue and the marked reduction in the thickness of the mucous membrane, which in these spaces is seldom more than .02 mm.

The pathological changes which take place in the course of the purulent inflammation depend upon several conditions:

- 1. The length of time the disease has progressed.
- 2. Virulence of the attacking germ or germs.
- 3. Resistance the sinus has shown toward the disease.
- 4. Favorable or unfavorable drainage conditions.

The maxillary sinus usually shows the greatest pathological changes. This is due to the unfavorable situation of the ostium for drainage; as a consequence, the mucous membrane at the inferior portion is constantly bathed in the purulent secretion. This, I think, accounts for the fact that cheesy, fetid pus is so frequently observed in old chronic empyemas of this sinus, regardless of their primary origin.

These conditions are so intimately associated and intermingled that it is impossible to differentiate them, at least so far as the microscope is concerned; therefore, they had best be considered under the more general heading: Acute and Chronic.

When the mucous membrane becomes first infected, there results an intense hyperæmia and swelling, due to the outpouring of serum into the submucous connective tissue layer, which may be so great as to occlude the lumen of the sinus. The swelling encroaches more and more on the cilia, causing them to wave more and more slowly until, if the pressure is sufficient, they cease altogether. During this stage no secretion is formed, because the lining membrane has not been penetrated by the exudate. This stadium is followed by ædema, caused by the pressure on the blood-vessels.

Blood-vessels: The vessels which supply the sinuses enter through the ostia and return by the same route, with the exception of small, unimportant branches which pierce the bony walls. On this account pressure in a given portion of the sinus will cause circumscribed ædema directly back of that particular portion. This fact accounts for the circumscribed swellings and cyst formation often found in the maxillary sinus.

As the cilia have become motionless, the mucosa is no longer able to throw off the secretion which is continually forming within glands and, by osmosis, through the epithelium, in the event of inflammation. This inflammatory exudate is composed of serum, mucus, leucocytes, and exfoliated epithelium. Micro-organisms may or may not be present. The exudation in the beginning is scanty, becoming serous or serous-bloody, depending upon the infection.

Resolution may now set in with gradual reduction of the hyperæmic and ædematous swellings, the cilia again being set in motion, and the secretion either ceases entirely or assumes a mucoid, or serous muco-purulent and finally a watery character with restitutio ad integrum. If, however, the inflammation continues and micro-organisms find their way into the cavity, the cilia being overpowered by the swelling and secretion, they may find suitable soil for their propagation in the areas where punctiform hemorrhages and areas of desquamation of the epithelium have occurred.

The formation of a false or diphtheritic membrane in the acute stadium has been observed. $^{20^\circ$ 27

THE MICROSCOPIC APPEARANCE OF THE MUCOUS MEMBRANE IN ACUTE CONDITIONS.

The epithelium is unchanged; mucous membrane, œdematous; intracellular spaces filled with lymph; more or less round-cell infiltration, depending upon the degree of irritation; punctiform

hemorrhage through connective tissue; blood-vessels engorged; glands unchanged.

If, however, from any cause, the pathological process continues with damming back of the secretion, the inflammatory symptoms become more marked. Greater changes, such as round-cell infiltration, petechial hemorrhages and desquamation, occur in the mucosa. The round-cell infiltration penetrates the deeper layers until the bone is reached, causing pressure, with subsequent tendency toward ulceration caries. Complete resolution cannot occur after this stage of inflammation, for the destruction has been so extensive as to preclude the possibility of Nature overcoming these pathological changes. The mucosa is thickened from the overgrowth of fibrous connective tissue. The lining epithelium, having lost its cilia, is metamorphosed into the squamous or pavement variety. The glands are, for the most part, destroyed and the blood-supply greatly diminished by the obliteration of the finer arterioles and veinlets. If restitution does not occur in a given length of time (four to ten weeks), the disease may be said to have become chronic.

No given length of time can be arbitrarily stated in which an acute disease will become chronic. It depends entirely upon the numerous causes and combinations of causes which have given origin to the disease, together with the favorable or unfavorable anatomic configurations, not to mention the virulence of the attacking micro-organisms or the susceptibility of the individual. There exists no sharp line of deviation, either clinically or pathologically, between the acute and chronic stadiums. Oppikofer calls attention to the fact that even in autopsy findings it is difficult to determine whether the diseased sinus was acutely or chronically affected.

Chronic sinus inflammation exhibits two distinct types: (1) hyperplastic; (2) ulcerative. These forms are not entirely disassociated, as transitional stages are found in the same sinus.

1. Hyperplastic Type.—The mucous membrane is of a grayish color, often wrinkled and papillomatous and more or less loose from the underlying bone. Hyperæmia, while present, is not so marked as in the acute inflammation. Œdematous changes occur in the mucous membrane which are similar to the ordinary nasal polyp. The connective tissue is thickened. (New formation.) Retention cysts often occur from constriction of the necks of the glands, due not only to the pressure from the round-cell infiltration but to the formation of connective tissue, as the glands and vessels may be atrophied or vessels may be numerous and more or less

dilated. (These two conditions frequently occur in the same specimen.) (Plate 2.)

Small areas of metamorphosis of ciliated into pavement epithelium. Round-cell infiltration usually marked, but may fail entirely. Pavement layer hypertrophied and prominent, taking well eosine stain. Connective tissue thickened, vessels numerous and more or less dilated.⁷⁷ Osteoblasts frequently found, osteoclasts seldom. This is due to the positive disturbance of nutrition (venous stasis). No micro-organisms have as yet been found in the sinus mucosa.

DIFFERENTIAL DIAGNOSIS.

Acute

Epithelium higher.

Epithelium unchanged.
Never found.
Not visible.
Connective tissue spaces widened.
Lymphocytes few.
Not common.

Pavement epithelium frequently found. Base membrane thickened.

Chronic.

Connective tissue thickened.
Lymphocytes many.
Fold formation common.

Punctiform hemorrhages large. Punctiform hemorrhages small.

Bone seldom affected. Bone often affected.

- 2. ULCERATIVE TYPE.—No specimen has come under the author's observation where the ulceration was the predominating feature. The true ulcerative type is probably not found as such, but is rather a hyperplastic condition associated with ulcerosus. The relative extent of this pathologic process (ulcerosus) depends as much upon the pressure upon the mucosa as upon the action of excessively virulent micro-organisms.
- 1. Unusual Pathological Complications or Sequelæ of Chronic Inflammation: New Formation and Ulceration of Bone, Caries and Necrosis.—Recollecting that the third layer of the mucosa and the periosteum are intimately blended, it is easy to see why the bone so often becomes affected during the course of a severe sinus inflammation. Were it not for the collateral circulation through the sinus walls this would happen with much greater frequency.

New Bone Formation.—When the inflammation first meets the periosteum the blood-vessels supplying the osteoblasts become dilated. If the irritation does not progress beyond this point, on

^{77.} Oppikofer (Arch. f. Lary., Bd. 21, S. 422) found this condition in about 40 per cent. of cases examined. It was never found in the acute type, therefore where found is indicative of chronic disease.

A, Normal mucosa of ethmoid.



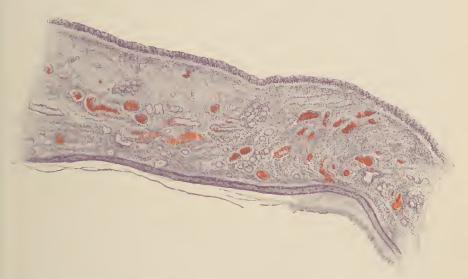

B, Acute inflammation. Thickening of mucosa. Intense round-cell infiltration. Blood-vessels dilated.



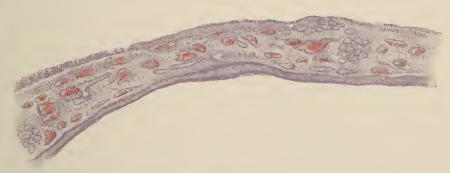

C, Chronic inflammation. Metamorphosis of ciliated epithelium into columnar. New formation of fibrous tissue,



account of the excessive nutrition brought to the part, new bone is deposited in an irregular fashion on the internal walls of the sinus, giving it a roughened appearance. This has no pathological significance.

Ulceration of the Bone.—This condition seems to be dependent upon an especially virulent infection, being always accompanied by ulceration of the superimposed mucosa. It is observed particularly in those cases where partial or complete stagnation has been present; therefore, it would also seem that the pressure of the secretion contributed largely in the ætiology of the ulceration.

Caries and Necrosis.—Actual destruction of a portion of the osseous wall is relatively rare. Gerber 78 has collected three hundred and nineteen cases, and asserts that this complication is always due to infection through the circulatory system.

2. DILATATION OF SINUS BY INTERNAL PRESSURE OF SECRETION (MUCOCELE, PYOCELE, AND LATENT EMPYEMA).—That a simple empyema, either acute or chronic, would cause actual displacement of the sinus walls has, until recent years, been a controvertible theory. Hajek formerly championed the negative view 79 in no uncertain manner, until he was able to prove to his own satisfaction the existence of such a condition in the ethmoid labyrinth of one of his own patients.80

It is conceivable how pressure from the contained secretion could cause bulging of the wall of the ethmoid and maxillary (nasal wall), as these are exceedingly thin, but that the anterior wall of the frontal sinus should give way under these conditions seems almost incredible, at least from an anatomical point of view. (See Anatomy of Frontal Sinus.) Gerber, 18 however, insists that such is the case, and claims to have observed the condition on many occasions.

Mucocele.^{81,82}—This condition is due to a collection of mucous secretion within a sinus, resulting from obstruction to its outlet, with ultimate distention of the walls of the cavity. The sinuses most frequently affected are the frontal and anterior ethmoid cells. Mucocele of the sphenoid sinus rarely seems to occur.

The ætiology of these mucoid accumulations is not entirely clear, but it suffices to say that as the ostium of the affected sinus has been gradually occluded by chronic catarrhal inflammation;

^{78.} Gerber: Komplicationen der Stirnhöhlenentzündungen. S. 32, Berlin, 1909. 79. Hajek: Discussion zu Gerbers Vortrag. Die Komplicationen der Stirnhöhlenentzündungen. Deutsch. Lary. Gesell. zu Dresden, 1907. 80. Hajek: Acute empyem d. Siebbeinlabyrinth, etc. Zeitschr. f. Lary., Bd. 1, p. 629, 1909. 81. Logan Turner: Mucocele of the Accessory Nasal Sinuses. Edinburgh Med. Journ., Nov. and Dec., 1907. 82. Hastings: Mucocele of the Nasal Accessory Sinuses, etc. Ann. Otol., Rhin. and Lary., Sept., 1911.

the glands of the sinus mucosa continuing to secrete, the end result must be a gradual displacement of the walls, with ultimate rupture.

The cause of this occlusion has been attributed to several processes.

- 1. Traumatism to the wall of the sinus, followed by a low grade of periostitis which gradually invades the sinus cavity and, by plastic inflammatory swelling, closes the ostium.
- 2. Cyst formation in the sinus mucosa, the glands continuing to secrete until the cyst completely fills the sinus cavity.
- 3. A closed empyema in which the causative micro-organism has lost its virulence and the purulent secretion has undergone mucoid changes.
- 4. Extension of a local inflammation from a neighboring part affecting the mucosa around the ostium of the sinus, the resulting swelling and plastic inflammation causing it to close and adhere.

It must be remembered that the sinus mucosa can also absorb fluids which may account for the occasional spontaneous cessation of growth of a mucocele.

On account of the slow course taken, pain is rarely felt in the early stages of the disease, and it is not until distinct bulging * of the external walls is noted that the patient comes under medical aid.

If the mass is allowed to accumulate, considerable deformity, particularly from the stand-point of the orbit, will occur, and irreparable damage will be done to the eye on the affected side. (See Frontal Sinus and Ethmoid Labyrinth.) If by any chance a mucocele becomes infected, a pyocele immediately results, changing the process from an ultrachronic one to one of acuteness, depending upon the virulence of the infective micro-organism.

3. Metamorphosis of the Secretion into a Cheesy Mass (Verkasung⁸³).—A condition occurring during the course of a sinusitis, being due to the regenerative ability of the sinus mucosa, as well as the worn-out virulence of the infecting micro-organism. The inflamed mucous membrane recovers little by little until it is able to successfully withstand the attacks of the micro-organism. The contained secretion, not being able to escape, becomes stagnated, loses its moisture, and a fatty degeneration of the pus corpuscles results. After a time this mass becomes more or less

^{*}These dilatations have been known to accumulate for ten to twenty years.
83. Avellis: Der Ausgang des aeuten Kieferhöhlenempyems in Verkasung, etc. Arch.
f. Lary., Bd. x, S. 271, 1900.

solid, with certain characteristics of soft cheese. As the only irritation present is from the action of the mass itself upon the sinus mucosa, no pus is present; only a thin, sourish secretion is found. (See Maxillary Sinus.)

- 4. Cholesteatoma Formation.⁸⁴—This may be due to two independent causes. 1. The disturbance in evolution during embryonic life (true cholesteatoma). 2. Encroachment of the epithelium from without into the sinus cavity (false cholesteatoma). The true cholesteatoma exists from birth and is probably a factor in the causation of the subsequent empyema. The false cholesteatoma is always dependent upon, and the product of, the existing sinus suppuration. (See Maxillary Sinus.)
- 5. Calcareous Formation.—Stone formation in the sinus is very rare, barely a dozen cases being reported. It shows preference for the maxillary sinus, as the majority of examples have been found in this cavity. See Maxillary Sinus.) No especial cause has been attributed to their formation.
- 6. Carcinoma.—Malignant tumors of the sinuses are not as common as is generally supposed, the one most frequently met with being carcinoma. So Any of these may excite a true purulent sinusitis through breaking down and ulceration of the mucosa. The tumor itself remains usually unrecognized until tumefaction sets in.

RELATIVE IMPORTANCE OF THE SECRETION IN CHRONIC EMPYEMA.

Absolutely no reliance can be placed upon the character of the secretion as an indication of the pathological condition of the sinus mucosa. It may be profuse, fœtid, and of a greenish color, yet the mucosa shows but few, and even insignificant, pathological changes, and, again, it can be thin, serous, and scanty, yet the entire sinus will be filled with hyperplastic and cystic degenerated mucous membrane.⁸⁷ These apparently anamalous conditions are explained by the kind and virulence of the infection, for it appears that the infecting organisms act principally on the epithelium and do not penetrate into the depths of the mucosa.

Hajek says the secretion is acute and chronic inflammation can be differentiated by the fact that the pus in acute inflammation appears to mix with the injected fluid. while in chronic empyema the secretion shows a great tendency to segregate into masses.

^{84.} Heimendinger: Beiträge z. Path. Anatomie der Kieferhöhle. Arch. f. Lary., Bd xix, S. 382, 1907. 85. Citelli: Tumeurs Primitives des Sinus du Nez. Archiv. Internat. de Laryn., T. xxv, p. 1, 1908. 86. Manasse: Zur Pathol. Anatomie und Klinik der Malignen Nebenhöhlengeschwülste. Zeitschr. f. Laryn., Bd. 1, S. 517, 1909. 87. V. Eicken: Dis to Tilley. A ease in which no pus was to be seen in the nose at repeated examinations, yet on operation both the anterior and posterior walls of the frontal sinus were carious, the dura being exposed and eovered with granulations. Verh. 1st Internat. Laryng.-Rhin. Congress, S. 222, 1908, Wien.

As a rule, when the drainage is not good, saphrophytic organisms find entrance into the sinus and cause the secretion to become malodorous. If no apparent interference with drainage is present and the secretion becomes fœtid, it is usually significant of some deep-seated tissue involvement.

LATENT EMPYEMA.88

By this term is understood the presence of a well-defined suppurative process within a sinus which continues without giving rise to appreciable symptoms, and being probably due to infection from micro-organisms of slight virulence. This condition is in reality a mild catarrhal process, which nevertheless may become virulent, and even fatal ⁸⁰ under the influence of certain forms of irritation, by quickening the dormant bacteria or reducing the resisting powers of the sinus mucosa. The diagnosis is difficult, but not more so than the mild catarrhal inflammation; care must be exercised to differentiate from purulent rhinitis, ulcerating neoplasms, and small foreign bodies. Pus formed in the choana (adenoids) can appear in the superior nasal passage and olfactory fissure and simulate disease of the posterior ethmoid and sphenoid.

SYMPTOMS OF SINUS INFLAMMATION.

The symptomatology of this affection is not solely confined to the head, therefore it must be divided into local and general.

LOCALIZED HEADACHE.

Headache resulting from sinus affections is one of the commonest and at the same time least understood of all the symptoms associated with the disease. As an individual symptom indicative of disease of a particular sinus it is thoroughly unreliable, but its presence or absence in the entire symptom-complex is most important. Its mere absence proves nothing, while its presence may be of inestimable value in making a correct diagnosis. That many such cases have often gone unrecognized is well shown in the following statement by Hajek. When speaking of this subject, he says: "Many cases of sinus disease with slight nasal symptoms go through their entire life with the diagnosis of chronic headache, taking all manner of cures, such as electro- and hydrotherapy, sea baths, general and special (body) massage, without it ever occurring to anyone that the headache might be caused by

^{88.} Shambaugh: The Diagnosis of Latent Frontal Sinusitis. Am Journ. of Med. Sciences, vol. 123, p. 416, 1902. 89. Cott: Four Deaths in Latent Sinusitis. Am. Journ. of Surgery, vol. 26, p. 116, 1912. 90. Hajek (6), S. 13, 1909.

a structural disease in the immediate neighborhood (accessory sinuses of the nose)." It is, of course, presupposed that these individuals have never been subject to a thorough rhinoscopic examination. The explanation why this symptom is so little understood will be better appreciated when one studies the following individual peculiarities.

Cause.—The cause of the headache depends upon one or more of several conditions. a. Swelling of the mucosa with pressure or irritation of the nerves. b. Direct contact of the swollen mucosa. c. Negative pressure in the sinus. 90a d. Stasis following obstruction of the draining passages. e. Ulceration of mucosa with involvement of the nerves. f. Reabsorption of toxins formed within the sinus. g. Any condition which causes active congestion of the cranial circulation (acute exacerbation of a chronic inflammation, overindulgence in alcohol and tobacco, etc.). h. Disturbances in the blood and lymph circulation at the base of skull. 91

The experience of the author would indicate that pressure on the septum from hypertrophies which so often co-exist with sinus inflammations is one of the main causes of persistent headache associated with this disease. That many of the reported cases in which the pain was instantly relieved by the application of cocaine and adrenalin to the drainage passages were in reality relieved by removing the pressure from the septum seems to be beyond all reasonable doubt, as the following case will show:

E. B., 40 years, consulted me for persistent headache, which had troubled him for the past two years. Examination and subsequent treatments showed ethmoid hyperplasia on the left side which corresponded with the headaches. The mucous membrane of the inferior turbinate of the same side was polypoid degenerated posteriorly, encroaching upon the septum. I promised him complete relief after an operation, which would consist of removal of the diseased ethmoidal cells. He consented, and this operation was performed. After several days he reported for examination, still complaining of the pain, which apparently had not been influenced by the surgical procedure. This, however, I attributed to postoperative swelling. The ethmoid wound healed in a few weeks with no recurrence of the polypi, the headaches, however, persisting. I suggested that the hypertrophied mucosa of the inferior turbinate be excised. The patient was desperate and readily consented to anything in order to obtain relief. The mucous membrane was accordingly excised with a spoke shave with, much to my delight, immediate relief from this pain. The headache had not recurred several months after the operation. This case demonstrates only too well how, when certain sinus conditions are present which should be accompanied by headaches, we are apt to take too much for granted and promise results which, much to our embarrassment, fail to materialize.

Lack of Constancy.—In the chronic form of the disease headache is one of the most inconstant symptoms, the violence of the

⁹⁰a. Sluder: Vacuum Nasal Headaches with ocular symptoms only. Ann. Otol Rhin. and Laryng. March, 1912. 91. Grünwald: Die Lehre von der Naseneiterung, S. 11.4, 1896.

pain having apparently no relation to the severity of the disease. In certain cases the pain will be almost unbearable, yet the actual symptoms are insignificant; in others the headache is mild, yet enormous tissue changes have taken place in the sinus. Holmes 92 says we may have purulent inflammation of all the sinuses on both sides without the patient ever having suffered from pain at any time. The author has never observed such a case. Regarding the frequency of pain in sinus inflammation, Grünwald puts it at 100 per cent. in the acute forms, and 50 per cent. in the chronic.

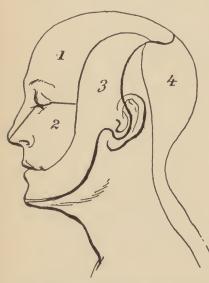

Fig. 30.—Distribution of the three branches of the trigeminus nerve. 1. Ophthalmic division. 2. Superior maxillary division. 3. Inferior maxillary division. 4. Occipital nerves.

Character.—Under this heading it must be borne in mind that we have mostly to deal with referred pain through the various branches of the trigeminus nerve. Fig. 30 will illustrate how this nerve supplies the various sinuses and the numberless ramifications of its branches.

The character of the headache varies between the sharp twinging of neuralgia 92n and a heavy, full, benumbed sensation (benommensein); often the pain is almost indistinguishable from ordinary trigeminal neuralgia. These conditions are frequently associated, the acute neuralgia being followed by a diffuse headache or, more often, by a sense of weight and fulness.

As a general rule, acute inflammation of a sinus is characterized by neuralgic pain in the affected cavity (frontal and maxillary); there may accompany this referred pain through the other nerve branches.

In chronic sinusitis the headache may take on any form, as has been noted above; however, one staple characteristic is always observed, *i.e.*, diffuse headaches from accessory sinus disease during recurrent attacks, cause pain in the same portion of the head. Treatment will, of course, influence the character and often the localization of this pain.

^{92.} C. R. Holmes: Head Pains Caused by Inflammation of the Accessory Sinuses of the Nose. Ohio State Med. Journ., Feb., 1906. 92a. Jobson: Trifacial Neuralgia from Nasal and Accessory Sinus Disease. Penna. Med. Journ., March, 1915.

Snow, ⁸³ Roe, ⁸³a and Sluder, ⁵³b have observed the occurrence of tic douloureux associated with sinus disease, especially sphenoiditis. These authors endeavor to prove the inflammatory condition of the sinus, the causative factor of the tic. Faulkner ⁹³c rejects this theory, stating that he seldom, if ever, found sinus disease to be a constant factor. My own experiences would bear out those of Faulkner.

Periodicity.—In certain cases intervals of complete rest are observed between the attacks of pain. Not infrequently headache manifests itself at a certain time of the day, lasting a few hours, then vanishing as quickly as it appeared, only to return at the same time the following day. The pain in these cases usually appears in the forenoon and lasts several hours. The term "sun pains" has often been falsely applied to this condition. In certain other cases of chronic sinus disease the patient may be relatively free from discomfort for days and even weeks at a time.

Variations in Intensity.—The head pain is intensified by constipation, straining at stool, stooping, sudden jarring, as jumping and lighting upon the heels, also by severe mental work and loss of sleep. As before mentioned, the indulgence in indigestible foods as well as alcohol and tobacco greatly contributes toward this cause.

Occasionally the pain and general feeling of distress in the head will become so great as to excite suicidal tendencies in the patient, 69,94 as the following case will illustrate.

M. R., 45 years, conductor, presented himself for examination with the history of considerable discharge from right side of nose, particularly in the morning, paroxysmal headaches, which sometimes became unbearable; constant feeling of fulness on right side of face and head. This condition had been present for several months and was gradually becoming worse, so that he could no longer sleep. He said that he had often been tempted to throw himself from the train, as the constant pressure in his head was beginning to affect his mind. Examination showed symptoms pointing to maxillary sinus involvement, and on exploratory needle puncture great quantities of greenish lumpy, and extremely fætid secretion were washed out, with complete and instant relief. The lavages were continued for several weeks and ultimately resulted in a cure.

Localization.—The general impression still seems to prevail that inflammations in certain sinuses will invariably cause pain

^{93.} Snow: Tic Douloureux and other Neuralgias from Intranasal and Accessory Sinus Pressures. N. Y. and Phila. Med. Journ., vol. 81, p. 68, 1905. 93a. Roe: Tic Douloureux from Sphenoidal Disease. Trans. Am. Laryng. Ass'n, p. 309, 1904. 93b. Sluder: Two cases of Tic Douloureux of Sphenoidal Inflammatory Etiology. Laryngoscope, p. 122, Feb., 1916. 93c. Faulkner: Tic Douloureux with Special Reference to Treatment by Alcohol Injections. Laryngoscope, March, 1919. 94. Grünwald (9), S. 112. 95. Kopetsky: The Relation of Headache, etc., N. Y. and Phila. Med. Journ., Dec. 2, 1905.

in definite localized areas of the head. This is really not the case, the exceptions far outnumbering the rule. However, individual sinuses seem to show some predilection for causing pain, or, at least, some sensatory disturbances in certain defined regions. The general idea of this phase of the subject can be obtained from Fig. 30, which shows the distribution of the trigeminus and the possibilities of referred pain from the sinuses to all parts of the face and head. Fig. 31 shows the regions which are more frequently affected from the individual sinuses. Thus, a dull pain

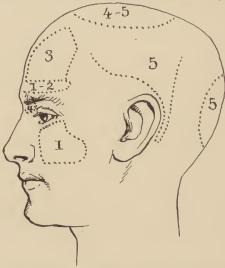

Fig. 31.—Schematic illustration of pain areas due to sinus disease. 1. Acute maxillary sinusitis 2. Acute frontal sinusitis. 3. Chronic frontal sinusitis. 4. Chronic ethmoidal inflammation. 5. Chronic sphenoidal sinusitis.

between the eyes should be significant of ethmoidal disease. This is usually accompanied by a sense of weight over the vertex.

Acute maxillary sinusitis, during some stage of its course, will often show neuralgic pain directly in the sinus. In chronic antral suppuration, curiously enough, the pain is often limited to the distribution of the supra-orbital nerve. Chronic frontal sinus inflammation is looked upon as the one sinus affection which invariably shows some form of pain as one of the necessary symptoms. While in the main this is true, nevertheless cases have been reported in which severe inflammatory changes in the sinus mucosa had occurred, yet the patient had never experienced the slightest discomfort. The pain, when present in this form of the disease, is apt to be limited to the supra-orbital region, and in typical cases

^{96.} Hajek: Kopfschmerz bei Erkrank, der Nase und der Nebenhöhlen. Wien. med. Presse, No. 11, 1899.

is remittent in type, sometimes almost indistinguishable from idiopathic supra-orbital neuralgia. During the remissions of pain a dull, heavy sensation frequently intervenes.

Inflammations of the sphenoid sinus can give rise to the most excruciating pain through the temples, extending into the mastoid process and even the middle ear and over the vertex, which, in the latter region, changes its character to a sense of heavy weight and oppression. This sinus, with the posterior ethmoid cells, also causes varying degrees of pain in the occipital region.

It must not be inferred that the above symptoms are invariable, for such is, unfortunately, not the case. An uncomplicated frontal sinus disease has been known to give rise to occipital pain, and a sphenoidal sinusitis to supra-orbital neuralgia. Generally speaking, however, the above can be considered as a close criterion of the various head pains lending themselves to differentiation which occur in accessory sinus inflammations.96a (For further details see Special Sinuses.) Yankhauer 97 calls attention to a point in diagnosis, in headaches of suspected sinus origin, which has been found valuable. Inhalations of steam will shrink the nasal mucosa. stimulate ciliary motion, and favor drainage from the sinuses by enlarging the passages; therefore, if a patient suffering from a chronic recurrent headache makes use of steam inhalations with even partial or temporary relief, it can definitely be stated that the cause of the headache lies in the nose or one of the nasal accessorv sinuses.

TENDERNESS OVER THE SINUSES.

This is of value as a diagnostic symptom when present only over the frontal sinus, very rarely the maxillary. The point of tenderness is not unlimited over the anterior wall, but confined to a small area on the floor of the sinus directly above the inner canthus of the eye. This is the point where swelling usually occurs, being the thinnest bony portion of the wall, and is often the seat of exquisite tenderness. This symptom, when present, is pathognomonic of frontal sinus inflammation, but comparison should always be made with the sound side to elicit the distinction, as in neurotic individuals false impressions may often be obtained.

Grünwald 91 has attempted to demonstrate that pressure between the eyes will often elicit points of tenderness in ethnoidal

⁹⁶a. Tibotson: Headaches of Sinus Origin. Position and Character. Practitioner Sept., 1918. 97. Yankhauer: The Drainage Mechanism of the Accessory Sinuscs. Laryngoscope, p. 518, 1908. 98. Kuhnt: Uber die Entzündliche Erkrankung der Stirnhöhle. Wiesbaden, 1895.

diseases. So far as the author is aware, this has not only remained unsubstantiated but has been denied by other authorities.⁶ Personally I have never been able to observe it in a single case.

PURULENT SECRETION IN THE NOSE.

The mere presence of purulent secretion in the nose is no more indicative of sinus disease than its absence is a proof that no sinus involvement is at hand. If, however, secretion reappears in the same spot shortly after being removed, the evidence is positive that a reservoir of purulent material is underlying, it being impossible for a circumscribed inflammation of the mucous membrane to secrete pus so rapidly in such an interval of time.

The classical symptom of sinus empyema is the presence and continued reappearance of pus in a particular locality of the nose (beneath the anterior third of the middle turbinate for anterior sinus disease, in the olfactory fissure and above the posterior end of the middle turbinate for posterior disease). This symptom, when actually present, is pathognomonic; unfortunately, however, it is often conspicuous by its absence, particularly so at the time of the morning examination. The repeated absence of purulent secretion in the nose, especially if there exists an authentic history of nasal discharge, should, therefore, not be taken as proof positive that sinus disease is not present, as the following case will illustrate:

H. K., 38 years, fireman, referred to me on account of nasal trouble. Patient complained of postnasal discharge, particularly in the morning; unpleasant subjective odor in the nose, which sometimes affected the taste and interfered with the appetite. Never had headaches or, in fact, pain of any kind in the head.

Examination: Slight hypertrophy of the anterior end of the middle turbinate on right. No sign of secretion even after the application of cocaine and adrenalin between turbinate and bulla. Left nares normal. The patient was treated expectantly for some time, but continued to complain of the old trouble. Finally an exploratory needle puncture of the antrum was made and, much to my surprise and relief, a large quantity of thick, creamy pus was evacuated, showing that this had been the seat of the trouble.

The particular point in this case is that at no time was the slightest objective symptom of sinus disease present. We had but two rather vague symptoms upon which to base a diagnosis: the postnasal discharge, which always occurred during the absence of the patient, and the cacosmia, which was, of course, purely subjective. Had it not been for the latter I doubt if the needle puncture would have been made, taking into consideration that the history of the amount of postnasal discharge depends largely upon the imagination of the patient. Under these circumstances, the disease would have remained undiscovered until chronicity had developed.

The explanation of the alternate presence and absence of secretion in the nose depends upon the position of the head, and principally upon the character of the secretion. It is an established fact that when the inflammatory exudate is thick and the ostium large, it is possible for the sinus to drain by siphonage so that the entire cavity will be emptied at one drainage. These phenomena undoubtedly occurred in the above case, so that when the patient was examined the sinus was undergoing the process of refilling, no traces of the old secretion remaining in the nose.

It has long been recognized by the older writers that diseased sinuses, particularly the maxillary and sphenoid, periodically empty themselves of the inflammatory exudate. Owing to the unfavorable situation of their ostia while the upright position is maintained, this usually occurs during the sleeping hours of the patient. The opposite is the case with the frontal sinus, for here the secretion accumulates during the night and may not escape until some time during the following afternoon. These conditions are undoubtedly closely linked with the exacerbations and sudden remissions of the headache which so frequently are associated with this disease.

The absence of secretion is also observed in the so-called closed empyema (pyocele). (See Pathology.) The amount of exudate secreted is variable, depending largely upon the stage and intensity of the inflammation. The quantity which escapes through the anterior nares is no criterion of the amount actually secreted, for only a small portion of the original may find its exit through these channels. In these cases the greater portion escapes through the choana and is either swallowed or hawked up and expectorated. In acute cases and acute exacerbations of chronic inflammations the secretion is more profuse.

Diminution of the secretion during the course of the disease is usually a sign of remission of the inflammation, but sometimes it is due to partial occlusion of the drainage passages with exacerbation of the disease; however, under the latter circumstances, the subjective symptoms are always intensified to such a degree that the diagnosis is unmistakable.

The consistency of the secretion may change from time to time, depending upon attacks of acute coryza, the state of the weather, etc. So far as the inconvenience of the patient from the secretion is concerned, it is seldom great unless the exudation be profuse. In the latter instance the constant discharge from the nose, with the

superinduced eczema on the lip and around the angles of the nose, proves a source of extreme annoyance and discomfort. There is usually a difference in the consistency of the secretion in acute and chronic disease. In the acute type it is not so organized and mixes with the irrigating fluid to form a milky mass, while in old chronic cases it forms balls and lumps which sink to the bottom of the liquid.

Cacosmia.—One symptom indirectly caused by the secretion, and when present is almost pathognomonic of sinus disease, is this subjective appreciation of an offensive odor in the nose. This is usually intensified by sudden sharp inspiration through the nostrils (sniffing). The cause of the condition is either the presence of some gas-producing bacteria (when the secretion is odorless) or from putrefaction of the secretion by saprophytic micro-organisms. Complete anosmia is not an uncommon symptom, especially if the olfactory fissure is closed by hypertrophies, purulent secretion, etc. The location of the secretion in the nose is due primarily to the position of the sinus ostium, secondarily to the position of the head, anatomical configuration of the nose as influencing the respiratory portion, pressure of hypertrophies and deviations of the septum.

Adhesion, capillary attraction, and siphonage play an important rôle in influencing the permanent location of the secretion after it has issued from the sinus ostium.* The action of these forces causing the secretion to lodge in atypical positions may lead one into drawing false inferences. Thus pus in the olfactory fissure is symptomatic of sphenoid suppuration. When the middle turbinate lies close to the septum, capillary attraction may draw the secretion from the hiatus around the turbinate into the olfactory fissure, presenting a symptom of posterior disease, when the pus, in reality, was secreted in one of the anterior sinuses. We should be, therefore, particular to always exclude anterior sinus inflammation in these cases before arriving at a final diagnosis.

CHANGES IN THE NASAL MUCOSA DEPENDING UPON SINUS DISEASE.

These may conveniently be divided into acute and chronic.

Acute.—In the first stages the mucous membrane presents the ordinary symptoms of acute inflammation, namely, hyperæmia and swelling, more or less general, depending upon the virulence of the attack. During this stadium the naris on the affected side is often bathed in thick, creamy pus.

^{*}Yankhauer's article (97) gives a detailed description of the mechanism of these forces.

The bilateral appearance of purulent secretion has been noted by some observers, even though the disease was confined to one side. In these cases the secretion came around by way of the nasopharynx, or a perforation existed in the septum.

As the acuteness subsides the inflammation tends to localize itself more and more in the regions of the affected sinus ostia—thus around the uncinate process and the anterior third of the middle turbinate for diseases of the sinuses, first series, and in the neighborhood of the spheno-ethnoidal recess and olfactory fissure for the second series. The mucous membrane, at this stage, assumes locally a more or less pale, semi-gelatinous consistency, often showing punctiform dots (sub-epithelial hemorrhages), which are particularly noticeable on the anterior end and lateral surface of the middle turbinate and the hiatus semilunaris.

Chronic.—In this form of the disease the inflammatory changes are localized to the regions where the secretion from the diseased cavities comes in direct contact with the nasal mucosa. These changes take the form of hypertrophies and atrophies. Curiously enough, at that point where the inflammatory exudate first makes its appearance in the nose, hypertrophies (polypoid and fibrous) are usually present, while farther below atrophy is often the rule. A common example of this is seen in hypertrophy of the middle turbinate and atrophy of the inferior, in conjunction with sinus suppuration.

THE RELATION OF POLYP FORMATION TO NASAL SUPPURATION.

Under certain conditions purulent sinus inflammation will give rise to the formation of mucous polyps in the nose. As a proof of this assertion I quote Zarnico, 99 who emphasizes the following facts: 1. Polyps are often situated around the ostiums of inflamed sinuses. 2. They recur after extirpation. 3. The recurrence is not prevented until the purulent process is cured. Lewis and Turner 23 write that nasal polyps occur more frequently in cases of associated sinus suppuration than in simple cases, particularly in ethmoidal disease.

Jacques 100 does not incline toward this theory, but believes there are numerous conditions which can give rise to the formation of these structures.

^{99.} Zarnico (29), S. 476, 1910. 100. Jacques: Nature, Causes et Traitement des Polypes. Rev. hebd. d. Lary., vol. 2, p. 525, 1903.

However, the exact status of this question remains to-day one of the most disputed points of rhinology.

Since Grünwald's ⁹¹ contention that all nasal polyps were practically pathognomonic of accessory sinus disease, to Uffenorde's ¹⁰¹ assertion that they have absolutely no relation *per se* to it, many opinions have intervened.

Although Grünwald has generally been given credit for the priority of associating polyps with sinus disease, in reality several authors had previously commented on this connection. Wepferi 102 probably first advanced this theory, based on his findings at the autopsy table. Bayer 103 also associated these two conditions in no uncertain terms.

Kaufmann,¹⁰⁴ one of the first modern writers on this subject, said that in many cases empyema of the maxillary sinus was the only cause for the polyp formation. Several years later Pröbsting ¹⁰⁵ stated that polyps on the processus uncinatus were pathognomonic for sinus suppuration.

So far as the actual pathological findings are concerned, in 86 per cent. of the inflammatory sinus disease Grünwald ¹⁰⁶ found polypoid hypertrophy, Kronenberg ¹⁰⁷ in 60 per cent., and Lewis and Turner ²³ 30 per cent.

Before endeavoring to show the actual relation between these connections it might be wise to briefly consider the theories of their pathogenesis as advanced by various authors.¹⁰⁸

Chiari 100 states they are due to chronic irritation of the mucosa from chronic catarrh or purulent inflammation of the sinuses. Grünwald or is of the opinion that they are the sequelæ of purulent inflammation of the sinus mucosa. Bosworth 110 advanced the theory that the starting point of the polyp was in an accessory sinus; an inflammatory process occurs which takes on something of a myxomatous character. The membrane becomes thick and of a soft, gelatinous consistency, and, on account of intracellular pressure, makes its appearance in the nose.

Alexander 111 says the actual cause of polyp formation is the inflammatory swelling with disturbances in the circulation.

^{101.} Uffenorde (7), S. 86. 102. Wepferi: Joh. Observ. de Affection Capitis Schapusii, p. 903, 1727. 103. Bayer: Beitrag zum Stndium u. zur Behandl., etc. Deutseh. med. Woch., No. 10, 1889. 104. Kaufmann: Ueber eine typisehe Form von Sehleim, etc. Monat. f. Ohrenhk., p. 13, 1890. 105. Pröbsting: Ueber die Entwickelung von Nase, infolge von Nebenhöhleneiterung. Verh. d. Vereins Süddeutsch. Laryng., S. 8, 1894. 106. Grünwald (91), S. 87. 107. Kronenberg: Schleimpol. d. Nase u. Naseneiterungen, S. 259, 316. Ther. Monatsl., 1897. 108. Yonge: Polypus of the Nose, p. 25, 1906, London. 109. Chiari: Krankheiten der Nase. S. 195, 1902, Wien. 110. Bosworth: Various Forms of Disease of the Ethmoid Cells. N. Y. Med. Johrn., p. 505, vol. 2, 1891. 111. Alexander. Nasenp. in Beziehungen zu der Empyemen d. Nebenhöhlen. Arch. f. Lary., S. 324, Bd. 5, 1896.

Hajek 112 writes that a continuing cause of polyp formation is purulent inflammation of a sinus.

It will be noted that all these authors give no pathological reasons for their deductions, but content themselves with making the mere statement that polyp formation can result from sinus disease. The actual pathological change occurring when the purulent secretion is brought into contact with the nasal mucous membrane has been described as follows: An inflammatory exudate occurs beneath the mucous membrane, stasis takes place in the vessels with transudation into the tissues and the formation of a polyp. 113 Heymann 114 is of a somewhat different opinion, and writes that the secretion causes an irritation to the smooth mucosa which results in the formation of inflammatory papules. Hyperplasia now occurs, which affects only certain of the granulations, and the resulting edema causes the formation of small polyps. Yonge 115 lays great stress upon the mechanical changes in the glands and says they undergo cystic degeneration by obstruction of the ducts, thereby forming the polyp.

The consecutive changes are as follows:

- 1. Chronic inflammation of the mucous membrane.
- 2. Dilatation of the glands.
- 3. Formation of projections on the infiltrated mucosa.
- 4. Increase of the ædema.
- 5. Formation of flat œdematous structures which become relatively constricted at the base and stretched until they constitute a pedicle.

The investigations of the author do not entirely coincide with the above findings, particularly those of Yonge in reference to the occlusion of the glands. While many cases show cystic gland formation, there is no reason to believe that this has been the sole cause of the hyperplasia.

The various stages of polyp formation from accessory sinus disease would seem to be:

- 1. Round-cell infiltration through the mucosa, resulting from the irritation produced by the secretion.
- 2. Arrangement of these leucocytes around the blood-vessels and glands, causing partial stasis and predisposing to the transv-

^{112.} Hajek: Warum recediviren Nasenpolypen. Wiener Med. Presse, No. 10, 1902. 113. Zuckerkandl: Anat. der Nasenhöhle. Wien, Bd. 2, S. 115, 1892. 114. Heymann: Handbuch der Laryngologie und Rhinologie. Die Nase, S. 788, 1900. 115. Yonge (108), p. 59.

dation of serum through the vessels into the surrounding tissues and occlusion of the glandular ostii.

- 3. Dilatation of the interstitial spaces of the connective tissue from the pressure of the exudate with polypoid hypertrophy.
- 4. Continued stasis of the blood and consequent outpouring of serum with gradual relaxation of the mucous membrane and true polyp formation.

These pathological observations may be true as far as they go, but they do not explain the fact that many cases of empyema run their course without the slightest vestige of polyp formation. Alexander 111 does not believe the outflow of pus over the mucous membrane is the single cause, but thinks the direct continuity of inflammation from the mucosa of the sinuses to that of the nose the most important causative factor. We must, however, remember that this causative factor cannot, in every case, be definitely determined, yet it is certain that the continued irritation from the inflammatory secretion at least exerts some predisposing influence for the formation of these structures.

Certain authorities 116 117 hold the opinion that nasal polyps may be the primary cause of a sinus empyema by occlusion of their ostii. This genetic relation, however, has not been sufficiently proven.

If one makes a brief retrospection of this subject it will be seen that polypi occur in a certain percentage of accessory sinus suppurations. It apparently does not depend upon which sinus is affected, although they occur more often with ethmoidal disease. (See Pathology of Ethmoid Labyrinth.) They often occur entirely disassociated with sinus suppuration, and *vice versa*. Why they occur in certain cases of sinus suppuration and not in others is as yet unexplained.

SOLITARY CHOANAL POLYPS.

These rather infrequent hyperplasias are usually single and grow to such a size that they practically occlude the greater part of the nasopharynx, often appearing well below the uvula (Plate 2a). Their resiliency and free mobility, as well as their color and density, allow them to be immediately differentiated from true naso-fibroma. The choanal polyp is of peculiar interest to us in that its origin is usually in the mucosa of one of two sinuses: the maxillary 1174 or

^{116.} Lichtwitz: Bresgen'sche Sammlung Zwangloser Abhandlungen aus dem Gebiet den Nasen, Ohren, Mund und Halskrankheiten. Halle, 1896. 117. Fischenitz: Discussion. Verh. Süddeutsch. Lary., S. 14, 1894. 117a. Killian: Ursprung der Choanalpolypen. Verh. Süddeutsch. Lary., S. 132, 1905.



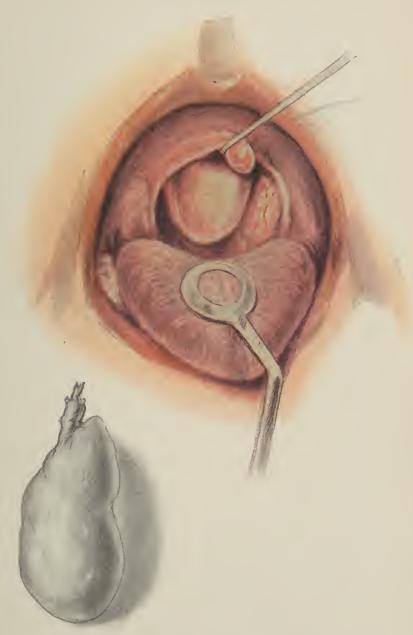

Large polyp extending into pharynx. Uvula retracted.



the sphenoid.^{117b} It is not necessary that these sinuses be purulently inflamed, as these polyps appear to have the same relation to them as ordinary ones do to the ethmoid in hyperplastic ethmoiditis. Citelli^{117e} believes their genesis due to an infection following which a portion of the mucosa becomes loose from the underlying bone between which a collection of serum forms. The mucosa becomes loosened in greater area until it begins to protrude into the nose through the natural ostium. In this manner the polyp is gradually formed. The following illustrates a case possibly of this origin:

A. B., seen in consulation with Dr. Ridpath. Anterior rhinoscopic examination presented a nasal cavity choked with polyps. On examination of the throat a large polyp was seen behind and hanging below the uvula (Plate 2a). This was freely movable in all directions, and only caused annoyance by its mechanical interference with the action of the soft palate. The operation consisted of removing the polyps in the anterior nasal chamber, when suddenly the patient gagged and expectorated the entire polyp with long pedicle into his hand (Plate 2a). It was afterwards noted that the remains of the pedicle were in the middle nasal passage near the pars membranacea and could be traced into the maxillary sinus.^{117c}

Choanal polyps have also been reported in children, although the condition appears to be a very rare one. One of these originating in the sphenoid sinus of a child, aged six, has been reported^{117d} in which no symptoms of infection or suppuration were present.

Other Changes in the Mucosa Depending upon Sinus Disease.

Eczema of the nasal vestibule, particularly were confined to one side, is an indication of an increased unilateral discharge, and should immediately call attention to the sinuses of that side. Eczema of this character often persists for years until the concomitant sinus empyema is discovered and cured, the presence of which had hitherto not even been suspected.

ERYSIPELAS.

The precise relation of this disease to sinus affections seems to be a mooted question. Some authorities consider erysipelas as the primary lesion; others believe that it is secondary, being due to subsequent infection following the irritation from the secretion. Both theories appear, under certain circumstances, to be correct, as proven by the observations of Weichselbaum (erysipelas primary) and Hajek (empyema primary), but it is probable that empyema is responsible for the erysipelatous outbreak. (See Ætiology.)

¹¹⁷b. Kubo: Ueber die Sphenochoanalpolypen. Arch. f. Lary., Bd. 27, S. 213, 1913. 117c. Baum: Two cases of Naso-Pharyngeal Polypus originating in the Maxillary Sinus. Laryngoscope, p. 180, March, 1918. 117d. Moore: Choanal Polypus Originating in the Sphenoidal Sinus of a Child Aged Six. Proc. Royal Soc. Med. Sec. Laryng., March, 1917. 117e. Citelli: Ueber eine neue Krankheit der oberkieferhöhle. Arch v. f. Laryng., S. 37, 1920.

Partial and complete anosmia are due to two causes: (1) mechanical (from occlusion of the olfactory fissure by hyperthrophies, secretion, etc.), or (2) peripheral (from pathologic degeneration of the olfactory cells in the mucous membrane due to the constant irritation from the secretion). The later condition results from posterior ethmoid or sphenoid disease.

CHANGES IN THE MUCOSA OF THE UPPER RESPIRATORY TRACT. THE NASOPHARYNX AND PHARYNX.

In acute forms of sinus affection these structures usually remain unchanged. Only in those cases of extreme virulence is a hyperæmia and swelling of the pharyngeal mucosa present. The chronic forms of sinus empyema are frequently associated with pharyngeal disturbances. These are of two varieties: 1. Pharyngitis sicca. 2. Pharyngitis lateralis (granular or hyperplastic).

Pharyngitis Sicca.—This form of the disease does not differ essentially from the ordinary variety of sclerosed pharynx. One symptom, however, when present, is very suggestive of sinus involvement, particularly posterior; that is, accumulation of thick, tenacious secretion on the postpharyngeal wall, which is particularly difficult to dislodge, even with a cotton mop.

The form of dry pharynx which accompanies sinus disease is differentiated by the fact that it seems to assume its greatest intensity high up in the nasopharynx and gradually disappears in the depths below the pharyngeal pillars; however, no sharp line of demarcation is to be noted. True atrophy of the mucous membrane occurs in this form of the affection. The epithelial changes are due to the drying of the secretion on the mucosa.

Pharyngitis lateralis is characterized by a definite area of inflammation on the lateral wall of the pharynx behind the posterior pillar of the tonsil. The breadth of the inflammatory tract may vary from the mere streak to the size of an ordinary lead-pencil. This form is frequently seen in posterior ethmoidal and sphenoid suppuration, although the backward flow of pus from any of the sinuses can give rise to the condition. It is caused by the constant flow of purulent secretion over the certain tract at the juncture of the posterior and lateral pharyngeal walls. Uffenorde¹¹⁸ lays particular stress upon the importance of this form of pharyngitis in relation to accessory sinus empyema.

LARYNGEAL AFFECTIONS.

These are not an infrequent accompaniment of sinus suppuration and are probably caused by the constant bathing of the parts with the secretion which has flowed backward into the pharynx. The inflammatory changes in the mucosa are always found on the posterior laryngeal wall and evidence themselves by hyperæmic swellings of the aryepiglottic folds and arytenoid cartilages. In severe cases the posterior third of the vocal cords is affected, with more or less ædema of the ventricular bands. This ædemic infiltration is often so great as to seriously interfere with the mobility of the structures of vocalization.

Various degrees of hoarseness seem to be the predominant laryngeal symptoms. This disturbance of vocalization is due to two causes. 1. The swelling and ædema of the arytenoidal region, causing mechanical interference with the motions of the vocal cords. 2. Tiring of the extrinsic muscles by the constant hawking and attempts to clear the throat of the inspissated secretion. Some form of pain, or, at least, of irritation, is also usually located in the larynx.

It occasionally happens that the sore throat and laryngeal symptoms (hoarseness, etc.) are the only subjective symptoms present, and on this account alone has the patient sought medical advice, never having the slightest intuition that the exciting cause of his discomfort lay in one of the accessory sinuses. The following case will illustrate the point:

This hoarseness may even simulate acute pulmonary tuberculosis (which was apparently substantiated by the X-ray) * and be treated as such until purulent secretion was discovered issuing from the posterior ethnoid and sphenoid sinuses. Appropriate measures were instituted to establish proper drainage and æration with the prompt disappearance of the hoarseness and all pulmonary symptoms. 118a

F. D., physician, consulted me for a sore throat which had been annoying him for several months. He also complained of recurrent attacks of hoarseness which always occurred toward evening, and particularly after exceptional vocal usage or sudden changes in the weather. No other history was obtainable except that of a moderate coryza.

Examination of the lary'nx showed a mild type of subacute laryngitis, arytenoids somewhat swollen and engorged, vocal cords moderately hyperæmic, otherwise normal. Nose apparently normal in spite of the history of coryza. The usual treatment for laryngitis was instituted and continued for some time, with no appreciable change in the condition. One morning he chanced to speak of the cold in his head which he could not rid himself of, and I suggested that perhaps he had some sinus trouble, although none of the usual symptoms were present. An exploratory needle puncture of the maxillary sinus was proposed, to which he readily acquiesced. The right antrum was first punctured and lavaged with negative results; however, as soon as the needle was introduced into the left sinus and air injected, a bubbling sound told the presence of secretion.

On washing out the sinus a large quantity of heavy, ropy pus was expelled from the cavity. This treatment was continued until the cavity discontinued to secrete, which required only a few lavages. The pharyngeal and laryngeal symptoms showed immediate improvement and gradually disappeared without further treatment.

Grünwald¹¹⁹ lays particular stress on this point and says: "An examination of a patient with chronic laryngeal affection must be considered incomplete until the exact condition of the nose and nasopharynx has been thoroughly investigated."

PHARYNGEAL AFFECTIONS.

The symptoms resulting from pharyngeal disturbances depending upon sinus disease are either those of attacks of angina, often occurring as a result of infection of the tonsillar lacuna from the secretion, or those caused by the chronic pharyngitis. In the latter instance the symptoms are occasioned by the continual irritation of the drying secretion, causing constant hawking and rasping and resulting in the exquisitely irritable pharynx which is so often encountered in patients suffering with accessory sinus disease.

Bronchial symptoms, asthma, bronchitis Lichtwitz, 120 Hartmann, 121 Hajek⁶), bronchiectasis (Lichtwitz, 120 Krauss, 122 Mullin 122a), and emphysema (Uffenorde⁷) have been from time to time reported as complicating accessory sinus empyema.

Gastric disturbances^{123,124} are not infrequent accompaniments of sinus suppuration. These range from slight eructations of gas to active nausea and vomiting, and undoubtedly result from the constant swallowing of the purulent secretion, with reabsorption of ptomaines.¹²⁵ Vomiting may also occur from the irritation produced by continued efforts to dislodge the dried secretions in the nasopharynx.¹²⁶

REMOTE LOCAL SYMPTOMS.

Dizziness and Vertigo.—These manifestations are a frequent accompaniment of sinus suppuration. Dizziness is often more marked on stooping over to pick up something from the ground or on sudden motions of the head. In severe cases it may occur whenever the pa-

¹¹⁸a. Myers: Hoarseness eaused by thyro-arytenoid interni parersis with symptoms simulating acute pulmonary tuberculosis due to a sinus infection. Laryngoscope. Dec. p. 720, 1919. 119. Grünwald (91), S. 97. 120. Lichtwitz: Die Eiterungen der Nebenhöhlen der Nase und ihre Folgezustande in anderen Körpertheilen. Bresgens Sammlung. Bd. 1, No. 7, 1895. 121. Hartmann: Zur Casuistik der Highmorshöhlenempyeme. Deutsch. med. Woch., No. 50, S. 1026, 1889. 122. Krauss: Arch. f. Lary., Bd. 13, S. 45, 1902. 122a. Mullin: The Accessory Sinuses as an Etiologic Factor in Bronchicetasis. Ann. of Otol. Rhin. and Lary., Sept., 1921. 123. Storck: Gastrie Disturbance Due to Diseases of the Frontal Sinus. New Orleans Med. and Surg. Journ., vol. 59, p. 547, 1907. 124. Zabel: Eiterüberschwemmung des Magendarmeanals aus Nasennebenhöhlenempyem, etc. Deutsch. med. Wochenschr., Bd. 36, S. 797, 1910. 125. Scherer: Salzsäueremangel bei Nebenhöhleneiterungen. Verh. deutsch. Laryngologen, S. 147, 1907, Dresden. 126. Uffenorde: Behandlung u. diagnostichen Symptomen. Zeitschr. f. Artzliehe Fortbildung, No. 12, 1909.

tient makes any attempt at locomotion.¹²⁷ Vertigo may suddenly manifest itself while the patient is at rest, sitting and reading. It is usually but of momentary duration, although it may be so severe as to excite nausea and even vomiting. Reclining at full length will usually terminate these attacks.

PSYCHICAL AND INTELLECTUAL DISTURBANCES. 128

These occur more particularly in the chronic form of the disease and manifest themselves as all kinds and conditions of symptoms referable to disturbed mental equilibrium. They begin in a mild and insidious manner, the patient usually having occasional lapses of memory and slight mental wanderings while the mind is concentrated on business affairs. As time elapses and the disease wears on, these symptoms become more and more pronounced, until a decided effort to concentrate the mind is required, which naturally results in disinclination to any form of work requiring mental effort. Unless the disease is checked at this point, the condition will steadily progress until a state of neurasthenia prevails, the patient exhibiting alternate periods of excitability and moroseness, a peculiar antipathy toward friends, especially immediate relations, variable temper, marked indolence and carelessness in dress and general appearance, great mental depression, melancholia, and even suicidal tendencies. 129 The relative severity of these symptoms appears to depend upon the condition of drainage, as they are always relieved by permanent ventilation of the sinuses. They are also accentuated by the exacerbations of the headache, and many authors consider that these are directly responsible for their appearance.

Grünwald ¹³⁰ believes that the chronic sinus suppuration influences the brain by disturbing the lymph circulation at the base of the cranium. Robertson ¹³¹ considers the reflex vasomotor stasis of blood in the meninges to be the exciting cause. One would be inclined to place the blame on the reabsorption of toxins through the sinus walls into the cerebral circulation; however, as Hajek ¹³² well puts it, "One cannot definitely explain the exact nature of the disturbances of the brain function in these conditions." It is, however, certain that no tangible anatomical changes occur, as the psy-

^{127.} Skillern: Ein Fall von Geschlossenen Empyemen u. s. w. Zeitsch. f. Lary., S. 337, Bd. 1, 1909. 128. Ziem: Ueber Beziehung d. Nasenkrankheiten z. Psychiatrie. Mon. f. Ohren., S. 482, 1897. 129. Stucky: Some Mental Symptoms Due to Disease of the Nasal Accessory Sinuses. Lancet-Clinic, Jan. 19, 1907. 130. Grünwald: Lehrbuch, S. 115, 1896. 131. Robertson: Headache from Non-Suppurative Inflammation of the Accessory Sinuses. Journ. Am. Med. Assn., March 5, 1904. 132. Hajek (6), S. 24.

chical alterations, for the most part quickly vanish after thorough drainage is established.

Personally the author is of the opinion that certain of these mental disturbances (phychologic) bear no more relation to the sinus affections than a corresponding disease in any other part of the human economy. That they occur with greater frequency in the sinus inflammations cannot be gainsaid, but how often does the gynæcologist, for example, encounter precisely the same condition among females afflicted with ovarian and uterine affections! It is the corporeal condition, not the specific disease, that provokes these manifestations.

GENERAL SYMPTOMS.

RHEUMATISM AND RHEUMATIC PAINS.

It has now been definitely established that local infections, even though so slight as not to attract attention to themselves (roots of teeth, tonsils, etc.), can be the direct and sole cause of rheumatoid affections of muscles and joints in remote portions of the body. This has also been established in connection with the sinuses, particularly so in obscure ethmoid and sphenoid disease. It is probably due to toxins eliminated by the infecting micro-organism as improvement is usually noted immediately after the focus of infection is removed. 132b

FEVER.

Fever is always present with acute inflammation and acute exacerbations of chronic affections, but exhibits no especial noteworthy characteristics. The sudden rise of temperature in chronic inflammation is indicative of toxic reabsorption through the sinus walls or of a pending and severe complication, such as rupture, into the neighboring parts.

CIRCULATORY DISTURBANCES.

These range from slight acceleration of the pulse, disassociated with any increase in temperature, to an actual condition of general congestion. The former condition, though there may be no increase in the blood-pressure, seems to affect the veins of the head as well as the arteries, and I have often noted the unwonted prominence of the superficial temporal veins in patients during this period of congestion. The symptoms of this condition consist in flushing of the face, acceleration of the pulse occlusion of the affected, and often both, nares, prominence of the superficial veins of the temple and forchead, visual disturbances and general irritability of the individual. They may occur at any time, but are usually synchronous with the occlusion of drainage.

¹³²a. Thompson: An unusual Infection From Ethmoiditis. Laryngoscope, p. 643, 1917. 132b. Rochester: Sinusitis as a Source of Systemic Infection. Journ. Ophthal. and Oto-Laryng., Aug. 1917. 132c. Williams: Latent Sinusitis in relation to systemic infections especially with reference to rheumatoid arthritis. Journ. Laryng., July, 1919.

A marked predisposition to sleeplessness is often coincident with the period of congestion. Actual insomnia, while often present, does not seem to play as important a rôle as the restless, dreamy sleep, which seems to possess no refreshing qualities, consequently the sufferer finds himself in no condition to attend to his ordinary business affairs on arising in the morning.

NERVOUS DISTURBANCES.

General nervousness in connection with sinus disease is only to be expected with the symptoms described above, and should be viewed merely as one of the constituents of the general symptomcomplex. One of the commonest of these is a feeling of great weakness which suddenly appears and totally incapacitates the individual while present. Periods of depression sometimes so severe as to border on melancholia are not uncommonly associated with chronic sinus disease. The patient is seized with sudden attacks of great depression, during which he is sullen, morose, and extremely apprehensive, often exhibiting particular antipathy towards members of the immediate family circle. This, is, perhaps, more marked in chronic frontal sinusitis than all of the other cavities combined, with the possible exception of the sphenoid; indolence and intolerance toward mental work of any description are practically always associated with these periods of depression, so that the patient is unable to follow his usual occupation.

Albuminuria and even acute nephritis ¹³³ have been found to be directly associated with and probably dependent upon purulent sinus disease. In the event of these two occurring simultaneously the cause of the headaches might be obscured when albumen is found in the urine. Under these circumstances, it is wise to treat the sinus condition and the kidney affection as separate entities in order to give the patient the benefit of the doubt and clear up the conditions at the earliest possible moment. This is but another argument in favor of early urinalysis in all cases of suspected sinusitis.

SEXUAL APPARATUS.

Inflammation of the sinuses often exercises a marked influence over the sexual function. In ordinary cases there is a marked deterioration, while in the severe cases it may be totally abolished.

DIAGNOSIS—FIRST SERIES.

When a patient presents himself for examination, and a sinus disease is suspected, our first thought will be to examine for free

^{133.} Keiper: Frontal Sinusitis a Probable Cause of Acute Nephritis. Laryngoscope, p. 449, 1917.

pus in the nose. We will suppose, then, in the middle nasal passage pus is seen coming down between the bulla and middle turbinate. Now the all-important point is to ascertain whether this secretion is the overflowing of a reservoir or merely due to circumscribed inflammation of the mucous membrane. This is readily distinguished by merely wiping it away with a cotton mop. If it reappears within a few moments a larger quantity is somewhere concealed, as it is manifestly impossible for the nasal mucosa to secrete such a quantity in so short a time. This is, therefore, one of the principal steps in the diagnosis, namely: not the mere presence of pus in the nose, but its continued reappearance after wiping away is a positive symptom of sinus disease.

We must bear in mind that purulent secretion in the nose can be caused by several conditions, such as foreign bodies, mucous surfaces in apposition (polyps, hypertrophies, etc.), adenoids, atrophic rhinitis, tuberculosis, syphilis, and malignant tumors. Of these the only condition that is liable to be confounded with sinus disease is polyp and hypertrophic formation associated with secretion. As these are often dependent upon one another, they require particular mention. (See Relation of Polyps to Empyema.)

We have thus far demonstrated to our own satisfaction that purulent secretion is present in the middle nasal passage which reappears shortly after removal. Our next step is now to ascertain which particular sinus or sinuses of the first series are secreting the pus. For this purpose we first turn our attention to the maxillary sinus, and for the following reasons: a. It is more frequently affected than the others. b. It is situated at the lowest portion. c. It is reasonably easy of access. A canual is bent, corresponding to the side affected, and an attempt is made to find an accessory ostium, which occurs in about ten per cent, of all cases. This will probably fail. The normal ostium should then be sought for, but this also usually miscarries. There remains but one method of ascertaining whether pus is present in the maxillary sinus, and that is by needle puncture. (See Maxillary Sinus.) This being accomplished, we will suppose that a quantity of purulent secretion appeared in the basin. We are now sure of one point, i.e., pus was present in this sinus. Our next thought is to learn whether the inflammatory product has been secreted by the maxillary mucosa, or whether the antrum had merely acted in the capacity of a receptacle for pus which had been secreted in one of the overlying sinuses. As it is impossible to determine this offhand, the patient is requested either to wait or return in an hour or two for further examination. If at the end of that time distinct traces of pus are noted beneath the middle turbinate, we can definitely say that one of the sinuses higher up (frontal or anterior ethmoid) is affected.

We have thus far learned that the maxillary sinus contained pus and that either the frontal or ethmoidal, or both, may be secreting. To further facilitate our diagnosis, it is wise to refract the middle turbinate toward the septum by means of the long Killian speculum, or, better still, a long, dull instrument such as used for a submucous resection of the nasal septum. (See Frontal Sinus.) In this way we procure much more room and are better able to judge the conditions existing between the uncinate process and the bulla. An attempt should now be made to introduce a sound into the frontal sinus, and, if this succeeds, to bend a cannula after the curve of the sound and blow air into the cavity, keeping the eye on the highest visible portion of the cannula for the appearance of pus.

If the introduction of the catheter fails, it will be necessary to infract or resect the anterior end of the middle turbinate. (See Frontal Sinus.) The presence of polyps or hypertrophies may prevent further access to the frontal sinus, under which circumstances it will be necessary to remove these before a probe can be introduced into the sinus cavity. The frontal sinus is now washed out, and if pus in an appreciable quantity is expelled we can state with certainty that this cavity is diseased and has secreted the purulent material, for it cannot act as a reservoir for another sinus on account of its high situation. Our findings are now as follows: Frontal sinus diseased; maxillary sinus contained pus, and

ethmoid unexplored.

It is now an easy matter to differentiate whether the maxillary sinus is actually diseased or not, for after the drainage passages of the frontal have been cleared by resection of the middle turbinate the secretion finds its way into the nose instead of being directed backward into the ostium of the maxillary sinus, consequently after a few days of treatment to the frontal sinus, on making a needle puncture of the maxillary, it will be found empty. If, however, secretion is continually found in the latter, we can definitely determine the condition confronting us by the following experiment: After thorough lavage of the maxillary as well as the frontal, a pledget of cotton is inserted into the superior portion of the hiatus in such a manner as to exclude all secretion coming down from above. After a period extending from several hours to one day, depending upon the profuseness of the secretion, the nose is again examined. If no pus is to be found beneath the pledget of cotton, it is probable that the maxillary is healthy. Needle puncture will positively determine the correctness of this supposition. If, however, pus is seen below, the maxillary is either diseased or the secretion has leaked through the cotton. On removal of the plug the secretion from the frontal immediately descends into the nose.

Differentiation between frontal sinus empyema and suppuration of the anterior ethmoidal cells is more or less of a rhinological nicety. When, however, the bulla alone is affected, the secretion appears farther back in the hiatus, because the ostium is situated in the angle where the middle turbinate joins the bulla and not at the lowest portion of the latter. As a matter of fact, it is now generally conceded that when frontal sinus disease exists the anterior ethmoid cells (infundibular cells) are similarly affected. As the therapy in both instances is practically the same, further differentiation of these subjects would seem superfluous.

DIAGNOSIS—SECOND SERIES.

Recalling the positions of the sphenoidal and posterior ethmoidal ostia, we shall at once see that any secretion from these sinuses must appear in either one of two places: a. The olfactory fissure. b. In the choana above the posterior end of the middle turbinate. Supposing, then, pus was seen in the olfactory fissure between the middle turbinate and septum, which returned immediately after removal, what would be our first step in ascertaining its source? We know that normally the anterior wall of the sphenoid is hidden from our view by the middle turbinate, and is only visible under certain conditions. (See Anatomy of Sphenoid.) As it is essential that we first learn whether the sphenoid is secreting, an unobstructed view of the ostium is required. For this purpose one makes use of the long Killian speculum, endeavoring to push aside the middle turbinate, thus widening the olfactory fissure. In the majority of instances this will not give us a satisfactory view of the spheno-ethmoidal region.

We must now attempt to introduce a sound into the ostium, not only for the purpose of ascertaining its position but to facilitate the subsequent introduction of a cannula. Suppose our attempt has been successful and we have washed out the cavity and brought away a considerable quantity of pus: are we in a position to make an accurate diagnosis? Absolutely, no. We have merely demonstrated that the sphenoid sinus contained pus, but we can not state with certainty whether the purulent material was secreted by the mucosa of the sinus or whether it is afterwards infiltrated into the cavity. We are not even certain that the sphenoid contained pus, for, the ostium being invisible, none was seen issuing therefrom, and it is possible that the accumulation was washed from the region of the spheno-ethmoidal fissure.

PLATE 2 B.



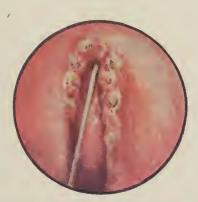

View through the nasopharyngoscope of the sphenoidal region. Sound penetrating ostium of sphenoid sinus. Granulation around ostium, pus exuding below point of sound.



A most useful instrument to use at this point is the nasopharyngoscope. By its aid we can not only guide the point of the sound into the ostium of the sphenoid sinus, but in many instances actually see the purulent secretion as it exudes from the sinus. The region of the posterior ethmoidal cells can be equally well examined by turning the instrument and obtaining the proper focus. (Plate 2b.)

Following the lines already established, *i.e.*, when in doubt to follow the secretion to its source, nothing remains but to remove all structures interfering with this procedure, viz., posterior half of the middle turbinate. This being accomplished, the nasal portion of the sphenoidal wall, with the ostium, is usually visible. We are now in a position to make the following observations. Bearing in mind that it is possible to have the following conditions in this locality: (1) sphenoidal empyema, (2) posterior ethmoid empyema, (3) combined empyema, (4) pyosinus in the sphenoid—how will we proceed to differentiate?

We will assume that pus is seen exuding from the ostium of the sphenoid; a cannula is introduced and the cavity thoroughly cleansed. The patient is allowed to remain near by, either reclining on his back or in a sitting posture with the head bent backward, for twenty to thirty minutes.

In this position the ostium of the sphenoid is at the top of the sinus, so that no escape of the secretion can take place.

After this time an examination is made, and if no purulent secretion is found on the anterior sphenoidal wall we can be reasonably sure that the posterior ethmoid cells are not affected. Sometimes, however, this experiment fails, the time being too short to allow the secretion to form. If this proves to be the case, we make use of the following procedure: The sphenoid cavity being cleansed. the ostium is firmly plugged with a pledget of cotton, not hesitating to widen it with a curette if found to be necessary. If, on examination the following day, no secretion is seen outside of the cotton, and, on removing the plug, pus spurts out of the ostium, a positive diagnosis of uncomplicated sphenoidal empyema is apparent. If the purulent material is seen on the outside and, on removal and lavage, no more is obtained from the sphenoid sinus, we can be sure that the posterior ethmoid cells are affected and the pus found earlier in the sphenoid had oozed in from these cells. Suppose, however, pus was present on both sides of the cotton plug: then we

are either dealing with a case of combined empyema, or our plug of cotton has leaked. It is always wise, under these circumstances, to make consecutive pluggings until it is settled beyond all doubt that secretion comes from both cavities.

Pyosinus in the ethmoid as a result of suppuration in the sphenoid is not possible, except to a very limited degree, on account of the anatomical configuration of the parts. A spheno-ethmoidal cell situated above the sphenoidal wall may become infected and render more difficult the diagnosis. In such a case the purulent material would appear continually on the sphenoidal wall, yet the sinus itself would be free. This is merely another instance of following the secretion to its source in order to clear up the diagnosis. Hajek (S. 336) reports such a case. In conclusion, it is only necessary to emphasize that the secretion must be followed to its source before a correct diagnosis can be reached. This is often a matter of days and even weeks, and speaks very forcibly against the probability of making reliable diagnosis by a single, superficial examination.

Diagnosis by Means of (1) Transillumination, (2) Röntgen Ray, (3) Suction, and (4) Tuning-Fork.

TRANSILLUMINATION. 134, 135, 136, 137, 139, 140

The rationale of this method is to place a small electric lamp in such a position that the rays of light will penetrate the sinus, thus permitting one to obtain an idea of the internal conditions. For this purpose an absolutely dark room is required; where this is not feasible, a dark cloth covering the head of the patient and operator, such as used by photographers, may be substituted.

Maxillary Sinus.—A small electric lamp is placed in the patient's mouth and the current applied until the face is luminous. (Plate 3.) This will also illuminate the maxillary sinuses. If one sinus remains decidedly dark and the other light, we assume that some affection is present in the dark sinus which excludes, to a

^{134.} Heryng: Die Elektr. Durchleuchtung der Highmorshöhleshohle beim Empyema. Berlin klinische Wochenschr., Nos. 35, 36, 1889. 135. Ziem: Durchleuchtung oder Probespulung die Kiefer und Stirnhöhle. Berlin klinische Wochenschr., No. 24, 1891. 136. Vohsen: Zur Elektr. Beleuchtung und Durchleuchtung etc Berlin klinische Wochenschr., No. 12, S. 374, 1890. 137. Davidsohn: Die Elektr Durchleuchtung der Gesichts Knochen. Berlin klinische Wochenschr., Nos 27, 28 1892. 138. Kelly: Suppuration in the Antrum of Highmore Glasgow Med. Journ., Feb. 1892. 139. Cobb: Transillumination of the Nasal Accessory Sinuses during Acute Coryza. Sec. on Laryn., Trans. A. M. Assn., p. 172, 1902. 140. Caldwell: Transillumination of the Accessory Sinuses of the Nose. New York Med. Journ., Nov. 4, p. 528, 1893.

PLATE 3.



Transillumination of maxillary sinus. Right side normal. Left side diseased.



greater or lesser degree, the light. The dark shadow is, of course, in direct ratio to the density of the affection. In addition to direct transillumination of the anterior sinus wall, light in the pupil, 137 translucency of the infra-orbital region, 134 and susceptibility of the patient toward the light of the lamp on the sound side, 138 have been advanced as particularly diagnostic for empyema of the maxillary sinus. Unfortunately, however, one can place but little reliance on these findings, for the following reasons: (1) The bony structures through which the rays of light must pass (palatal process of superior maxillary, lateral nasal wall, and walls of antrum) may be unlike in thickness and density. (2) The maxillary sinuses may be of unequal size. (3) The light may not be held directly in

the centre of the roof of the mouth. The importance of this is at once manifest if one moves the lamp around the mouth and compares the changes in the intensity of the light on both sides. These disadvantages can be considerably overcome by using the following technic:

Coolidge's Method.—Instead of placing the lamp in the centre of the mouth, it is inserted in the gingivo-buccal fold above the last molar teeth, as far posterior as possible. The light rays thus penetrate the external antral wall, which is considerably thinner and broader than the inferior (Figs. 36 and 39). The



Fig. 32.—Method of holding the lamp against the inferior wall of the frontal sinus for transilluminating.

the inferior (Figs. 36 and 39). The lamp is applied first to one side, then to the other, and the difference in illumination noted. This method will often give positive findings after the usual one has failed, and should always be included in the ordinary methods of transillumination.

In doubtful cases I have often been greatly assisted in examining the inner nares in the dark room under the transillumination. It is surprising the difference in the illumination between the lateral nasal wall of the diseased and healthy side. Even though some doubt is present during ordinary transillumination, a comparison or the lateral nasal walls, through the nasal speculum under transillumination, will often clarify the diagnosis. On the diseased side that portion beneath the inferior turbinate appears quite dark when compared to the opposite side and in some cases the shadow will be

quite as marked in the middle nasal passage. It would seem, at least in my hands, that this test when positive is one of the most reliable ones at our disposal to determine the presence of purulent material or thickened mucosa within the maxillary sinus.

Frontal Sinus.—A metal cover is placed over the lamp so that the rays will escape only at the tip. The end of this is applied firmly against the floor of the frontal sinus at the inner angle of the eye, care being taken to exclude all light from escaping. (Fig. 32.) The best instrument to use is the double lamp, so that comparison can be made without changing. The current is now applied and the two sides compared. If one appears considerably lighter than the other, it is presumed that the side remaining dark is diseased.

Ethmoid Cells.—It has been contended that the anterior ethmoidal cells are subject to transillumination so that reliable conclusions may be deducted. It have never been able to satisfactorily obtain this result although attempted on every possible occasion. It would seem that this has been now more or less generally abandoned.

The early writers considered transillumination a most important and reliable adjunct to our means of diagnosis, which, however, later results have failed to justify. It has now been shown that iregularity in the thickness of the bony walls will lead to all sorts of errors in diagnosis. Purulent secretion is frequently of unlike consistency, some being perfectly opaque, some throwing a well-defined shadow. The value of transillumination from the author's personal stand-point may be briefly stated as follows. It should only be used as an adjunct to the diagnosis; thus, if maxillary sinusitis is suspected, we will say, on the left side, and on transillumination a distinct shadow is cast over this portion of the face, we can assume that the disease is probably present. I would not perform a radical operation on this assumption alone before substantiating the diagnosis by needle puncture.

With the frontal sinus the circumstances are somewhat different. It is impossible to make a needle puncture in this cavity, so that more reliance must, of a necessity, be placed on the transillumination. Even here an external operation is not justified on the results of this test alone, and not until the presence of disease has been corroborated by all other means of diagnosis at our command should we attempt any radical operative procedure.

^{141.} Robertson: Electric Light in Antral Disease. Journ. of Laryngology, p. 64, 1892. 142. Ruault: Note sur un signe de la suppuration des cellules ethmoidales ant. Arch. de Lary., p. 41, 1893. 143. Onodi transilluminated and applied the X-ray to 1200 frontal sinuses and traced the outlines on the external surface. Many of these were afterward chiselled open. It was most interesting to note the differences in the findings by transillumination and the actual sizes of the cavities. Die Stirnhöhle, S. 22, 1909.

THE RÖNTGEN RAY.*

The Röntgen ray has, of later years, become a considerable factor in rhinology, especially in the accessory sinuses. It has gradually developed from merely an agent to ascertain the size and contour of these cavities to one of considerable worth in determining their internal pathological conditions.

The best results thus far obtained have been with the superficial sinuses (frontal, anterior ethmoid, and maxillary). The posterior ethmoid and sphenoid are not always successfully skiagraphed, but there is every reason to believe that these will also be accessible as our technique becomes more and more perfected. It has been supposed that the pus contained in the sinus was responsible for the shadow appearing on the plate. This has been refuted by Chisholm¹⁴⁴ in a number of interesting experiments with gelatin capsules filled with pus, blood, water, etc.

It has also been shown that liquids from thick pus to clear water, after being injected into the sinus, show about the same shadow density.144a,144b

He reaches the conclusion that the swollen mucosa exercises a greater influence in causing the shadows than the character of free secretion in sinus. This has been substantiated by Albrecht, 145 who found no change in the skiagraph after syringing out an antrum which was full of pus. This however, is subject to qualification, as the same author was able to produce a distinct shadow by injecting purulent secdetion into an antrum which previously had shown perfectly clear. It would then seem that, while extensive tissue changes are more amenable to skiagraphy than free secretion, nevertheless, both exercise a given amount of influence on the plates.

Coakley146 thinks skiagraphy may prove a valuable aid in determining our method of treatment, as in a small sinus we may expect good results from the intranasal method, while in a large

^{144.} Chisholm: Skiagraphy in the Diagnosis of Frontal Sinusitis. Annals of Otology, Rhinology and Laryngology, p. 979, 1906. 144a. Caldwell: Skiagraphy of the Accessory Sinuses of the Nose. Am. Quarterly of Roentgenology P. 1908. 144b. Beebe: Skiagraphie Diagnosis of Nasal Accessory Sinuses. Journ. Oph. Otol. and Laryng., p. 319, 1915. 145. Albrecht: Die Bedeutung der Rontgenographie für die Diagnose der Nebenhöhlenerkrankungen. Arch. f. Lary., S. 179, Bd. 20, 1908. 145a. Lemere: The Diagnosis and Treatment of Latent Antrum Disease. Ann. Otol. Rhin. and Laryng., p. 88, March, 1920. 145b. Ballenger, H. C.: A Study of One Hundred Cases of Suspected Chronic Nasal Accessory Sinus Disease with a Report of the X-ray Findings. Ann. Otol. Rhin. and Laryng., p. 894, 1919. 146. Coakley: Skiagraphy as an Aid in the Diagnosis and Treatment of Diseases of the Accessory Sinuses of the Nose. Ann. Otol., Rhin. and Laryn., March, p. 16, 1905.

*See the symposium on the use of the Roentgen ray in rhinology Burger, Gradenigo, Killian, Seherer. Trans. 1st Int. Lary.-Rhin. Cong., p. 229-277, Vienna, 1908.

sinus with recesses, partial septa, eac., an external operation will probably be indicated.

Lemere^{145a} classifies shadows on the X-ray plates as—Clear, Questionable, Cloudy and Opaque. In all cases, he uses four exposures from different angles and if the cloudiness in one or more sinuses is constant, the diagnosis is established.

Ballenger, H. C.^{145b} says certain conditions can modify the density of the shadow other than products of inflammation within the sinus cavity such as:

- 1. Asymmetry of the bones forming or containing the sinuses.
- 2. Inequalities in thickness of the bones of the face.
- 3. Angle from which the exposure is taken.

Perhaps the sign of greatest diagnostic significance is when blurring is noted of the sinus outlines which are faint and inclined to be indistinct rather than sharp and clear.

Frontal Sinus.—In this cavity the X-ray is of inestimable value in determining its height and depth before operating. Not only is the exact size obtained, but also the presence of recesses, partial septa, projections, etc. We can also note if an orbital ethmoid cell lies posteriorly or laterally, thus minimizing the possibility of confusing one of these with the posterior or meningeal wall of the sinus. In this way foci of suppuration may be disclosed and promptly eradicated which otherwise might escape unobserved, to the subsequent detriment of the cure.¹⁴⁷

The skiagraph is absolutely reliable only when the disease is unilateral, as when both sinuses are affected comparison cannot readily be made. Every case is a rule unto itself, therefore a standard of comparison cannot be resorted to. As a rule, unilateral shadows are diagnostics for disease. Coakley¹⁴⁶ and Killian¹⁴⁷ place the greatest reliability in them, and claimed that subsequent operations have always substantiated the presence of disease whenever these shadows were distinctly outlined on the plates. Albrecht,¹⁴⁵ however, reports a case and publishes the skiagraph where the negative shows a distinct shadow over the frontal sinus which, on being opened, was found to be quite healthy. These negative results are the exception, and we must expect them to accasionally appear in the natural course of events.

In ascertaining the exact pathological condition of the sinus, the results have not been so successful. At the commencement of

^{147.} Goldman and Killian: Beitrag zur klinischen Chirurgie, Bd. 54, 1907.



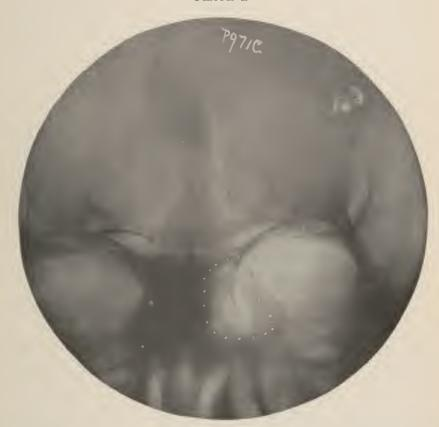

Röntgen ray photograph showing position of sphenoid sinuses. Right sinus filled with bismuth paste shows dark. Left sinus light, extent shown by dotted line.



a sinus disease where the mucosa is but slightly engorged the results may be absolutely negative, but where extensive tissue changes have occurred, particularly granulation and polyp formation, the shadows may be so marked that these inflammatory hypertrophies are often outlined in their entirety. It is often difficult, and even impossible, to state with certainty whether the shadow is due to purulent secretion or to hyperplasia of the mucosa. The intranasal findings should guide one in determining this question. It is of importance to remember that not only the anteroposterior, but the lateral aspect as well, should be taken when the frontal sinus is examined.

Anterior Ethmoid Cells.—It seemed to have been the general consensus of opinion that the skiagraphical findings, so far as these cells are concerned, were of absolute reliability. Coakley¹⁴⁶ layed especial stress upon this point, and Killian¹⁴⁷ went so far as to differentiate whether the severity of the disease was greater in the ethmoid or the frontal, from the comparison of the shadows. Albrecht¹⁴⁵ says that, while the results are not to be exclusively trusted with the frontal, nevertheless, with the ethmoid every dependence can be placed upon them. The assertions of these three authorities have invariably been borne out by their operations.

This does not entirely coincide with our experiences during the past decade. In the majority of instances, reliable conclusions can be drawn from the shadows in the anterior ethmoidal region but occasionally we have been disappointed during the operation to find but little evidence of pathologic changes that were apparently so well marked on the negative. It is therefore, wise not to operate on these findings alone but rather to corroborate them by other exposures as well as to confirm the diagnosis as far as possible by clinical manifestations.

Maxillary Sinus.—The same holds true here as for the frontal sinus; however, it is of much less importance, owing to the other means of diagnosis, which requires less delay or inconvenience (needle punctures). There are two points, however, which are of the utmost importance: 1. Its ability to discover the precise relation of the roots of the teeth to the floor of the antrum. 148 2. The presence as well as the size and shape of neoplasms (cysts, sarcoma, etc.). Under the first heading we may be able to discover the cause of the antral suppuration and shape our treatment accordingly, and under the second it is often possible to ascertain,

by the configuration and extent of the tumor, whether it is operable, and, if so, how much tissue it will be necessary to remove.

Posterior Ethmoid and Sphenoid.—These cavities were considered outside the limits of the X-ray, so far as diagnostic purposes were concerned, it was not until Spiess,¹⁴⁹ and later Pfeiffer,¹⁵⁰ by utilizing a new photographic position, were able to obtain satisfactory negatives of these deep-lying sinuses. By placing the plate under the chin and the light on the vertex they were able to distinguish with considerable certainty the pathological condition of the mucosa of these cavities. Dr. G. E. Pfahler and the author¹⁵¹ have experimented along these lines with moderately satisfactory results, as the condition of the sinus mucosa both before and after the operation was ofttimes clearly discernible. The position and relations of the sinus are clearly shown in Plates IV and V.

However, the posterior ethmoid cells and sphenoid sinus have not proven as amenable to the X-ray as the more superficially placed sinuses. It has been definitely shown that pus, and even polypoid tissue^{151a} can be present with practically no shadow on the plate.^{151b,151c}. In reading and interpreting a plate of this region perhaps the most important sign is not so much the actual density, as the sharpness or the individual ethmoid cells as, to my mind, a blurring of the septa between the cells is much more indicative of the presence of a pathological process than the gross appearance of the actual shadow.^{151d} Substantiation and re-substantiation with successive exposures should be made before deciding upon extensive operative procedures either intra-nasal or otherwise in this region. This is, also, the opinion of other observers.^{151e,151f,151g}

BIER'S HYPERÆMIA AS APPLIED TO THE NASAL SINUSES.

This form of treatment has been applied to the nose for diagnostic as well as therapeutic purposes. 152,153 In order to diagnose

^{149.} Speiss: Röntgenuntersuchungen der oberen Luftwege in Atlas, etc. München, 1909.

150. Pfeiffer: Eine neue röntgenographische Darstellung Methode der Keilbeinhöhlen. Arch. f. Laryn., Bd. 23, S. 420, 1910—151. Skillern and Pfahler: The Roentgen Ray as an Aid to the Diagnosis of Disease of the Sphenoid Sinus. Trans. Am. Lary., Rhin. and Otol. Soc., p. 14, 1912.—151a. Culp: Diseussion. Penna. Med. Journ., p. 555, May, 1921.—151b. Chase: Roentgen Rays in the Diagnosis of Sinus Disease.—Iowa State Med. Iourn., Dec. 1920.—151c. Dean: Paranasal Sinus Disease in Children. Univ. of Iowa Studies, p. 18-19, April, 1921.—151d. Skillern: The Present Status of Skiagraphic interpretation as an adjunct in the Diagnosis of Catarrhal Affections of the Aceessory Sinuses.—151c. Levy: Nasal Aceessory Sinus Disease. Diagnosis. Trans. Am. Laryng., Rhin. and Otol. Soc., p. 494, 1920.—151f. Boot: Diseussion to Dutrow. Trans. Am. Acad. Ophth. and Oto-Laryng., p. 294, 1920.—152. Sondermann: Eine neue Methode zur Diagnose und Therapie der Nasenerkrankungen. Münch. med. Wochenschrift, Jan. 3, 1905.—153. Lewis: Negative Pressure as a Therapeutie Agent in Disease of the Nasal Aceessory Sinuses.—Trans. Am. Acad. Oto-Laryng., p. 346, 1908.



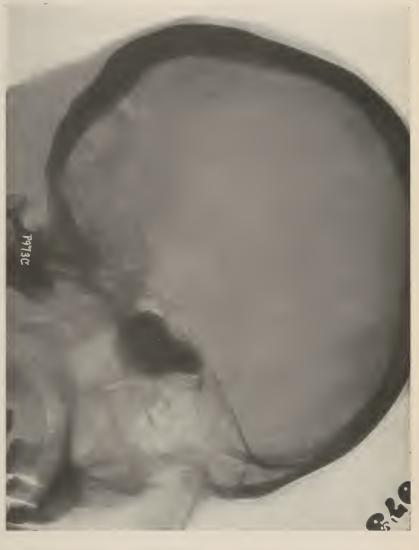

Röntgen ray photograph showing lateral position of sphenoid sinus.



sinus disease the nose is first thoroughly lavaged in order to remove all free secretion. The bulb is then placed in one nostril and, while the patient continuously articulates the letter K, suction is applied. The rationale of this procedure is to form a negative pressure, thus drawing any existing secretion from the ostia of the sinuses.

If a large quantity of free pus is now found in the nose, the diagnosis of sinus disease is made. To corroborate this finding, the suction should be reapplied on the following day, and, if the result is identical, our diagnosis is assured.¹⁵⁴

With posterior ethmoid and sphenoid disease the secretion appears in the choana. While this method seems to be based on sound theoretical grounds, nevertheless, practically, it often leads to disappointment. Not only has this been the experience of the author, but of others^{155,156} as well. The difficulties appear to be the inability of certain patients to completely close off the choana, and, even when this is successful, the period of time of actual suction seems to be too short to draw much of the secretion out of the sinuses. In justice to the method, however, it must be admitted that in the hands of those skilled in the technic reliable diagnostic conclusions may be adduced.^{156a}

THE TUNING-FORK.

It has been shown that if a tuning-fork be sounded and placed over the root of the nose in the median line, the sound will be heard in the ear corresponding to the side on which the accessory sinus disease is present. Whether this is due to general inflammation of that side, embracing the eustachian tube, or to the purulent secretion and thickened mucosa forming better bone conduction, is not stated. In our opinion, both of these conditions may be regarded as the essential factors. The test is most striking in pansinusitis of one side, although with maxillary and sphenoid disease positive results are obtained. Too much reliance, however, should not be placed in any one of these measures, and they should only be used as a means to the end, to corroborate rather than to make the diagnosis.

^{154.} Sondermann: Weiterer Erfahrungen mit meinem Nasensauger. Arch. f. Lary., S. 425. 155. Uffenorde: Kritische Bemerkungen über die Sondermannsche Saugmethode, etc. Münch. med. Wochenschrift. June 12, 1906. 156. Tilley: Trans. 1st Internat. Laryngo-Rhinological Congress, p. 221, Vienna, 1908. 156a. Brawley: Demonstration of the Suction Method in Diagnosing Sinus Disease. Laryngoscope, p. 530, 1906. 156b. Glas: Ein neues diagnostisches Hilfsmittel zur Empyemdiagnose. Verh. III Inter. Laryn.-Rhin. Kongress, S. 296, 1911. Berlin.

TREATMENT.*

The treatment of a given case of sinus disease depends upon a great many conditions. Not only the precise stadium of the disease, but the individual symptoms present are the keynote upon which to base our therapeutic or operative efforts. Take, for example, two cases of acute sinusitis, one pursuing a mild course, the other presenting every evidence of impending cerebral or orbital complications. The first may be treated expectantly, but with the latter prompt and energetic means must be applied. This will also hold good for chronic cases. On the other hand suppose two individuals suffered from a sinus disease of like intensity. One, being of neurotic temperament, suffered more than the other, who was of phlegmatic disposition. Here, too, different treatments are clearly indicated, therefore the entire question of the treatment of sinus disease resolves itself according to the symptoms presented by that particular case. In order to more clearly define our position, it is necessary to divide sinusitis into acute and chronic.

Acute. 157—When a patient presents himself for treatment with the mucous membranes of the nasal tract hyperæmic and engorged, headache, fever, and all the symptoms of an acute inflammation, we must necessarily accept that the mucosa of the sinuses are sympathetically affected, for such is, indeed, the case. We must endeavor to ascertain if this affection of the sinuses is causing more symptoms than would naturally be attributed to it. How shall we obtain this knowledge? Mere inspection by anterior rhinoscopy is useless, because the parts are so engorged that little inference can be drawn, though we find quantities of pus in the nasal chambers. We must put the nose in the best possible condition to examine the drainage passages of the sinuses. A hot normal salt solution should be used and the nose thoroughly lavaged, after which a twenty per cent. solution of cocaine to which have been added a few drops of a 1/1000 solution of adrenalin, applied with a cotton mop until the parts have been shrunk as much as possible. This will often not be very much, on account of the extreme turgescency of the mucosa; however, a certain amount of shrinkage always occurs, and this in itself will frequently occasion the

157. See Symposium on Treatment of Acute Inflammation of the Nasal Accessory Sinuses, with Discussion. Hubbard et al. Trans. A. L. A., p. 290, 1905.

^{*}Under this heading we shall not consider sinus disease complicating or accompanying any of the acute exanthemata, but rather a disease, per se, which is independent of any constitutional disturbance, and is present either by surviving the causative factor or by spontaneously originating in its present form.

greatest relief to the patient, if the sinuses are not seriously affected.

Our next step is to ascertain whether the sinuses are secreting pus. In the first stage of acute sinusitis this will not occur, as the mucosa, though hot and turgid, is dry and almost glazed. The secretory stage is the next step in the process of inflammation. We will now accept that the primary inflammatory stage has passed and the residue of inflammation has settled in one or more of the sinuses. We note thick, creamy pus in the middle turbinate passage and perhaps in the olfactory fissure, which immediately reappears on wiping away. What is our first step in the treatment? Shall we confine the patient to bed? Certainly, if it is possible, which in all probability will not be the case. If, however, the headache and general disturbances are severe, this will in itself usually suffice to influence the patient to obey our instructions. We now have two main objects to attain: (a) to keep the patient comfortable, and (b) to allay the inflammation. The first part is carried out by keeping the drainage passages as clear as possible. This may be accomplished in several ways.

First by applying a strong solution of cocaine and adrenalin at least twice daily, and, after the parts are thoroughly contracted, to douche the nose with a hot saline solution—as hot as can be conveniently borne. This latter has two principal actions: the first to wash away any superfluity of cocaine, thus preventing its being absorbed into the general system, and secondly, to relieve the engorgement of the sinus mucosa. Between treatments deep inhalations through the nose every two hours of Menthol dr. 1. Tr. Benz. Comp. Oz. 4. Two tablespoonfuls to half pint of boiling water will usually suffice to keep the nose clear. The menthol and heat act as a stimulant and depletory on the swollen and inflamed mucosa, causing an increased flow of secretion with reduction of turgescence. In this way the drainage passages are gradually opened, thus allowing the pent-up secretions to escape, the sinus mucosa to become medicated with the vapor, and the pressure symptoms (headache, congestion, etc.) to be relieved. That these inhalations reach the sinus mucosa has been proved by the experiments of Caldera. 157a

Dogs were used in which the frontal sinus was opened by removing a large portion of the anterior wall in one piece. Litmus paper (both red and blue) was placed within, the bone replaced, and the sinus closed. Ammonia or an acid was

¹⁵⁷a. Caldera: Experimentelle Untersuchungen über das Eindringen von Gasen, Dämpfen und Zerstaübten Wasserigen Lösungen in die Nasennebenhöhlen. Arch. f. Laryng., Bd. 28, S. 130, 1914.

introduced by means of a special atomizer into the nose. On reopening the sinus the litmus paper was found to be discolored, the intensity of which depended upon the length of time the atomizer had been used. In further experiments he was able to sterilize sinuses in eight days which he had infected through the anterior wall. The sinuses of the control dogs remained infected.

The nares may be lightly plugged with cotton impregnated with menthol. Headache is best controlled by appropriate doses of one of the coal-tar derivatives.

Direct irrigation of the sinus should not be attempted, as it is of very doubtful benefit, and the irritation to the tissues around the ostium caused by the introduction of the catheter far counterbalances any good effects which might accrue from the lavage. The second object is to allay the inflammation. This is accomplished both by local and general treatment. When practicable, the electric-light head bath, ¹⁵⁸ consisting of several incandescent lights, which are made to shine directly upon the face of the patient, the eyes being protected, may be used to considerable advantage. The rationale of this method is to produce an active hyperæmia, which acts in the same manner as heat applied to any acute inflammation. Sweating is promoted to enforce the action of the hyperæmia by the administration of 7½-15 grs. aspirin half an hour before the electric-light bath.

Negative pressure.—This form of treatment has recently been advocated as a therapeutic measure in sinus disease. 158a In the beginning I was rather impressed with its apparent possibilities which, unfortunately, later results failed to justify. There is no question that a certain amount of purulent secretion hidden in the nose can be brought to light, but it is extremely improbable that the quantity evacuated from a diseased sinus will have much influence upon the ultimate course of the disease especially in chronic cases. I have used this method where the maxillary sinus was filled with pus and succeeded in drawing a considerable quantity into the nose continuing until no more appeared, then as a control test by making a needle puncture and lavage, was able to obtain at least twice the original quantity evacuated by the suction. It probably has its greatest value in old ethmoid infections in which operative interference is not warranted followed by thorough lavage with sterile saline solution. In secretion pent up within the frontal sinus, despite the favorable location of the ostium, evacuation is difficult

^{158.} Killian: Die Behandlung der entzündlichen Erkrankungen der Nasennebenhöhlen. Deutsch. med. Wochenschrift, p. 721, April 20, 1911. 158a. Coffin: Non-Operative Treatment of the Accessory Sinuses. Laryngoscope, p. 832, Dec. 1915.

and for the most part unsatisfactory with suction applied as general negative pressure to the nares.

Sphenoidal conditions would appear to react even less to this form of treatment.

As a diagnostic means in obscure cases one may obtain their first clue pointing to a diseased condition of a certain sinus or group of ethmoid cells.^{158b}

GENERAL TREATMENT.

Calomel, one quarter grain every hour until the bowels move freely. Sweating is of value, provided it is profuse and carried out immediately.

The usual custom of administering hot alcoholic drinks to cause diaphoresis is strongly to be condemned in patients suffering from sinus disease. Alcoholic invariably adds fuel to the fire by causing congestion of the cranial circulation. Coffee and tobacco act in a similar manner but in a milder degree.

After the calomel has acted, Spts. Ammonia Arom., gtts. 30 every hour, is given for ten hours, after which the following is prescribed:

Sodii Salicyl.

Quinia Bisulph.....aa Gr. 30

Pulv. Doveris......Gr. 15

Misce et Fiat Capsulæ No. 15.

Sig. One capsule every two or three hours.

This formula is not a new one, and has been used for years with excellent results.

LOCAL TREATMENT.

Ice-cold compresses over the forehead, eyes and temples. Hot fomentations, as advocated by some authors, may be substituted if the cold proves disagreeable, but better results are invariably secured, so far as we are concerned, with the former, and they are more acceptable to the patient. In this way it is usually possible to cure the acute attack in from 48 to 72 hours. If, in spite of our treatment, the inflammation progresses and the symptoms become dangerous, it will be necessary to resort to a surgical procedure, the severity of which will depend upon the virulence of the disease.

Acute exacerbations of chronic inflammation are to be treated precisely as though acute, otherwise the indications are somewhat different.

¹⁵⁸b. Discussion on Negative Pressure as a Therapeutic Measure in the Treatment of Sinus Disease. Coffin, Coakley, Faulkner, Dwyer, etc. Sec. on Laryng., N. Y. Acad. of Med. Laryngoscope, p. 882, Dec. 1918.

Chronic Inflammation.—The treatment of chronic suppuration, in the absence of urgent symptoms, will depend largely upon the individual. Teachers, selling clerks, governesses and the like, who depend more or less upon their employers, will find it to their disadvantage to be continually treating and blowing their nose, as many people are not only prejudiced but actually fear contagion from them.

In these cases something radical is demanded. On the other hand, individuals who are not dependent upon æsthetic niceties may in the absence of subjective discomforts, allow a pus-producing sinus to remain neglected for years until the advancement of the disease forces them to seek medical attention. These, however, are only generalities, and, to be precise, we must again make use of a hypothetical case.

Suppose an individual applied for treatment with a mild case of chronic sinusitis, moderate headache, purulent discharge, etc., with occasional acute exacerbations. We are here dealing with a new condition from the acute variety, namely, permanent pathological tissue changes in the sinus mucosa, with occasional obstruction to drainage. Our indications here are (1) to facilitate drainage, and (2) to restore the mucosa to its normal condition. It would be absurd to confine the patient to bed with the same medication as applied to the acute condition unless, of course, an acute exacerbation was present. Our first thought would be to enlarge the drainage passages to their fullest extent by clearing them from all hypertrophies, polypi, etc., and, if necessary, even to resect the septum should a marked deviation occur toward the diseased side. After this has been accomplished, we must direct our attention to the sinus itself by frequent lavages, thus cleansing the mucosa from all detritus. If the symptoms show improvement under this procedure, it should be continued ad infinitum. If, however, no improvement is noted, the indications for operation lie with the patient himself. If he considers that he is but slightly inconvenienced with his affection, and fears no complication, there is nothing more to be said. If, however, he demands to be freed from his complaint, it is our duty to perform the least severe operation that we deem, to the best of our knowledge, will suffice to bring about a cure. If any form of complication threatens, or we note that the disease is beginning to prev on the patient's mind, an operation more or less radical in its effect is absolutely indicated.

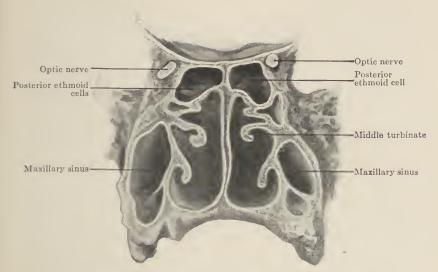

Fig. 33.—Relation of the optic nerves to the posterior ethmoid cells. (After Onodi.)

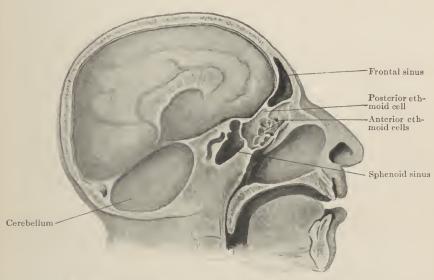

Fig. 34.—Relations of frontal, sphenoidal and ethmoidal sinuses to the brain.



VACCINE THERAPY, 159,160,161

The rationale of this form of treatment is to raise the general resisting power of the body against the particular organism that is causing the local suppuration. This is accomplished as follows: Under the strictest precautions to prevent contamination, a sterile sound is introduced into the diseased sinus and a culture made on blood-smeared agar. A definite solution of a pure culture of the dead microorganism is made and a certain amount of this injected into the patient. The frequency of the injections is guided largely by the symptoms.

The value of this method in sinus disease is questionable for the following reasons: Acute inflammations exhibit a marked tendency toward spontaneous recovery and if proper treatment is instituted a cure will almost certainly result. The majority of chronic cases are associated with mixed infection, therefore, when the culture is plated, how can one decide which particular organism is causing the suppuration? To make a vaccine of the mixed culture is unscientific and will lead to no satisfactory result. It will be seen then that treatment along these lines is largely a matter of conjecture.

The indications for this treatment are not many, but still there are cases in which it should be tried. 1. In any case of chronic sinusitis that resists the ordinary treatment and in which a pure culture of the infecting micro-organism is obtained. 2. In old chronic frontal sinusitis which did not improve under intranasal treatment yet were not of sufficient severity to warrant an external operation. 3. In cases of chronic ethmoidal suppuration which did not entirely heal after a more or less complete exenteration.

In the first class much success can confidentially be expected from vaccines but unfortunately pure cultures in chronic cases are the exception, therefore are seldom met with. Under the second category, I have treated a number of cases, some of which finally came to an operation, others improving and disappearing from view. While great hopes need not be entertained, nevertheless, the patient should always be given the benefit of the doubt and the treatment faithfully carried out until improvement is noted or there can be no further question that it is unavailing.

In the latter class I have occasionally obtained success after all local means had failed, but it must be remembered that this condition presents one of the most stubborn in the whole realm of sinus diseases as it is ofttimes most difficult to ascertain the secretory source of that omnipresent pus which invariably is present in the operated area. It is of no small comfort to fall back on vaccine therapy but energetic and persistent use of the naso-pharyngoscope and sound ultimately followed by the curette will bring more permanent satisfaction to both doctor and patient than the unlimited use of the vaccines.

Complications.

The great importance attached to complications resulting from accessory sinus disease, as shown by the investigations of recent years, makes it desirable to briefly review the topographical anatomy of these structures. (For minute relations see Anatomy of the Individual Sinuses).

This consists in: 1. The relation of the sinuses to the orbital

^{159.} Levy: Vaccine Therapy in Rhinology and Oto-Laryngology. Ann. Otol., Rhin. and Lary., March, p. 187, 1909. 160. Birkett and Meakins: The Value of Vaccine Treatment of Chronic Inflammatory Disease of the Accessory Sinuses of the Nose. Laryngoscope, p. 851, 1910. 161. Brawley: Auto-vaccines in Nasal Accessory Sinus Infection. Laryngoscope, p. 877, 1910.

cavity. 2. Their relation to the optic nerve. 3. Their relation to the brain and adnexa.

1. Relation to the Orbital Cavity.—The frontal Sinus adjoins at the junction of the superior and internal orbital walls. (Figs. 18, 19.) The ethmoid cells form a large portion of the internal lateral wall (Fig.15), and the maxillary sinus is in direct relation with the inferior wall (Fig. 19), the roof of the sinus forming the floor of the orbital floor of the orbital fossa. One can easily presuppose how purulent material from the sinuses transgressing these boundaries would penetrate into the various orbital areas.

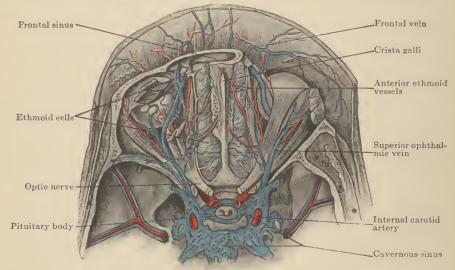

Fig. 35.—The veins of the orbital, ethmoidal and sphenoidal regions from above downward (after Toldt).

2. Relation to the Optic Nerve.—It will be noted that the optic nerve is in close relation to the sphenoid sinus and posterior ethmoidal cells, only a thin layer of bone often separating the two structures. (Fig. 33.)

Unfortunately no constant relation exists between these structures. Sometimes the optic nerve lies in close proximity to the sphenoid and one or two cells of the posterior ethmoid labyrinth and in other specimens several mm, of dense bone separate them. Onodi¹⁶² and Loeb¹⁶³ have made extensive researches in this connection. When the frontal sinus extends backwards into the lesser wing of the sphenoid empyema of this sinus can also affect the optic nerve.

3. Relation to the Brain.—The posterior wall of the frontal sinus covers a considerable portion of the anterior lobe of the brain. The ethmoid cells lie directly beneath the olfactory bulbs

^{162.} Onodi: The Optic Nerve and the Accessory Cavities of the Nose. Ann. Otol., Rhin. and Lary., March, 1908. 163. H. W. Loeb: A Study of the Anatomic Relations of the Optic Nerve to the Accessory Cavities of the Nose. Ann. Otol., Rhin. and Lary., June, 1909.

and the anterior hemispheres, while the sphenoid sinus borders on the optic chiasm, pituitary body, internal carotid and cavernous sinus. (Fig. 34.)

4. Vessels and Nerves.—The ethmoid veins and arteries course intracranially for a short distance. A direct communication also exists between the veins and lymphatics of the nasal mucosa and dura. It has also been shown that a considerable portion of the venous blood from the anterior sinuses finds its way into the ophthalmic vein through the supra-orbital, frontal and ethmoid veins. (Fig. 35.)

CAUSES OF COMPLICATIONS.

These may be divided into: (1) anatomical; (2) pathological.

1. Anatomical.—a. The intimate connection between the sinuses and neighboring organs (eye and brain) through the medium of the emissary veins.

Veins of the frontal sinus anastomose with the longitudinal sinus.

Veins of the ethmoid empty into the superior, sometimes inferior ophthalmic

Veins from the ethmoid anastomose with veins of the dura.

Veins of the sphenoid anastomose with the cavernous sinus.* Killian¹⁶⁴ demonstrated connection between the vessels of the sphenoid sinus and the sheath of the optic nerve by means of injections of silver.

b. By the presence of defects in the bony walls separating these structures.

Maxillary: Defects occur in the superior or orbital wall, but rarely cause complications.

Frontal: Dehiscence is not infrequently noted in the orbital process. When this occurs the mucosa of the sinus is in actual contact with the dura; when the defect is in the orbital plate the peri-orbital tissues impinge directly on the sinus mucous membrane. The posterior wall may also be defective.

Ethmoid: Defective formation is most frequently noted in the lamina papyracea, thereby favoring the formation of orbital abscess.

Sphenoid: Defects, when present, always occur in the superior or lateral walls and seem to appear more frequently than defects in any of the other sinuses, as shown by the numerous cases reported. (See Sphenoid Sinus.)

^{*}The minute anatomy of the circulatory system of this region is well presented by Holmes. Diseases of the Nasal Accessory Sinuses and Their Relation to Pathological Changes of the Eye and Orbit. Trans. Am. Lary., Rhin. and Otol. Soc., p. 227, 908.

164. Killian: Die Thrombophlebitis des oberen Längsblutleiters nach Entzündung der Stirnhöhlensehleimhaut. Zeitsehr. f. Ohrenhk., No. 37, S. 343, 1900.

2. Pathological.—a. Stagnation of secretion in the sinuses through obstruction to free drainage. 165, 166, 167

Hajek 168 lays considerable stress upon this causative factor and says the obstruction to the free outflow need only be relative to cause threatening symptoms, especially if it is of long duration.

b. Infection by an especially virulent micro-organism (streptococcus pyogenes). While certain micro-organisms would appear to play an important rôle in the ethology of complications following sinus disease, it must not be overlooked that other predisposing factors favorable to the growth and increasing virulence of the infecting germ are usually present; therefore, the complication often results from a combination of circumstances rather than any one given condition, for this reason: complications occur much more frequently in chronic than in acute inflammations.

MANNER OF OCCURRENCE.

- 1. By Continuity—Dehiscence.—Gerber 169 says the purulent inflammation of the mucous membrane, under favorable circumstances, is able to cause breaking down and ulceration of bone.
- 2. By Contiguity.—a. Direct extension. b. Phlebitis. c. Lymph-channels. d. Metastases. e. Nerves.
- 3. Mechanical (pressure).—Mucocele, pyocele, and hyperplasias.
- 1. By Continuity—Dehiscence.—When an actual defect in the bone is present the sinus mucosa lies in direct apposition to the covering of the adjoining organ (eye and brain), thus presenting the best possible medium for the transmission of the infection.
- 2. By Contiguity.—a. Direct extension of the inflammation occurs in the following manner: The mucosa of the sinus breaks down under the purulent process with the formation of a subperiosteal abscess and osseous necrosis. The necrotic bone allowing the passage of the pyogenic bacteria causes an extradural abscess on the cerebral side which results either in meningitis, cerebral abscess, or sinus thrombosis.

Extension by contiguity may also occur with no apparent inflammatory bone changes in the osseous walls separating the two

^{165.} Bryan: Chronic Empyema of the Frontal, Ethmoidal, and Sphenoidal Regions. Am. Journ. of Med. Sciences, p. 416, vol. 124, 1902. 166. Sicard: Complications endocraniennes des Sinusitis Frontales. These de Toulouse, 1905. 167. Martin: Ueber die Bedeutung des Verschlusses der Ostien bei entzündlichen Erkrankungen der Kieferhöhle. Mon. f. Ohrenhk., S. 62, 1905. 168. Hajek (6), S. 396. 169. Gerber (78), S. 158.

cavities, except some slight discoloration. The microscopic investigations of Ortmann,¹⁷⁰ Hinsberg,¹⁷¹ and Hajek ¹⁷² show, however, that the bone in these instances was not only hemorrhagic, but infiltrated with numerous diplococci from the infected sinus. As these cases all ended fatally, the investigators were able to demonstrate the actual connection between the diseased sinus and the cerebral affection.

- b. Phlebitis: Infection spreading through the veins is not an uncommon mode of transmission of a sinus inflammation. The infection of the larger blood-vessels (longitudinal, transverse, sigmoid, cavernous, and petrosal sinuses) is brought about indirectly through a phlebitis of the veins of the diseased sinus mucosa. These veins perforate the bony sinus walls and empty into a tributary vein which goes to form one of the great cerebral venous sinuses. During their course from the sinus they are in intimate connection with the veins of the dura, and consequently are in a position to transmit infection to them, which would then spread to the meningeal structures. The sphenoid sinus is most commonly the source of thrombophlebitic complications. This, of course, is due to its proximity and intimate connection with the cavernous sinus. The ethmoid cells would seem to follow the sphenoid in point of frequency of transmission of infection through venous channels. This is brought by the anterior and posterior ethmoidal veins. The frontal sinus does not furnish so many cases, which is perhaps due to its being situated at some distance from the longitudinal sinus. The maxillary sinus alone does not seem to have been responsible for any case of septic thrombophlebitis following inflammation of its mucous membrane.
- c. Lymph-channels: Regarding infection through these channels, Gerber ¹⁷³ says: "In those cases in which neither a direct continuation through the bone nor an infection through the bloodvessels can be proved, we must consider that the infection has been propagated through the lymph-channels."

The most convincing proof of this assertion seems to have been presented by Andre 174 when he demonstrated, by means of injections of Prussian blue, the connection between the lymphatics of the nose and those of the perimeninges.

^{170.} Ortmann: Der Diplokokkus pneumoniæ bei eitriger Meningitis. Virchow's Archiv, Bd. 120, S: 117, 1890. 171. Hinsberg: Ueber den Infec. Mechanismus. Verh. d. deutsch. Otol. Gesel., S. 191, 1901. 172. Hajek: Ein Beitrag zum Studium des Infections Weges bei der rhinogenen Gehirn Komplikation. Arch. f. Lary., Bd. 18, S. 290, 1906. 173. Gerber: Die Complikationen der Stirnhöhlen. S. 187, 1909. 174. Andre: Contribution a l'etude des Lymphatiques du Nez et des Fosses Nasales, p. 48, 1905, Paris.

- d. Metastases: Kuhnt ¹⁷⁵ first called attention to the connection between the veins in the sinus mucosa and those of the dura. According to this author, these veins may carry the infectious material from the sinuses to the brain with the formation of a metastatic abscess without the bone showing either macroscopic or microscopic inflammatory changes.
- e. Along the nerves: Kay and Retzius ¹⁷⁶ deduced from their experiments the possibility of infection travelling through the perineural sheaths of the olfactory filaments, thus causing cerebral complications. Most, ¹⁷⁷ on the other hand, failed to demonstrate satisfactorily the connection between the lymph-vessels of the nose and brain.
- 3. Mechanical Pressure.—This form of complication is limited to the eye and results from diseases in the ethmoid cells and occasionally the frontal sinus. It may persist for years without causing permanent damage to the eye.¹⁷⁸ Mucocele, pyocele, hyperplastic ethmoiditis, and empyema with dilatation can contribute toward the causation of this complication.

Both Black ¹⁷⁰ and Stucky ¹⁸⁰ consider that closed-in empyema is capable of giving rise to the most severe eye symptoms. In these cases the severity depends upon the combination of inflammation with the mechanical pressure.

PATHOLOGICAL CONDITIONS.

Abscess and Fistula Formations Appearing on the Face.—Formerly these conditions were not infrequently met with. Now, on account of the widened scope of our knowledge of the usual course of accessory sinus suppurations, these conditions are practically always anticipated with appropriate measures for their prompt suppression. The most common of these, abscess and fistula formation, are those making their appearance above the internal angle of the eye, and are due to fronto-ethmoidal suppuration. Infra-orbital abscess has not infrequently been reported

^{175.} Kuhnt (98), S. 559. 176. Kay and Retzius: Studien in der Anatomie des Nervensystems. S. 217, Stockholm, 1875. 177. Most: Topograph d. Lymphgefass. d. Kopfes. S. 91, 1906, Berlin. 178. Risley: Displacements of the Eyeball by Disease of the Frontal and Ethmoidal Sinuses. Internat. Med. Magazine, vol. 9, p. 732, 1900. 179. Black: Frontal Sinusitis as an Ætiological Factor in Acute Retrobulbar Neuritis. New York Med. Journ., June 2, p. 1126, 1906. 180. Stucky: The Relation of the Pathological Condition of the Nose and Accessory Sinuses to the Visual Apparatus. Laryngoscope, p. 49, 1907.

due to maxillary empyema.^{181, 182} Orbital abscess resulting from sinus disease is usually the result of ethmoidal suppuration.

Orbital Complications. 184-186—1. Disturbances in the circulation. 2. Intoxication. 3. Purulent inflammation. 4. Pressure symptoms.

- 1. Disturbances in the circulation consist in: a. Hyperæmia. b. Thrombosis of the vena centralis retinis (blindness). c. Thrombosis of the cavernous sinus.
- 2. Intoxication: This form affects the optic nerve and is particularly associated with sphenoidal empyema, in which there always exists more or less obstruction.
- 3. Purulent inflammation: The extension of abscess formation without the mediary of micro-organismal activity is accomplished in the following manner: The continual apposition of the purulent secretion results in maceration of the epithelium, which gradually pervades the entire mucosa until it becomes, in certain areas, loose on the underlying bone. The purulent material, thus coming in direct contact with the bone, slowly infiltrates through the canaliculæ and Haversian canals (possibly with the aid of the blood- and lymph-vessels) and eventually reaches the periosteum of the opposite side. From here on but little resistance is opposed to the spread of the infection.

The course of the infection from the sinuses is sometimes effectually barred from entering the eye by the orbital periosteum in the following manner: The periosteum becomes thickened from repeated irritation, thus preventing further entry of the infection. The purulent material finding its passage barred forms a periosteal abscess and is evacuated at the corner of the eye.¹⁸³

It will be noted that Kuhnt mentions particularly "repeated inflammation." This can only result from long and continued irritation. Therefore, should a severe attack primarily occur it is more than probable that the inflammation would penetrate the orbital periosteum with the formation of an orbital phlegmon.

Kuhnt divides the orbital complications into the following category:

1. Inflammatory: a. Affections of the conjunctiva and cornea. b. Affections of the uveal tract. c. Affections of the retina and optic nerve.

^{181.} Harlan: Exophthalmos due to Disease of the Maxillary Antrum. Ophthal. Record, p. 92, 1898. 182. Ogchu: Orbitalphlegmon following Empyema of the Maxillary Sinus. Annals. of Ophthal., p, 713, 1903. 183. Kuhnt (98), S. 109. See especially—184. Kuhnt: Beziehungen zwischen Nasen und Augenleiden. Verh. 1st Internat. Laryng. Kongress, Wien, S. 109, 1908. 185. Eversbusch: Graefe-Saemisch Handbuch, II Teil, IX Band, Kap. 16, 1903. 186. Ring: G.O. Association of Ocular and Nasal Sinus Disease. Annals Otol., Rhinol. and Laryngol., March, 1918.

- 2. Functional: a. Muscular asthenopia. b. Loss of accommodation.
- 3. Mechanical: a. Disturbance of the bulbar mobility. b. Irritation of the optic nerve through pressure.

Disturbances of vision practically always result from posterior ethmoid and sphenoid disease.

Cerebral Complications: 1. Various forms of meningitis. 2. Extradural, intradural, and cerebral abscess. 3. Thrombophlebitis of the venus sinuses.

Orbital and cerebral complications are often more or less dependent upon one another, being frequently present in the same case; thus, an orbital abscess can cause meningitis either by direct transmission of the inflammation through the optic foramen or by thrombosis of the ophthalmic vein. On the other hand, a low-grade form of meningitis from the sphenoid sinus can cause primary phlebitis of the cavernous sinus, which in turn causes secondary thrombosis of the orbital veins.

Gradle 186a does not believe that an intimate anatomic relationship between the optic nerve and the sinus is necessary as an etiologic factor in disturbances of vision for the following reasons. The infection finds its way from the sinus mucosa to the periosteal lining of the orbit through the emissary veins and lymph channels. The optic nerve is now affected by direct extension of the inflammatory process which causes a pressure (from swelling) upon the periphery of the optic nerve with the consequent enlargement of the blind spot. Should the central vein of Vossius become involved through further spread of the infection (toxic) causing edema with pressure upon the adjoining nerve bundles, a central scotoma will result. It is thus shown the pathological process is transmitted through the soft tissues, osseus involvement not being essential. From observation of a considerable number of cases. I am strongly inclined toward this theory of the causation of ocular complications.

Symptoms.—Orbital: 187-190 1. Those caused by inflammation.
2. Those caused by pressure. 3. Those caused by toxins.

1. Those Caused by Inflammation.—The first intimation that

¹⁸⁶a. Gradle: The Blind Spot. Annals of Ophthalmology, Vol. 24, 1915. 187. Ziem: Beziehungen zwisehen Augen und Nasenerkrankungen. Mon. f. Ohrenhk., S. 231, 261, 1893. 188. Posey: The Oeular Symptoms of Affections of the Aecessory Sinuses of the Nose. Journ. Am. Med. Assn., Sept. 9, 1905. 189. Fish: On the Frequency of Blindness Due to an Affection of the Aecessory Sinuses. Am. Journ. of Surgery, Sept., p. 257, 1906. 190. Cohen and Reinking: Beiträge zur Klinik der orbitalen Komplikationen bei Erkrankungen der Nebenhöhlen der Nase. Beiträge zur Augenheilkunde, 78 Heft., 1911.

the orbital contents have become infected through the sinus disease is often a slight, persistent ædema of the upper lid which is unaccompanied with any of the usual signs of inflammation (hyperæmia, pain, etc.). If the sinus affection is recognized and properly treated at this stage, resolution is practically always effected, as this inflammation is confined to the periosteum. Should come on the ether hand, the infection continue, an orbital abscess will result, the severity of the symptoms depending upon the degree and virulency of the infection. 190a

If the periosteum offers sufficient resistence the pus will burrow beneath it, forming a fistulous tract either forward, extending to the inner angle of the eye, or backward as far as the optic nerve.¹⁹¹

Sometimes the abscess formation, particularly in chronic cases, is very gradual. Under these circumstances the subjective symptoms may be trivial, perhaps at first only a diplopia being present. In making the diagnosis of orbital abscess resulting from sinus affection one must not only be convinced that sinus disease exists, but must consider carefully the seat of the purulent accumulation. With frontal sinus empyema one would expect to find the abscess in the anterior portion of the orbit; with posterior ethmoid or sphenoid suppuration the abscess would be situated posteriorly. The direction of the dislocation of the bulb will often be of service in differentiating these conditions.

In phlegmon of the orbit the frontal sinus should always be explored. Frontal sinusitis may induce a phlegmon by the infection spreading by veins and lymphatics through apparently healthy bone. The sphenoid is rarely ever responsible.

2. Those caused by Pressure (Mechanical).¹⁹³—Closed empyema (pyocele) and mucocele, by reason of their slow and gradual growth, will frequently dislocate the bulb without causing inflammatory symptoms. The direction of this dislocation is downward and outward from the frontal sinus; if the accumulation is in the ethmoid, the direction is forward, downward, and outward. Vail^{193a} has reported four cases of exophthalmos from abscess of the accessory sinuses, each being a type for a different sinus. When the pressure attacks the optic nerve, disturbances

¹⁹⁰a. Rollet and Bussy: Phlegmons de L'Orbite et Phlegmons de L'Oeil. Lyon Medical, p. 965, 1920. 191. Hoffman: Die Beziehungen der Entzündlichen Orbital Erkrankungen zu den Erkrankungen der Nebenhöhlen der Nase. Verh. d. Vereins deutsch. Lary. Gesell., S. 91, 1907. 192. Brown: Empyema of Maxillary Sinus, etc. New York Med. Record, April 1, 1893. 193. Birsch Hirschfeld: Exopthalmus bei Ektasie der Nebenhöhlen der Orbita. Graefe Saemisch. 2nd Teil, 9th Band, 13th Kap., 1907. 193a. Vail: Types of Orbital Abscess and Exopthalmus Due to Intranasal Suppurative Processes. Laryngoscope, May, 1919.

in sight occur, such as decrease in the extent of the field of vision, amblyopia, and even optic nerve atrophy. 194

I have often been impressed with the constant occurrence of one symptom in patients suffering from optic athrophy associated with sinus disease. This is the intermittent paroxysms of exeruciating headache. The type of this pain seems to be different from that ordinarily met with in sinus affections in that it is deep-seated and often comes on during the night. As the atrophy progresses and the patient becomes blind the headache undergoes great amelioration.

Changes in the cornea¹⁹⁵ and uveal tract, ¹⁹⁶⁻¹⁹⁸ as well as the choroid, ¹⁹⁹ retina, ²⁰¹ and iris, ²⁰⁰ have been reported by the ophthalmologists.

Retrobulbar neuritis,²⁰² which may result in atrophy and loss of vision,²⁰³ also occurs as a complication of accessory sinus disease. One of the most notable early signs of posterior sinus disease is an enlargement of the blind spot.^{203a} The presence of this symptom is almost pathognomonic of posterior ethmoid or sphenoid empyema. An unusual case of bi-temporal hemianopsia from acute inflammation of these sinuses which was confirmed by partial recovery after operation has recently been reported.^{203b}

Those cases of purely rhinological origin occur usually from inflammation of the sphenoid sinus or posterior ethmoid cells. It is not essential that those structures be purulently affected, for it is not infrequently found on operation that outside of an intense hyperæmia nothing further of a pathological nature is present in this immediate vicinity. This is readily explained when one considers that the greatest etiological factor is the circulatory disturbance of the nerve due to the pressure of the swollen mucosa and exudate, toxicity playing a secondary rôle. As a proof of this, the many cases of spontaneous disappearance of the visual disturbances after resection of the anterior portion of the middle turbinate, bulla ethmoidalis, anterior ethmoid cells, etc., thus relieving the congestion, may be cited. In all cases, therefore, of acute retrobulbar neuritis in which the etiology is obscure, despite lack of evidence on rhinological examination, the sinuses on the affected side (posterior ethmoidal and sphenoid) and, if this fails, those of the opposite side should be opened and explored as a routine procedure. 204

3. Those Caused by toxins. Muscular Asthenopia and Loss of Accommodation: The optic nerve seems to be particularly sus-

^{194.} Chiariu. Marschik: Zusammenhang der Erkrankungen der Orbita und der Nebenhöhlen der Nase. Medizin klinik, No. 16, 1908. 195. Gradle: On Intra-ocular Disease Brought on by Disease of the Nasal Sinuses. Ophthalmology, vol. 5, p. 400, April, 1909. 196. Ziem (187). 197. Posey: Some Ophthalmological Phases of Diseases of the Aceessory Sinuses of the Nose. Journ. of Eye, Ear, Nose and Throat Dis., March and April, 1905. 198. Fish (189). 199. Broeckaert: Opacities des corps vitre, etc. Revue hebd, de larvn., Jan. 5, 1901. 200. Mason: Iritis Due to Diseases of the Sinuses. Iowa Med. Journ., Dec. 15, 1907. 201. Rosenberg u. Baum: Erkrank. der Nasennebenhöhlen u. d. Auges. Zeitsehr. f. Larv., Bd. 1, S. 441, 1909. 202. Fish: A Study of 36 Successive Cases of Optic Neuritis. Nasal Aceessory Disease Present 26 Times. Journ. Lary., Rhin. and Otol., vol. 22, p. 442, 1907. 203. Piffl: Ueber retrobulbare Neuritis infolge von Nebenhöhlenerkrankungen. Zeit. f. Ohrenhk., Bd. 63, S. 231, 1911. 203a. Van der Hoeve: Vergrösserung des blinden Fleckes ein Frühsymptom für die Erkennung der Schnervenerkrankung bei Erkrankung der hinteren Nebenhöhlen der Nase. Arch. f. Augenheilk., vol. 67, S. 101, 1910. 203b. Conlon: Bitemporal Hemianopsia Due to Acute Suppuration of the Posterior Nasal Sinuses. Am. Journ. of Ophthal., Feb. 1919. 204. E. Wertheim: Ueber die Beziehungen der neuritis optica retrobulbaris zu den Nebenhöhlenerkrankungen der Nase. Arch. f. Larvng.. Bd. 27, S. 162, 1913.

ceptible to the action of toxins, and limitation of the visual field is often the first symptom of a sinusitis. That this action was toxic is proved by the rapid return to normal of the visual disturbances after a radical operation.

This is probably due to the fact that the optic nerve partakes more of the characteristics of a central intra-cerebral cord than a true nerve, having coverings similar to those of the brain and spinal cord; therefore, it is more prone to become affected by toxins than the ordinary motor or sensory nerve trunk.

Dull pain and eye-ache is a frequent symptom of early involvement, and can be due to any of these causes.²⁰⁵

Cerebral: The general symptoms of these complications differ in no way from those of similar pathological changes due to other causes. They are the usual symptomatology of cerebral affections, depending upon the particular lesion, as intense headache, fever, slowing of the pulse, dizziness, vomiting, delirium, and convulsions. Physical manifestations are present in the milder cases and during the periods of remission of consciousness.

When either a cerebral or an orbital complication is about to take place in an individual suffering from sinus disease, a change occurs in the general condition.* This change is usually ushered in with a fever and its attending phenomena. Swelling of the facial or orbital walls of the sinus almost invariably are present and are of great significance for beginning meningeal involvement. The height of the fever is in direct ratio to the violence of the complication. The local sinus inflammation seems to be particularly accentuated. Local pain and headache, while conspicuous, nevertheless, as indications for the extent of the pathological process are wholly unreliable. After a period lasting from several hours to days, the complication will manifest itself in the adjoining organ suddenly or slowly, as the case may be.

A peculiar forerunner of an impending cerebral complication is that condition which C. Jackson²⁰⁶ calls meningismus. I have in a number of instances been able to demonstrate this to my entire satisfaction. In several cases the cerebral complication was aborted by a timely operation; in others it followed despite my most earnest endeavors to the contrary.

EMPYEMA OF THE ACCESSORY SINUSES IN CHILDREN.—Children seem to be particularly susceptible to colds, especially that form known as rhinitis; why, then, do not their sinuses more often be-

^{205.} Hastings: Ocular Symptoms of Nasal Origin. Report of a Case of Retrobulbar Neuritis and Other Illustrative Cases. Ann. Otol., Rhin. and Laryn., Sept., p. 420, 1906. 206. Chev. Jackson: Meningism as Distinguished from Meningitis. Journ. Am. Med. Assn., Mar. 3, p. 1265, 1907.

*The non-inflammatory conditions are not here considered.

come affected?† The answer to this question will be apparent if one recalls that the sinuses, with the exception of the ethmoid. are hardly more than indentations in the cancellous bone during the early years of childhood. However, that sinus empyema does occasionally occur in children is unquestionable, as up to the present time many well authenticated cases have been reported. The disease in children does not appear to be a sequel of a general respiratory inflammation or a separate entity, as in adults, but when it does occur rather to be dependent on and concomitant with certain of the general infectious diseases.206a Chief among these are scarlet fever, diptheria, measles and bronchopneumonia. Chronic bronchitis in children may also be due to an empyema of the maxillary antrum which has been overlooked. Mills found such to be the case in children ranging from six to fourteen years old in whom the cough speedily subsided after the purulent secretion was cleared from the maxillary sinuses.206b These apply more to children after the second year, for in the new born direct infections are most commonly the ætiological factor and involve the antrum, while in children of later years the ethmoid cells appear to be the seat of predilection.

Cases of maxillary sinus empyema in children ranging from three weeks of age upwards have from time to time been reported. 207 208 209 210 In many of these the disease manifested itself through abscess and fistula formation in the infra-orbital region. A number of investigators have 210 211 212 called attention to the simulation of acute idiopathic ostcomyelitis to empyema in children, and warn against the confusion of these separate and distinct affections. Kelly²¹³ considers the effection an acute ostitis which, contrary to the usual opinion, takes its origin from the alveous and by infeeting the dental sac spreads upward until more or less of the entire superior maxilla is involved. I rather agree with this author that some local bone infection (not necessarily tubercular), was responsible for the absects formation; however, some previous illness may have contributed to this local infection, for it is a well established fact that the exanthemata30 in children particularly predisposed to osseous necrosis and fistula formation. Coffin²⁰⁸ reports three eases of suppurative ethmoiditis in children nine and ten years of age.

†Panzer, in a material of 15,000 subjects in the Vienna Hospital, elaimed to have found only seven eases. Buffalo Med. Journ., vol. 44, p. 444, 1905.

206a. Schlemmer: Die Nebenhöhlenerkrankungen in Kindesalter. Archiv.f. Laryng., Bd. 28, S. 60, 1913. 206b. Mills: Bronchitis due to Empyema of the Maxillary Autrum. Med. Journ. of Australia. May, 22, 1920. 207. Canestro: Entzündung der Highmoreshöhle bei Neugeborenen. Archiv. f. Lary., Bd. 25, S. 492, 1911. 208. Coffin: (6 months) Sinusitis in Children. Laryngoscope, p. 884, 1904. 209. Mayer: (30 months) Empyema of the Antrum of Highmore in Young Infants. Trans. Am. Lary. Assn., p. 54, 1901. 210. Schmiegelow: Ueber akute Osteomyelitis des Oberkiers. Arch. f. Lary., Bd. 5, S. 115, 1896. 211. Rudaux: Empyeme du sinus maxillaire ches un enfant de trois semaines. Ann. d. Mal. du Rudaux: Empyeme du sinus maxillaire ehes un enfant de trois semaines. Ann. d. Mal. du Rudaux: Empyeine du sinus maximure enes un enfant de trois semanies. Ann. d. Mai. d. Larynx, Tome xxi, vol. 2, p. 229, 1895. 212. Liehtwitz: Akute Osteomyelitis des Oberkiefers ein sogennantes klassisches Empyem dar Highmorshöhle simulierend. Arch. f. Larv., Bd. 7, S. 439, 1898. 213. Brawn Kelly: The so-ealled "Empyeme of the Antrum of Highmore Infants" (Osteomyelitis of the Superior Maxilla). Edinburgh Medical Journal, Oct., 1904.

The recognition of inflammation in the sinuses of a child is more difficult than in the adult on account of the obscurity of the symptoms, and it is unusual to have a single sinus involved to the exclusion of the others on the same side.^{213b} The diagnosis is greatly facilitated by the X-ray, as a careful study of the plates will often enable one to differentiate the healthy from the diseased tissues.^{213c}

The nasopharyngoscope also offers great advantages in examining the posterior ethmoid and sphenoid structures in young children and will often disclose pathological conditions that could not be demonstrated by any other method. 213d Before it is used, the necessity of thoroughly cleaning the nostril of secretion and shrinking the mucous membrane is of course obvious. It may also be necessary to have the aid of a strong nurse or an assistant to control the young infant or recalcitrant child, but it is well worth the trouble for the gained information. In suspected maxillary sinus empyema it is quite feasible to make use of an exploratory needle puncture under the inferior turbinate. In this manner Hajek^{213e} was able to diagnose and cure four cases in children between five and twelve years of age. The puncture needle as a diagnostic means in children does not especially appeal to me, despite Hajek's^{213e} good results in children as young as 5 years. When one considers the small size of the antrum even should pus appear on irrigation through the needle, it would be difficult to determine whether or not the pus really was secreted by the antral mucosa.

Dean^{213t} has had considerable success in passing a trocar into the antrum through the antro-meatal wall, under general anæsthesia, and through this a long blunt pointed needle attached to a glass syringe. One to three c.c. of sterile normal salt solution was thrown into the antrum, then drawn out and examined for pus, mucous and bacteria.

Diagnosis: Sinus disease in children takes one of two forms, either distinctly acute or distinctly chronic. The typical acute case (much the rarer) begins with a general malaise which is soon followed by some fever. One side of the face becomes slightly congested ædematous with more or less nasal obstruction on the

²¹³b. Skillern: The Diagnosis and Treatment of Sinusitis of Infants. Journ. Am Med. Assn., Sept. 15, 1917. 213c. Oppenheimer: Some Remarks on Disease of the Nasal Accessory Cavities of Children. Journ. Amer. Med. Assn., p. 656, Aug. 30, 1919. 213d. Oppenheimer: The Surgical Anatomy, Diagnosis and Treatment of the Inflammatory Affections of the Nasal Accessory Sinuses in Children. Archiv. of Pediatrics, p. 4, 1913. 213e. Hajek: Lehrbuch, S. 11. 213f. Dean and Armstrong: Sinus Disease in Infants and Young Children, Trans. Am. Laryng., Rhin. and Otol. Soc., 1918.

affected side. The infra-orbital swelling increases until fluctuation appears or a purulent discharge occurs from the nose or both appear simultaneously according to the severity of the case. The acute symptoms may then subside and chronicity develops or may require surgical intervention as the case may be.

The chronic form often has an insidious onset possibly after repeated attacks of coryza so that attention is drawn to the condition more from the repeated or continuous attacks of cold in the head rather than a definite sinus disease. The symptoms while marked are rather mild in contra-distinction to the typical acute form. Nasal discharge appears to be the predominant one and is usually bilateral, thus tending to confuse the condition with a common rhinitis.

During operation for tonsils and adenoids, in a case where sinus disease has been totally unsuspected, the ether causing a congestion of the mucosa brings on a profuse nasal discharge entirely out of proportion to that normally noted. Subsequent examination discloses the presence of a sinus infection.

Post nasal discharge is also almost invariably present but can only be demonstrated by repeated examination through the mouth. Gagging produced by the tongue depressor will bring secretion down from the naso-pharynx appearing behind the vulva.

Frequent attacks of sneezing is almost pathognomic of sinus involvement in children and should be so considered in the event of its repeated occurrence.

Headache. The importance of this symptom in infants and young children is not proportionate as in adults as far as indicating the presence of a sinusitis is concerned. As a symptom it is inconstant but the older the child the more successful one is in its elicitation.²¹³ * + As the sinus assumes its development (from nine years of age) just so in proportion can we expect to find the typical sinus headache and in contra-distinction the younger the patient the less likelyhood of its occurrence. Of course any form of closed in empyema is excluded.

General symptoms. A child with chronic form of sinusitis is distinctly unwell. There is a change in the disposition, a loss of appetite, a certain amount of fever such as is found in infected glands or any form of focal infection, listlessness and sallow skin.

^{213*.} Dean: Para-nasal Sinus Disease in Children. Univ. of Iowa Studies, vol. 2, No. 1, April, 1921. 213†. Byfield: Chronic Nasal Sinus Infection in Childhood from the Viewpoint of the Pediatrist. Univ. of Iowa Studies, vol. 2, No. 1, April 15, 1921.



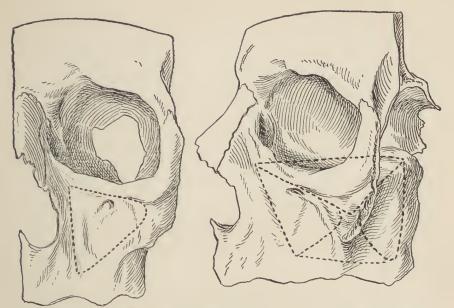

Figs. 36 and 37.—Showing extent and shape of maxillary sinus in the superior maxillary.

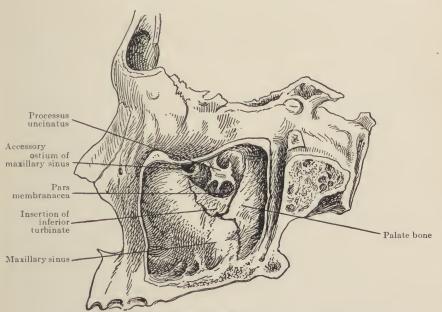

Fig. 38.—Various structures entering into the base of the maxillary sinus.

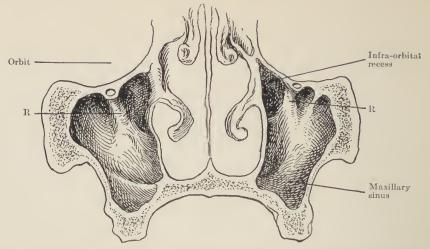

Fig. 39.—Section through anterior portion of the antrum looking forward. R. Ridge for transmission of infra-orbital vessels and nerve.

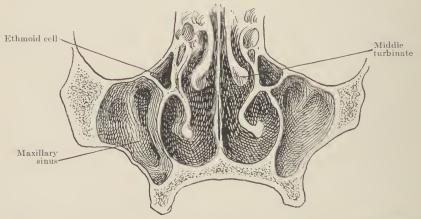

Fig. 40.—Section through the anterior third of the antrum. Small ethmoidal cell situated in the superior angle.



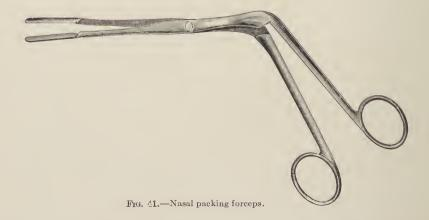

TREATMENT.

Conservative.—In the beginning of an attack it can almost always be brought under control by general and conservative intra-nasal treatment, particularly when the symptoms point to frontal or anterior ethmoidal trouble (scarlet fever being excluded). This is also the experience of some of our foreign colleagues. Calomel, one-tenth grain, with sodium bicarbonate, 1 grain, should be given every hour until free purgation is produced. Calomel has a peculiarly beneficial effect with children and as a general eliminant cannot be surpassed. Locally a cleansing douche of physiologic sodium chlorid solution several times daily followed by a spray of 1/20,000 adrenalin solution will suffice to keep the nose free.

Vaccines.—I have found these more useful in this class of sinus disease than in any other. My experience has been confined mostly to those commonly carried in stock, although on one or two occasions these preparations have failed and the subsequent use of the autogenous vaccine brought about a cure.

The tonsils and adenoids should be removed in all cases as it has been shown that at least eighty per cent. of sinus cases in infants and children recover after this procedure.

Surgical.—There is one thing marked in these cases; it is that the indications for surgical interference are very definite. A case is either one for conservative treatment or for operative procedure. That boundary line so perplexing in the adult is, at least as far as I know, not seen in children, and when operation is indicated, it should be performed at once. In no other class of patients does the disease progress so fast as in the young child, and often it is so advanced, when coming under our observation, that a most extensive and radical operation is required to save the child's life, not to speak of a cure of the affection. When we observe a child with a deformed face from a sinus abscess about to rupture, with exophthalmos, swelling of the lids, edema and a redness which together constitute a hideous deformity, one cannot help but feel, as Coffin^{213g} states, that there existed a previous stage during which proper treatment would have prevented the present serious condition.

²¹³g. Coffin: Empyema of the Nasal Accessory Sinuses in Children under Fourteen Years of Age, Tr. Am. Laryngol. Assn., p. 111, 1914.

When such a case comes to operation, a simple conservative procedure is usually of no avail. Chiari and Marschick, 213h by the removal of the anterior end of the middle turbinate and antiphlogistic measures, were able to bring only 25 per cent. of the cases to the healing stage. Dean, 213i however, before operating upon the mixillary antrum of children rotates the inferior turbinate inward and upward with a pair of blunt forceps, thus exposing the inferior meatus as well as if the turbinate had been resected. The hypertrophied and necrotic areas in the antrum are now curetted, particular attention being given to the floor The turbinate is replaced in position without any apparent ill effect from being turned upward. We should first try the intranasal exenteration of the diseased ethmoid cells and maxillary antrum with subsequent applications of an organic silver compound and administration of appropriate vaccines. Intranasal operations alone, however, are usually unavailing if much redness and swelling have appeared externally in the region of the eye. If it is necessary to make an external opening, even though a fistula had already formed, the incision should only be large enough for drainage. The bulk of the work should be intranasal. I have never seen a patient who did not recover under this form of treatment. Regarding the maxillary sinus, the Caldwell-Luc or any similar procedure through the canine fossa should never be resorted to on account of the destruction of the teeth germs which must necessarily follow.

If the antrum alone is affected, any thorough intranasal operation will give as good results as one can hope for from any of the more radical or external methods.

²¹³h. Chiari and Marschick: Zusammenhang der Erkrankungen der Orbita und der Nebenhöhlen der Nase, Med Klin., No. 16, 1908. 213i. Dean: Infection of the Paranasal Sinuses in Infants and Young Children etc. Ann. Otol. Rhin. and Laryng., June, 1918.

PART II.

MAXILLARY SINUS.

ANATOMY.

The maxillary sinus may be likened unto a pyramid, with the lateral wall of the nose forming the base, the apex being at the junction of the malar bone with the superior maxillary. (Figs. 36, 37.) This would give us three sides, *i.e.*, a superior, an anterior, and a posterior, and a base. These sides or walls constitute the limitations of the sinus proper, so that the boundaries of the maxillary sinus would be: above, by the orbital plate of the superior maxillary; anteriorly, by the canine fossa, and, posteriorly, by the pterygomaxillary fossa. The base, as has already been stated, is formed by those constituents which enter into the formation of the lateral nasal wall, viz., maxillary process of inferior turbinate, portion of palate bone, uncinate process, lamella of ethmoidal bulla, and the pars membranacea. (Fig. 38.)

The alveolar process cannot be considered a wall, as it only forms the inferior border of the fossa which is formed by the junction of the anterior wall and base (lateral nasal wall).

The size and capacity of the sinus depend, as in other accessory sinuses, largely on the amount of bone reabsorption which has occurred, although the sex and age of the individual of course exercise no little influence; thus one would naturally find larger sinuses in the male than in the female, or in the aged rather than in the young.

The dimensions of an average maxillary sinus would be: Height 3.5 cm. (about 1½ inches), breadth 2.5 cm. (1 inch), and depth 3.2 cm. (1¼ inches). These relations are seldom constant. The normal capacity may be put at about 10 c.c-12 c.c. in woman and 16 c.c.-18 c.c. in man.

The shape, relation, and position of the sinus depend more particularly upon the peculiar construction of the individual than upon reabsorption. This phase of the subject will, however, be deferred until the anomalies of the maxillary sinus are considered.

RELATIVE IMPORTANCE OF THE WALLS.

The most important wall, from the point of view of the rhinologist, is the nasal, and for two reasons: 1. Because it contains the sole opening into the sinus and is the first to show pathological changes when the sinus is affected. 2. It is the thinnest and presents the easiest mode of attacking the cavity, either for diagnostic or therapeutic (conservative or radical) purposes.

The anterior or wall of the canine fossa is next in importance, as radical operative procedures are usually made through this structure. It can range from the thinness of ordinary writing paper to several millimeters in thickness, depending upon the age and the construction of the facial bones. Reabsorption can become so extensive in the aged that a portion of this wall may entirely lose its osseous tissue and be formed by the periosteum and mucous membrane of sinus, as a specimen of the author's has demonstrated. The thinnest portion of this wall is directly in the centre of the canine fossa, and is the point of election for opening with the chisel in the external radical operation.

The infra-orbital foramen lies in this wall close to its upper margin directly over the canine fossa. This fact must always be borne in mind when performing extensive resections, as in the external radical operation.

The posterior or sphenomaxillary wall is usually of even and constant thickness, and presents little of importance to the rhinologist. The superior or orbital plate is of interest on account of the dehiscences which it frequently presents,²¹⁴⁻²¹⁵ and because of its close proximity to the orbit, as well as the fact that the infraorbital vessels and nerves are practically enclosed in its walls.

The infra-orbital canal which transmits these structures begins on the superior surface, about half way back, and ends in the infra-orbital foramen. Not infrequently it presents a well marked ridge in the roof of the sinus, causing a more or less marked infra-orbital recess within the cavity.²¹⁶ (Fig. 39.) A separate cell is sometimes present directly below the orbital wall at its anterosuperior angle. (Fig. 40.) This structure is an anomalously-situated ethmoid cell, first described by Logan Turner,²¹⁷ who termed it a maxillo-ethmoid cell. This cell can only exist when the antral roof is situated higher than the ethmoidal

^{214.} Zuckerkandl (45), S. 286. 215. Onodi: Die Dehiscenzen der Nebenhöhlen der Nase. Arch. f. Lary., Bd., 15, S. 62, 1903. 216. Cryer: Internal Anotomy of Face, p. 63, 1901. 217. Logan Turner: Accessory Sinuses of the Nose, p. 7, 1901. 218. Kanasugi: Ueber die Dehiscenzen der Kieferhöhle. Berl. klin. Woch., Bd. 45, S. 1405, 1908.

bulla. Next to the nasal, the orbital is the thinnest of the boundary walls, particularly in that portion which is occupied by the infra-orbital canal.

CONGENITAL DEFECTS OR DEHISCENCES.

Dehiscences in the walls of the maxillary sinus are rare, although several instances have been reported.²¹⁴⁻²¹⁸ The principal cause appears to be atrophy from old age, and occurs by continual reabsorption of the walls until the osseous structure entirely disappears from one or more places. Congenital dehiscence is prone to occur along the line of the infra-orbital canal. When defects occur in the lamina papyracea, the orbital plate of the superior maxilla is very apt to share in the defective formation.

Zuckerkandl²¹⁴ says dehiscence in the sinus walls occurs in three ways: 1. Reabsorption due to old age (most frequent). 2. From deep lying channels for blood-vessels. 3. Defect in the formation of the bone (anomalous). The most frequent situation in the maxillary sinus for these defects is anteriorly in the region of the canine fossa.

THE ALVEOLAR BOUNDARY.

Much greater importance has been given to the ætiological relation of the alveolus to the maxillary sinus than it really deserves, as recent years have shown that carious roots of teeth are responsible only for a small percentage of maxillary sinus empyemas, much smaller than was formerly supposed. Statistics now prove that not more than 25 per cent. of cases result from this cause, while in former years this source would seem to supply from 90 to 100 per cent. of all reported cases. However, that they do occur in a given number is undisputed, so that no course of treatment should be instituted in a case of empyema of the maxillary sinus until all upper teeth in relation to the antrum of the corresponding side have been thoroughly examined.

The relation of the roots of the teeth to the antrum has been carefully studied by Zuckerkandl, Cryer, and Underwood, and Underwood, with the following results: The floor of the normal maxillary sinus extends from the first premolar to the third molar. (Fig. 42.) As the floor of the sinus does not run parallel with the alveolar process, but is strongly curved above, it naturally follows that the roots of one or two teeth must come in closer proximity

^{219.} Underwood: Maxillary Sinus in Relation to the Teeth. Jour. of Lary., p. 620, 1908.

to the floor than those situated at the extremities of the sinus. These two teeth, it will be observed in the illustration, are the second premolar and the first molar, therefore, those to which attention should be first directed, not only for diagnostic but also therapeutic purposes, in empyema of this sinus.

The distances between the apical portions of the roots of the teeth and the floor of the sinus are inconstant in different individuals, depending upon the amount of cancellated bone structure

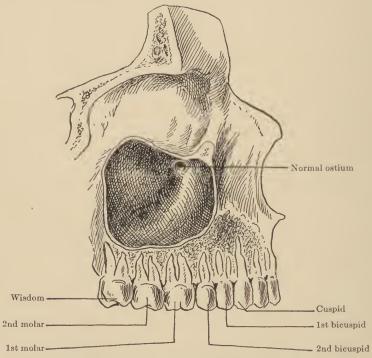

Fig. 42.—Relation of the roots of the teeth to the floor of the maxillary sinus.

which intervenes. Certain specimens show the distance separating these structures to be several millimeters (Figs. 43, 44), while in others the roots project distinctly into the sinus. (Figs. 45, 46.) In the latter instance the sinus mucosa alone separates the root from the cavity proper.

The interior of the maxillary sinus is not always smooth, but quite often presents partial septa, which are usually situated on the floor and in the superior internal angle. (Fig. 39.)

The normal maxillary sinus would then extend from the first premolar to the end of the second molar (on the inside to about

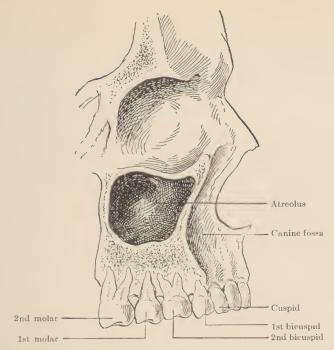

Fig. 43.—Thick eancellated bone intervening between the teeth and the antral floor.

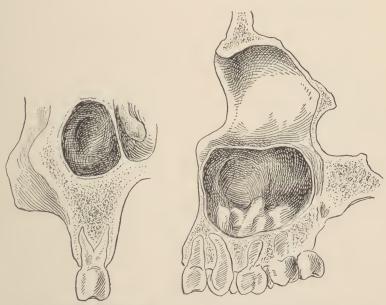

Fig. 44.—Thick cancellated bone between the apex of the tooth root and the sinus floor. (Lateral view.)

Fig. 45.—Roots of teeth projecting into the maxillary sinus cavity.



the posterior osseous tip of the inferior turbinate); in front, from the inferior edge of the orbital ring to a point slightly below the



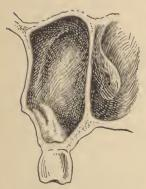

Fig. 46.—Lateral view of tooth root projecting into the maxillary sinus.

roof of the mouth (floor of the nose),* and from a perpendicular line drawn from the canine tooth to the insertion of the last molar with the superior maxilla. (Fig. 42.)

THE RELATION OF THE STRUCTURES FORMING THE LATERAL WALL OF THE NOSE TO THE
BASE OF THE SINUS FROM WITHOUT INWARD:
The nasal wall of the sinus shows a marked
tendency to bulge outward, thereby forming
an acute angle at its junction with the orbital
wall. The insertion of the inferior turbinate
is considerably higher up than one would suspect, almost dividing the partition into equal
Below the turbinal insertion the structure

portions. (Fig. 47.) Below the turbinal insertion the structure is entirely osseous, while, above, the pars membranacea, divided by



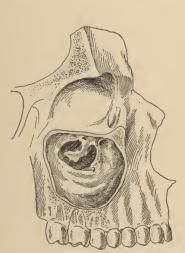

Fig. 47.—View of maxillary sinus from without, showing place of exit of point of needle when introduced intranasally beneath the inferior turbinate at the usual position for exploratory needle nuncture.



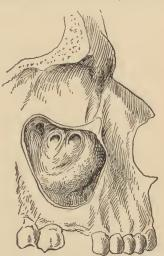

Fig. 48.—Ostium divided by ridge of mucous membrane.

the uncinate process, occupies much of the superior portion. (Figs. 38, 47.)

^{*} Hajek teaches the floor of a normal antrum should equal the line of the nasal floor. This is only true in children before the second dentition, as after this time it becomes deeper through reabsorption of bone.

NORMAL POSITION OF OSTIUM.

The ostium of the maxillary sinus lies in the anterosuperior portion of the sinus, at the junction of the superior and internal walls. Its position is almost constant within a certain limitation, rarely being situated behind the median line. (Figs. 38, 42, 47.) It may assume one of several forms: round, oval, kidney shaped, or in the nature of a long slit; the oval form, however, predominates. The size varies from 2 mm. to 1.7 cm. by 1.1 cm., the average ranging from the size of a buckshot to that of a pea.²²⁰ This opening is not situated as a window in a wall communicating directly from within outward, but takes a distinct direction upward, backward, and inward. From the nasal aspect the direction is naturally downward, forward, and outward. Occasionally, from the antral side, one notes that two ostiums situated side by side are present in the space normally occupied by one. This is only apparent and is caused by a reduplication of mucous membrane or a ridge of bone dividing the normal ostium, thereby giving it a bilateral appearance. (Fig. 48.)

ACCESSORY OSTIUMS.

When an accessory ostium is present (about 10 per cent. of cases), it is situated posteriorly and often inferiorly to the normal opening in some portion of the pars membranacea. It lies either above or below the uncinate process, between its bony prolongations, and is usually round, often being considerably larger than the normal ostium. (Fig. 49.) Unlike the latter, it assumes no direction, but communicates directly with the nasal cavity in the middle nasal passages. They do not necessarily occur singly, but may number two, three, or even four. (Fig. 50.)

Accessory ostia are seldom seen in children, 220 221 222 being a product of later life, therefore, are undoubtedly connected with the bony reabsorption.*

Abnormalities and Anomalies of the Maxillary Sinus.

These may consist of several varieties: 1. Overdeveloped or enlarged sinus. 2. Abnormally small sinus. 3. Peculiarly-shaped

*Oppikofer (220) found accessory ostiums in two instances in children, 7 and 11 years,

respectively.

^{220.} Oppikofer: Beitrage zur Normalen und pathologischen Anatomie der Nase und ihrer Nebenhöhlen. Arch. f. Lary., Bd. 19, S. 32, 1907. 221. Giraldes: Ueber die Schleim-Cysten der Oberkieferhöhle. Virchow's Arch., Bd. 9, S. 463, 1856. 222. Schaeffer. The Sinus Maxillaris in Man. Ann. Otol., Rhin. and Lary., p. 815, 1910.

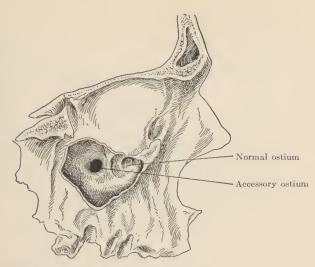

Fig. 49.—Showing situation of accessory ostium in relation to that of the normal ostium.

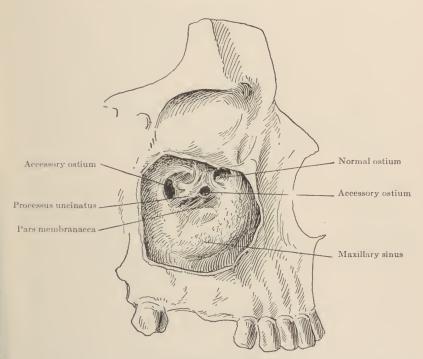

Fig. 50.—Several accessory ostiums.

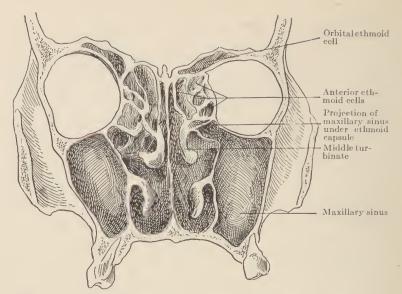

Fig. 52.—Excessive development of sinus due to over-reabsorption of cancellous tissue.

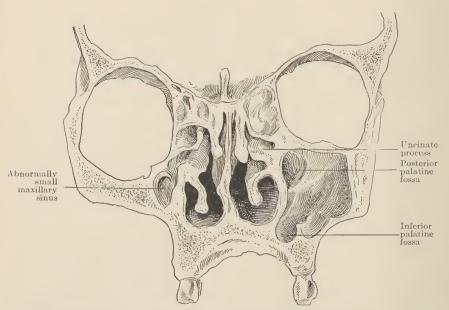

Fig. 53.—Marked asymmetry of maxillary sinuses. Excessive enlargement on the left due to outward expansion of anterior and lateral walls. Right sinus underdeveloped.

sinus. 4. Misplaced sinus. 5. Combination of two or more of these conditions.

The principal cause of these conditions is hyper-reabsorption of the bone during the formation of the cavities. The opposite condition frequently prevails in number two, although the position of the walls also plays an important rôle in the causation of this form of anomaly.

Misplaced sinus may be due to: (1) Irregularity in the conformation of the facial bones, (2) malposition of one or more of the sinus walls, and (3) insufficient or partial reabsorption of the bone.

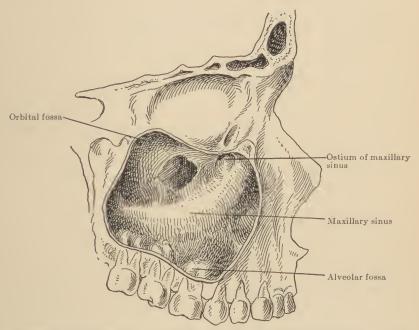

Fig. 51.—Excessive overdevelopment of maxillary sinus on left with formation of orbital fossa. Roots of teeth projecting into floor of antrum.

- 1. An overdeveloped sinus may be enlarged in several directions, due to the above-mentioned hyper-reabsorption of the bone, including all portions of the sinus. (Figs. 51, 52.)
 - a. Reabsorption toward the orbit. (Fig. 51.)
 - b. Reabsorption into the palate bone. (Fig. 53.)
 - c. Reabsorption into the hard palate. (Fig. 54.)
 - d. Reabsorption into the malar bone.

These are of little practical importance, with the exception of that into the hard palate, in which case Hajek says a bulging of the hard palate may take place when empyema with pressure occurs. The anomaly consisting of reabsorption toward the orbit

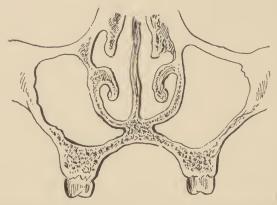

Fig. 54.—Reabsorption of bone into the hard palate, bringing the maxillary sinuses into direct relation with the roof of the mouth.

is of theoretical importance when one considers the possibilities of ophthalmic complications, as well as of transmitting inflammation through the infra-orbital nerve.

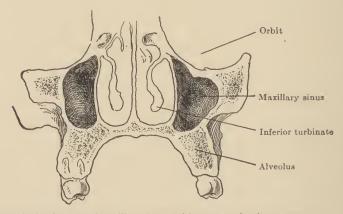

Fig. 55.—Underdevelopment of maxillary sinuses with compact alveolar processes.

Anomalous Position of Walls.

1. A rather uncommon source of enlargement of this sinus is the bulging outward of the anterior and lateral walls, as shown in Fig. 53. This protrusion of the walls is more apparent than real when one takes into consideration the asymmetrical formation of these specimens. It will also be noted that reabsorption has occurred more markedly in all of the enlarged sides than in the other walls.

2. The occurrence of an abnormally small sinus may be due to the two causes mentioned above, *i.e.*, insufficient reabsorption and malposition of the sinus walls.

When the reabsorption has ceased before the sinus has become fully developed, we merely have a small sinus with greatly thick-

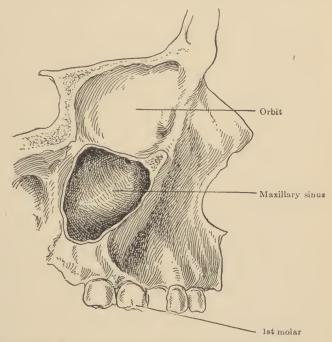

Fig. 56.—Narrowing of the antrum due to sinking in of the anterior wall.

ened walls. (Fig. 55.) The sinus occupies relatively the normal position. When the walls do not occupy the normal positions, not only the position but the shape and size of the cavity will be greatly changed.

In the course of examination of perhaps a thousand or more specimens the author has never seen one case of extensive protrusion outward of the anterior maxillary sinus wall which could not be clearly attributed to some pathological process. In the anatomical museum at Vienna (Zuckerkandl's collection) there are a number of specimens showing this peculiarity, all of them due to bone cysts of dentigerous origin. In the opinion of the author dilatation of this sinus outward due to pressure from an empyema can not occur. (See Anatomy of the Lateral Wall of the Nose.)

This deformity can take place in several ways:

- 1. Sinking in of the canine fossa.
- 2. Bulging outward of the lateral nasal wall.
- 3. Combination of these two.

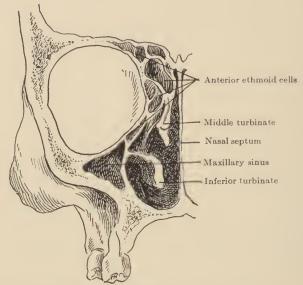

Fig. 57.—Narrowing of the antrum due to bulging outward of lateral nasal wall.

1. Sinking in of the canine fossa: This naturally narrows the antero-posterior diameter of the cavity, and its recognition is of surgical importance, as the operation through the alveolus of the

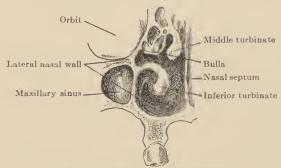

Fig. 58.—Sinking out of lateral nasal wall.

second premolar and first molar would miscarry, the drill penetrating into the canine fossa in front of the antrum. (Fig. 56.)

2. Bulging outward of the inferior portion of the lateral nasal wall occurs at the expense of the superior portion of the sinus,

narrowing the antrum from above downward and placing the pars membranacea in intimate connection with the orbit. This anomaly would make the needle puncture for diagnostic purposes through the middle nasal passage a most dangerous undertaking and absolutely preclude the possibility of operating through it. (Fig. 57.) When the sinus is contracted below the insertion of the inferior turbinate by bulging outward of the lateral wall, an attempted operation through the alveolus would result in the point of the instrument appearing through the floor of the nose. (Fig. 58.)

Peculiarities in the contour of the sinus, as well as misplaced sinuses, depend upon a combination of the above conditions.

FORMATION OF PARTITIONS IN THE MAXILLARY SINUS. 223, 224

The formation of complete partitions is, fortunately, of rare occurrence, although partial partitions and ridges are commonly

met with. Perhaps the most common form of complete partitions is the perpendicular dividing the antrum into an anterior and posterior division. (Fig. 59.) In this case the two ostiums are to be found, one situated in the hiatus in the normal position, and the other, for the posterior portion, in the superior nasal passage, immediately above the middle turbinate. (Fig. 60.)

The morphology of this anomaly can be readily grasped when one considers the posterior division as a misplaced eth moid cell. That this is really the case is proved by the number oc-

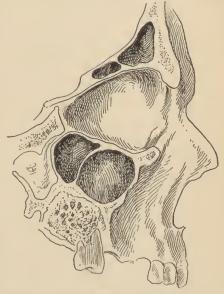

Fig. 59.—Complete septum dividing antrum into an anterior and posterior compartment.

curring in which the size of the posterior compartment varies from a small space to half the antral cavity. (Fig. 61.) The constant

^{223.} Zuckerkandl (45), S. 284. 224. Underwood: An Inquiry into the Anatomy and Pathology of the Maxillary Sinus. Journ. of Anat. and Physiol., Bd. 44, p. 354, 1910.

position of the ostium in the superior nasal passage is another point in favor of this theory.

One can readily appreciate how confusing this would be if the posterior portion was affected with all the symptoms of an ordinary maxillary sinusitus and a needle-puncture made in the usual place under the inferior turbinate which would only enter the anterior unaffected part with negative result.²²⁵

THE MUCOUS LINING OF THE MAXILLARY SINUS consists of three layers: ciliated epithelial, tunica propria, and periosteal; the two latter, however, are so intimately connected that to all intents and

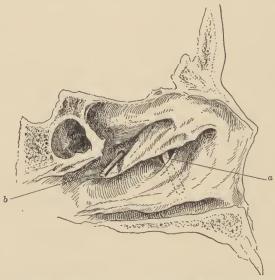

Fig. 60.—Ostiums of a double maxillary sinus. a, stylus into anterior compartment; b, stylus into posterior compartment.

purposes they form one. The glandular supply is very meagre, being confined, for the most part, to the region of the ostium. The entire thickness of the combined layers is rarely more than .02 millimeter. It is especially loose around the ostium, and prone to edematous swelling on slight irritation. It is curious to note with what facility this thin, delicate layer assumes a thick, myxomatous mass of tissue under the influence of suppurative processes of comparatively recent origin.

^{225.} Boulay (Sinusitis Maxillaires, Diverticulaires et cloisonnees, Arch. internat. de laryng., vol. 11, p. 375, 1898) has reported such a case. 226. Tunis: Inflammation of the Sinus Maxillaris, with Special Reference to Empyema, etc. Laryngoscope, p. 939, 1910.

RELATION OF THE MAXILLARY SINUS TO THE LACHRYMO-NASAL CANAL.^{226a}

Although the lachrymal fossa lies well above the maxillary sinus, it must be remembered that the antrum is in intimate relationship with the bony duct lower down, and, indeed, a portion of the internal sinus wall forms the entire lateral wall of the osseous duct. (Fig. 61a.) The internal aspect of the sinus shows a decided bulging at this point (lachrymal eminence), which may be so marked as to cause a distinct narrowing of the antero-superior angle of the sinus. (Fig. 61a.) When reabsorption of the bone has made a deep prelachrymal recess in the antero-superior portion of the sinus cavity, the lachrymal eminence may project to such an extent as to considerably narrow the sinus lumen. This is of no little import from a pathological point of view, for if this narrow recess was not thoroughly curetted during the radical operation, a relapse is almost certain to occur.

During the Caldwell-Luc and Denker operations this structure should be avoided, although in the event of its being wounded less harm results than one would naturally expect.

Blood Supply.—The mucosa receives its blood supply from a branch of the nasal artery which penetrates the ostium, as well as through the pars membranacea. The antral walls receive a double supply, as both sides are covered with periosteum, through which they receive double nutrition. This possibly explains why severe ulceration of the mucosa is often unaccompanied by any manifestations of disease in the underlying bone.

SURGICAL ANATOMY OF THE LATERAL WALL OF NOSE IN REFERENCE TO THE MAXILLARY SINUS.

Three separate portions of the lateral nasal wall are of interest in this respect: 1. Posterior third of hiatus semilunaris (infundibulum). 2. Pars membranacea. 3. That portion directly beneath the centre of the inferior turbinate (maxillary process of inferior turbinate). The maxillary ostium, as has been stated in the chapter on the anatomy of the lateral wall of the nose, is situated in the posterior third of the hiatus semilunaris. (Fig. 26.)

²²⁶a. Fein: Ueber Beziehungen zwischen Kieferhöhle und Tränennasengang. Archiv. f. Laryng., Bd. 26, S. 29, 1912.

SOUNDING THE MAXILLARY OSTIUM. 227

Contrary to the opinions of some rhinologists, the author is inclined to believe that the normal ostium of the maxillary sinus, even after removal of the anterior portion of the middle turbinate, can only be sounded and catheterized in a very small percentage of cases.²²⁸ The natural barriers to sounding are: 1. The processus uncinatus. 2. The bulla ethmoidalis. 3. The depth of the hiatus and infundibulum. 4. The position of the ostium in the infundibulum.

1. The processus uncinatus does not protrude from the lateral wall of the nose like an ordinary shelf, but rather like the lower edge of an oblique pocket. On account of this, the deepest part

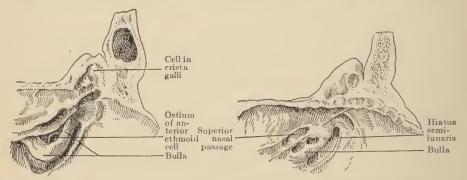

Fig. 62.— Unusually large bulla ethmoidalis.

Fig. 63.—Upward displacement of bulla with enlargement of the h atus sem.lunar.s.

(infundibulum) is not directly outward, but rather downward and forward, and it is at the very lowest depth of the infundibulum that the ostium is situated. The depth of the hiatus with infundibulum varies between 3 mm. and 9 mm., the mean depth being 6 mm.

2. The ethmoidal bulla, while always constant, is one of the most variable structures in the lateral wall of the nose. It may be so large as to protrude beyond the inferior border of the middle turbinate, following the middle nasal passage (Fig. 62), or be so small as to form merely the straight floor of the ethmoidal capsule. (Fig. 63.)

On the position of the bulla depends largely the possibility of introducing the tip of the sound into the maxillary ostium. If slightly enlarged, it adds to the natural difficulties by not only

^{227.} Siebenmann: Verhand. deutscher Naturforschr. Halle, 1891. 228. Cryer (Trans. Section on Lary. A. M. A., p. 160, 1902) says it is impossible to sound the antrum through the nose.

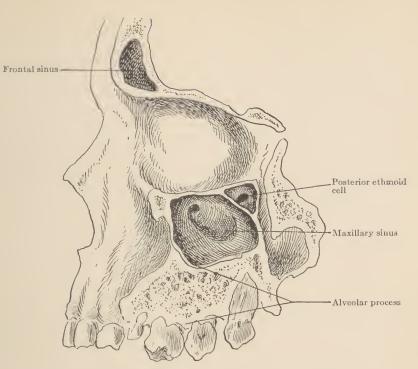

Fig. 61.—Maxillary ethmoid cell at posterior superior angle of antrum.

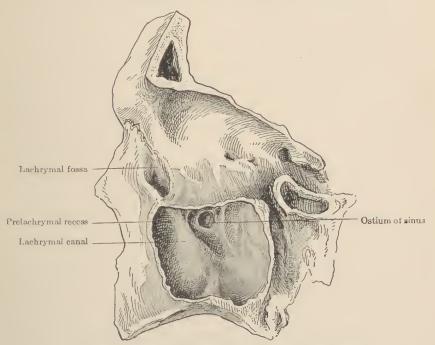

Fig. 61a.—Relation of the lachrymal duct to the maxillary sinus.



deepening the infundibulum, but also narrowing the slit-like hiatus semilunaris. (Fig. 20.)

- 3. The depth of the hiatus and infundibulum depends upon the width of the processus uncinatus and the development of the bulla.
- 4. The position of the ostium in the infundibulum presents the last natural difficulty to sound this sinus. It is not, as one would suppose, set in the lateral wall of the nose, flat as a window in the wall of a house, but in such a manner that its direction from within out is forwards, downwards, and outwards, which very materially adds to the difficulty of sounding, as the tip of the instrument must be bent in a corresponding position. It would, therefore, appear that the difficulty in sounding the maxillary sinus does not depend so much upon the size of the ostium as upon its almost inaccessible position in the depths of the infundibulum.

In a certain small number of cases these anatomical structures may be so formed as to permit a probe bent backward on itself at an angle of 60 degrees to be introduced through the natural ostium into the sinus. The entire manipulation, however, is so uncertain and unsatisfactory, at least in my hands, and the needle puncture below the inferior turbinate so swift and sure, that we have long since abandoned attempts at sounding as a diagnostic procedure. The success reported by certain rhinologists in catheterizing this sinus through the natural ostium is probably due to the fact that the end of the catheter either found an accessory ostium or, what is more probable, forced its way through the thin and yielding pars membranacea. In either case it would be practically impossible to judge whether the lavage had occurred through these structures or the natural ostium.

ÆTIOLOGY.

The antrum is more often diseased than its fellow sinuses, because it has one more atiological factor, *i.e.*, the intimate relation of its floor to the roots of the teeth. It will be remembered that the sinuses are usually affected through their ostia, occasionally through the circulatory system. The maxillary sinus not only presents this to a marked degree on account of the extremely unfavorable situation of the ostium, but, in addition, certain affections of the alveolus are prone to, in turn, affect this cavity.

The relation of the teeth to the floor of the sinus has already been discussed (see Anatomy); however, it is well to repeat that the teeth from the canine to the wisdom bear more or less relation to the floor, the second premolar and the first molar being the closest in proximity; therefore, any inflammation around the roots of these could easily be transmitted to the sinus mucosa. We then have the following etiological factors:

- 1. Idiopathic (arising in the sinus itself), rare.
- 2. Direct extension from the nasal mucosa (coryza).
- 3. Infectious diseases (circulatory system).
- 4. From alveolus (contiguity—blood) (continuity—bone).
- 5. Through contamination from overlying sinuses.
- 6. Foreign bodies.
- 7. Traumatism (galvano-cautery and tamponade), direct or indirect. Frostbite.^{228a}
 - 8. Osteomyelitis, tuberculosis, syphilis, and malignant tumors.
 - 9. Chronic or latent empyema.
- 1. Idiopathic.—Disease of the maxillary sinus arising from the direct invasion of bacteria, without other appreciable causes, although reported by various authors, we have never observed.
- 2. Direct Extension from the Nasal Mucosa.—This is the most frequent cause of maxillary sinusitis. Whenever general inflammation of the Schneiderian membrane occurs the mucosa of the sinuses is affected. In all cases of acute coryza there is bound to be more or less inflammation of the maxillary sinus. When general resolution sets in, the sinus membrane also regenerates, and it is only in those cases where the drainage is seriously interfered with that the disease becomes chronic. We can readily see how easily this can occur, especially in the maxillary sinus, where the ostium is situated so high, and the middle turbinate, when swollen, may occlude it. It is not the presence of the secretion so much as the pathological changes in the mucosa occasioned by the pressure and insufficient aëration that causes the disease to become chronic. This will explain the fact that acute maxillary sinusitis is so often observed after the primary nasal affection has disappeared. In repeated attacks of coryza the sinus mucosa which has been the seat of previous attacks will always show an especial predilection for renewed inflammation; in this way the disease may also become chronic.
- 3. Infectious Disease.—The most important of this group is influenza, but the precise reason why this disease shows such a

²²⁸a. Major, of Montreal, has on two occasions succeeded in tracing empyema of the antrum as the direct sequence of frostbite of the cheek. N. Y. Med. Journ., p. 197, Aug. 19, 1893.

marked predisposition to affect the sinuses, a swell as the mode of infection, must for the present remain unanswered.

In Germany and Austria Hungary, influenza plays the great rôle in the eausation of sinus diseases. In America it is different. The explanation of this lies in the fact that Russia, being the original starting point for this disease, the epidemies are not only much more severe in that portion of the world, but return every winter with great regularity. Another cause which is not to be underestimated is the negligence of the poorer folk, especially the peasants, in seeking immediate treatment as soon as the disease is acquired. On this account such pathological changes have often occurred when medical attention is first sought, that serious and often subsequently fatal complications have intervened. In the cities of the United States where dispensaries are to be found on almost every fourth corner, these conditions are practically unknown. These are the main reasons why sinus disease, particularly the severer cases, is more prevalent in Europe than with us.

4. From the Alveolus.—It was formerly thought that every case of antral empyema was directly due to dental infection. This opinion has gradually changed, until now the relation is placed at approximately 20 per cent.

Certain authorities cling more or less tenacionsly to the dental origin, thus Tilley²²⁹ would seem to place it at 100 per cent., Lermoyez²³⁰ more than 50 per cent., Dutrow^{231a} at 65—70 per cent., Dunning^{231b} 50 per cent., Carmody^{231c} 33 per cent. Barnhill^{231c} 25—40 per cent., Andrews^{231c} 10 per cent., Luc²³¹ at 50 per cent. Among those who hold the opposite opinion may be mentioned Cryer²¹⁶ (29 per cent.), L. Turner²³³ (30 per cent.), Richards²³⁴ (25 to 30 per cent.), Piffl²³⁵ (26 per cent.), and Hajek²³⁶ (8 per cent.).

As far as we have been able to ascertain by a careful review of our own cases we would place the proportion at from 20 to 30 per cent. It is impossible to fix on a definite figure, as in certain instances where the teeth were affected, it was evident that the dental disturbances were secondary to the sinus affection. This was proven by the skiagrapic pictures which clearly showed the ostitis extending downward from the floor of the diseased antrum toward the apices of the roots of the healthy teeth (first and second molars).

The supposition previously existed that a carious tooth caused the infection simply by direct extension into the sinus by

^{229.} Tilley: Suppuration of the Maxillary Antrum, with Special Reference to Diagnosis and Treatment. Laryngoscope, p. 97, 1904. 230. Lermoyez: A discussion on the Ultimate Results of Surgical Operation, etc. Journ. of Lary., p. 576, 1902. 231. Luc: Leçons sur le suppuration, etc., p. 274, 1910. 231a. Dutrow: The Diagnosis and Treatment of Maxillary Sinusitis. Trans. Am. Acad. of Ophthalmology and Oto-Laryng, p. 286, 1920. Laryngoscope, p. 296, May, 1921. 231b. Dunning: Surgical Treatment of Chronic Maxillary Sinusitis of Oral Origin Journ. Am. Med. Assn., p. 1391, Nov. 20, 1920. 231c. Discussion to Dutrow. 231a. 232. Cryer: Anatomy of the Face, p. 64, 1901. 233. L. Turner and Lewis: A Further Study of the Bacteriology of Suppuration in the Accessory Sinuses of the Nose. Edinburgh Med. Journ., Apr., p. 293, 1910. 234. Richards: Origin of Antral Empyemata. Ann. Otol., Rhin. and Lary., p. 76, 1905. 235. Piffl: Zur Operation u. Casuistik der Chron. Oberkieferhöhleneiterungen. Prager med. Wochen., No. 17, 18, 1906. 236. Hajek: Ein Beitrag zur Kenntniss des dentalen Empyems der Kieferhöhlen, etc. Wiener klin. Woch., No. 16, 1908.

continuity, being practically always limited to the second bicuspid or first two molars. We have now discovered that this is but one of several ways whereby antral infection results from dental origin.

- a. By direct continuity (carious tooth).
- b. Through periostitis.
- c. Through the circulatory system.
- d. Circumscribed or diffuse ostitis of the alveolar process.
- e. Rupture of an infected dentigerous cyst.
- f. Secondary to extraction of teeth. This infection may occur in three ways.^{236a}
- (1) Where roots of teeth lie bare within the antrum and on extraction leave a fistula which leads directly into the mouth thus permitting infection to occur by direct passage of pathogenic micro-organisms. This I believe to be exceedingly rare as I do not recall even having seen an anatomical preparation in which the roots were not at least covered over by the lining membrane of the sinus.
- (2) Where the dental roots penetrate the osseus floor of the sinus but are covered by the sinus mucosa. After extraction, through injudicious probing or infection, suppuration occurs which melts away the soft tissues with a general infection of the sinus cavity. This I think is more theoretical than actual for general experience shows that when a point of focal infection is removed in sinus work the remaining portion of the sinus frequently returns to normal and if not already diseased, practically never becomes so after the operation. The tolerance of the healthy antrum to purulent secretion from over-lying sinuses without itself becoming infected is too well known for detailed description.
- (3) Directly as a result of traumatism from the improper extraction of teeth. This may occur from the twisting and turning in the endeavor to loosen the roots whereby the apices of the roots are forced through the antral floor. The same condition may occur where the root has been broken off and in the attempt to grasp it, the fragment is pushed through the floor into the sinus cavity.

²³⁶a. Lyons: Empyema of the Antrum of Highmore secondary to Extraction of Teeth Journ. Am. Med. Assn., p. 487, Feb., 1922.

- a. By direct continuity. Three forms are observed: 1. Manifest caries.2. Hidden caries.3. Dead teeth.
- a. Direct Continuity.—(1) Manifest caries: After the caries has attacked the enamel, dentin, and pulp successively, the higher toward the root of the tooth it reaches, just that much more difficult is the drainage. The dental canal finally becomes obstructed, the carious process breaks through the apex of the root, with the formation of an abscess. The constantly-accumulating pus seeks an outward passage, which occurs either into the gum or into the maxillary sinus, with the formation of an acute antral empyema.
- (2) Hidden caries: Infection from this source usually occurs beneath a filling or crown. The process may be so insidious as to entirely escape the notice of the patient; however, on close questioning, the history of trouble with that tooth is usually elicited. The pathological process is precisely the same as that with manifest caries.
- (3) Dead teeth: Teeth in which the nerve has been killed exhibit little reaction against bacterial invasion, consequently infection easily gains entrance to the root without any subjective symptoms. The pulp becomes easily infected through the dentin, as the latter does not react as a sound tooth. When a rupture of an acute abscess of a tooth root into the maxillary sinus occurs the symptoms are so marked as to be almost unmistakable. The gum and alveolar process directly above the offending tooth are red. swollen, and shiny in appearance, and extremely tender on deep palpation. Aching in the affected tooth, as well as a feeling that the tooth is longer than its fellows, is marked. On percussion it is exquisitely sensitive. These symptoms of pain and tenderness may suddenly subside on rupture of the abscess into the antrum. Symptoms of a fætid purulent discharge from the maxillary sinus now for the first time present themselves. On examination of the tooth it is possible to introduce a fine sound through the socket directly into the antrum. This, however, does not always hold true, as there may be present 1 mm. or more of cancellous bone through which the inflammatory process has passed without its being broken and liquefied.
 - b. Through Periostitis.—Periostitis of the alveolar process is

usually dependent upon an earlier periosteal abscess, yet may result from constant irritation by grinding, especially when a neighboring tooth has been extracted. The careless extraction of a tooth seems also to be the predisposing moment in many of these cases, although the simple opening of the antrum by drawing a tooth is not in itself sufficient grounds to cause an infection.* If several millimetres of spongy bone lie between the root apex and the antral cavity, the periostitis may cause a circumscribed ostitis of this cancellated bony partition. Under these circumstances, after extracting the tooth, the drill will easily penetrate the intervening osseous structure which has become softened by the disease and penetrate the antrum. It must, however, be mentioned that the thicker the layer of bone between the teeth and the floor of the antrum, the less the liability of the individual to contract maxillary sinusitis from dental caries. Hajek^{236b} mentions a curious route of infection from periostitis. The second left incisor was carious. from which sprang a periostitis. The infection gradually spread upward through the pyriform aperture to the floor of the nose and infected the antrum, spreading by contiguity through the inferior nasal passage.

c. Through the Circulation. 237—The intimate anastomosis of the antral and dental veins explains how readily infection can extend from one to another. While this hypothesis has not definitely been proved, nevertheless, in those cases where a tooth has been extracted preparatory to the Cowper operation, and a considerable layer of apparently normal bone must be pierced before the sinus is reached, we can assure ourselves that the circulatory system has acted in a large measure as a medium of transmission for the infecting micro-organisms. Microscopical examination of these cases would show a healthy area of bone between the focus of infection at the root of the tooth and the secondary area on the nasal mucosa of the sinus.

d. Circumscribed or Diffuse Ostitis of the Alveolar Process.— This is especially easy to diagnose, for here we have a purulent inflammation of the alveolus. With circumscribed ostitis frequently a portion of bone is necrosed; the empyema does not heal until this sequestrum has either been removed or sloughed off. The

236b. Hajek: Lehrbuch, 1915, S.71. 237. Strübel: Ueber die Beziehungen der Gefässe der Kieferhöhle zu denen der Zähne. Monatschr. f. Ohrenheilkunde, No. 6, S. 249, 1904.

^{*}Hajek (p. 71, note) lays particular stress upon this fact, and cites four eases in which direct communication between the mouth and antrum had been established after extraction of teeth, yet no sign of inflammation in the sinus was, or ever had been, present.

pathognomonic symptom of these cases is the exquisitely fœtid odor to the purulent secretion, which is always of extreme disgust to the patient. In these cases, even after extraction of the tooth in the diseased area, there is usually no direct communication with the sinus, in contradistinction to the root abscess. The abscess also exhibits a tendency to rupture outward, thus forming a fistula from the maxillary sinus through the alveolus into the mouth. The exact course the infection follows in these cases has never been satisfactorily proved. Tilley ^{237a} believes it occurs through the lymphchannels, while Killian ^{237b} and Zarnico ^{237c} contend that it travels along the spaces for the vessels and nerves. Hajek ^{237d} advances the theory that it makes its way through the canaliculi in the bone in precisely the same manner as has been observed in the posterior wall of the frontal sinus and in the superior wall of the sphenoid.

e. Rupture of an Infected Dentigerous Cyst into the Antrum.— This possibility has been mentioned, but, on account of its extreme rarity, deserves no further consideration.

Finally, it must not be forgotten that dental trouble may be secondary to the sinus disease. A glance at Figs. 45 and 51 will show us that roots of previously healthy teeth may become diseased through inflammation due to their close proximity to infectious material. That this does occur will be illustrated in the following case:

H. K., 40 years. Acute maxillary sinusitis. No history of dental trouble on that side. Sinusitis cured by intranasal puncture and frequent lavages. Several weeks afterwards noted pain in second bicuspid on diseased side, sensitive to percussion. On lavage no pus or secretion in the antrum. Tooth extracted, root inflamed with beginning abscess formation. Body of tooth perfectly sound. Patient experienced no further trouble either from site of jaw or of sinus.

5. Through Contamination from Overlying Sinuses.—This can occur only from the frontal and possibly anterior ethmoidal under certain anatomical and pathological conditions. The anatomical conditions are that the uncinate process must be of sufficient width to carry and guide the purulent secretion to its posterior extremity, and the maxillary ostiums the sinus. The pathological conditions are that the sinus mucosa must be in a condition to become infected from the secretion.

²³⁷a. Tilley: Some Observations upon Suppurations of the Maxillary Antrum. Trans. of the Odontological Society of Great Britain, 1903. 237b. Killian: Münch. med. Woch., Nos. 32 and 33, 1892. 237c. Zarnico: Lehrbuch, S. 608, 1910. 237d. Hajek: Lehrbuch, II Auflage, S. 66.

The mucosa of the sinuses exhibits great tolerance toward purulent secretion before becoming infected, as the following case will illustrate: A. A., 40 years, frontal sinus trouble for several years. No maxillary trouble. After several weeks' treatment the secretion became thin and watery but did not entirely cease. Before discharging her, an exploratory needle puncture of maxillary sinus was made, which brought out a considerable quantity of thick purulent material. In forty-eight hours another puncture was made and the injected fluid returned perfectly clear. This was substantiated a few days later, showing that the antrum had merely acted in the capacity of a reservoir and was not itself affected.*

- 6. Foreign Bodies.²³⁸⁻²³⁹—Sinus suppuration can be occasioned by the action of foreign bodies which have found their way into the antrum. The mode of ingress may occur in three ways:
- (1) Through the natural ostium or an accessory ostium without injury to the sinus walls or mucosa. In this manner many varied substances may find lodgement in the antrum, as blood, vomited matter, snuff, parasites, and even worms. Chloride of iron, which has been used to control epistaxis, has been known to enter the maxillary sinus and set up a purulent discharge.
- (2) Through the osseous walls, with injury to the mucosa. This may occur either through the nasal or the anterior maxillary wall.
- (3) Through an artificial opening in the alveolus. When a foreign body enters either the antrum without external force (through the ostium) it must either be infected or irritating to the lining mucosa in order to cause an immediate empyema. In the course of time the irritation produced will ultimately lead on to infection, although it will depend largely upon the nature of the penetrating substance as to the exact pathological condition evoked. We must always bear in mind the tolerance of the lining mucosa to extrinsic bodies without itself becoming greatly affected, as we see in those cases in which the maxillary sinus acts as a reservoir for the sinuses lying superiorly.

Supernumerary and inverted teeth, 239a by their growth upward into the floor of the antrum, may produce sufficient irritation to lower the vitality of the mucosa and become the focus of a spreading infection which subsequently involves the entire cavity of the sinus

7. Traumatism—Direct and Indirect.—Under this heading we understand an empyema set up directly as the result of an injury either to the external or nasal walls. Through the external walls:

*Foreign bodies of an asentic nature have been known to lie dormant in the antrum

roreign bodies of an asebute nature have been known to be dormant in the antrum for years until an acute infection caused their presence to become manifest.

238. Killian: Fremdkörper in der Kieferhöhle. Heymann's Handbuch Die Nase, S. 1008, 1900.

239. Newcomb: Foreign Bodies in the Antrum. Trans. Am. Lary. Assn., p. 106, 1911.

239a. George Mackenzie: Two Cases of Maxillary Sinus Involvement. Homeo. Eye, Ear and Throat Jour., Jan., 1910.

This is usually the result of an accident from a fall, blows of a blunt instrument, unskilled extraction of teeth, etc.

Ends of tooth roots which have been broken off and forced into the sinus through attempts at extraction have caused a purulent discharge in this cavity. Chamberlin 240 recently communicated an interesting case in which the dentist, in extracting a wisdom tooth, unintentionally broke off one of the roots, which, during attempts at further extraction, was forced into the antrum, setting up a purulent inflammation. During irrigation through a needle puncture the broken root was washed out into the nasal cavity and removed, the patient promptly recovering.

The empyema is occasioned by the wounding of the mucous membrane, which subsequently becomes infected either from the putrefaction of the free blood which has accumulated in the cavity, or from the lack of resistance of the mucosa, due to the injury causing a favorable soil for the growing of the micro-organisms of suppuration.

The antral mucosa possesses decided resisting powers toward secondary infection after an injury. As a rule, healing by primary intention will take place under simple antiseptic dressings, even though the injury be extensive.²⁴¹

Indirect.—Through the nasal wall: This probably occurs through wounding the pars membranacea, followed by subsequent infection. This may be caused by galvanocautery of the ethmoid region,²⁴² tamponing the nose,²⁴³ and intranasal surgical procedures.²⁴⁴

8. Osteomyelitis, Syphilis, Tuberculosis, and Malignant Tumors.—Osteomyelitis.—While this affection as an ætiological factor in purulent inflammation of the mucosa is not uncommon during the first years of infant life, after that time it is extremely rare, especially after puberty. Cases of sinusitis, however, have been reported ²⁴⁵ which were clearly the result of a pre-existing osteomyelitis.

Syphilis.—Maxillary sinus empyema as a result of syphilitic infection can occur only through necrosis of some portion of the bony wall through the dissolution of a tertiary lesion. The nasal wall beneath the inferior turbinate and the anterior wall have been reported thus affected,²⁴⁶ but the process is rare enough, as the extreme paucity of the reported cases will substantiate.

^{240.} W. C. Chamberlin. Personal communication, 1915. 241. Haga: Krieg chirurgische Erf. aus dem Chin.-Jap. Kriege, '94-97. Berlin, 1897. 242. Tilley (229), p. 102. 243. Avellis: Einige kurze klin. Bermerk. z. Lehre vom Kieferhöhlenempyem. Arch. f. Lary., Bd. 2, 1895. 244. Wertheim: Beitr. z. Path. u. klin. der Erkrank. d. Nasennebenhöhlen. Arch. f. Lary., Bd. 11, S. 80, 1901. 245. Menzel: Ueber primäre akute Osteomyelitis des Oberkiefers. Arch. f. Lary., Bd. 21, S. 100, 1909. 246. Neufeld: Tuberculose, Syphilis und Kieferhöhleneiterungen. Arch. f. Lary., Bd. 17, S. 215, 1905.

Tuberculosis.—Tubercular disease of the antrum occurs more frequently than with the neighboring sinuses, yet is of itself of great rarity. Koschier ²⁴⁷ reported two cases in which he believed the disease was quite primary, and shortly afterward Coakley ²⁴⁸ published a similar case. A permanent cure followed the radical operation in both instances. The disease is usually dependent upon a focus of infection in some removed portion of the body which secondarily attacks the bone in the immediate vicinity of the sinus cavity. The seats of predilection for this process seem to be the alveolus of the superior maxillary and the lateral nasal wall. In true tubercular infection the bacillus will always be found on microscopical examination. ^{247a}

Malignant Tumors.—Sarcomas, and particularly rapidly-proliferating epitheliomas, on account of their poor blood supply, can break down and ulcerate, thus producing, by continuity, a purulent process within the sinus cavity. This form of empyema is characterized by the peculiar intensive odor of the discharge and its being mixed with blood and broken-down portions of the tumor. The lateral nasal wall is also usually displaced inward toward the nasal septum, thus greatly narrowing the nasal cavity on the affected side. The maxillary sinus is the seat of malignant disease more often than all the remaining sinuses together.

9. Chronic or Latent Empyema.—Under certain circumstances maxillary sinus empyema may take its inception in a chronic form, particularly when the disease occurs from the alveolus. This is due to the primary irritation being mild and continued for some length of time, allowing the mucous membrane to react and fortify itself against the infection. The mucosa, however, finally succumbs to the progressive inflammation, and a well-marked case of chronic empyema results.

Sequelæ and Unusual Conditions Found in the Maxillary Sinus. ${}_{\rm CYSTS.}^{249}$

Two distinct varieties of cyst formation are found in the maxillary sinus: 1. Mucoid or retention cysts. 2. Dentigerous cysts.

1. The *mucoid cyst* is characterized by single or multiple, semispherical, yellow or whitish protuberances on the floor or the nasal

^{247.} Kosehier: Wiener Laryng. Gellsch. Monatf. Ohrenhk., S. 43, 1901. 247a. Coeks: Tubereulosis of the Maxillary Antrum with Tubercle Baeilli Present in the Washings from the Antral Cavity. Laryngoseope, p. 766, 1914. 248. Coakley: A Case of Tuberculosis of the Antrum of Highmore. N. Y. Univ. Bulletin of Med. Sciences, p. 121, 1902. 249. Alexander: Die Schleimhauteysten der Oberkieferhöhle. Arch. f. Lary., Bd. 6, S. 116, 1897.

wall of the antrum, ranging in size from a millet seed to that of a walnut. (Fig. 64.) Occasionally they may grow to such an extent as to completely fill the antral cavity. (Fig. 65.) As the name implies, they are occasioned by obstruction to the glandular outlets, due to some form of inflammation in the immediate neighborhood. This inflammation may be in a localized area of the mucosa,²⁵⁰ as they do not necessarily depend upon any previous sinusitis.

The primary contents of these cysts consist of a watery, albuminous liquid containing leucocytes and degenerated epithelium,



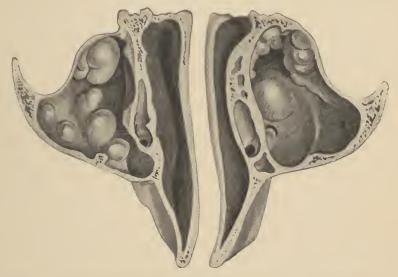

F_{1G}. 64.—Cross section through both maxillary sinuses showing many small mucoid cysts. (After Giraldes.)

which later becomes solid through a caseous degeneration. No symptoms are occasioned by the presence of these new growths in their original state, as most examples have been found at the autopsy which were never suspected during the life of the individual.

2. Dentigerous Cysts (Cyst of Dental Origin).—These are caused by disturbances in dentition. Two varieties may be distinguished: ²⁵¹ 1. Those due to retention of unerupted teeth (improper development)—rare. These being due to some disturbance in the embryonal development, usually take their origin coincidently with the eruption of the second teeth. They are characterized by having mature teeth growing from their internal

^{250.} Tunis (225), p. 931. 251. Heath: Injuries and Diseases of the Jaws, p. 367, 1867, London.

walls and ranging free into the cavity of the cyst. Oppikofer ^{251a} has reported in detail one of these cases with illustration. (Fig. 66.)

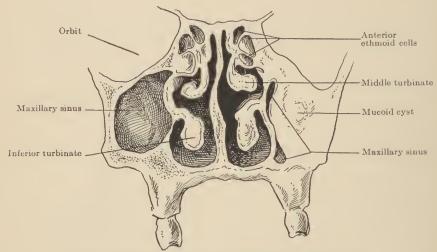

Fig. 65.—Large glandular mucoid cyst almost filling antrum of left side.

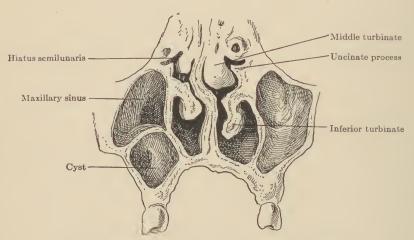

Fig. 66.—Dentigerous or true bone cyst of an antrum on right side.

2. Those due to inflammatory changes in the root membrane of an infected tooth (periodontal).

The latter cyst is formed by a sac of tough connective tissue, which enlarges in an upward direction both into the spongy bone

and into the maxillary sinus. (Fig. 66.) It does not cease growing until an opening is found which allows the escape of the continually-forming secretion either into the nose or into the mouth. The normal contents consist of a straw-colored, watery liquid, often containing cholesterin, but when infected becomes thick, brownish or chocolate-colored, sometimes degenerating into a cheesy mass.

Hydrops antri is a name often falsely given to these cysts which contain thin, watery fluid.

ÆTIOLOGY AND PATHOLOGY. — Inflammatory changes in the root membrane. After a tooth has become carious, micro-organisms find their way into the canal, causing a peridontitis at the extremity of the root. This inflammation results in the formation of a minute cyst on the tip of the root. (Fig. 67.) If the tooth is drawn at this stage, the cyst will frequently be simultaneously extracted. If, however, the irritation continues, and the canal becomes closed, retention of the inflammatory products will take place with subsequent dilatation and cyst formation.

Symptoms.—In the earlier stages all symptoms may be lacking, as the growth takes place painlessly, and not until marked swelling occurs does the patient pay any particular note to the condition. During the later stages a hard, bony distention may be felt directly over the antrum in the region of the ala of the nose. In the alveolar

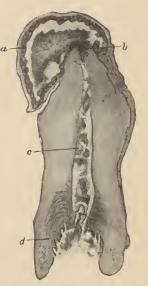

Fig. 67.—Section through a tooth and root cysts (after Hoffmann). a, cyst wall; b, granulation tissue; c, necrotic pulp; d, carious portion of tooth.

region this swelling may yield slightly to pressure, emitting a parchment-like crackling, this being due to the partial absorption of bone from the ever-increasing pressure of the cyst.

Occasionally the lateral nasal wall is pushed inward toward the septum, and even the roof of the mouth may show swelling over a considerable area. The cyst continues to enlarge until rupture either into the maxillary sinus, nose, or mouth occurs. If rupture takes place into the antrum, all the symptoms of a true maxillary sinusitis will supervene.

Diagnosis.²⁵³—Dilatation of the anterior sinus wall, in itself, is enough to clear the diagnosis, as this condition is unknown in sinusitis. The parchment-like feeling, as well as inward distention, of

^{252.} Hoffman: Zur Path. der Kiefercysten. Zeitschr. f. Lary., Bd. 3, S. 467, 1911. 253. Kudert: Ueber die Differential Diagnose zwischen Cysten und Antrum-Empyem. Arch. f. Lary., Bd. 16, S. 502, 1904.

the lateral nasal wall will aid in arriving at a true perception of the condition. If a fistulous communication is present in the mouth, insert cannula and wash out, and, in the event of a cyst being at hand, the injected liquid will return from the same opening and not through the nose. If any doubt remains, a sound may be introduced until the superior wall is reached. The instrument is then withdrawn and measured on the face, and the point will not reach to the inferior orbital plate. A trocar can now be introduced and pierce the roof of the cyst. Water injected through the cannula will return by way of the nose.²⁵⁴ For differential diagnosis between cyst and sinusitis, see page 155.

TREATMENT.²⁵⁵⁻²⁵⁶—Nothing but a radical operation will prove of the slightest benefit in these cases. The entire anterior wall of the cyst must be resected via the canine fossa, and, as the inner lining of the cyst is similar to mucosa of the mouth, no curettage is practised, but these structures allowed to unite, thereby forming one continuous cavity. After a longer or shorter lapse of time the cyst cavity becomes more or less obliterated and a perfect cure results.

This will be of value only when the cyst is very small; when it has assumed large proportions, a radical operation which resects all of its wall, thus obliterating it, and making a large counter opening into the nose, is absolutely indicated in order to bring about a definite cure.

CASEOUS METAMORPHOSIS (VERKASUNG).83, 257, 258

This consists of a fatty degeneration of the pus-corpuscles of the exudate with the formation of detritus from broken-down cells and a degenerated epithelium, the entire cavity of the antrum being thus filled with a solid or semi-solid mass of material having the consistency of "cottage" cheese.

This condition occurs in both acute and chronic empyema, but seems to be associated more particularly with the latter. The actual circumstances which lead on to this metamorphosis have never been satisfactorily explained, although it seems the explanation would lie in the fact that the mucous membrane has regenerated

^{254.} Cobb: Dentigerous Cysts. Laryngoscope, vol. 9, p. 397, 1900. 255. Andereya: Zur diagnose und Behandlung der Oberkiefercysten. Arch. f. Laryn., Bd. 20, S. 287, 1908. 256. Bautze: Beitrag zur Lehre von den Kieferzysten. Zeitsehr. f. Laryn., Bd. 4, S. 99, 1911. 257. Fischenich: Zur Frage der Verkäsung des Kieferhöhlenempyems. Verh. süddeut. Lary., S. 526, 1902. 258. Bouvier: Käsiges Kieferhöhlenempyem mit hochgradiger Verdrängung der Nasenscheidewand. Verh. d. ver. deutsch. Lary., S. 203, 1911.

sufficiently to throw off the disease. In any case the mucosa is no longer affected and the caseous mass occupies only the position of a foreign body. This is proved by the circumstance that it is only necessary to expel the mass by one or two lavages in order to bring about a permanent cure.

Several conditions may be confused with, or result in, cheesy degeneration:

- 1. The so-called cases of rhinitis caseosa are undoubtedly identical with the above, except, in the former, cheesy masses force their way through the ostium into the nose.
- 2. Purulent material which has been secreted above in the frontal or ethmoidal sinuses may flow into the antrum and, losing its moisture, assume inspissated and cheesy characteristics without in any way infecting the antral mucosa.
- 3. A large mucoid cyst situated in the maxillary antrum may become solidified and by its growth cause certain pressure symptoms which lead to its discovery. (Fig. 65.) As only the contents would be brought to light, their similarity to the genuine caseous degenerated pus would warrant a diagnosis of "verkasung." The symptoms of this condition are those of a very mild case of maxillary sinusitis without free pus being visible in the nose on account of obstruction of the outlet. If the ostium is free, only a thin, serous discharge is frequently observed. On needle puncture it will at first be difficult to force through irrigating liquid, but, once started, cheesy masses with fætid odor will be expelled. It often requires several irrigations before the entire cavity is rid of this material, but after thorough evacuation no return of the condition need be feared.

MUCOUS POLYPS.

Polypoid growths and hypertrophies in conjunction with a purulent discharge are commonly met with in the maxillary sinus, more rarely associated with a serous discharge. Single polyps sometimes attached to a long pedicle and unassociated with suppuration occasionally take their origin in the mucosa of the antrum. These usually find their way into the nasal cavity through an accessory ostium or by causing an artificial accessory ostium by pressure ulceration through the pars membranacea. These polyps have been forced through the normal ostium by lavage following needle puncture.^{258a} After emerging from the sinus they enlarge

by growing backward, and may form a so-called solitary choanal

polyp. (See page 66.)

Treatment.—If the pedicle of the polyp is seized with a Grünwald forceps close to its exit from the ostium, and with a sharp, quick pull torn from its attachment to the sinus mucosa, the entire mass can be removed in toto. After such a removal they show little tendency to return. It is but rarely necessary to open the antrum through the canine fossa in order to permanently eradicate these large polypoid hypertrophies.

MEMBRANOUS FORMATION IN THE MAXILLARY SINUS.

Membranous deposits have been known to occur within the antrum independent of the presence of the diphtheric organism. As a rule, these are the results of traumatism, but may be of infective origin. Indeed, a case has been described in which the infection was so virulent as to ultimately lead to the death of the individual.^{258b}

STONE FORMATION IN THE MAXILLARY SINUS.

Six cases in all have been published of this rare occurrence. ²⁵⁹⁻²⁶⁰ In all instances they cause symptoms of an acute maxillary empyema associated with considerable pain. The concrements varied in size from a pea to that of a walnut, were of reddish, brownish, or brownish-yellow color, being composed of lime salts, magnesia and phosphoric acid, and those that were sawed had no foreign body as a nucleus. No pathognomonic symptoms were present, nor any theories advanced as to their probable genesis.

MUCOCELE OF MAXILLARY SINUS.

Although isolated cases have been reported from time to time, ²⁶¹⁻²⁶² it is doubtful if these were true mucoceles. In every instance the contents were of decidedly fluid nature, while it is well known that those of the frontal sinus and ethmoid labyrinth contain a semi-solid, gelatinous substance. Under these circumstances we would be justified in considering the former as a species of cystic enlargement.

CHOLESTEATOMA FORMATION. 263

This is characterized by the formation of a whitish or grayish mass within the sinus, distinctly lamellated, having an extremely

²⁵⁸b. Kaufman: A Case of Membranous Infection of the Nose and Antrum, Resulting Fatally. Laryngoscope, p. 488, 1917. 259. Oppikoffer: Ueber Steinbildung in der Kieferhöhle. Arch. f. Lary., Bd. 20, S. 31, 1908. 260. Mühlen: Ein Fall von Steinbildung in der Kiefer und Keilbeinhöhle. Arch. f. Lary., Bd. 21, S. 371, 1908. 261. Hastings: Mucocele of the Nasal Accessory Sinuses. Ann. Otol., Rhin. and Laryn., p. 641, Sept., 1911. 262. Lack (65). 263. Winckler: Zur Kausistik des Kieferhöhlencholesteatoms. Zeit. f. Laryn., Bd, 2. S. 251, 1910.

fœtid odor and showing the presence of cholesterin crystals. According to their origin they are divided into: (1) primary or true cholesteatoma; (2) secondary or false.

- 1. The true cholesteatoma is undoubtedly of fætal origin, being due to some disturbance in the normal embryonal growth of the epidermis causing an untoward proliferation into the bones of the sinus, which acts as the nidus for the subsequent formation of the tumor. Deep-seated, involving underlying bone.
- 2. The secondary or false cholesteatoma is caused by a metaplasia of the normal cylinder epithelium of the sinus which takes place either direct from the diseased atrophic nasal mucosa or through a fistulous passage into the mouth. Superficial only affecting mucosa.

The squamous epithelium grows through the opening until it meets with the inflamed cilated lining of the sinus. Being unable to unite with it, the epidermis grows in layer form, which soon finds insufficient nourishment and dies, another layer taking its place. In this way we can account for the laminated structure which has very aptly been likened unto the layers of an onion. An external or fistulous opening is necessary in order for this to form.

Symptoms.—The subjective disturbances occasioned by these bodies depend upon their size and the pressure exerted upon the sinus walls. When the cholesteatomatous mass fills the antrum bulging of the walls is noted, accompanied by intense pain. Tenderness is marked over the entire area, with swelling of the lower lid. The nares on the affected side is filled with fætid pus and the inferior turbinate markedly congested.

Operation will disclose a desquamative inflammatory mass of moist caseous lamellated epithelium and putrefying detritus with an extremely fætid odor, which, if a true cholesteatoma, will be intimately adherent to the underlying bone; if secondary, will allow itself to be shelled out *en masse*. In the embryonal form unless all of the membrane is removed at the time of operation a recurrence will certainly take place.

The secondary form in contradistinction to the former, being caused by the sinusitis, will respond readily to operative treatment.

DIAGNOSIS.

When a patient presents himself for examination and empyema of the maxillary sinus is suspected there is but one method which will give definite information: exploratory needle puncture. If pus appears either by aspiration * or by lavage, one is absolutely

^{*} Needle puncture with aspiration may fail to bring out the secretion, especially if the pus has become inspissated or degenerated into caseous masses. For bacteriological examinations, however, it is most useful to obtain pure cultures of the infecting micro-organisms.

certain that the antrum contained the purulent secretion. Whether the sinus itself secreted the product or whether it acted in the capacity of a reservoir for material which had been secreted in one or more of the overlying sinuses is a matter to be subsequently determined. Having ascertained that the maxillary sinus contained a pathological secretion, our next step is to find the cause and source of the pus.

Examination of the Mouth.—A certain proportion of cases, twenty to thirty per cent., take their origin from caries of a tooth. This fact can almost always be elicited by the history and by visual and tactile examinations, and if this should prove to be the case, further delay is unnecessary, as our plan of treatment is clearly indicated. The method for examining the teeth is as follows: With a small, heavy metal instrument, such as the handle of a laryngoscopic mirror, the upper teeth are gently tapped to elicit unnatural tenderness. If this is present in a certain tooth, it is probably due to a periodontitis around the root. Hot and cold water are next tried, and if hypersensitiveness is noted an inflammatory condition of the dentin must be suspected. Finally the positive pole of a weak electric current placed on the well-isolated tooth will substantiate our tests. If a pulpitis is present, considerable pain will be elicited from the diseased tooth; the others will react normally. If the tooth is dead, the current will cause no reaction. This must also be viewed with suspicion. If any doubt remains, an X-ray picture will speedily disclose the exact condition of the alveolus and roots of teeth.

Cowper Method of Treatment.—Extract the diseased tooth or root and bore an opening through the alveolus. If, on the other hand, in spite of our endeavors to find some past or present alveolar trouble, no signs or symptoms indicate that such was or had ever been the case, what is the next procedure to be adopted? The extraction of sound teeth for the purposes of diagnosis has long since then abandoned as obsolete, as it is manifestly absurd to sacrifice teeth when we have so many other and simpler means at hand, not to speak of the annoyance and inconvenience of the aftertreatment should an empyema be found; therefore, to conclude our diagnosis, it is only necessary that the simple needle puncture with thorough lavage be continued daily for perhaps a week, as this

²⁶³a. Weski: Die moderne Zahnarztliche Diagnostik im Dienste der Rhinologie und Otologie. Zeit. f. Laryng., Bd. 3, S. 375, 1911.

procedure alone often brings about a complete cure; under which circumstances, no more pus being visible in the nose by rhinoscopy, the diagnosis is positively established that the maxillary sinus was not only primarily at fault, but that its lining mucous membrane was in a condition to quickly regenerate as soon as it had been relieved of its irritating pathological contents.

It must be borne in mind that one or more of the overlying sinuses may have been primarily affected and later healed spontaneously, a certain amount of secretion having found its way into the antrum and there remaining. Under such circumstances one of two things must necessarily happen. Either 1. The secretion remains dormant, gradually draining from the action of the cilia and the recumbent position of the patient, or 2. The secretion contains microorganisms of a virulent form which quickly infect the mucous membrane of the antrum causing a typical case of acute maxillary sinus empyema. The author is of the opinion that the first condition frequently occurs, the second, but rarely, as it has been pointed out that the mucous membrane of the antrum may tolerate the presence of purulent secretion for a long period of time without itself becoming infected. Whether infection occurs, depends more upon the virulence of the contained micro-organisms than upon the quantity of pus involved.

Should the continued lavage through the needle produce no change in the quality or quantity of the secretion, it is imperative that the anterior half of the middle turbinate be removed: (1) to enable one to ascertain whether the ethmoidal cells, or the frontal sinus, are secreting pus; (2) to lay bare the ostium of the maxillary sinus.

During the interval while the wound is healing, nothing can be done except to continue the conservative treatment, because the bleeding which results from the lightest manipulations in the frontal region would so obscure the field as to make observations practically valueless.

After the part has sufficiently healed (four or five days) make the needle puncture and lavage as usual, then wash the nares with normal salt solution and allow the patient to wait in an adjoining room for one-half to three-quarters of an hour.

If an examination is now made and no pus is seen in the middle nasal passage, it is *prima facie* evidence that only the maxillary sinus has been affected. If, on the other hand, an appreciable quantity of purulent secretion is seen oozing out from the region of the hiatus semilunaris, it is definitely established that one or both of the overlying sinuses is also diseased, as it is manifestly impossible for the mucous membrane of the maxillary sinus to

secrete so freely that the entire cavity fills up and overflows in the short space of time that the patient remains in the waiting room.

Our next problem is to determine whether both the maxillary and the fronto-ethmoidal * sinuses are affected or whether the fronto-ethmoidal alone, the maxillary merely acting as a reservoir for a portion of the purulent material which has been secreted by the mucous membrane of the former. This may be easily and quickly ascertained by the following procedure: Wash out the maxillary sinus as usual (preferably in the morning) after the nasal cavities have been cleaned, pack selvaged strips of gauze lightly but sufficient to exclude immediate penetration in the region of the ductus naso-frontalis, requesting the patient to return the same afternoon for further inspection. Remove the gauze and wash out the nares. The needle puncture is now made, and if the sinus has been the receptacle for pus secreted above, the injected solution will return unchanged.

CLOSED EMPYEMA OF MAXILLARY SINUS.

This condition is caused by partial or complete occlusion of the ostium, causing stagnation of the secretion. An almost infallible sign of this condition during an attack of maxillary sinusitis is bulging of the pars membranacea in the middle nasal passage, without any trace of secretion being visible in the nose. A tumor in the maxillary sinus could also simulate this condition.

Adjuncts to Diagnosis.

Transillumination.—This method is applied in the following manner: The room must be as dark as possible. After the eyes have become accustomed to the darkness, a small electric globe is placed in the patient's mouth (care being taken to remove false teeth if present), and the current applied after the lips are compressed. With a rheostat the illumination should be gradually brightened to the full capacity of the lamp. Bright spots should appear in the canine fossa (Plate 3) and in the infra-orbital regions; the pupils are also dimly lighted.²⁶⁴ Any differences in the illuminations of the sides must be quickly noted; also the subjective symptoms of the patient. This procedure should be re-

^{*}The term, fronto-ethmoidal, is used because the frontal sinus is rarely if ever alone affected; some of the anterior ethmoidal cells invariably are sympathetically diseased. (See Anatomy of Frontal Sinus.)

^{264.} Brown, Kelly: Transillumination of the Antrum of Highmore. Brit. Med. Journ., vol. 1, p. 650, 1905.

peated several times by turning on the light in order to confirm as far as possible the first impressions. If strongly marked unilateral shadows occur, it is presumed that empyema is present on that side.

Mechanism of Transillumination.²⁶⁵—When the current is applied, the lamp being in the mouth, some of the rays enter the maxillary sinus through the alveolus, but the majority first enter the nasal chambers and are reflected through the lateral nasal wall into the antrum (chiefly through the inferior meatus). If sufficient illumination is present the rays will then penetrate the superior or orbital wall and impinge upon the retina, thus giving the subjective sensation of light to the patient.

Actual Cause of Shadow Formation.—Unilateral shadows unfortunately do not always mean that a disease exists on that side. Inequalities in the anatomical formation of the bone are among the chief causes of error. It is now a matter of common knowledge that equalized transillumination of the maxillary region is the exception rather than the rule.

Purulent secretion en masse is supposed to arrest the rays of light, thereby causing more or less well-defined shadows on the affected side, depending upon the thickness of the secretion. As a matter of fact, this cannot be depended upon, as it has been demonstrated that an antrum filled with pus may be as translucent as the opposite unaffected side. What, then, causes the area of darkness in diseased sinuses? This question is best answered by the following hypothetical case: A patient shows maxillary sinus empyema on transillumination. A needle puncture is made and a large quantity of purulent secretion is expelled. Again the transillumination test is applied, and the shadow remains as well defined as before the pus was evacuated. After a period of appropriate treatment the affection is cured. Another test is made and the sinus appears as light as the fellow on the opposite side. Our conclusions are now obvious. The shadow must have been caused by the diseased mucosa, for, after resolution occurred, the opacity at once disappeared. This has been the experience of every rhinologist who has made extensive use of this adjunct to diagnosis.265-268

Value as to Reliability.—From what has been said, the de-

^{265.} Logan Turner: The Accessory Sinuses of the Nose, p. 110, Edinburgh, 1901. 266. Schwartz: Ueber d. diagnost. wert der elekt. Durchleuchtung. Beit. z. Klin. Chir., Bd. 14, 1895. 267. Ziem: Nochmals die Uberschätzung d. Durchl. d. Kieferhöhle. Mon. f. Ohren., S. 155, 1895. 268. Lambert Lack (65), p. 303.

duction is clear that we must exercise the greatest circumspection in making a positive diagnosis from the findings of transillumination alone. As a matter of fact, it should never be done. We have always at our command a simple harmless procedure which requires but a moment to carry out and is absolutely reliable: the needle puncture. This is particularly applicable when the only symptom of antrum disease is unilateral darkness.

The transillumination test may then be said to be, as far as the antrum is concerned, an important adjunct to corroborate the diagnosis after all other examinations have been made. If the symptoms point toward maxillary sinus disease and the test is positive, well and good; if negative, it is no proof of the nonexistence of the affection.

Röntgen Ray.—While not so valuable as in the frontal sinus, the X-ray gives usually reliable information as to the condition of the sinus mucosa. In those cases where disease is present the contour of the sinus is not so distinctly marked as in the healthy cavity. The plate shows a shadow on the diseased side as well as a blurring above the sinus borders. It must be borne in mind that when a copy is printed from the negative, the diseased portion will show darker instead of lighter than the healthy side.

Suction or Negative Pressure.—The rationale of this method is to close the choanæ by allowing the patient to articulate a continuous K, then applying suction to the external nares, thus causing a condition of negative pressure in the nose and forcing any secretion out of the ostia which may be contained in the sinus. This has been of but little value in our hands. Even after the nose had been thoroughly irrigated there always seemed to be a certain amount of secretion drawn into the nose where this method was successfully applied.

It was, however, by no means certain that this secretion was drawn from the sinuses, as the probabilities are that it was hidden in the deeper interstices of the ethnoid capsule. In the vast majority of instances it was impossible to obtain complete closure of the posterior nares, and when this did occur there nearly always appeared to be some hitch in the technique, until the advent of the Sorrenson apparatus which appears to have overcome the fallibilities of the earlier instruments. In applying this method care must be exercised not to apply too great a degree of negative pressure, otherwise, a most unpleasant feeling in the ear, if not actual injury to the drums, will be produced.

SYMPTOMS.

Acute.—1. Feeling of distention and pressure: These symptoms are practically always present in the first stages of the acute form. They are due more to swelling and hyperæmia of the maxillary mucosa than to the internal pressure of the pent-up secretion. When present, the nares of the corresponding side is occluded and intensely congested, so that even needle puncture, followed by lavage, has little influence upon it. Anterior wall often sensitive to pressure. 2. Pain may be present or absent, depending largely upon the degree of inflammation present in the sinus.²⁶⁹ It may assume the character of a distention, or, what is more often the case, that of neuralgia. In acute empyema of dental origin the pain is apt to be particularly severe if a periostitis of the alveolus has been the cause of the suppuration.

Pain is particularly noticeable when stagnation of secretion with pressure occurs. That this is often the true cause of the pain in contradistinction to swelling of the mucosa is proved by the immediate relief experienced on irrigation of the sinus with expulsion of its contents.

Curiously enough, the neuralgia is not confined over the superior maxillary area, but its seat of predilection is over the orbit of the affected side.²⁷⁰ Supra-orbital pain may be the only symptom, and of such persistence as to simulate frontal sinus disease. Indeed, such cases have by their persistency been mistaken for this affection, with the result that the frontal sinus was needlessly opened. This is an object lesson which requires no comment. Pain in the teeth of the upper jaw on the diseased side is occasionally present, particularly if the empyema was of dental origin. Sometimes only a peculiar uncomfortable feeling is noted in the teeth, as though one particular tooth was loose or longer than its fellows. The headache, whatever its character, is usually intensified by stooping, coughing, sneezing, etc., and, in fact, by any condition which produces a sudden jarring of the head or body. Indulgence in alcohol and tobacco increases the discomfort.

After the disease has lasted several days and become subacute the pain, if a prominent symptom, becomes remittent, the exacerbations depending upon the quantity of purulent material secreted. Regarding pain located directly in the sinus, this only occurs when severe local changes are present, such as inflamma-

^{269.} Menzel: Zur Symptomatologie der Kieferhöhlen-empyem. Monat. f. Ohrenhk., No. 6, 1905. 270. Killian (44), p. 1024.

tion of the underlying bone (periostitis) or ulcerations of the soft parts.

Secretion.—a. The secretion in acute maxillary sinusitis is not formed at the inception of the disease, but makes its appearance after the first day or two. Its profuseness depends largely upon the causative factor as well as its constituency; thus, empyemas of nasal origin do not, as a rule, secrete so freely as those of dental origin. The character of the secretion may range from serous to purulent and even sanguino-purulent, depending upon the character of the disease. The pus from acute sinusitis of dental origin is apt to be fetid and contain caseous masses.

b. Place of appearance: This is usually in the middle nasal passage, over the uncinate process beneath the middle turbinate and appearing on the anterior third of the inferior turbinate and often on the septum directly opposite. It is much more likely to appear in this place in acute inflammation than in the chronic form, for in the former there is little likelihood of pathological changes having taken place to dam off and guide the purulent material to other places. However, in seeking for this symptom due consideration should be made for the position of the head, anatomical formation of the nose, and consistency of the secretion. The appearance of the secretion is not always constant, as at certain times during the day the nose may be entirely free from any trace of pus. This is explained by the fact that for some reasons not well understood the ostium and drainage passages suddenly become patulous, allowing the full escape of the sinus contents into the nose. these cases this often occurs in the form of a siphonage, thus emptying in a short space of time. The usual time for this to occur is immediately after arising, so that when the patient comes under observation during the morning office hours often but little secretion can be seen. A history of a discharge can always be obtained, as the patient complains of the enormous quantity which he is obliged to expel from the nose every morning.

NASAL SYMPTOMS.—The nares on the affected side is in a continued state of hyperæmia with more or less occlusion. The nasal mucosa is hypertrophied, particularly on and around the uncinate process. The hyperplasia in this locality is occasioned by the continual irritation from the overflowing secretion as well as by continuity through the ostium from the antral mucosa.

The sense of smell is diminished or entirely obliterated, due to either the hyperplasia preventing the odorous substances from reaching the olfactory space, or to the secretion covering the terminal filaments of the olfactory nerve. In severe cases where the hyperæmia is marked, passive ædema of the eyelids and cheeks is often observed (caused by inflammation of the collateral venous circulation).

It will depend largely upon the general configuration of the middle nasal passage, particularly upon the position of the middle turbinate, as to what may be noted by anterior rhinoscopy.

The classical symptoms are pus appearing from beneath the anterior end of the middle turbinate, flowing down over the inferior turbinate, which immediately reappears on wiping away with a pledget of cotton. When the middle turbinate lies against the septum, it frequently occurs that no trace of pus is to be seen in the middle nasal passage, but in the superior nasal passage a marked quantity is in evidence. This is caused by capillary attraction, the purulent secretion flowing slowly down on the antral side of the middle turbinate reaches the inferior edge and is attracted upward by the mucous membrane of the septum. On first sight this is apt to be confusing and lead the examiner to suspect empyema of one or more of the sinuses of the second series; however, when this secretion is removed it will not immediately return, thus proving that it is not the end stream from a reservoir. If the middle turbinate lies somewhat removed from the lateral nasal wall and the processus uncinatus is not very broad, this symptom will always be present. Unfortunately, this is but seldom the case. The mucous membrane of the processus uncinatus, bulla ethmoidalis and middle turbinate is almost always swollen and edematous, and these parts usually impinge upon one another, thus closing the anterior outlet. As a consequence the continually forming secretion in the maxillary sinus must find an outlet, which it does, backward into the choanæ, through a passage between the middle turbinate and lateral wall of the nose.

General Disturbances.—These usually take the form of those which accompany any acute local disturbance and correspond proportionately in severity. Fever and chills are, perhaps, in the beginning the most prominent symptom. In mild infections these may be so slight as to pass almost unnoticed, while in the severer types they are so marked as to confine the patient to bed.

Generally speaking, the individual suffering with acute maxillary sinusitis, even though able to be about, has the appearance

of a sick man. Generally restlessness during the day and sleeplessness during the night are prominent symptoms. Gastric and intestinal disturbances, especially when the secretion has a tendency to flow into the choana and be swallowed, which assume the form of nausea and eructations of gas, are prone to occur. Peritonsillitis is not an uncommon incident; in fact, the prevailing symptoms often direct one to believe some throat affection is the cause of the sickness.

Complications.²⁷¹—These are exceedingly rare, but for the sake of completion the following, which have from time to time been reported must be mentioned.

Ascending Ostitis.—This dangerous condition seems particularly prone to accompany maxillary sinusitis of dental origin,^{271a} and is characterized by a slowly ascending purulent affection of the entire structures of the natural walls which soon involves the frontal and ethmoidal sinuses. This condition can only be successfully combated by an immediate and radical external operation.

Orbital.—Œdema of the eyelids: This has been previously mentioned and is due to inflammatory products finding their way into the ethmoidal veins. Œdema of the retro-bulbar cellular tissues causing exophthalmos ²⁷² without the formation of a purulent collection.

Exophthalmos due to the formation of an orbital phlegmon.²⁷⁵ (Fall 3.) Partial or total temporary blindness, which disappeared after varying intervals, have been reported.²⁷³ These, according to Killian, were due to pressure of the ædematous tissues on the optic nerve and central artery of the retina.

Meningitis and brain abscess: Intracranial complications are rare owing to the removed anatomical situation of the maxillary sinus from the cerebral structures. That such complications, however, are possible have been shown by several investigators.^{274-275a} Pyæmia may also result from the products of suppuration, finding themselves in the general circulation.²⁷⁶

^{271.} Villemonte-Laclergerie: Complications oculo orbitaires des sinusites maxillaires. These de Bordeaux, 1906. 271a. Paunz: Ueber die Komplikationen des dentalen Kieferhöhlenempyems. Verh. des III. Internat. Laryngo-Rhinologen Kongresses, Berlin, S. 287, 1911. 272. Pagenstecker: Beitrage z. Actiol. u. Therap. der retrobulbären Zellgewebsentzündung. Arch. f. Augenhk., Bd. 13, S. 138, 1384. 273. Halstead: Empyema of Right Maxillary, Ethmoidal and Sphenoidal Sinuses, with Sudden Blindness of the Left Eye. Operation. Recovery of Sight. Archives of Otology, June, p. 223, 1901. 274. Dmochowski: Entzündliche Processe des Antrum Highmori. Arch. f. Lary., Bd. 3, S. 255, 1895. 275. Manasse: Ueber orbitale und cerebrale Komplikationen bei akuten Nebenhöhleneiterungen. (Fall 2.) 1 Ver. d. ver. deutsch. Lary., S. 189, 1911. 275a. Leegaard: Intracranial Complications from Disease of the Sinus Maxillaris. Ann. of Otol., Rhin. and Laryng., p 140, March, 1919. 276. Zange: Ueber Pyæme nach Kieferhöhleneiterung. Zeit. f. Ohrenhk., Bd. 60, 1910.

Chronic Empyema.—The symptomatology of this affection is peculiar in the wide range of degree from mild to severe which it may assume; as an example, the symptoms can be so slight as to even fail entirely, the patient being unconscious of any sinus trouble until accidentally discovered. This is fortunately the exception rather than the rule, as careful examination in these cases will usually elicit some symptoms which will ultimately lead to the correct diagnosis. On the other hand, the transition from the acute to the chronic stage may take place without perceptible abatement in the subjective sensations, the course of the disease being, so far as the symptoms are concerned, to all intents and purposes, acute.

Pain.—Actual pain in the sinus is usually absent, neither do we find the sensation of fulness nor sensitiveness to pressure as in the acute form. (When the sinus is filled with dilated cysts or mucous polyps the sensation of distention is sometimes present.) Headache in some form is a common symptom, the most frequent being supra-orbital neuralgia, although in severe cases, particularly when partial stagnation occurs, the pain is apt to embrace the corresponding half of the head. (Killian believes the pain is due, not only to the irritation of the trigeminal nerve endings in the mucosa, but to the direct irritation of the main trunks.)

The pain, however, is variable and for a thorough description the cases must be divided into (1) mild; (2) moderate; (3) severe.

- 1. In mild cases the pain is absent or at most takes on the character of a full tense feeling in the superior maxillary region of the affected side. Often enough there are absolutely no subjective symptoms from which one could draw an inference that the maxillary sinus was affected. No tenderness, no swelling, teeth on both sides apparently sound, and it is not until exploratory needle puncture has been made that the diagnosis is established.
- 2. Moderate cases: The pain is similar to attacks of neuralgia, occurring at intervals, and is characterized by its indefinite localization, being but rarely confined to the superior maxillary region. In conjunction with the full tense feeling, sharp shooting pains occur in the infra-orbital nerve and frequently in the supra-orbital region, and, indeed, may be entirely localized to the latter.²⁶⁹ The patient usually complains of a dull, indefinite feeling of tenseness in the diseased side of the head, with intermittent twinges of neuralgia over the entire side of the face and forehead. This pain is usually worse late in the morning and towards evening gradually remits. This is due to the fact that partial drainage of the

cavity takes place as in the other sinuses. The pain and discomfort of the patient is markedly increased by indulgence in alcohol or tobacco. Occlusion of the nares on the affected side is intermittently present, being especially marked when the sinus is full of pus, just before the emptying process occurs. The explanation of this lies in the fact that the pressure of the contained secretion causes a hyperæmia on the lateral nasal wall, thus causing the mucosa to swell and at the same time stimulating the swell bodies in the inferior and middle turbinates. As soon as the sinus empties itself these structures shrink and the nose again becomes free.

3. Severe cases: One would suppose that when the mucous membrane of the sinus had undergone great degeneration with perhaps underlying caries of the bone, the acute local pain would be well marked.

While this is true in the main, nevertheless exceptions can and do occur, as is exemplified in the following cases:

Case 1.—Mrs. B. Chronic maxillary sinusitis, severe pain on corresponding side of head, almost continuous, little discharge, general symptoms of debility. Radical operation, areas of polypoid degenerated mucosa, little non-fætid secretion.

Case 2.—Mrs. P. Chronic maxillary sinusitis. Never any pain, profuse discharge, principal complaint of patient subjective feetid odor in nose,

Radical operation, sinus filled with extremely fœtid pus, mucosa acutely inflamed and degenerated.

On comparing these eases, one is at once struck with the dissimilarity of the pain in ratio to the inflammatory condition of the mucosa.

The indefinite character of the pain is still marked, but the feeling of tenseness, with sudden, lightning-like paroxysms of neuralgia, is so intensified as to become almost unbearable. These neuralgic attacks are not confined to the diseased side, but are often complained of on the opposite side, particularly over the course of the infra-orbital nerve and in the parietal region. Occlusion of the nares is marked and more or less constant, and around the vestibule, particularly of the affected side, eczematous eruptions are to be observed. The tense feeling is continually present, the patient seldom being entirely free from some discomfort, as in the preceding conditions. Even after a thorough lavage the pain is not relieved.²⁷⁷ Alcohol and tobacco are absolutely untolerated. Any sudden jarring, stooping over, straining at stool—in fact, any conditions which cause congestion of the head—will cause unsupportable anguish.

 $^{277.\ {\}rm Hajek:}$ Der Kopfschmerz bei Erkrankungen der Nase und deren Nebenhöhlen, No. 11, S. 418, 1899.

The feeling of anguish so completely covers the affected side that one is often at loss to definitely state whether several and not one particular sinus is affected; this tension, in other words, is so wide in its scope as to be not at all pathognomonic of maxillary sinusitis.

Secretion.—The character may be serous, mucoid, mucopurulent, or purulent, depending upon the virulence and intensity of the disease. Fætid discharge has usually been considered to be pathognomonic of dental origin. This is not always the case, as any condition which will predispose to putrefaction (stagnation) will accomplish this end. When occlusion of the ostium with stagnation occurs, the white blood-corpuscles sink to the bottom and putrefaction sets in.

The classical place of appearance of the secretion is, naturally, where the ostium empties into the nasal chamber—the middle nasal fossa beneath the anterior end of the middle turbinate. The various irregularities in the nose, deviations of the septum, polyp formations, hypertrophies of the uncinate process and middle turbinate, all tend to direct the course of the secretion out of the ordinary channels; therefore, it is not an uncommon occurrence to see pus in untoward and unexpected places. The amount of the secretion varies according to the intensity of the inflammation, as well as to its place of appearance. A small quantity, for instance, appearing anteriorly will be noted by the patient, while a large amount might escape by the way of the posterior nares and either be swallowed or expectorated and cause little or no attention. When we consider that hypertrophy of the middle turbinate, causing the anterior end to press tightly against the lateral wall, polyps, etc., may absolutely prevent the pus from appearing anteriorly, thus forcing it backward into the choana, the importance of this in judging the amount of secretion can not be overestimated. Crust formation in the nasopharynx is also a diagnostic sign of no little importance. The patient may deny having any other secretion except that which would naturally result from a slight chronic cold, vet admit that he was obliged every morning, by forcible sniffing and hawking, to remove large crusts from the nasopharynx which had collected during the night. This crust formation is, of course. nothing more than dried, inspissated, purulent secretion which had accumulated during the sleeping hours. The most reliable method of determining the approximate amount of secretion is to ask the patient how many handkerchiefs he is obliged to use during the day.

Constancy of the Flow of Pus.—While in the majority of instances signs of pus are always to be found in the nose, nevertheless it sometimes occurs, particularly early in the morning, that absolutely no traces of a pathological secretion are to be seen by anterior rhinoscopy. This can be accounted for as follows: While the patient is reclining during the night on the unaffected side, the ostium of the sinus is naturally in its lowest position. The secretion begins gradually to filter out and by morning a considerable quantity of it lies in the nasal cavities. If it is thickened and inspissated, a mechanism of siphonage now occurs whereby the free secretion already in the nose will flow back into the choanæ, drawing with it a certain quantity out of the sinus. The patient, by rasping and hawking, finally dislodges this, expectorating the mass, and on presenting himself for examination will show no traces of secretion.

Periodicity of Emptying.—It has been shown, under the general heading of symptomatology, that the purulent secretion formed in the sinuses is not continually flowing into the nose like a leaking faucet, but intermittently appears drop by drop. This is but a natural condition when we consider that the sinus contains but one ostium,* and for every drop of secretion which is expelled a corresponding volume of air must take its place. As the air must enter by the same passage from which the fluid escapes, atmospheric pressure must exert no inconsiderable influence on the regular outflow of the sinus contents. This is particularly true of the maxillary sinus, for it must be remembered that its normal ostium lies at the superior extremity, therefore in the most unfavorable position for constant drainage, while in the frontal sinus and ethmoid cells the accumulating secretion may continually escape, as the outlets lie at the lowest position. The viscidity of the purulent material is another factor in this condition, and it not infrequently happens, particularly in maxillary sinus disease, that when the sinus cavity becomes filled and overflowing occurs, most of the contents is siphoned out, leaving the sinus practically empty. (It must be remembered that the ostium of the maxillary sinus lies at the superior extremity of the cavity; therefore, in the worst possible position for favorable drainage.) This siphonage takes place while the patient's head is not in the upright position; therefore, usually at night, and accounts for the hawking and clearing the throat, which is such a frequent symptom and so often complained of.

Changes in Consistency.—It is not an infrequent occurrence in chronic maxillary sinusitis to note the secretion becoming thick and viscid. This is noted particularly in acute colds, during which time it is very profuse, while in the intervals no especial trouble is ex-

^{*}The accessory ostium appearing in only ten per cent. is not reckoned. Should, however, one be present, the entire physical law of drainage is changed, as the second opening acts as a vent to the normal one, thereby allowing the free and continued outflow of the secretion.

perienced. These changes are due to an acute exacerbation of the chronic condition, which runs its course, leaving the old affection in its original condition.

The structures of the lateral nasal wall may, in recent cases, show congestion, but as a rule, hypertrophic and polyp formations are found in the more chronic forms. Unilateral hyperæmia, when present, is due to the congestion of the veins from the pressure of the exudate in the antrum. The seat of the polyp formation is along the free border of the processus uncinatus, around the maxillary ostium, and on the external border of the middle turbinate; in other words, along the course of the escaping secretion. (See section on Relation of Polyps to Empyema, p. 63.) Hypertrophy occurs particularly on the uncinate process * and anterior extremity of the middle turbinate. Unilateral hypertrophy in these positions is a certain sign of underlying sinus affection. Unilateral occlusion from hyperæmia is always relieved by ridding the sinus of its pathological contents.

NASOPHARYNX AND LARYNX.

Symptoms affecting these parts are so common in maxillary sinusitis that they are practically always concomitant. Sometimes they are the principal symptom, and patients not infrequently present themselves for treatment for some fancied throat affection when the entire trouble is in the antrum. The symptoms take the form of dryness, particularly accentuated in the morning, hawking and clearing the throat immediately on arising to rid themselves of the accumulated masses of half-dried secretion which has formed during the night. Granular pharyngitis is a sequela of these formations, and it is often confined to one side of the posterior pharyngeal wall (pharyngitis lateralis). That form of scleroid pharynx due to the constant drying of secretion may be easily identified, as it gradually loses itself toward the larynx, while toward the choana it is more intensified. Laryngeal disturbances, such as hoarseness, partial aphonia, and even complete loss of voice, have from time to time been noted.

DISTURBANCES IN OLFACTION.

Neurotic disturbances of this character may take the form of total or partial anosmia, due to the passive or active occlusion of

^{*}The lateral nasal swelling of Kaufman (Mon. f. Ohren., S. 13, 1890) is the swellen lip of the hiatus semilunaris, the middle turbinate being rolled above. This swelling often gives one the impression of its being the middle turbinate.

the olfactory fissure through swelling of the mucous membrane, polyps, or collections of purulent material.

A much commoner disturbance is that of subjective perception of fætid odors (cacosmia). This is usually intermittent, and particularly noticeable when the patient suddenly sniffs. The usual complaint is that of something putrefying in the nose, which seems to be worse at intervals. A sign of absolute diagnostic importance is the subjective intensification of this odor when air is forced through the sinus on needle puncture. The patient suddenly remarks that the source of the odor has been reached. Contrary to the general opinion, I do not believe this factor results from the escape of the purulent secretion into the nose, but rather to the putrefactive gases which continually form, but only intermittently, and, after a certain volume collects, force their way through the ostium into the nose. I have often observed, while forcing air through after needle puncture, that the odor exudes from the nose so as to be noted at some distance from the patient. This has taken place without the slightest trace of any secretion appearing in the middle nasal passage.

While this cacosmia is particularly associated with empyema of dental origin, it is by no means pathognomonic of this affection, as it often appears with maxillary sinusitis of nasal origin as well as ethmoidal suppuration.

Indirectly, cacosmia may be far-reaching in its effects, as it often turns the patient against food or nourishment of any kind, as well as directly affecting the nervous system, causing depression and even more serious psychological disturbances.

NERVOUS MANIFESTATIONS.

Neurotic disturbances are sometimes present. They do not depend so much on the actual severity of the disease as upon the temperament of the individual, although, of course, the more virulent the disease, just so much more liability for the predominance of mental disturbances. Certain neurotic individuals note with great exactness the slightest abnormality from their usual condition; others, on the other hand, are not conscious of even considerable unwonted discharge. Various psychical alterations may occur during the course of the disease, as have been enumerated in the general chapter on symptoms, but with the maxillary antrum they are by no means so prevalent as with the other sinuses which lie in closer juxtaposition to the brain.

Epilepsy has recently been reported as having been due to pus in the maxillary sinus.^{277a} The convulsions promptly disappeared

²⁷⁷a. Keeler: Idiopathic Epilepsy Found to be Due to Empyema of the Antrum of Highmore. Operation and Recovery. Laryngoscope. August, 1919.

after the sinus had been cleared of its purulent contents and the mucosa freed of its infection.

COMPLICATIONS.

1. Caries of the Osseous Walls of the Antrum, with Rupture into the Neighboring Parts, with Abscess Formation.²⁷⁸—This may occur in the anterior wall,²⁷⁰ posterior wall,^{269, 280} hard palate,²⁸¹⁻²⁸² nasal wall,²⁸³ and orbital wall.²⁸⁴

It is not necessary that caries occur to have a phlegmonous inflammation in the region outside of the antrum, as the inflammation can travel through the foramina in the bone along the nerves and vessels. This is particularly true of the openings for the accessory veins which pierce the antral wall in various places.

Orbital abscess is, of course, the most dangerous of these, for it can easily lead on to intracranial infection. This can occur either through the optic foramen or through the orbital roof.²⁸⁵ Orbital complications through the maxillary antrum run precisely the same course as those from the other sinuses. If exophthalmos occurs, the direction of the protrusion, at least in the beginning, may be directed upward and forward, in contradistinction to that from the anterior ethmoidal and frontal sinuses. Meningeal complications without previous orbital infection rarely occur, owing to the fact that no anatomical connection exists between the maxillary sinus and the cranial cavity. Certain isolated cases, however, have been reported, the one from Claoue ²⁸⁶ being of especial interest.

2. DILATATION OF THE ANTRUM.—This condition, occurring as a complication of chronic empyema, is dependent upon an absolute occlusion of the ostium, with free secretion from the mucosa.²⁸⁷ Naturally, the nasal wall (pars membranacea) will be the first to yield to the internal pressure, the other walls following in various degrees, as the case might be.

Killian 288 and Gerber 289 insist upon the comparatively frequent occurrence of this condition. My experience previously coincided with that of Hajek, in that it

^{278.} Noltenius: 37 Falle von seroser Erkrank. d. Oberkieferhohle. Mon f. Ohrenhk., S. 114, 1895. 279. Paunz: Ueber die Komplikationen des dentalen Kieferhöhlenempyems. Arch. f. Lary., Bd. 25, S. 449, 1911. 280. Dmochowski (27), Fall 25. 281. Grünwald (91), S. 120. 282. Panzer. Wien. klin. Wochenschr., S. 361, 1896. 283. Killian: Die Krankheiten der Kieferhöhle. Heymann's Handbuch, Die Nasc, S. 1044, 1900. 284. Cohen and Reinking. Beitr. z. Augenhk., H. 78, Fall 16, 1911. 285. Panas: Empyeme du Sinus Maxillaire Complique d'osteo-periostite orbitaire avec perforation de la voute; abces du lobe frontal et atrophie de nerf optique. Mort. Arch. d'Ophthal., T. 15, p. 129, 1895. 286. Claoue: Empyeme du Sinus max. gauche Infection aïgue secondaire des sinus sus-naseaux gauches. Accidents meningitiques. Mort. Revue de laryng., T. 15, p. 805, 1895. 287. Yankhauer: An Unusual Case of Empyema of the Antrum of Highmore. Medical Record, Aug., p. 256, 1903. 288. Killian (283), S. 1047. 289. Gerber: (78), S. 65.

did not occur, but a case recently coming under my care showed irrefutable signs of marked dilatation, which was substantiated by the X-ray negatives, and, as the history and subsequent operation proved it to be chronic maxillary sinusitis, the theory of non-dilatation of sinus cavities, at least so far as I am concerned, is no longer tenable.

The bulging of the pars membranacea* in the middle nasal passage is a frequent occurrence, even though the ostium is not absolutely occluded. This structure, being composed of two layers of mucous membrane, is quite elastic and returns to its normal position as soon as the internal pressure is relieved. Dilatation from internal pressure of polyps, though a rare condition, is occasionally met with. The polypoid mucosa filling the cavity continues to enlarge, thus actually forcing the healthy osseous walls to yield. The pars membranacea is the first to give way; therefore, occlusion of the nares on the affected side is always present.

3. Empyema Complicated or Caused by Cyst Formation.—A tooth cyst may rupture into the antrum, causing or simulating true empyema. Under these circumstances, dilatation of the bony walls is the rule, and it is possible that many cases of supposed dilatation from empyema have been confounded with this condition.

Differential Diagnosis.—It is a rare occurrence that one is obliged to distinguish between certain local conditions in the superior maxilla and antral empyema. There are two other conditions, however, which might cause, at first glance, some confusion, i.e., dental cysts and malignant neoplasms (breaking down and ulceration of a sarcoma). The following differential tables will show wherein they differ:

DIFFERENTIAL DIAGNOSIS.

MALIGNANT NEOPLASMS.

EMPYEMA OF MAXILLARY SINUS.

Bulging of walls.
Softening of walls.
Spontaneous loss of teeth.
Secretion most fætid.
Blood-stained fibres of tis.

Blood-stained fibres of tissue in the secretion.

New growth appears in nares. Glands of neck involved.

No bulging.

No softening. None.

May not be fætid.

None.

No new growth. No involvement.

^{*}My personal stand in the entire subject of dilatation of the sinus walls from the internal pressure of an empyema is that the healthy osseous walls do not yield. In all the cases of so-called dilatation it could be shown that the disease had infected the bone, thereby impairing its resisting powers. Spongification due to reabsorption of the trabeculæ seemed to be the principal pathological change.

DIFFERENTIAL DIAGNOSIS BETWEEN DENTAL CYSTS IN THE SUPERIOR MAXILLA AND CHRONIC EMPYEMA OF THE MAXILLARY SINUS.

DENTAL CYSTS.

Bulging of anterior sinus walls.

Springy consistency of anterior wall with

parchment-like crackling under pres-

Fistula into lower edge of canine fossa. No trace of pus in middle nasal fossa. No nasal polyps.

General symptoms more often absent.

Squamous epithelium.

EMPYEMA OF MAXILLARY SINUS.

No bulging.

Anterior wall firm and solid.

No fistula. Pus present.

Polyps frequently present.

General symptoms more often present.

Cilated epithelium.

Prognosis and Indications for Treatment. 289a—The prognosis for maxillary sinus empyema is good, so far as life is concerned, with one rare exception—where cerebral complications occur. prognosis as to cure depends upon many contingencies.

In the ordinary acute form the disease shows a marked tendency toward self-ablation, even without treatment, either local or general. Whether a chronic empyema * will heal under local treatment depends, first, upon whether the exciting cause still persists; second, upon the pathological changes which have taken place in the sinus. If the original cause still remains, naturally we cannot expect a cure to result until it is removed. This is particularly apropos for a diseased tooth, foreign body, or an occluded ostium. The condition which is apt to prove more perplexing is to judge the pathological changes which have occurred within the antrum and to apply appropriate treatment thereto. Unless threatening symptoms prevailed, we would always begin our treatments with the needle puncture, followed by copious lavage, at the same time seeing that the natural drainage was thoroughly established, removing, if necessary, hypertrophied tissues and bodies to accomplish this end.

After this treatment has been applied for two or three weeks with no improvement, the prognosis is certainly not good for a cure under this method; although at the commencement of the treatment, taking the usual run of cases for a comparison, the prognosis had been favorable, we now have a different proposition to

289a. Skillern: When shall we Operate in Chronic Maxillary Sinusitis and What Form of Operation shall we Choose? Journ. of Laryng., Jan., 1916.

^{*} By chronic empyema it is understood that the disease has lasted and resisted treatment for at least eight weeks. In those cases which have never been treated, this time may be lengthened to perhaps twelve weeks, as these will usually behave under treatment precisely as the acute cases. Hajek has seen numbers of cases in which the disease had lasted six months and more, yet have yielded without operative interference. A change in the consistency of the secretion is always the first symptom of beginning resolution of the

deal with, namely, an operation of greater or less severity. What can we now promise our patient? This again depends upon our old condition of pathological changes. Shall a radical operation be advised, or will we operate intranasally in a conservative manner? This question cannot be answered in an offhand manner, as every case is a law unto itself. All things being considered, the indication lies with the patient himself.

Certain individuals are willing to submit to almost any length of treatment in order to forego the necessity of an operation. Remembering that cases have been reported cured only after many irrigations, 250 a 250 b we can substitute the Krause trocar and cannula for the needle, in the latter the lumen being many times larger and more forcible to throw a larger and more forcible stream, thus cleansing the sinus of inspissated pus and detritus that would be impossible with the small needle. In this manner we can hope to bring about a cure with much more certainty if irrigation is to effect this end. I can vouch for the efficacy of this in a number of cases which resist healing under the ordinary Lichtwitz needle

One can place absolutely no dependence upon the fœtor or consistency of the secretion by the first few needle punctures as an indication for the choice of operation, for I have seen the foulest antrum heal in a few weeks under this mode of treatment. This would seem to be another proof that all fœtid maxillary empyemas were not of dental origin.²⁰⁰

WHEN SHALL WE THEN OPERATE IN CHRONIC MAXILLARY SINUSITIS AND WHAT FORM OF OPERATION SHALL WE CHOOSE?

In order to properly solve the first problem (when to operate) many factors must be taken into consideration.

(1) The General Condition of the Patient.—If the patient was severely affected, unable to follow his usual occupation, suffering from continuous or intermittent pain, head suffused and congested, sleep badly disturbed, profuse, purulent discharge from nose and posteriorly into throat (sudden suppression and stagnation of secretion is even worse), intermittent fever, and generally miserable; immediate evacuation by means of the needle puncture should be accomplished with strict rest in bed, the application of ice bags to the affected side of the face and forehead, in conjunction with a brisk calomel and soda purge. This treatment under such circumstances would suggest itself, for it at once gives the patient the benefit of the doubt, as it in all probability will bring about an amelioration of the symptoms, and at the same time put the patient in a better condition should an operation subsequently be demanded. This can be accomplished in such time as necessity dictates.

²⁸⁹a. König: Cas d'empyème du sinus maxillaire gueri par vingt sept laveges faits a travers le meat inferior. Sociète de laryng., 30 Juin, 1905. 289b. Koenig: Chronic purulent maxillary sinusitis of dental origin. Six months' daily washing through the alveola without result. Twenty-eight washings through the inferior meatus. Laryngo-scope, p. 640, 1911. 290. According to Turner and Lewis (Edinburgh Med. Jour., p. 293, 1910), the fetor is often due to the interaction of microbes, which in pure culture give off no odor.

(2) The History of the Disease.—If a patient states that he has been troubled for several years with his nose, but only lately has the discharge been profuse and the headaches severe and persistent, we can be reasonably certain that it has slowly assumed a chronic form, and in all probability will be resistant to ordinary treatment. Here, however, all things being considered, an operation in the very near future is clearly not indicated. The needle puncture with lavage should be instituted and continued daily as long as the patient shows any signs of improvement. This will manifest itself in the character and appearance of the secretion. If it begins to show changes in its character, becomes less fœtid, lose its crumbly, milky appearance, becomes thicker and does not mix so intimately with the irrigating fluid, as well as diminishing in quantity, the conservative treatment should be persevered in. It not infrequently occurs, however, that under this form of treatment the disease becomes checked and reaches a certain stage when the patient is relatively comfortable, the discharge being at a minimum and the headaches controlled, yet if the time between the treatments is lengthened, an immediate exacerbation of the symptoms occurs. In these cases other drugs should be applied to the mucosa of the sinus in addition to the normal saline solution of the irrigating liquid. Nature must be further assisted than is possible with mere evacuation of the purulent secretion and cleanliness accomplished by the lavage. The lining mucous membrane of the sinus is evidently in such a diseased condition that it cannot throw off the infection with these means, but requires asepsis and stimulation. This can be accomplished with either alcohol or a solution of nitrate of silver in varying strengths, irrigating daily with 50 per cent. alcohol or 5 per cent, silver nitrate. After the normal saline solution has been expelled from the sinus by causing the patient to bend the head toward the sound side and forcibly injecting air through the needle until no more liquid appears, the syringe is partially filled (about two ounces) with 50 per cent. alcohol and the sinus slowly filled, the head being held in the upright position until the alcohol begins to trickle out of the nose. The needle is then withdrawn, leaving the alcohol in the sinus. This should be repeated after every irrigation until full strength alcohol is used. If the disease continues to resist this form of treatment, a solution of nitrate of silver may be substituted for the alcohol. The initial strength can be 30 grains to the ounce, gradually increasing until a 25 per cent. solution (120 grains to the ounce) is applied. If this fails to bring about a marked improvement in a very short time

(five irrigations), some form of a radical operation must be considered. At this point let us for a moment consider the advisability of using a heavier or more forcible stream of liquid than is possible with the ordinary exploring needle. It is, of course, impossible to throw a stream with much cleansing strength through an instrument with such a small lumen as the needle. On this account, it has been argued that the Krause trocar and cannula is much better fitted for this work, and possesses decided advantages over the needle on account of the comparatively heavy stream made possible by its use. It has been my experience that where the needle has failed the trocar has also been unavailing, therefore why should one submit the patient to the pain always incident to the passage of this instrument when the needle puncture can be repeated with little or no discomfort?

Recurrent Attacks.—If, on questioning, it is evident that the disease is of long standing, acute exacerbations being frequent, and one present at the inception of the present treatment, the indication for a radical operation lies largely with the patient himself. He knows that conservative treatment will probably bring about an amelioration of the symptoms, as it has done many times previously, at the same time he is cognizant of the fact that a cure will not be obtained, although perhaps hoping that this may actually be his last attack. There the surgeon's duty is clear. He can either institute the conservative treatment, promising the patient little in the hope of an ultimate cure, or advise a radical operation at once, citing otherwise a continuation of the attacks in increasing severity until the operation is urgent, running at the same time a certain risk of orbital and even cerebral complications, when it will be too late for surgical interference to be of avail. The responsibility in any event is placed entirely with the patient.

There is one history which when present, demands an immediate operation, i.e., maxillary sinusitis of dental origin. Antral suppuration resulting from the teeth occurs in approximately 20 per cent. of all cases. It is always extremely chronic, being, in fact, chronic from its inception. The pathological process being an extremely slow one causes a low grade form of inflammation along the floor of the sinus, in the alveolar fossa. Even should the offending root have previously been removed, the disease remains, showing but little tendency toward a spontaneous cure unless good drainage has been established. Suppose, however, nothing had been done, and certain symptoms pointed toward dental involvement. One or two of the upper (premolar to wisdom) were sensitive

to heat and cold, or percussion with a metal instrument, or seemed to feel longer than their immediate fellows. An X-ray film should immediately be taken to determine precisely the particular roots affected, as well as the extent of the disease. This is particularly important, as it must not be forgotten that idiopathic antral disease may secondarily affect the teeth roots, especially if little or no cancellated bone tissue lies between their apices and the floor of the antrum. In this way it is often possible to prevent a slightly diseased tooth which is amenable to treatment from being needlessly sacrificed. If, on the other hand, the film showed us that the root was primarily affected, the corresponding tooth must immediately be extracted, and the root canal sufficiently enlarged with a suitable borer to enable one to irrigate the sinus thoroughly and to keep the opening patulous with a well-fitting prothesis made by a dentist. Daily irrigation through this opening in the alveolus will bring about a cure in almost every case of antritis of dental origin, provided of course that permanent pathological changes have not taken place in the mucosa of the sinus. The same form of treatment should be instituted in those forms of maxillary sinusitis coupled with manifest caries in a tooth where it is possible to connect the two directly by pasing a fine sound through the carious portion of the tooth directly into the sinus cavity. The antiquated treatment of attempting to favor continuous drainage by the installation of a tube in the opening is as uncleanly as it is insufficient, and should be abandoned.

(3) The Probable Pathological Condition of the Sinus Mucosa and the Osseous Walls.—When this can even approximately be determined our indications are much clearer than is otherwise the case. If permanent pathological changes in the form of polyps or polypoid hypertrophies are present in the antrum, we can irrigate until Doomsday with no appreciable effect on the condition. condition of the mucosa can be judged in several ways. (a) By the consistency of the secretion. If it remains granular, sinking to the bottom of the pus basin, mixing with the irrigating fluid, or continuing feetid, we can be assured that such changes have taken place in the mucosa as to preclude the possibility of a cure by the irrigating route. (b) If the irrigating fluid seems to meet with continual resistance at every attempt at lavage it is probable that the mucosa is so swollen that the point of the needle becomes therein embedded. (c) When the X-ray shows little diminution in the shadow immediately after lavage it is caused by the swollen mucosa or polypoid hypertrophies. If either or all of these signs and symptoms are present, some form of radical operation which will enable one to thoroughly rid the cavity of these pathological products is unquestionably called for. If the bony walls underlying the mucosa show signs of involvement from the diseased mucosa, immediately an indication for prompt operative interference is given. This manifests itself by tenderness, and in some cases of operations welling over the antrum. The pain is particularly marked at night. The character of the discharge furnishes a clue, and osseous disease should be suspected when it remains foetid and crumbling, despite frequent irrigations followed by nitrate of silver injections.

(4) Occupation, Social Condition, Age and Sex. General Condition of Patient.—The possession of a chronic purulent maxillary sinusitis is of far greater import to individuals following certain occupations than to others in different lines of work. Thus a school teacher, a barber, a hotel clerk or others in similar employment, who constantly come into more or less personal contact with a large number of people, find it very much to their disadvantage to be continually hawking, expectorating, and blowing the nose, while masons, drivers, plumbers, and outside workers in general can carry a diseased antrum around with very much less discomfort. In these separate occupations it is much more than a personal question as to whether they shall be quickly rid of their ailment or continue treatment for an indefinite period. In the former a disease of this character may mean the loss of their position, while in the latter this phase hardly enters into the consideration. It is always wise, therefore, in considering the advisability of operating, to first bear in mind the particular calling of the individual. The social condition of the patient very often gives a decided indication as to the present lines of treatment. It is obvious that they who have plenty of time and means at their disposal will prove much more favorable subjects for conservative treatment than those whose time and money are limited. The former are, as a rule, not only willing to present themselves at frequent intervals for treatment, and to carry out home instructions, but are anxious to avoid any form of operation as long as they are made fairly comfortable. With the latter this is not always feasible. In the first place, they cannot always present themselves at certain times, nor can they always give themselves the proper attention, therefore, the opportunity for a quick permanent cure through operative interference offers them a much brighter outlook, even though it entails the loss of a few days' time. Young people who are to be married in the immediate future must be rid of their complaint at the earliest possible moment, therefore an operation is imperative. Age is an important factor which must not be overlooked. Any form of a purulent maxillary sinusitis in the very young (six months to twelve years) which shows a tendency to become chronic should cause immediate surgical intervention. In these tender ages the bones of the face are very soft and are particularly prone to inflammation (osteitis, osteo-myelitis, and periostitis). When the osseous structure once becomes thoroughly infected the task of a complete cure is usually hopeless. Another factor is that the sinuses themselves are very small, and the operation is usually not very extensive. Some authorities consider all purulent maxillary sinusitis in children a true osteo-myelitis. Generally speaking, this is true if the disease has progressed any length of time, but it is also true that the mucosa of the sinus was probably the primary structure affected, and the infection had spread by contiguity to the surrounding osseous structures. Scarlet fever furnishes an exception, in that the bone appears to be affected simultaneously with the mucosa, and the disease runs a most intractable course, being often resistant even to the most radical measures.

In young adults the general system is usually vigorous, and will respond quicker to conservative means than in older persons. Simple daily lavage in the former, coupled with appropriate vaccines, will often accomplish in a week what would require months to procure in those of riper age, therefore it is wise to exercise patience with these cases, and remember that a cure has been accomplished only after a considerable number of treatments. (In one case fifty-nine irrigations.) On the other hand, we must bear in mind, particularly in girls and young women, the possibility of the disease making such headway that even after a radical operation the cure is not complete. It is indeed a great handicap for a woman to be obliged to carry a chronic catarrh to her dying day, even though it incommode only to the extent of the necessity of an excessive number of handkerchiefs.

In the adult, complications in the form of other diseases in conjunction with the sinusitis are not infrequently encountered, and must receive due consideration. Thus, in a case of chronic Bright's disease, or other condition where a general anæsthetic or even a surgical shock is contraindicated, any form of a radical operation should be approached cautiously. In these cases it is well to carefully weigh the subjective symptoms and the drain of the disease on the system with the probably immediate deleterious effects of

the proposed operation. Local anæsthesia may be an important factor in determining this question. In the very aged any form of sinusitis is somewhat of a rarity. This is probably due to the continued reabsorption of the bone causing the antra to become excessively large, and the roominess of the nostrils permitting better aeration. When a maxillary sinusitis, however, becomes established, it is a question whether they should be subjected to the shock of an operation or whether simple expectant treatment is advisable. It would seem that even in bad cases, where in a younger individual no hesitation in operating would be made, simple drainage at the most is as radical a procedure as advisable. These patients rarely suffer much pain, and can get along quite comfortably with more or less of a catarrhal discharge from the nose. Occasional treatment at home will go far towards minimizing this condition.

Sex.—A young woman with an occupation is in a far dissimilar position than a young man occupying even a similar calling. A governess or nurse with a chronic discharge from the nose would be an object of disgust and suspicion to the rest of the family, while in a tutor or coachman it would not be so conspicuous, as men are supposed to be subject to more or less catarrh from smoking, etc. The female members of a household seem to be particularly impressed with chronic colds or coughs which afflict any of the individuals who are continually in contact with the children. The fact that they are obliged to regularly visit the doctor contributes not a little to this dissatisfaction. These facts should be carefully considered when dealing with such cases, as few employers object to an operation with apparent cure, while many would not consider keeping an employee around the house that was afflicted with a chronic discharge.

General Condition of Patient.—This may play a very important rôle in deciding the advisability of an operation. If the patient shows much anxiety over his condition, being nervous and depressed, bordering on to periods of melancholia, it is wise to consider means for a rapid cure rather than subjecting him to a prolonged course of treatment, even though the latter gives encouraging signs for an ultimate recovery. The delay may be worse for the patient than the suffering which the operation entails. I shall never forget the patient of Hajek's who was so impressed by the pus that was washed out of her antrum on the first irrigation that she threw herself into the Danube and was drowned.

(5) Retention, Threatened Orbital or Cerebral Complications.— In symptoms of retention with congestion of face, excessive pain, little discharge, and fever despite daily irrigations, some form of operation is clearly indicated. Here we are practically certain that there is little hope of an amelioration until drainage and aeration is established, and delay may only further complications.

Threatened extension to the orbit makes an immediate operation imperative, as these cases once established cause permanent changes in the eye, which will follow the individual to the end of his days.

Cerebral complications from the antrum have been singularly fatal, therefore, it is wise to anticipate such an eventuality, and at the slightest suspicion of the appearance of symptoms to err if necessary on the safe side by an early and radical external operation.

What Form of Operation Shall We Choose?—This will depend upon many exigencies:

- (1) The ætiology of the disease.
- (2) The chronicity of the disease.
- (3) The tendency and course of the disease.
- (4) The age of the patient.
- (5) The social condition of the patient.
- (6) The physical condition of the patient.
- (1) The origin of the disease may furnish decided indications for a certain form of operation. If it is of dental origin the diseased tooth and root must be sacrificed, and it is better to enlarge the bony canal into which the root inserted in order to remove the diseased bone tissue, which had been directly around the apex of the root. This procedure is known as the old Cowper method, the technique being described on page 177. If the tooth is merely drawn and treatment continued with needle puncture lavage, one runs the risk of continued infection from the diseased bone in the floor of the sinus. That form of operation, which consists in the extraction of several teeth and the installation of a large hole into the antrum, although still practiced by some general surgeons, should be abandoned, as it is as unscientific as it is barbarous.
- (2) The Chronicity of the Disease.—The time given for a sinusitis to become chronic is about four weeks. As a matter of fact, this depends largely upon the virulence of the infection, or the peculiar susceptibility of the individual. In certain cases the disease may continue for many weeks, and remain to all intents and purposes subacute, i.e., but slight pathological changes have resulted in the mucosa, while in others a few weeks' duration is sufficient to

cause changes which are only met with in the most chronic forms. The extent of these changes is in direct ratio to the required extent of the operation. The greater the changes the greater or more radical the operation. If a large area of the antral mucosa has undergone polypoid degeneration it can hardly be expected that complete drainage alone will bring about a cure. Before this can be accomplished it will be necessary to thoroughly remove the diseased tissue by means of the curette in order that the remainder can regenerate, and eventually cover over the defective portions. An incision through the canine fossa, so that the parts can be brought under immediate inspection, will be the only means to this end. Whether the Caldwell-Luc (p. 190) or the Denker (p. 196) method is chosen will depend upon the fancy of the operator. Both are equally effective. The latter is perhaps the easier and the more extensive, but does not give any better results than the former; at least in my hands. There is, however, a slight choice between the two under certain circumstances, which will subsequently be considered.

- (3) The Tendency and Course of the Disease.—Let us suppose that we had followed out a course of conservative irrigations in a male adult until we were convinced that an operation was necessary to effect a cure. What form shall we choose? If under our irrigations the disease would abate only to continue in its old course after the treatments were suspended, we can take it for granted that something a little more pronounced in the aeration and drainage will bring about the desired result. Obviously a radical operation is not necessary, yet something more than mere cleansing irrigations must be applied. Here the preturbinal method (p. 187) has its greatest indication. It can be done under local anæsthesia; little tissue is sacrificed; the sinus can be fairly well inspected, particularly by the nasopharyngoscope, topical applications can be made, thorough drainage installed, and the patient hardly incapacitated. The various operations under the inferior turbinate would probably answer in this case, but as they entail sacrifice of more or less turbinal tissue they are now practically discarded. If it were subsequently found necessary to reoperate (this has but once occurred after the preturbinal in our hands) a considerable portion of the radical operation has already been done, and it will only be necessary to resect a portion of the canine fossa wall and curette, the nasal opening having already been made.
- (4) The Age of the Patient.—Fortunately, infants and very young children are seldom afflicted with purulent sinusitis, due mainly to the absence or partial development of the true sinuses.

It must be remembered that in a child one year old, no frontal or sphenoidal exists, while the maxillary is about the size of a bean. As ethmoiditis almost always complicates maxillary sinusitis in children the problem confronts us as to the form of operation indicated. Unless complications (orbital or external rupture) threaten, or have supervened, the conservative or intranasal method is on the whole better, as the cells can be fairly well exenterated with drainage to the antrum and good hope for ultimate recovery. Under a general anæsthetic and a good light a small curette is introduced beneath the middle turbinate, and all cells from the sphenoid anteriorly broken down and removed. After this procedure one finds that the indications for an external operation rapidly diminish, particularly if the patient happens to be a little girl.

Maxillary sinusitis per se in the young will more frequently require energetic measures, on account of the extreme softness of the surrounding bony structures and their well-known tendency towards osteomyelitis. If the nostrils are very small, making intranasal work both difficult and uncertain, it is better to perform at once a modified Denker, with thorough curettage of the entire antral cavity. The result will often be a rapid and complete cure where temporizing with conservative measures will allow the disease to become thoroughly imbedded in the bone, with no ultimate hope of a permanent cure. There must, however, always be borne in mind the probability of so injuring the secondary tooth germs as to prevent their eruption. On this account the operation should be approached only as a means of saving life unless an external fistula has already formed.

In the old, extensive radical operations are usually not indicated. As a rule, a recent case of sinusitis in a patient advanced in years is not very severe, due probably to the excessive size of the drainage passages. Should it demand something more than conservative treatment, an intranasal operation is usually all that is required. It is not well to subject one of these patients to an extensive operation, not only on account of the general surgical shock, but also because of the enfeebled recuperative powers of the parts themselves. The sensibilities of these old folk are benumbed, and the installation of an opening sufficient for drainage is usually more acceptable to them than the trouble incident to continued treatment, or the discomfort, not to say uncertainty, of a radical operation.

(5) The Social Condition of the Patient.—A great deal less can be done in the way of a radical operation on a young lady of some social standing than, for example, on a maid or waitress, for two

reasons. In the first place, in the former if the disease has become chronic it is usually of recent date, as immediate attention was probably given it, and, secondly, she will have more time to devote to subsequent treatment. Most of the female members of the better class prefer far to undergo some form of conservative operation (when an operation is indicated) than to resort to anything radical, even though the after-treatment must necessarily be continued over some length of time. I know of nothing which meets these requirements so thoroughly as the preturbinal operation. Here a conservative operation gives semi-radical results, and at the same time is of little immediate inconvenience to the patient. No great swelling of the cheek, wound in the mouth, and enforced stay in a hospital. For the working class, generally speaking, a Caldwell-Luc or Denker is advisable. These patients can nearly always get off for a few days for hospital purposes, and after the operation little attention is required.

(6) The Physical Condition of the Patient.—Chronic invalids suffering with serious internal disorders (kidney, heart, and liver diseases) sometimes acquire antral trouble of operative importance, and a serious question arises as to the procedure to be adopted. It may be that a general shock would be dangerous, and even the discomfort resulting from anæsthesia and hyperæsthesia of the teeth, swelling of the cheek, and a wound in the mouth must be looked upon with some degree of apprehension. Under these circumstances we always have a sheet anchor in local anæsthesia. When the anæsthetic (novocain 2 per cent.) is properly injected, it is astonishing how little pain is experienced, even when the bone is being removed. The preturbinal method, for example, is a totally different proposition under local anæsthesia than under general. The patient does not look upon it with the same degree of apprehension, and the post-operative symptoms do not appear to be so marked. This is probably due to the less extensive degree of traumatism and the greater gentleness exercised with the patient in a state of consciousness. The more radical forms of the Caldwell-Luc and Denker can also be used under local anæsthesia, with comfort to the patient. I recall cases in individuals with pulmonary tuberculosis operated upon under this form of anæsthesia with perfect results, and no subsequent flaring up of the tubercular process.

In conclusion, we may say that in the absence of complications an absolute indication for the radical operation exists only in those cases where complications threaten, the bone is diseased or new growths, such as polyps and cysts, are present in the antrum.



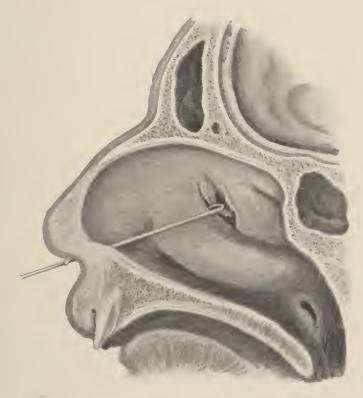

Fig. 68.—Position and bending of sound necessary in attempting to sound the maxillary sinus.



TREATMENT.

TECHNIQUE OF SOUNDING AND CATHETERIZING THE MAXILLARY SINUS.

Bearing in mind the natural difficulties enumerated above, it is at once evident that lack of space is the chief cause of our inability to successfully carry out this procedure. To obtain as much room as possible and at the same time anæsthetize the parts so that they will be insusceptible to the manipulations of the sound, a twenty per cent. solution of cocaine with a few drops of 1/1000 adrenalin chloride is applied over the middle turbinate, inferior turbinate, and septum, and as much of the middle nasal passage as possible.

After the parts have been contracted and anæsthetized (about 10 minutes) the nose is washed out with a warm normal salt solution to clear the nasal pasages of pus and general débris. sound is now bent about one-half inch from the tip in an outward, downward and forward direction toward the affected side (Fig. 68) and introduced beneath the middle turbinate, endeavoring to engage the point into the hiatus semilunaris. In the vast majority of instances this will absolutely fail. Infraction of the middle turbinate (p. 233) may now be tried, but usually with the same result, so far as sounding is concerned. The anterior end of the middle turbinate must now be removed, and, as the parts are already anæsthetized, this may be immediately accomplished. The tip of the sound will now readily engage in the hiatus and pull forward until the elbow touches on the edge of the processus uncinatus. The sound is then again gently pulled forward; often a rocking motion is necessary to overcome the hypertrophies which are always present in the infundibulum until it slips into the maxillary ostium. We can safely say the tip of the sound is through the ostium when the curved portion has entirely disappeared behind the projecting lip of the processus uncinatus if the sound be bent in the manner described. If the introduction of the sound has been successful, a slender silver catheter is bent, corresponding to the curve of the sound, introduced through the same passages, and the sinus irrigated. The introduction of the catheter, even though it be as small as, or even smaller than, the sound, is often more difficult, on account of the end engaging with the irregularities of the hiatus.

Relation of the Ostium to the Internal Wall of the Maxillary Sinus.—The normal position varies but little, being situated at the juncture of the maxillary and ethmoidal portion of the orbital plate, with the lateral nasal wall immediately below and posterior to the lachrymal bone; therefore, at the extreme top of the sinus cavity

(Fig. 42), the size of the sinus apparently exercises but little influence on its position.

The pars membranacea occupies a considerable portion of the middle nasal passage and is of surgical importance, because it is composed of but two layers of mucous membrane (antral and nasal), separating the nasal cavity from the maxillary sinus; there-



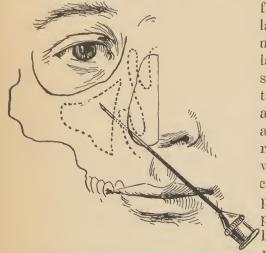

Fro. 69.—Position of needle when introduced in relation to inferior turbinate, maxillary sinus and nasal septum.

fore the thinnest portion of the lateral nasal wall. (Fig. 38.) It may be bounded above by the lamella of the bulla, below by the superior margin of the inferior turbinate, in front by the anterior attachment of processus uncinatus, and behind by the ascending ramus of palate bone. It is divided into two parts by the processus uncinatus, and is the second point of election for exploratory puncture of the antrum. (See below.) A number of laryngologists prefer this portion of the antral wall for radical procedures through the nose.

Accessory ostia, when present,* are always situated in the pars membranacea, either above or posterior (rarely below) the uncinate process. (Fig. 49.) They may be either single or multiple (the author has seen as many as three), and range from the size of a pin head to that of a pea. On account of their favorable position for sounding, it should always be ascertained whether one is present before any attempt is made to sound the natural ostium.

The maxillary process of the inferior turbinate forms the thinnest osseous portion of the lateral wall of the nose. Thus it is the point of election for the needle puncture of the maxillary sinus.

Technique of Needle Puncture with Lavage. 291—The anterior end of inferior turbinate and especially that portion of the lateral nasal wall beneath are painted with a twenty per cent. solution of cocaine, the cotton carrier being bent to more easily reach the roof of the inferior nasal passage. In ten minutes the parts are sufficiently anæsthetized. Introduce a Lichtwitz needle (Fig. 69a),

^{*} According to Zuckerkandl, in ten per cent. of all cases.
291. Heindl: Die Probepunction der Kieferhöhle vom unteren Nasengang aus, ihre
Technik und ihre Resultate. Wien. klin. Wochenschr., No. 16, 1908.



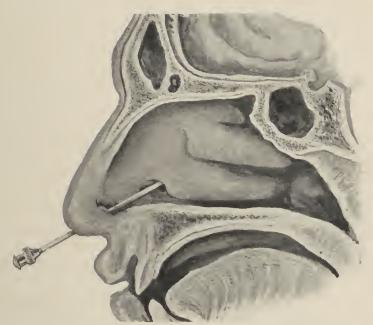

Fig. 70.—Position of needle in puncture of the maxillary antrum.



working the point beneath the inferior turbinate until it is about half way back, then elevate the point by depressing the hand until it reaches the attachment of the turbinate with the lateral wall of the nose. Press shank of needle firmly against the septum and push slowly upward and outward (Fig. 71). A common source of failure is to direct the point of the needle too far downward.

The needle point should be directed toward the posterior part of the eyeball. A sudden penetration with the crackling of bone and the fixation of the needle against the septum will show that the procedure has been successfully accomplished. The needle should now be slightly withdrawn to disengage the point from the swollen



Fig. 69a.—Lichtwitz needle for puncture of the maxillary sinus through the inferior nasal passage.

mucosa of the opposite side and the end rotated in a small circle to ascertain whether the point is freely movable in the sinus. Air is now injected into the cavity by means of the syringe. This injection of air may fail for several reasons: 1. There may be a spicule of bone caught in the aperture of the needle, in which case the stylet should be pushed through while the needle remains in place; if this fails to disengage the obstruction, the needle must be taken out, cleansed, and again introduced. 2. The needle-point may be imbedded in hypertrophied tissue or even a polypoid mass, under which circumstances it must be further withdrawn and more pressure applied to syringe. When this occurs it is readily recognized by the behavior of the patient when air is first injected. If the point of the needle is imbedded in the mucosa, sharp pain is immediately felt; if, however, the lumen of the needle is blocked, the patient will experience no sensation.

3. The middle turbinate may be so swollen and the ostium so occluded with polypoid tissue that the fluid does not easily return. In these cases a constant increasing pressure on the syringe usually brings the fluid out, often with a decided spurt. 4. The needle may have penetrated only the mucous membrane of the lateral nasal wall and glided along the bone. This is easily distinguished by the fact that the needle is not immovably fixed against the septum, but lies freely movable in the nasal cavity. 5. The needle may have penetrated both walls of the antrum and appeared beneath the skin of the canine fossa. 6. The presence of intra-antral polyps, which by valve-like action blocked the ostium from within.²⁹²

^{292.} Tilley: Some Considerations in the Diagnosis and Treatment, etc. Brit. Med. Journ., vol. 2, p. 1370, 1906.

Occasionally, even though the needle be properly introduced, it is most difficult to push it through the bone, in which case it must be re-introduced and the attempt again made on another place. If the laryngologist steadies the head of the patient with the opposite hand (Fig. 71) the procedure can practically always be accomplished, except in those cases where the bone is anomalously thickened, when it will be necessary to use a heavier instrument (Fig. 72). (The author has never met with such a case in actual prac-



Fig. 71.—Position of the hands in introducing the Lichtwitz needle into the right maxillary sinus.

tice.) Exceptional cases have been met with in which the bone is so thick and dense that it requires considerable pressure to force it through into the sinus. There is also the danger in these cases that when the lateral wall of the nose is suddenly penetrated it is impossible to judge the precise moment to stop the pressure, and the point of the needle penetrated either the anterior canine fossa wall or the orbital plate. To obviate this it has been our practice, when difficulty is experienced in the first attempts to introduce the needle.

to place it in position and give it a sharp rap with a fibre mallet. It is surprising how quickly this works, and in the many cases in which we have tried it the patients are even less disturbed than by means of the ordinary method with the hands. It is important to first in-



Fig. 72.—Antral trocar with cannula.

ject air into the cavity to make sure the needle is in the maxillary sinus. If a liquid was first injected, the needle being in the tissue of the canine fossa, an abscess would almost surely result.

This holds true only when the sinus contains pus. I have seen a number of cases in which the needle puncture was made by inexperienced hands and the irrigating fluid immediately injected without ascertaining whether the point of the needle lay in the sinus. In one case upper and lower eyelids became intensely swollen and discolored, the patient complaining of great pain. Under treatment with ice-cold compresses all symptoms disappeared in seventy-two hours, the face resuming its normal appearance (see p. 158). In another case the same thing occurred in the canine fossa, which also cleared up in a few days. Fortunately in neither case was a maxil-

lary empyema present. Hajek ²⁰² a mentions several cases in which this occurred with the antrum purulently diseased, which resulted in phlegmonous inflammations of the cheek, accompanied by chills, fever, and ankylosis of the jaw, and required from eight to fourteen days to heal.

In empyema of this sinus a positive diagnosis can always be made by the peculiar bubbling sound emitted when air is injected. In chronic cases this is often accompanied by the sudden appearance of a marked fœtor. It sometimes occurs, particularly in acute cases, that at first the injected liquid returns perfectly clear, giving one the impression that the cavity is empty. On continued injection a large mass of thick pus which does not mix but is agglutinated suddenly appears in the solution; therefore it is always wise to inject at least several ounces (8–10) before final conclusions are reached.

After finishing the irrigation, it is well to have the patient bend the head toward the opposite side while air is forced through the needle. In this manner the residual fluid is forced out of the cavity by the inrushing air, the ostium, by reason of the head being bent over, lying at a low and favorable position for drainage.

Conservative Treatment.—This form of treatment should always be tried first (except in cases as enumerated above), as it is often astonishing to note how frequently even severe forms of the disease recover under a few simple procedures, as the following case well demonstrates:

H. K., male, thirty-eight years old. History of nasal trouble for nearly two years. Considerable discharge from the throat, particularly in the morning on arising. Some discharge of thick mucus and crusts through the right nares. Neuralgic headache confined more or less to right side. Complained particularly of inability to fix the attention and disinclination to any brain work, complaining of a foul, decaying odor in nose, which had been under treatment at various hospitals with little relief.

Examination: Right nares—mucous membrane hyperæmic, slight hypertrophy of middle turbinate, no sign of secretion, although particular attention was paid to this point. No objective odor to be noticed. Left nares, normal. Throat—pharyngitis lateralis on right side. On general principles a needle puncture was made and on injecting the antiseptic solution a large quantity of crumbly, cheesy pus was evacuated which mixed with the water and disseminated a most feetid odor over the entire room. The sinus was washed out with about one quart of warm sterile normal salt solution, the residue of which was in turn blown out and the patient told to report the next day.

The patient presented himself as instructed and the needle was again introduced. This time, while the quantity of pus appearing in the solution was quite as large as before, yet it appeared to be what the older surgeons termed "laudable pus," seeming to be organized, and did not mix with the water, neither was the slightest odor appreciable. The patient had also remarked that since the first washing out he had not noticed any odor, although he had constantly been on the watch for it. The

next irrigation brought a large mass of jelly-like mucus, but no pus. The fourth and last lavage occurred a week later and the solution returned perfectly clear. The patient was discharged with instructions to return immediately should the slightest suspicion of trouble manifest itself, but up to the present writing, although now over two years, he has not put in a reappearance.

The forms of conservative treatment are as follows, in order of their severity: (1) irrigation through the natural ostium or, when present, the accessory ostium; (2) needle puncture through the middle nasal passage; (3) needle puncture through the inferior nasal passage; (4) introducing trocar through inferior nasal passage (Krause method); (5) boring through the alveolus after extraction of a tooth (first molar or second premolar) (Cooper method) (semi-radical treatment); (6) creating a large opening in the middle nasal passage (Opodi method); (7) creating a large opening in the inferior nasal passage (Mikulicz-Krause method); (8) various modifications of No. 6 and No. 7 (Dahmer method);

- (9) Canfield's method; (10) pre-turbinal method with preservation of the inferior turbinate.
- 1. Washing out through the natural ostium is a procedure which can be accomplished but rarely, on account of the anatomical configuration of the parts. When, however, the middle turbinate hangs at some distance from the lateral nasal wall, other conditions being favorable, it can sometimes be accomplished after applying a ten per cent. cocaine solution with 1/2000 adrenalin chloride to shrink as well as anæsthetize the surrounding parts.

A probe suitably bent should first be introduced to ascertain the proper angle which the cannula must be curved. Introduction should then be accomplished as has already been described (see technique of sounding), the nozzle fitted to the cannula, and gentle pressure on the syringe applied until free return of the liquid occurs.

There are two drawbacks to this method:

- a. The mucous membrane of the ostium is often so swollen that the introduction of the cannula closes the lumen to such an extent that the injected solution only returns with difficulty; therefore, inspissated pus or cheesy clots can not possibly escape, and the lavage only partially accomplishes its purpose.
- b. Often when the earlier introductions of the cannula have been accomplished with little difficulty, the mucous membrane, after several catheterizations, reacts from the constant irritation produced by the introduction, with consequent tenderness and swell-

ing, making subsequent attempts at washing out more and more difficult and finally abortive.

2. Needle puncture through the middle meatus is a method employed by a few specialists, notably of the Killian school of German laryngologists.²⁹³ It has the advantage of penetrating the thinnest portion of the lateral nasal wall, namely, the pars membranacea. The danger of this procedure is injury to the orbit from the point of the needle (see Figs. 57, 58), but this has been done away with by Fletcher ²⁹⁴ by using a curved needle (Fig. 73), which is hooked through the pars membranacea, thereby working from behind forward and away from the orbital contents.

In contradistinction to these unfortunate results, the following incident which occurred in the hands of one of my associates shows how tolerant, under certain cir-

cumstances, the orbital tissue may be to great traumatic insult:

T. E., twenty-one years. Female. Needle puncture made into left maxillary sinus. Air was successfully forced in, which proved the opening at the end of the instrument was in the sinus cavity. The needle was then advanced a few millimetres (a false move) and normal salt solution injected, which was immediately withdrawn, but not before two ounces of the solution had been introduced. At once it was noted that the soft tissues both above and below the eyeball were becoming enormously distended, so that in a few moments the eye became tightly closed and the left check tense, discolored, and greatly swollen. The condition was one sufficient to cause considerable alarm for every one concerned. Cold compresses were instantly applied, which after a few moments relieved the tension. A sedative lotion was prescribed and the patient sent home. The following day she appeared at the hospital, the condition being decidedly improved. At the end of four days all signs of the accident had disappeared.

It so happened in this case that no disease existed in the maxillary sinus, otherwise infection, with the formation of an orbital abscess, with probable loss of the

eve, must certainly have followed.

Occasionally one experiences difficulties in forcing the point of the needle through the lateral nasal wall, as it is impossible to obtain much leverage for this purpose. This method may be held as an alternate for the puncture beneath the inferior turbinate and applied only when, for any reason, it is inadvisable to use the latter.

Serious Complications Following Needle Puncture.

Certain authorities have experienced unpleasant consequences following this procedure. 295-295b Butt * experienced a very severe hemorrhage in a robust woman of sixty-four years of age which continued for three hours, despite a postnasal plug with packing of the nose. It was finally controlled by packing beneath the inferior

^{293.} Killian; Die Probepunktion der Nasennebenhöhlen. Verh. d. Ver. Suddeutseh. Lary., S. 93, 1896. 294. See Reiner's Catalogue, Wien, 1908, p. 98. 295. Hajek: Ueble Zufälle bei der Kieferhöhlenpunktion. Verh. deutsch. Laryng. Gesellsch., S. 163, 1907. 295a. Kronenberg: Ueber üble Zufälle bei der anborung der Oberkieferhöhle und deren Verhütung. Zeitschr. f. Laryng., Bd. 4, S. 285, 1911. 295b. Culbert: Report of a Case of Chronic Suppuration of the Antrum of Highmore. Puncture Followed by Septic Pemphigus and Death. Laryngoscope, p. 824, 1910.

*W. R. Butt. Personal communication.

turbinate. This cause of hemorrhage was undoubtedly due to laceration of the mucosa on the lateral nasal wall, the point of the needle having slipped before it penetrated the bone.

Bowen ^{295c} reported two cases of air embolism with one death, Claus ^{295d} two deaths from heart-failure, and Halle ^{295e} one death from sepsis.

Air embolus when present causes the most alarming and dangerous symptoms^{295e} and may have a fatal termination, several cases having been reported.^{295c,295d,295h} It is probable that in the fatal cases the embolus lodged in the brain near the respiratory centre as death was due to depression of respiration. Two positive cases have been reported^{295e,295d} in which the air embolus was found in the pulmonary artery and heart on autopsy. Air emboli in brain or cord are difficult to substantiate by post mortem examination.

The only apparent way by which air can enter the right heart would be through the possibility of the needle entering the lumen of a vein in the antral mucosa.



Fig. 73.—Fletcher's needle for puncture of the maxillary sinus through the middle nasal passage.

Gording^{295h} in experiments with needle puncture found that the point of the needle not infrequently elevated the mucosa so that when the air or irrigating fluid was injected a considerable portion of the membrane was loosened from its attachment to the underlying bone. I do not entirely agree with Boenninghaus ^{295t} when he states that this air under the membrane of the inner wall probably can only give rise to an emphysema but not an embolus in a vein.

In all the fatal cases the symptoms showed sudden collapse immediately following the injection of air and that considerable pressure was used as the injected air from the syringe met with considerable resistance.^{295f}

Blindness from an air embolus has been reported by Hirsch.^{295g}

Needle puncture of the right maxillary sinus which on injection of air was followed by immediate blindness in right eye. An eye ground examination was made within one minute. The arteries appeared as gleaming white bands. Blood began to appear gradually in the peripheral arteries and after two or three minutes returned to normal.

²⁹⁵c. Bowen: Two Cases of Air Embolus Following Exploratory Puncture of the Antrum of Highmore. Ann. Otol., Rhin. and Lary., p. 180, 1913. 295d. Claus: Vier üble Zufälle, darunter zwei mit todlichern Ausgange, bei der punktion der Oberkieferhöhle. Beitr. z. Anat., Phys., Path. u. Ther. d. Ohres. d. Nase u. d. Halses, Bd. 4, A. 88, 1911. 295e. Halle: Diskussion. Zeit. f. Laryng., Bd. 4, S. 801, 1912. 295f. Boenninghaus: Ueber die Luftembolie bei Kieferhöhlen punktion. Arch. f. Laryng., Bd. 33, S. 318, 1920. 295g. Hirsch: Luftembolie der Arteria Centralis Retinæ in folge ausspuling der Kieferhöhle Klin. Monatsbl. f. Augenhk., S. 348, 1920.

In analyzing these cases, it would appear the point of the needle raised the antral mucosa from the underlying bone so that air was injected into this newly formed space. This assumption is borne out by Gording's experiments upon rabbits in which this occurred.^{295h} To avoid these complications, exercise great care whenever resistance is offered to the air about to be injected and under no circumstances attempt to force it through. Partially withdrawing the needle and seeking the proper lumen of the sinus will usually suffice to bring about the free escape of the air. In an experience of over fifteen years of extensive puncturing, I have never seen one case that has given me one moment's anxiety which is to be attributed to the care shown in making the injection.

3. The needle puncture through the inferior nasal passage offers the safest, surest, and easiest method of ascertaining the contents of the maxillary sinus. It can be accomplished almost without pain, and after sufficient cocainization requires but a moment to introduce the needle. Immediately after a positive diagnosis by needle puncture is established it is always indicated, before commencing active treatment, to ascertain, the cause of the maxillary sinusitis, as frequently this will entirely change our mode of treatment. The upper teeth of the affected side should be examined by tapping to see whether they are abnormally sensitive.

Cavities between the teeth should be sought for, and old crowns on the affected side are to be viewed with suspicion. It must be remembered that the teeth are only the starting point of a dental empyema, and the real cause lies in the ostitis of the bone between the roots and the antrum floor. It is indeed rare to find a direct communication between a tooth cavity and the maxillary sinus without periostitis around the socket.

The frontal and ethmoidal sinuses on that side must also be examined, as it is possible that the maxillary sinus is acquiring some or all of its pus from these sinuses. Naturally, if either of these possibilities were the case, the form of treatment would be influenced accordingly; *i.e.*, when the root of a tooth caused the empyema, the treatment through the alveolus after the tooth or root has been drawn should be instituted. If any one of these forms of treatment has been decided upon, what solution shall we

²⁹⁵h. Gording: Serious Complications in the Puncture of the Maxillary Antrum. Ann. Otol., Rhin. and Laryng., p. 293, June, 1920.

use and how often shall the treatment be applied? Sterilized warm normal salt solution seems to be the best medication to use. especially for the first few days, the cavity being irrigated daily with at least one quart. Continue this daily for perhaps one week. then every other day, and, finally, semi-weekly, until cured.

How long should we continue to use the normal salt solution before changing the treatment? That depends entirely upon the condition of the secretion.* If the primary character of the pus is crumbly, cheesy, fætid, and mixed with the injected solution, forming a milky mass, which at the end of one week had not changed in character or quantity, a change of treatment is clearly indicated. This change should consist either in the addition of some antiseptic (carbolic acid) or counterirritant (iodine) to the solution (5 per cent. carbolic acid is about as strong as is safe, and iodine 10 per cent.); both substances, after several applications will cause more or less reaction. A better plan is to use alcohol in varying strengths, as follows. After irrigation the remaining liquid is removed from the sinus by the forcible injection of air. A 50 per cent. solution of alcohol is now very slowly injected through the needle until the antrum is filled, which is determined by the appearance of the alcohol in the nose. The patient throws the head backward and toward the affected side, and holds it in this position for two or three minutes, when the alcohol is allowed to escape. This treatment should be continued after each lavage, gradually increasing the strength of the alcohol until it reaches its full 95 per cent.

If this does not bring about a full cure, the substitution of nitrate of silver in increasing strengths (from gr. xxx-oz. i to 3iioz. i) for the alcohol should be tried before applying more radical measures. If after a few irrigations with these medicaments, the purulent material shows no change either in quantity, quality, or consistency, one of the following methods must be resorted to.

At this point I should like to call attention to those forms of frontal-ethmoidal sinusitis which Lermoyez²⁹⁶ describes as following lavage of the maxillary sinus. He attributes the case to the fact that purulent material being forced out of the ostium some naturally finds its way into the ethmoidal and frontal ostiums, thereby setting up an acquired sinusitis in these cavities.

This point, to my mind, is not well taken, because: 1. It is well known how the maxillary sinus may act as a reservoir to the frontal remaining filled with purulent material for months without reaction and then cleared by a single irrigation, demon-

296. Lermoyez: Indications et Resultats du Traitement des Sinusitis max. et Frontales. Annales des mal. de l'Orielle, etc., Nov., 1902.

^{*}If on succeeding injections, the fluid seems to meet with some obstruction in the sinus, it is likely that polypoid degeneration of the mucosa or polyps are present in the cavity, The point of the needle becomes imbedded in this mass, causing the fluid to emerge from the lumen only with difficulty.

strating that no infection of the mucous membrane had taken place. 2. The experiments of Mendel²⁰⁷ have demonstrated that it is impossible to force liquid from the antrum into the frontal sinus via the infundibulum. My own experience tends to show that while a certain number of patients complain of a dull pain extending over the frontal and maxillary sinuses of the affected side for some hours after lavage, nevertheless this pain always disappears over night. This would seem to show that the pain was neuralgic and incidental to the mechanical irritation of the lavage and not to any infection.

4. Introducing a trocar through the inferior nasal passage: This procedure is similar to the needle puncture, except a larger instrument is used, thereby permitting a heavier and more forcible stream to be thrown into the sinus, as well as allowing the insufflation of powder through the cannula.

Technic: Cocainize as in ordinary needle puncture, adding a few drops of adrenalin chloride to the cocaine solution. Introduce the point of the trocar under the middle of the inferior turbinate and endeavor to penetrate the antral wall.

Frequently this is found to be impossible on account of the inferior turbinate preventing the point of the trocar from reaching the thin portion of the lateral wall. Under these circumstances it will be necessary to either luxate the turbinate toward the septum or to resect the anterior portion in order to acquire room. Either of these procedures requires but a moment's time to perform, so will hardly cause delay.

Now the point of the trocar will easily penetrate into the antrum. After the cavity has been thoroughly lavaged with a quart or more of warm saline solution, all excess of fluid is expelled by forcible insufflation of air, with the head inclined toward the opposite side.

After the cavity is made as dry as possible, the mucosa is covered with a suitable antiseptic powder and the cannula withdrawn. This treatment should be continued daily until a decided change takes place in the character of the secretion, after which it may gradually be discontinued until entire recovery occurs.

If subsequent introductions of the cannula are attended with a certain amount of difficulty on account of inability to find the original puncture, it is wise to make a mark on the cannula showing the depth of the puncture from the entrance of the nares.

Suppose we had continued this treatment for several weeks with no more improvement than was originally shown at its inception, what course must we take in order to obtain more permanent results? The answer would naturally be, something more radical must be done. However, before any other form of operation is decided upon we must determine absolutely whether there exists, directly or indirectly, any dental complication; in other words, whether any of the teeth on the affected side which are in relation 297. Menzel: Experimentelle Kieferhöhlenspülungen. Arch. f. Lary., Bd. 17, S. 371, 1905.

to the antral floor are affected. The importance of this cannot be over estimated, for it might prove a source of no little embarrassment to operate intranasally and find subsequently that a diseased root was prolonging the affection. If any dental symptoms can be elicited, the patient should be referred to a dentist skilled in these matters, and at the same time have an X-ray picture taken.



Fig. 74.— Guarded Hartmann bo.er.

If such is found to have been the case and the cause removed, our irrigations will probably bring about a favorable ending. If, on the other hand, nothing points toward any dental complication, our choice lies between the intranasal method (pre-turbinal) or the radical operation through the canine fossa.

5. Boring through the alveolus after excavation of a tooth (Cowper method) *: This method is not to be applied unless a carious tooth or root is causing the empyema. After extraction of the offending tooth (usually the second premolar or the first molar), a pledget of cotton saturated with a 20 per cent. solution of cocaine is firmly packed in the cavity for ten minutes. A large dental drill or a guarded Hartmann borer (Fig. 74) is now used to make an opening into the sinus.

This is often reported to be a painless procedure because the bone is free from nerve endings. While this is true, nevertheless the lining of mucous membrane of the sinus is usually swollen and exquisitely tender so that when the sharp point of the instrument commences to penetrate into the cavity the pain is often considerable. As the mucous membrane of the sinus has not been anæsthetized by the first application, it is well at this point to withdraw the instrument and make a fresh application of cocaine directly in the sinus cavity after applying cocaine through the hole by a cotton pledget wrapped very tightly upon the applicator.

The opening is now enlarged either by a curette (somewhat difficult) or, better, by reaming out the opening with the borer. This is accomplished by introducing as in the first instance, then pulling the handle slightly at right angles and revolving so that the ridges cut the walls in an oblique manner. (Fig. 75.) When the opening is sufficiently enlarged, the cavity is washed out with normal salt solution, powder insufflated, and the obturator inserted.

This obturator or plug should have been already made by the dentist, consisting of a medium soft rubber peg held together by two bands, which fit around the two neighboring teeth. Hollow tubes are hardly to be recommended, as they not only become occluded by granulation tissue and secretion, but also allow the passage of particles of food into the sinus, causing re-infection and prolonging the course of the disease. (Fig. 76.)

^{*}This operation was really performed nearly a century before Cowper's time by Meibom (1650).

Instruct the patient to syringe out the sinus morning and evening with the salt solution, reporting from time to time for control treatment. He should also be cautioned to allow the cavity

to thoroughly drain (which they often themselves facilitate by sucking it out) before reinserting the plug, but not to permit it to remain out for too long a time, as it is surprising how quickly granulations form at this place, making its replacement difficult and often impossible. After healing is established the plug is permanently removed and closure of the wound occurs in a few hours.

6. Creating a large opening in the middle nasal passage:²⁹⁸⁻³⁰⁰ This method consists in perforating the pars membranacea of the lateral nasal wall and enlarging the opening as much as possible in all directions. Onodi³⁰⁰ has constructed a dilating



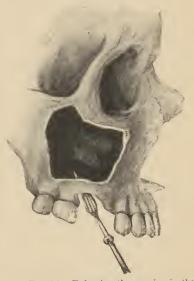

Fig. 75.—Enlarging the opening in the Cowper operation through the aveolar process by reaming out the sides with the burr.

trocar which appears to be particularly adapted to this work.

Method: The entire procedure is very simple. After cocainization of the middle nasal passage the trocar is introduced directly below the centre of the middle turbinate and, after being

Fig. 76.—Prothese for closing opening in the alveolus after the Cowper operation.

sprung apart, is withdrawn, leaving a long laceration in the pars membranacea. The loose and hanging fragments of bone and mucosa are removed with the forceps, and the operation is finished.

In spite of the simplicity with which this procedure is carried out, the disadvantages are many:

(1) The opening is at the highest point of the

antral cavity.

(2) There is danger of wounding the orbit.

(3) The middle turbinate often must be resected.

(4) Granulations form quickly around the wound, thus making subsequent manipulations very painful.

^{298.} Rethi: Die Behandlung der Nebenhöhleneiterungen der Nase. Wien. med. presse., Bd. 37, S. 536, 575, 1896. 299. Siebenmann: Die Behandl. der chron. Eiter der Highmorshöhle durch Resektion der oberen Hälfte ihrer nasalen Wand. Verh. d. südd. Lary., S. 342, 1899. 300. Onodi: Die Eröffnung der Kieferhöhle im mittleren Nasengange. Arch. f. Lary., Bd. 14, S. 154, 1993.

7. Creating a large opening in the inferior nasal passage (Krause, 301 Mikulicz 302).* Method: The anterior half of the inferior turbinate, middle and inferior nasal passages are anæsthetized with 20 per cent, solution of cocaine until tactile sensibility is absolutely destroyed. Equal parts of adrenalin 1/1000 and of cocaine 20 per cent. are applied several times to control hemorrhage.

Many authors are now opposed to the use of adrenalin on the ground that the tendency to secondary hemorrhage is greatly augmented by its use, due to the vascular relaxation which always follows from two to ten hours after the operation. The author, however, is of the opinion that the enormous advantage derived from the almost bloodless operating field more than compensates for any tendency toward secondary hemorrhage, which in any case is readily controlled by a fresh tamponade.

A suitable pair of nasal scissors is used at this stage to sever the anterior third of the inferior turbinate, which should be done as close to the lateral nasal wall as possible. Some difficulty will often be encountered in this step where the turbinate lies close to the external wall. Bleeding is controlled as much as possible with adrenalin.

Now the free end of the turbinate is removed, preferably with a snare. Needle puncture is made, which at this particular stage of the operation is of great service for two reasons: (1) it orientates the operator as to the precise position of the maxillary process; (2) it irrigates and cleanses the operating field.

The needle is allowed to remain, acting as a director for the point of the instrument used to open up the sinus, the best instrument for this purpose being that of Welhelmenski (Fig. 77.) After the point has been floored through the wall below the inferior turbinate the instrument is withdrawn, pulling strongly forward to engage as much of the bony partition as possible which draws the splinters of bone outward into the nasal passage. An antrum punch is now introduced and the opening enlarged forward and backward until the forceps cease to engage the wall.

One s pallis by the brimant results obtained is offered by a place of the Dahmer. (See page 183.)

301. Friedländer: Zur Therapie des Empyema Antra Highmori. Berl. klin. Woch., Bd. 26, S. 815, 1889.

302. Mikuliez: Zur Operation Behandlung des Empyems der Highmorshhöle. Arch. f. klin. Chirurgic., Bd. 34, S. 626, 1886.

303. Lothrop: Empyema of the Antrum of Highmore. A New Operation for the Cure of Obstinate Cases. Boston Med. and Surg. Journ., vol. 136, p. 455, 1897.

^{*}The so-called Krause-Mikuliez operation does not really represent the original pro-The so-called Krause-Alkullez operation does not really represent the original procedure as earried out by these operations. Mikulicz, working in the dark, used a right-angle stylet to open the antrum through the inferior nasal passage, and Krause merely modified the instrument into his well-known trocar and cannula for the same purpose. Lothrop, of Boston, 308 however, was the first to publish complete reports of this method of operating, and to him naturally belong the honors of being the discoverer. A refinement of this operation which presents somewhat greater technical difficulties but more than compensates for one's pains by the brilliant results obtained is offered by a procedure recently suggested by Dahmer. (See page 183)

The posterior edges of the opening can be enlarged also with the Grünwald of any straight bone forceps. After the opening has been made as large as necessary the antrum and nose are packed with selvaged iodoform gauze.

Various medicated gauzes have been recommended as a substitute for iodoform gauze as a dressing after the operation, but is questionable whether they answer the purpose as well as the latter, certainly not as far as the author is concerned.

If the anæsthetization has been sufficiently intense, the operation can usually be carried out with but a slight amount of discomfort to the patient. The most painful step is when the posterior edge of the opening near the insertion of the turbinate is being enlarged. This is, of course, due to the nerve-trunk lying in this position. (Plate I.)

After-treatment.—As the packing of the sinus and nose will cause intense discomfort, if not actual suffering, it is wise to administer either a hypodermic of morphine or a 30-grain sulphonal powder at bed-time on the day of operation. The patient should observe the rules laid down following an operation. The packing is removed on the third day. slowly and gently, using a large quantity of peroxide and warm water to loosen dried blood and secretion, so as to pre- Fig. 77.—Welhelmvent hemorrhage, which would greatly interfere with treatment. The patient is always relieved by this procedure.



Either of the following methods of treatment may be used:

- (1) Wet method: Cleanse thoroughly the antrum by means of a suitable syringe with a curved nozzle and warm normal salt solution until returning fluid is free from pus. Cause the patient to bend the head toward the sound side to facilitate the escape of liquid from the sinus. Pack the cavity moderately full with iodoform gauze strips in such a manner that the floor of the sinus is well covered, not allowing any gauze to protrude into the nasal cavity that would interfere with the passage of air through the nose. The dressing should be changed daily so long as any foul odor persists or the secretion of the pus is copious. When the discharge begins to show distinct diminution, apply the dressing every other day, gradually increasing the intervals of packing until the mucous membrane no longer secretes.
- (2) Dry method: After the first packing is removed, the maxillary sinus is thoroughly wiped out by means of absorbent cotton wound around a cotton carrier and suitably bent to allow easy introduction through the wound into the antrum. Care must be

taken to see that the cotton is secure, otherwise it may readily become fastened to a spicule of bone and, on withdrawing the probe, remain in the sinus, thus continuing the suppuration. The mucous membrane on the floor of the sinus should be made as dry as possible. Iodoform or any suitable antiseptic dusting powder³⁰⁴ is now blown into the cavity until the floor and wall are covered, no more packing being introduced. Continued treatment every day or second day until pathological secretion from sinus has been checked.

(3) Combination method: Same as the dry method, with the exception that the patient is taught to wash out the sinus between treatments, with a suitable syringe. This should be done, at first, night and morning, gradually diminishing the lavages in ratio to the formation of the secretion.

If the time of healing appears to be protracted, it may be accelerated by the instillations of about two drachms of 95 per cent. alcohol at the end of each treatment. This acts as a powerful detergent upon the polypoid masses in the mucosa and, relieving the lining membrane of its excess of fluid, tends to hasten regeneration.

The dry method of treatment is indicated in neurotic and sensitive individuals in whom the removal and application of the packing are a constant source of dread. It is also applicable to those patients who, for one cause or another, find it impossible to present themselves regularly for treatment.

Advantages of this method: (1) Operation can be done most satisfactorily under local anæsthesia, and the patient is not necessarily incapacitated from his work.

- (2) The opening is so situated that interior and certain parts of lining membrane can be examined with nasopharyngoscope.
- (3) Opening is in the lowest portion of the sinuses that it is possible to obtain through the nose; therefore, moderately good drainage is established.
- (4) If a radical operation is subsequently found to be necessary, an important and difficult step in the operation will have already been performed (opening into the nose).

Disadvantages: (1) Only the merest glimpse into the sinus cavity can be obtained without the aid of special instruments; therefore, the actual pathological condition of the mucous membrane must be largely surmised.

- (2) The opening shows a great tendency to contraction by granulation before healing has been fully established.
 - (3) After-treatment always more or less painful. Regarding

^{304.} Menge: Clinical Notes on the Action of a New Iodine Preparation in Nose and Throat Work. Laryngoscope, p. 491, 1907.



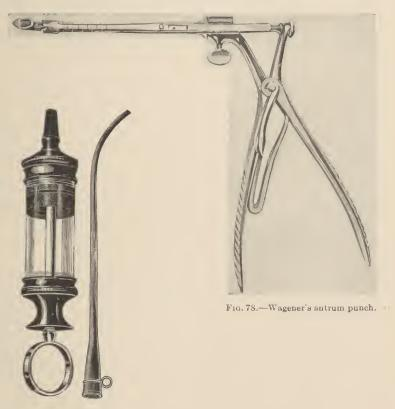

Fig. 79.—Freeman's syringe.



the dryness of the nares following this operation, it has been our experience never to have seen this complained of in a single case, although sought for. This can possibly be explained by the fact that only a small portion of the inferior turbinate was resected (probably one-fifth), merely sufficient to allow one room to introduce the trocar.

(4) The resected end of the anterior turbinate often exhibits a marked tendency to hypertrophy and obstruct the nasal passage, thereby making it necessary to perform a secondary resection. If

too much of the turbinate is removed, a permanent dryness of the nose on that side will follow.

Hirsch **o*a has endeavored to obviate this disadvantage by temporarily resecting the inferior turbinate and infracting it toward the nasal septum while the operation was being performed. At its conclusion the turbinate was again brought into place and held in position by gauze packing. This operation, however, does not seem to have met with general favor.

8. Numerous modifications of the Krause-Mikulicz operation have from time to time been advanced, all aiming at some advantageous purpose. One of the best of these, and one which has proved of considerable worth in the hands of the author, is that suggested by Dahmer.



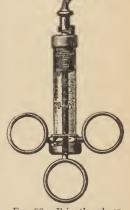

Fig. 80.—Privat's subperiosteal syringe for local anæsthesia.

Dahmer's Method: 305 The purpose of this method is to create a large opening beneath the inferior turbinate and turn a flap of mucosa from the nose into the antrum along the floor, thus preventing granulations springing up from the edges and insuring a permanent patulous communication between the nose and maxillary sinus.

Method: (1) Prepare the nose by irrigation and application of the 20 per cent. cocaine-adrenalin solution on the lateral nasal wall above and below the inferior turbinate and corresponding portion of nasal septum.

- (2) Inject subperiosteally 1–3 syringefuls (2.0–6.0 Cc.) of a 1 per cent. novocaine-adrenalin solution directly in front of the anterior attachment of the inferior turbinate and in the inferior nasal passage. (Figs. 80, 81.) Wait fifteen minutes.
 - (3) Irrigate antrum by means of the needle puncture.

³⁰⁴a. Hirsch: Die Behandlung des ehron. Kieferhöhlenempyema, etc. Monat. f. Ohrenhk., S. 637, 1911. 305. Dahmer: Die breite Eröffnung der Oberkieferhöhle von der Nase aus mit Schleimhautplastik und persistierender Oeffnung. Arch. f. Lary., Bd. 21, S. 325, 1909.

(4) Introduce the nasal scissors above and below the inferior turbinate, and, keeping close to the lateral wall, cut through the anterior third. (Fig. 82.)

(5) Introduce the snare into the incision made by the scissors

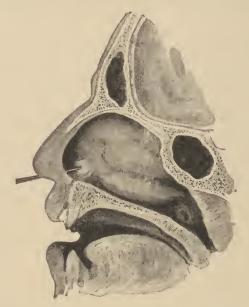

Fig. 81.—Dahmer's method. 1st step. Injection in front of and beneath anterior end of inferior turbinate.

and after pressing back the shank as far as possible remove the detached portion of turbinate. (Fig. 83.)

(6) After thorough sponging with adrenalin 1/1000, a right-angle knife (Fig. 84) is used and the mucosa incised in three direc-



Fig. 84.—Right-angle knife.

tions, making a flap which has for its attachment and base the floor of the nose. (Fig. 85.)

- (7) The flap is now submucously resected with a small sharp elevator down to the middle of the floor of the nose and turned back against the septum. This is the most difficult step in the entire procedure, and the result of the operation depends largely upon its successful accomplishment.
- (8) A Welhelmenski trocar is introduced in the posteriorsuperior angle of the wound and pushed into the antrum, and on

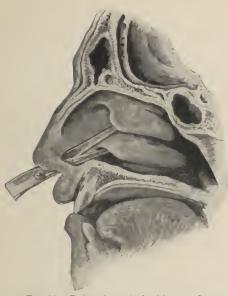

Fig. 82.—Dahmer's method. 2d step. Cutting the anterior third of the inferior turbinate close to the lateral nasal wall.



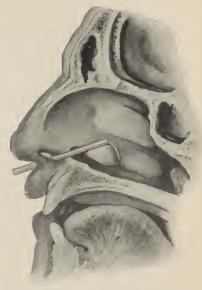

83.—Dahmer's method. 3d step. Removing the incised portion of the inferior turbinate with the snare.



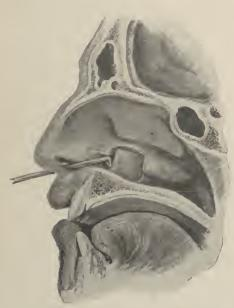

Fig. 85.—Dahmer's method. 4th step. Making the flap of mucosa with the right-angle knife, leaving the base toward the nasal floor.



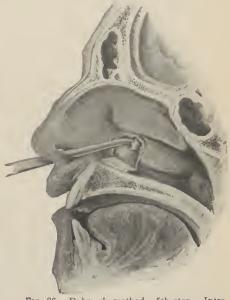

Fto. 86.—Dahmer's method. 5th step. Introducing the Welhelmenski trocar and penetrating the antrum at the superior posterior angle of the wound.

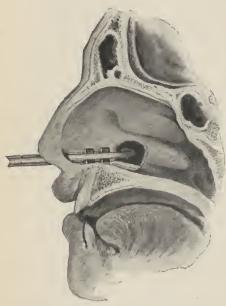

Fig. 87.—Dahmer's method. 6th step. Using the Wagener punch to bite forward and complete the opening into the antrum.



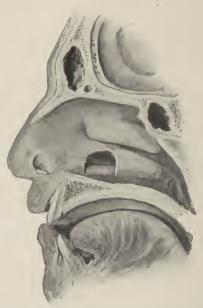

Fig. 88.—Dahmer's method. 7th step. The operation completed, showing the flap of mucosa turned into the antrum.

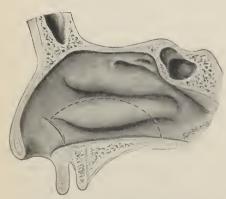

Fig. 88a.—Initial incision along lateral wall of piriform opening. Dotted line shows line of incision of mucous membrane flap to be made later. Note that the dotted line passes through the mucous membrane of the lateral wall of the nose outside the inferior turbinate; i.e., the median wall of the antrum. The turbinate is not removed or disturbed.

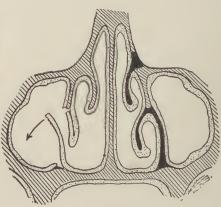

Fig. 88b.—Submucous resection of inferior turbinate. Anterior view.

withdrawal forcibly pulled forward in order to make the opening as large as possible. (Fig. 86.)

- (9) The opening is enlarged in all directions by means of the modified double-cutting Wagener punch until it represents approximately the size of the original flap. (Fig. 87.)
- (10) The antrum is curetted as far as possible, particularly the medial floor, the cavity irrigated, and the flap of mucous membrane turned in, thus forming a continuous unbroken passage between the nose and maxillary sinus. (Fig. 88.)
- (11) Strips of iodoform gauze are introduced, the first one covering and pressing on the flap, thus holding it in position against the underlying bone. Subsequent strips are placed over this until the antrum is loosely filled.

After-treatment.—After 24 hours, the upper layers of tampons are removed and, if the cavity appears fætid, irrigation is practised, holding the lower tampon firmly in place with an elevator so as to prevent the flap from becoming dislocated. After forty-eight hours the lower tampon is carefully removed again, holding the flap in place. If, in spite of our endeavors, the flap is rolled out, it must be replaced with a new tampon, otherwise granulations will spring from the underlying bone and gradually occlude the opening.

The subsequent treatment will depend upon the secretion; if copious, two or three irrigations daily, while if moderate, once during the 24 hours will suffice. The patient can easily be taught to carry out this procedure himself. Complete healing usually occurs in from two to six weeks. If, after six to eight weeks, the secretion has not greatly diminished, a radical operation is indicated.

Advantages: (1) A permanent opening is installed which permits the patient to practise irrigation without pain, as well as guards against recurrence during a subsequent attack of coryza or influenza.

Disadvantages: (1) It is exceedingly difficult to accomplish, as it is often impossible to preserve the flap. (2) The operation is tedious and requires exceptional skill and patience. (3) It presents very few advantages over the original Krause-Mikulicz and possesses the same disadvantages, with the exception of the tendency to closure of the wound in the lateral nasal wall.

Canfield's Operation:306 The rationale of this operation is to

^{306.} Canfield: The Submucous Resection of the Lateral Nasal Wall in Chronic Empyema of the Antrum. Journ. Am. Med. Assn., p. 1136, 1908.

create an opening in the antero-inferior angle of the antrum, making it possible to inspect the greater part of the cavity on anterior rhinoscopy. This is accomplished by resecting the inferior portion of the bony angle which is formed by the junction of the nasal and facial walls.

Method: 1. Anæsthesia induced by injecting ½ per cent. cocaine in 1-10,000 adrenalin solution along the lateral wall and floor of nose and anterior antral wall.*

- 2. An incision is made at the junction of the modified skin and mucous membrane extending well down into the floor of the nose.
- 3. The mucosa and periosteum of the floor and lateral nasal wall are elevated upward to the attachment of the inferior turbinate, and backward as far as desired. (Fig. 88a.)
- 4. The periosteum is loosened and elevated over the anterior antral wall.
- 5. The bone forming the inferior half of the lateral wall of the piriform opening is now removed, together with that portion of the lateral nasal wall from which the mucosa has been elevated. (Fig. 88b.)
- 6. The bony structure of the inferior turbinate removed (submucous).
 - 7. Removal of a portion of the anterior antral wall.
 - 8. Antrum inspected and curetted.
- 9. A flap composed of the mucosa taken from that part of the nasal mucosa which is situated beneath the inferior turbinate is made and turned into the antrum. (Fig. 88c.)
 - 10. The deepest portion of the median antral wall is removed.
 - 11. The antrum and nose packed with vaseline gauze.

After-treatment consists in removing the gauze on the fourth or fifth day, and touching subsequent granulation tissue with pure nitrate of silver. Complete healing occurred in from ten days to three months.

Disadvantages: (1) It is too extensive and involves the loss of tissue which is important for the nose to properly perform its physiological function (bony structure of inferior turbinate).

- 2. The submucous resection is difficult, tedious and unnecessary.
- 3. The same results can be obtained by a similar operation of less magnitude.

^{*}Canuyt and Rozier have recently published a very comprehensive article on local anæstbesia by infiltration, in which they report brilliant successes in operations upon the maxillary and frontal sinus. Ann. of Otology, Rhin. and Laryng., p. 1348, 1918.

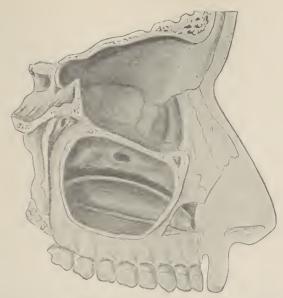

Fig- 88c-Showing how antrum is exposed fully to view. Side view.



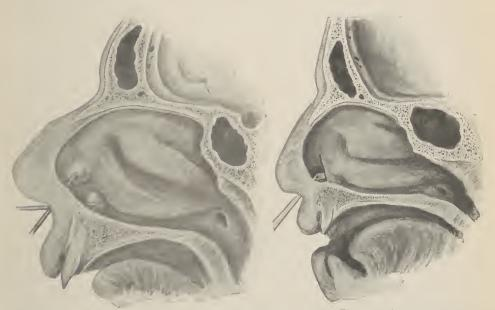

Fig. 89.—The pre-turbinal method. 1st step Injection of Schleich's solution immediately anterior to the crista pyriformis.

Fig. 90.—The pre-turbinal method. 2d step. Incision extending from above the anterior attachment of the inferior turbinate well into the floor of the nose.



This operation always appealed strongly to me, and during the application of these methods the following technique seemed to take place through a series of gradual evolutions until it has now become in our department the standard intranasal operation on the maxillary sinus, whenever an intranasal procedure is indicated.

10. Preturbinal Method. 306a, 306b—1. The nasal cavities on both

sides are cleansed by douches of warm saline solution.

2. The entrance to the nose, including that portion immediately in front of the anterior attachment of the inferior turbinate, both above and below, is anæsthetized by painting with a solution of cocaine 20 per cent. to which 1–5 its volume of adrenalin chloride has been added.

- 3. When the anæsthetization is complete a solution containing novocaine 1 per cent., adrenalin chloride 1/1,000 1 per cent., normal salt solution 98 per cent., is injected beneath the mucosa on the masal side of the pyriform aperture (Fig. 89) and subperiosteally on the facial side of the same structure so that all that region around the anterior attachment of the inferior turbinate as well as the inner portion of the canine fossa wall will be desensitized. It will not be necessary to use much over 5–6 cc. (80–100 gtt.). (Fig. 89.)
- 4. A perpendicular incision is made slightly in front and above the anterior end of the inferior turbinate extending well down into the floor of the nose. This incision should sever all tissue down to the bone. A second incision is made directly back of this, meeting the first one above and below so as to excise a spindle-shaped piece of mucous membrane. (Fig. 90.)

The spindle shaped incision removing a portion of the intervening mucosa will largely overcome the tendency towards premature closing of the wound.

- 5. After controlling hemorrhage with adrenalin tampons, a small elevator is used to elevate the periosteum from the crista pyriformis, both externally toward the canine fossa and internally toward the inferior turbinate (Fig. 91), until a sufficient portion of the bone is exposed. (Fig. 91a.)
- 6. The antrum is now attacked with a chisel having a concave surface, by applying it to the crista pyriformis, first above and then below, removing the loosened bone with a pair of strong forceps. (Figs. 92, 93.) While the antrum may be opened by continuing

³⁰⁶a. R. H. Skillern: Preturbinal Operation on the Maxillary Sinus. Laryngoscope, Nov., 1914. 306b Harris: Voislawsky, Coffin and Maybaum: Sec. on Laryng., N. Y. Academy of Med Laryngoscope, p. 425, May, 1918.

this method, it is better to substitute an electric trephine, as a smooth, round opening is thus obtained and insures against spicules of bone being driven into the sinus. (Fig. 94.)

- 7. Enlarge the opening to any desired size by means of the ordinary curved frontal sinus rasps.
- 8. Flush out sinus and after drying pack a thin strip of gauze saturated in the cocaine-adrenalin solution and allow it to remain five minutes. This not only anæsthetizes the mucosa but also by its hæmostatic action clears the cavity of blood, and permits a much more satisfactory inspection of the interior. (Fig. 95.)
- 9. Introduce an ordinary hard rubber ear speculum into the opening and thoroughly inspect the antrum for polypoid degenerated mucosa, areas of granulation tissue, necrotic spaces, etc. This procedure is readily accomplished if sufficient bone has been removed. The nasopharyngoscope is used for inspection of the roof, lachrymal region and ostium.
- 10. Introduce a curette and remove all portions of diseased and degenerated mucosa, not overlooking the floor, posterior-inferior and antero-superior angles; the latter can only be reached by a right-angle curette.
- 11. Again inspect the interior of the sinus, using cotton or gauze pledgets dipped in pure adrenalin chloride when necessary for cleansing purposes. If all polypoid tissue seems to have been removed and the cavity clean, again irrigate and, after allowing the fluid to run out, pack loosely with iodoform tape.

The entire procedure can usually be accomplished in thirty minutes with very little inconvenience to the patient, especially if the electric drill is used. Occasionally some ædema over that portion of the face follows, but it is painless and disappears within twenty-four hours.

After-treatment: The gauze is removed in 48 to 72 hours, depending upon the amount of secretion; if it remains moderately dry it can be permitted to remain even as long as one week. After its removal the cavity should be cleansed by irrigation and lightly repacked with iodoform gauze. The treatments are continued every second day for ten days to two weeks, when the packing can be permanently discontinued. It is remarkable how quickly the discharge lessens after the packing is abandoned.

The treatments (irrigation and insufflation) are continued at increasing intervals for about four weeks, when in ordinary cases the

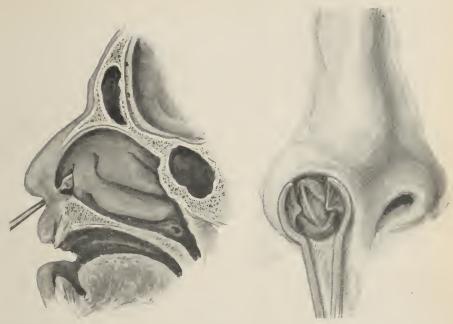

Fig. 91.—The pre-turbinal method. 3d step. Elevating the soft parts from the underlying bone.

Fig. 91a.—Anterior erest of bony wall exposed.



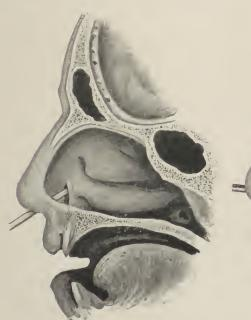

Fig. 92.—Pre-turbinal method. 4th step. Using the hollow chisel to penetrate the crista pyriformis into the antrum. Superior penetration.

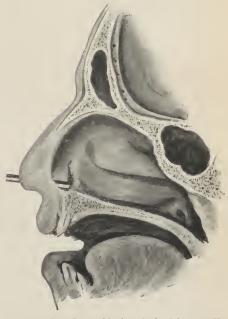

Fig. 93.—Pre-turbinal method. 5th step. Using the hollow chisel to penetrate the crista pyriformis into the antrum. Inferior penetration.

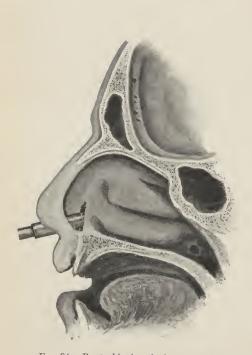

Fig. 94.—Pre-turbinal method, 6th step. Penetrating into the maxillary sinus with the electric trephine.



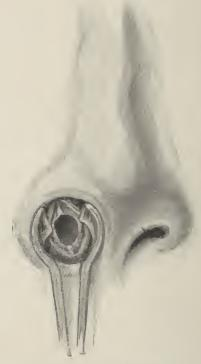

Fig. 95.—Size of opening into antrum at conclusion of operation.

patient is discharged cured. Certain cases, however, in which the permanent pathological changes in the mucosa had necessitated the removal of large areas of the lining membrane and in which one of the forms of the external radical operation was indicated, require longer and more energetic after-treatment to promote granulation and cicatrization of the already enfeebled tissues. In these cases the discharge continues with little change after the packing has been discontinued. After thorough cleansing and drying, one ounce of a 25 per cent. solution of nitrate of silver is slowly injected and allowed to remain for five minutes, the patient bending the head toward the shoulder of the affected side. This is continued every second day, the silver solution being used in increasing strength (to 75 per cent.), if the weaker solutions do not appear sufficiently stimulating. It is surprising how little discomfort these injections cause, practically no more than the like quantity of sterile water.

Precise information regarding the healing and general condition of the sinus interior can always be obtained by means of the nasopharyngoscope, and I know of no condition in which the use of this little instrument gives more satisfaction than after this operation. Small areas, such as necrotic spots and suppurating foci which refuse to heal, are easily located and directly treated with pure silver nitrate, then reinspected to ascertain whether all parts have been touched. In this manner final and definite healing is brought about. During the after-treatment it is necessary to always keep the artificial opening of the sinus in mind, as it shows a tendency to close with astonishing rapidity. This can be prevented by occasionally curetting the edges and applying a caustic. While the gauze packing is in place this will not occur, and, indeed, this is one of the reasons for the several repackings. After healing has been established this opening will gradually close until that side of the nose is to all intents and purposes quite as normal in appearance as the opposite side.

Advantages over the other intranasal procedures: 1. The sinus can always be inspected either directly or through the nasopharyngoscope, and the progress of healing noted.

- 2. The drainage is at the lowest and most accessible point reached through the nose.
- 3. Local applications directly under vision can be made to diseased areas which have proved resistant to treatment.

- 4. The inferior turbinate is not only preserved in its entirety, but remains uninjured.
- 5. The operation is practically painless if the anæsthetization is properly carried out.
- 6. The period of healing is considerably shortened and the number of after-treatments greatly decreased.

RADICAL OPERATIVE TREATMENT.

CALDWELL-LUC METHOD. 307, 308

The rationale of this operation is to make a large opening in the anterior wall of the sinus through the canine fossa for the purpose of inspecting and, if necessary, curetting the diseased mucosa.



Fig. 96.—Hajek's retractor for the holding up of the lip in the external operation on the maxillary sinus.

After this a large opening in the lateral nasal wall beneath the inferior turbinate is created in order to allow permanent drainage of the cavity into the nose and the facial wound is closed.

Technique of the Operation.—Instruments required: 1. Two retractors (Fig. 96). 2. Scalpels. 3. Several hæmostats. 4. Periosteal elevator. 5. Large and small chisels. 6. Nasal sound. 7. Anatomical forceps. 8. Bone-cutting forceps. 9. Curettes sharp and dull. 10. Long nasal forceps for packing. 11. Hammer. 12. Scissors. 13. Silkworm gut. 14. Needles. 15 Iodoform gauze. 16. Plain gauze strips. 17. Solution adrenalin chloride 1/1000.

- 18. Peroxide of hydrogen.
- 1. Etherization of the patient as for any major operation, using the Beck-Mueller ether vapor apparatus.

While certain of our European confreres ³⁰⁰ in recent years practise and strongly advocate this operation under local anæsthesia, it would seem that, so far as the American public is concerned, this is for the most part inadvisable. I prefer the local method, whenever possible, on account of the greater facilities offered to the surgeon in the control of the blood and secretion by the patient, as well as his general coöperation.

^{307.} Caldwell: Diseases of the Accessory Sinuses of the Nose, etc. N. Y. Med. Jour., p. 526, Nov., 1893. 308. Lue: Une nouvelle methode operatoire pour la eure radicale et rapid de l'empyeme chronique du sinus Maxillaire. Arch. internat. de Lary., May-June, p. 273, 1897. 309. Nager: Die Anwendung der Lokalanästhesie bei der Radikaloperation der Kieferhöhleneiterungen. Arch. f. Lary., Bd. 19, S. 98, 1907. 310. Denker: Zur Radikaloperation des chronischen Kieferhöhlenempyems in Lokalanästhesie. Verh. ver. Deut. Lary., S. 27, 1910.



 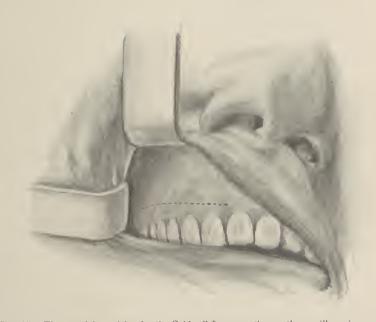 $\rm F_{1G},~97.$ —The mouth in position for the Caldwell-Luc operation on the maxillary sinus. Dotted line shows position and length of incision.



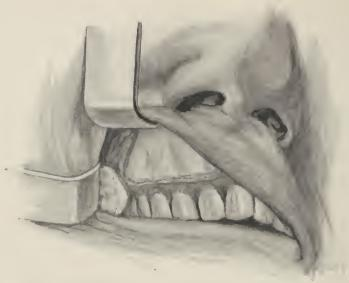

Fig. 98.—Incision made through soft parts and periosteum elevated, exposing underlying bone of the anterior wall. Pad of gauze at the lower extremity of wound to prevent blood from flowing into the pharynx.

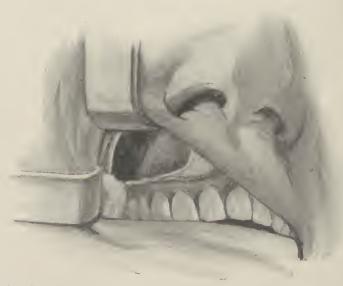

Fig. 99.—Anterior wall removed, showing mucosa of the nasal wall of the maxillary sinus.

2. Pack the nostril on the affected side with sterile gauze so as to prevent the blood from flowing backward into the choanæ and being inspirated.

This is not absolutely necessary, as is seen in the tonsil operations, and may be dispensed with if difficult or for any reason not deemed advisable.

Turn the head toward the healthy side and place retractor in position so that the lip is drawn well upward, exposing the alveolar process, and place gauze sponge between lip and molar teeth. (Fig. 97.)

3. Make an incision from the canine tooth to the second premolar, care being taken to begin well above the gums so as to allow for retraction of the mucosa. (Fig. 97.) This is important on account of the difficulty experienced in finally stitching these two surfaces together. The wound is now enlarged by incising the periosteum well under the edges of the external incision.

Hemorrhage thus far is usually not profuse and is best controlled by gauze compress saturated in the adrenalin solution. Occasionally a small artery situated in the posterior extremity of the incision will spurt, but is readily seized by the hæmostatic forceps and torsion applied, thereby controlling bleeding from that source.

- 4. The periosteum is now thoroughly loosened from the underlying bone and held by a suitable retractor. (Fig. 98.)
- 5. An opening is made in the anterior wall of the sinus with a small chisel.

This opening should be made at that point where the anterior sinus wall is well away from the lateral wall of the nose, otherwise the opening may penetrate into the nose before the antral cavity has been reached.

- It is particularly important that all bleeding be controlled at this stage of the operation in order that one can judge accurately the condition of the cavity on opening.
- 6. The opening beneath the periosteum is gradually enlarged with a chisel or bone forceps until the greater portion of the anterior wall is removed, care being taken to disclose the anterior recesses of the sinus. (Fig. 99.) The mucous lining of the antrum is usually lacerated by this procedure; if, however, it remains intact, the operator must incise that portion corresponding to the

opening in the anterior bony wall. The interior of the cavity is now inspected by means of a reflected light.

It will be necessary to tampon a number of times with long strips of gauze before the blood and pus are sufficiently removed to allow inspection. The addition of adrenalin or hydrogen peroxide to the gauze will greatly facilitate this measure.

7. Curette these portions which show great degeneration, polypoid or otherwise.

This is a most important phase of the operation, for upon this depends the ultimate result and the duration of time required for healing. Seldom is it necessary to rob the sinus of all its mucosa, it being far better to curette only those portions which show great pathological changes, care being taken to search all recesses—particularly the alveolar and palatal—for degenerated mucosa and possibly earies of the bone. If too much of the mucosa is removed, the process of healing will be greatly delayed; if too little, the result of the operation will end in disappointment. However, when one is in doubt regarding the possible regeneration of an area, it is better to be on the safe side and remove it.

8. The next step is to resect that portion of the lateral nasal wall lying beneath the inferior turbinate, as well as a portion of the turbinate itself, so as to procure drainage into the nose.

Some question exists as to the necessity of invariably resecting the anterior portion of the inferior turbinate. When hypertrophied, presenting the possibility of acting as a barrier to free drainage, our course is apparent, but under normal circumstances we find it unnecessary to sacrifice any portion of this structure.³¹¹

This is accomplished as follows: Remove the thin layer of bone in such a manner as to leave the nasal mucosa intact. (Fig. 100.) Pass a probe into the nose beneath the inferior turbinate and note where it appears on the lateral wall through the sinus. (Fig. 101.) Make a shaped flap from the mucosa by two incisions with the scalpel, joining them by one cut of the scissors. The superior incision should be immediately below the attachment of the inferior turbinate. Turn the flap of membrane into the sinus and note that it lies smoothly on the floor of the antrum, (Fig. 102.) If necessary chisel the remaining base of the bony partition until this is possible.

The idea of this flap is to form a continuous and permanent outlet into the mose by preventing granulations, as well as forming a base for the growth of epithelium into the sinus to replace that which was removed by the curette.

9. Flush out the sinus thoroughly with lukewarm saline solution, dry and pack loosely with iodoform gauze.

^{311.} See Lang, Kuttner, Wagener. Ver. Berl. lary. Gesell., Mar. 22, 1907.



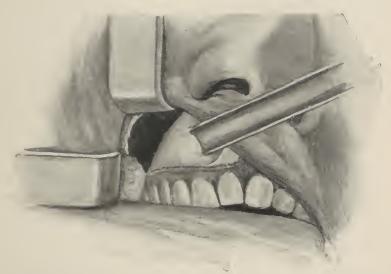

Fro. 100.—Mucosa of maxillary sinus removed, exposing the bare bone of the lateral nasal wall. The chisel in position to remove the bony wall without injuring the nasal mucosa.

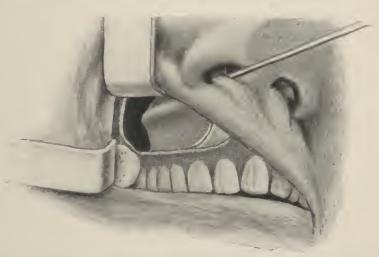

Fig. 101.—The bony wall separating the sinus from the nose removed, leaving the nasal mucosa in situ intact. Probe passed into the nose to show the line of incision to make the flap of mucous membrane from the nasal floor to the floor of the antrum.



The packing should be done in such a manner that one end protrudes from the nares, the other being in the depths of the sinus. Care must be taken that the flap of mucosa lies smooth and well pressed down, otherwise in removing the gauze, it will be found crumpled up and an actual hindrance to drainage. Holding this flap in place is best accomplished by taking one yard of seamed gauze, drawing the end through the nose into the sinus. This is gradually packed (not too firmly, as this would increase the subsequent ædema) into the sinus until the cavity is filled, the end is packed in the anterior nares.

10. Close the oral wound with two or three catgut sutures in the anterior and posterior extremities of the incision.

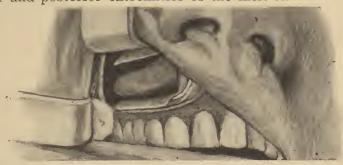

Fig. 102.—The mucosa is incised and the flap turned into the antrum. The position of the inferior turbinate is seen through the opening.

It is optional whether one applies these sutures or not, as perfect coaptation and healing usually result in either case. We have for the most part discarded them as unnecessary except where there is a possibility of the mucosa turning in and forming a permanent fistula from the removal of too much bone from the alveolar ridge. No dressing is necessary.

Swelling on the side of the face usually begins to appear within twenty-four hours and may assume considerable proportions depending upon the extent of the periosteal elevation and the traction exerted on the soft parts by the retractors. If this swelling does not show signs of abatement after applications of ice bags in three to four days, lavage with warm normal saline solution, through the oral opening in the canine fossa, will speedily bring about a reduction with subsequent relief to the patient.

11. Remove the gauze at the end of the fourth day.

If removed sooner it will adhere tightly to the antral walls, thus causing great pain and further inflaming the healing bone and mucosa. At the end of the fourth day, the packing is thoroughly saturated with secretion, does not adhere, thereby allowing itself to be removed with much greater facility.

If sutures have been used they should be removed on the fifth day, as after that time they show a great tendency to cut through the mucosa. As a matter of fact, one or more of the stitches usually cuts through or becomes otherwise detached but this does not interfere with the ultimate spontaneous healing of the wound. The after-treatment consists of daily irrigations of the sinus through the nose with warm normal saline solution.

Hajek^{311a} has abandoned all forms of irrigation, as he believes it irritates the mucosa and causes the secretion to become more profuse.

311a. Hajek: Lehrbuch, IV Auflage, S. 148, 1915.

OPERATION UNDER LOCAL ANÆSTHESIA. 312, 312a

Under certain circumstances, such as pulmonary tuberculosis, severe heart and kidney lesions, etc., it may be inadvisable to use general anæsthesia. The operation may then be carried out as follows:

Have two solutions prepared, a stronger one of cocaine and a weaker one of novocaine. Solution No. 1: Water 5, adrenalin 5, cocaine 2. Solution No. 2: Water 20, adrenalin 5, novocaine 0.25.

- 1. Place patient on operating table. Introduce strip of gauze saturated in strong solution under and above inferior turbinate.
- 2. Anæsthetize between the lip and gum with solution one, inject into mucosa above the gums in the site of the incision 1 c.c. of No. 2. Inject deeply under the periosteum of canine fossa 1 c.c. of solution No. 2 and wait five minutes.
- 3. Place gauze behind line of incision in mouth and incise the mucosa to the bone, extending the cut from the first molar to the canine tooth. Retract periosteum of the anterior wall of the sinus.
- 4. Make an opening with a gouge large enough to admit a gauze strip, so that the cavity may be freed from purulent secretion.
- 5. Anæsthetize the interior of the sinus by introducing several strips of gauze impregnated by soaking with solution No. 1. Wait ten minutes. Remove gauze and inspect cavity with reflected light.
- 6. Enlarge opening in the anterior wall to a sufficient size so that all the cavity may be inspected. Curette cavity, taking great care to remove all degenerated mucosa, particularly in the lachrymal region and posterior portion of the floor.
- 7. Control hemorrhage by frequent tampons of gauze saturated with adrenalin. Hemorrhage from the bone may be controlled by pressure or by applying a cone-shaped instrument and tapping sharply with a hammer. In the event of persistent bleeding, apply a tampon of iodoform gauze and defer suturing for forty-eight hours.
- 8. Insert a trocar through the wall of the inferior meatus and introduce scissors into the antrum through the canine fossa, resecting the wall for 3 cm. in length and 1 cm. in height. The bony portion is removed with the forceps. The completion of the re-

^{312.} Luc (231), p. 292, 1910. 312a. Von Eicken: Discussion zu Killian's Vortrag Ver. Suddeutsch. Laryng., S. 31, 1904.

section of the mucosa is made with a bistoury, thus bringing into view the concave surface of the inferior turbinate.

This may be accomplished even better with Hajek's swallow-tailed chisel. The nasal mucosa is pushed aside and usually remains intact; therefore, a pair of forceps is introduced into the nose and the mucosa pushed toward the antrum, where it may be easily incised with a sharp scalpel.

9. The turbinate is not interfered with unless markedly hypertrophied, as patients will frequently be tormented with crusts after removal of a portion of this body. Cleanse the antrum thoroughly with gauze saturated in a 50 per cent. solution of peroxide of hydrogen. All packing is dispensed with, the cavity being thoroughly insufflated with iodoform and the wall closed with two or three stitches of catgut. During the first few days no other treatment except mentholated vaseline is applied. After eight days, when one need have no further fear as to the cicatrization of the wound, wash out the cavity through the nose. Lavage is then practised twice weekly, and a cure usually results in about four weeks.

After-treatment.—Rest in bed for twenty-four hours is necessary, the patient being given ¼ gr. morphine, 1/200 atropine, ¼ cocaine hypodermically. Unilateral swelling of the face usually occurs, which is due to the traumatism, but subsides in twenty-four to forty-eight hours. This ædema requires no treatment other than hot or cold applications. If gauze has been used it is removed through the nose after three or four days, the removal being facilitated by frequent injections of hot water into the nostril.

Zarnico³¹³ allows the oral wound to remain open and through it removes the gauze on the second day. He is thus able to apply a hard rubber speculum and inspect the interior of the sinus to ascertain whether the flap of mucosa occupies an improper position or other irregularities are present, which may be corrected under cocaine anæsthesia. No new packing is applied and the oral wound is allowed to close.

After the fifth or sixth day, when the inflammation has considerably subsided, a rhinoscopic examination should be made to note whether the opening is patulous, etc. The cavity may be syringed out at this time.

Subsequent treatments consist in gentle lavage, drying, and insufflation of iodoform or pulverized bismuth formic iodide.

Healing will occur in a few weeks to several months, depending upon the amount of mucosa removed from the sinus. If caries or necrosis is present, the length of time required for healing will be greatly augmented.

DENKER'S METHOD.314

Observing a number of failures following the Caldwell-Luc method, this author found, on investigation, that they were due to overlooked areas of disease situated in the antero-superior angle of the sinus. As these are almost inaccessible with the old opera-





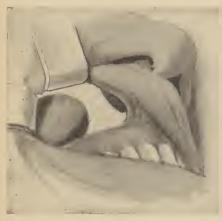

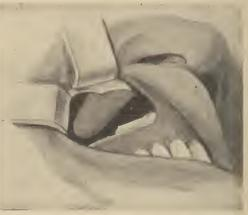

Fig. 103.—Caldwell-Luc operation completed, showing a portion of the facial wall lying intact between the pyriform aperture and the artificial open.ng.

Fig. 104.—Denker operation complete with complete removal of the osseous bridge, thus obliterating the crista pyriformis.

tion, he conceived the idea of removing the lower portion of the angle formed by the junction of the anterior and nasal walls, thus making a common opening between the nose and the sinus anteriorly. (Figs. 103, 104.) After this was accomplished it was an easy matter to reach all portions of the sinus mucosa with the curette.

Prepare as for Caldwell-Luc.

- 1. Make incision from wisdom tooth to within ½ cm. of the superior labial frenum.
- 2. Elevate the soft parts until the pyriform aperture is exposed to the height of the anterior attachment of the inferior turbinate.

^{314.} Denker: Zur Radikaloperation des chronischen Kieferhöhlenempyems. Arch. f. Lary., Bd. 17, S. 221, 1905.



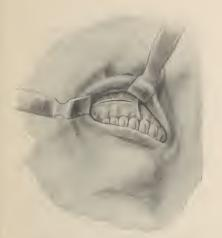

Fig. 104a.—Denker Operation. Incision through mucosa and periosteum.



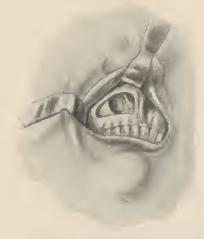

Fig. 104b.—Denker Operation. After elevation of mucosa and periosteum exposing crista pyriformis.



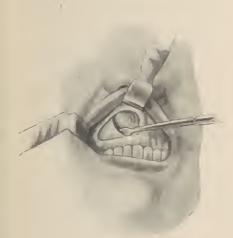

Fig. 104c.—Denker Operation. Elevating mucosa and periosteum from nasal aspect of pyriform aperture.



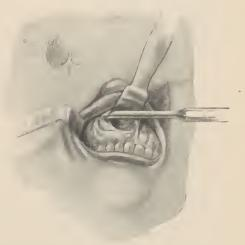

Fig. 104d.—Denker Operation. Superfor cut in crista pyriformis.



3. Elevate the mucosa of the inferior nasal passage and nasal floor for about 4 cm. in depth, keeping the parts separated with a strip of gauze, thus preventing the nasal mucosa from being lacerated.

4. Open the sinus in the canine fossa and enlarge opening in all directions, particularly the antero-inferior angle, until all parts of

the interior are brought into view.

5. Remove the bridge of bone (Fig. 103) leading to the pyriform aperture, thus obliterating the crista pyriformis and throwing the whole into one large cavity (Fig. 104).

6. Reset nasal wall below insertion of inferior turbinate for approximately half its length being careful to leave no ridges

between the floor of the nose and the sinus cavity.

7. Curette thoroughly and finish as with Caldwell-Luc.

This method possesses the following advantages:

1. Practically all the sinus mucosa is under direct inspection. (The antero-superior angle may be examined with the aid of a small postnasal mirror.)

2. It is less difficult, though more extensive, than the Caldwell-Luc.

3. Inspection can be carried out through the nose after the oral wound has entirely healed.

Comparison of Caldwell-Luc with Denker.

While the Denker offers certain advantages as mentioned above, nevertheless, after the operation is finished one is always impressed with the extent and radicalism of the procedure. It often seems that the removal of the osseus bridge was unnecessary, not to speak of depriving that portion of the upper jaw of some of its natural support, and that the patient would have done just as well had it been left in place. Under these circumstances, it would appear as though we should rely on the Caldwell-Luc method as the one of choice even though it is somewhat more troublesome and only employ the Denker in those cases which demand a particularly thorough inspection together with an especially energetic treatment.

Causes of failure of the radical maxillary operation are:

1. Insufficient inspection during the operation, with overlooking of diseased areas of mucosa.

2. Installing too small a communication with the nose.

3. When of dental origin, in overlooking necrotic bone in the alveolar process.

Causes of subsequent complication:

- 1. Premature removal of the gauze packing, causing troublesome and often persistent bleeding.
- 2. Making the oral opening too large, with the formation of a permanent fistula into the mouth.
- 3. Forcible application of the curette in the prelachrymal recess, causing injury to the tear-duct and permanent epiphora.
- 4. Too extensive elevation of the periosteum towards the orbit, thus injuring the infra-orbital nerve, with its attendant consequences (anæsthesia of the cheek, persistent neuralgia).
- 5. Excessive resection of the bone towards the roots of the teeth, with injury to the dental vessels and nerves.
- 6. Excessive retraction of the periosteum with the hooks, causing a persistent ædema of that side of the face, which may go on to a phlegmonous inflammation.

MODIFICATION OF THE CALDWELL-LUC METHOD.

It is interesting to note the various transformation stages undergone until this operation was finally perfected. While it has been given the Caldwell-Luc appellation, nevertheless in reality it is the product of consecutive modifiers. It originally sprung from the old Desault 315 operation, which consisted in making a simple opening into the sinus through the canine fossa. Kuster, 316 nearly a century later, again brought it into prominence, improving the method by modern aseptic surgery and rational after-treatment.

Jansen 317 modified this by curetting away the entire antral mucosa and making a flap from the mucous membrane of the cheek which was packed into the floor of the cavity. The wound was held patulous by means of an obturator. Boenninghaus 318 made further changes by resecting this flap of membrane from the nasal wall, thereby being the first one to create a larger communication between the sinus and the nasal cavity. 319 This method consisted in resecting the anterior sinus wall, then the osseous nasal wall. The cavity was then entirely curetted and an incision made through the anterior and posterior third of the inferior turbinate, the middle portion, together with the mucosa, was turned back into the sinus. The oral wound was allowed to remain open, through which the dressings were made. Caldwell 307 and later Luc³⁰⁸ made use of this method, but made the flap from the membrane lying below the attachment of the inferior turbinate. The oral wound was also primarily closed after the anterior third of the inferior turbinate had been resected to acquire proper drainage. Hajek curetted only those areas of the sinus mucosa which appeared pathological and was the first to make a flap. Killian 313 allowed the oral wound to close without sutures. Finally, Denker 805 resects entirely the anterior wall into the pyriform aperture (Fig. 104).

^{315.} Desault: Œuvres Chirurg., p. 156, vol. 2, 1802. 316. Kuster: Ueber die Grundsätze der Behandl. von Eiterung in starrwandigen Höhlen, etc. Deutsch. med. Woch., S. 235, 1889. 317. Jansen: Zur Eröffnung der Nebenhöhlen der Nase bei chronischer Eiterung. Arch. f. Lary., Bd. 1, S. 135, 1894. 318. Boenninghaus: Die Resection d. facialen u. d. nasalen Wand. d. Kieferhöhle mit Einstulpung von Nasenschleimhaut, etc. Arch. f. Lary., Bd. 6, S. 213, 1897. 319. Lothrop (303) apparently made but a small opening into the nose. 320. Hajek: Ueber die Radikaloper. u. ihre Indikationen bei chron. Empyem. d. Kieferhöhle. Wiener klin. Rundschau, No. 4, 1902. 321. Killian: Bemerkungen zur Radikaloperation chronischer Kiefer und Stirnhöhleneiterungen. Verh. d. Ver. südd. Lary., S. 22, 1904.

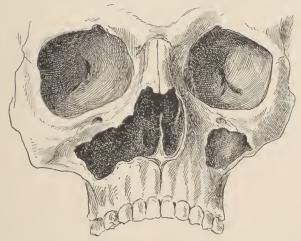

Fig. 105.—Completed Denker and Caldwell-Luc operations on skull. Denker on right. Caldwell-Luc on left.

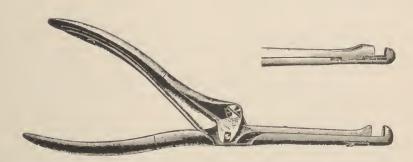

Fig. 106.—Hajek-Claus bone forceps for creating an opening between the maxillary sinus and nose.



Results and Untoward Sequelæ of the Radical Operations.³²²—The statistics of twelve operators show that in 297 cases 268 were completely and permanently healed. Several had recurrences, owing to insufficient curettage or to diseased areas which had been overlooked. On the whole, the Denker modification gave better results than the Caldwell-Luc.

My own statistics would show that either method thoroughly done gives equally good results. As a routine procedure I prefer the Caldwell-Luc as it preserves more of the bony structure of the face although the Denker is quicker and more easily accomplished. The results with either method should be satisfactory if one removes only the diseased mucosa but that very thoroughly using the little finger to search out all areas of velvety tissue, and securing a sufficiently large opening into the nose for aëration and drainage.

Untoward Sequelæ: Very few cases have been reported in which the convalescence has not been rapid and uneventful. Phlegmonous swelling of the cheek due to the stitches may occur, and demands removal of the sutures. Neuralgia in the infraorbital region has been reported,³²³ which can be caused by injury to the nerve during the operation or postoperative involvements of the nerve in the scar tissue. Anæthesia of the cheek is frequently observed, and usually disappears in a few weeks. Shenosis of the tear-duct with epiphora should theoretically happen with great frequency, although but three cases have been reported, to which the author can add another.³²⁴

Permanent fistulas into the mouth have been noted, but are usually so small that food cannot penetrate into the sinus. These can be prevented by procuring good apposition of the wound edges and not removing too much bone toward the alveolar process. Osteomyelitis of the superior maxillary has followed three times. One case recovered,³²⁵ while two died, as the process spread^{326,327} by continuity until the entire skull was involved.

^{322.} Boenninghaus: Handbuch du spec, chirurg, des Ohres., etc., Bd. 3, Lief 1-2, S. 128, 1911. 323. Killian: Schlussatz zu "Bemerkungen zur Radikaloperation chronischer Kiefer und Stirnhöhleneiterungen." Verh. süddeutsch Lary., S. 33, 1904. 324. Koffler: Dakryoeystitis chron. purulenta. Mon. f. Ohrenhk., S. 356, 1910. 325. Lubet-Barbon u. Furet: Osteomyelite du Maxillaire superieur avec ethmoidite et Empyeme du Sinus. Ann. d. Mal. de l'Orielle, Bd. 2, p. 209, 1905. 326. Thomson: Sinusite Frontale deux cas de Mort post operatoire. Ann. d. mal de l'Orielle, Bd. 2, p. 409, 1905. 327. Claoue: Osteomyelite Cranienne envahissante consecutive a une sinusite Fronto-Maxillaire. Ann. d. mal. de l'Orielle, —Bd. 1, p. 381, 1906.

Immediate and Ultimate Effects of the Radical Operation on the Maxillary Sinus.—Œdema and swelling of the face on the operated side begin to make their appearance a few hours after the operation and persist in varying intensity for four or five days to two or three weeks. As a general rule, they should gradually diminish, and at the end of ten days have practically disappeared. The incision in the canine fossa, if no sutures are used, does not seem to close at once in its entirety, but rather heal from the extremities, and it is possible to examine the interior of the sinus by means of an ear speculum through the canine fossa for at least one week. At the end of ten days the incision should be entirely closed.

The discharge does not cease at once, but continues rather profusely while the packing remains in place. After the gauze is removed it still continues for weeks, gradually assuming a change in consistency and intensity. At first sanguino-purulent, it soon becomes serosanguineous and finally mucoid, gradually becoming less and less until it ceases altogether. It must be remembered, however, that on every attack of acute coryza the discharge becomes thicker and more profuse, simulating a recurrence of the disease. This will occur until complete regeneration of the mucosa has taken place within the antrum. If the secretion continues to be fœtid after the gauze has been removed, it is very significant that the empyema was of dental origin and a diseased root has been overlooked. A piece of gauze which has failed to come away with the packing can also cause this condition.

The ultimate internal condition of the sinus depends upon the extent of the mucosa removed during the operation. If only a comparatively small part has been destroyed we can confidently expect regeneration over the denuded areas soon to take place. If, on the other hand, two-thirds or more has been removed with the curette, it will take months before the bone becomes covered, and in the meanwhile secretion will be continuous. In any event, the ciliated epithelium is replaced by the squamous type.

When the mucosa has been completely removed the cavity may become filled with fibrous connective tissue, which gradually becomes ossified. I have been able to prove this to my own satisfaction by making a small opening in the canine fossa of two patients for a suspected recurrence who had been operated upon several years previously. In both instances the antra were closed with spongy bone and healthy, the disease lying in the ethmoid cells.

PART III.

FRONTAL SINUS.

ANATOMY,328 329

The frontal sinus, lying in the ascending ramus of the frontal bone, takes the shape of a pyramid, with the base lying inferiorly. (Fig. 107.) It possesses three walls: an inferior, a posterior, and an anterior. As the sinus assumes such a variety of sizes and shapes, for the purpose of comparison we will accept the arbitrarily-chosen



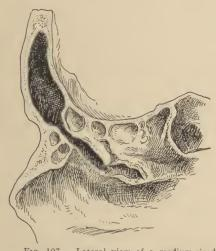

Fig. 107. — Lateral view of a medium-sized frontal sinus with direct passage into the hiatus semilunaris.

· normal frontal sinus as suggested by Hajek. (Fig. 108.) We will thus assume that the normal sinus extends from the median line to the supra-orbital, notch, and from this point by a concave line back to the median line.*

This may vary from complete absence of the sinus330 to its spreading to extensive proportions; 330a thus it may extend laterally to the superior orbital process of the malar bone (Fig. 109), or superiorly to a point high up on the vertex (Fig. 110)³³¹ or posteriorly to the lesser wings of the sphenoid (Fig. 111). The shape

may be regular (Fig. 112), but it is usually extremely inclined to the opposite (Fig. 113), assuming all sorts of fantastic forms and directions, depending upon the amount of reabsorption the bone has undergone. It apparently is quite independent of its fellow on the opposite side, as one side may be fully developed, while the opposite

bone. (For substantiation of this statement see anomalies of ethmoid.)

^{328.} Lothrop: Anatomy and Surg ry of the Frontal Sinus. Ann. of Surg., vol. 28, p. 611, 1898. 329. Mosher: Anatomy of Frontal Sinus. Laryngoscope, p. 830, 1904. 330. Total absence of the sinus on both sides occurred in 3.7 per cent. of 200 specimens (Oppikofer, Arch. f. Lary., Bd. 19, 1907), and in 5 per cent. of 1200 (Onodi, Die Stirnhöhle). The frontal sinus is considered absent when no cavity is present at the junction of the orbital and squamous portions of the frontal bone. 330a. Weinberger and Purleiss report a case in which the vertical measurement was 3¾ inches and depth 2¼ inches. Case of unusually Large Frontal Sinus. Ann. Oto. Rhin. and Laryn., Sept., 1920. 331. For various measurements of the frontal sinus, see Onodi, Archives f. Laryn., Bd. 14, S. 375, 1903.

*Morphologically, this cavity is but a prolongation from the anterior ethmoid laby rinth which has hollowed out the diploic structure of the ascending ramus of the frontal bone. (For substantiation of this statement see anomalies of ethmoid.)

side practically fails (Fig. 114); indeed, the two sides are never exactly similar. The left side is usually larger than the right.

It has been stated that reliable conclusions of the extent of

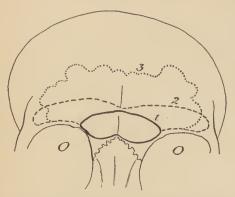

Fig. 108.—Diagrammatic representation of the form and extent of the frontal sinus. (After Hajek.)

1. Moderate size. 2. Large sinus reaching laterally to the malar attachment. 3. Large sinus reaching high up in the frontal bone.

this sinus can be drawn from the prominence of the superciliary ridges.³³² This, however, has been shown to be unreliable by the investigations of recent years.^{333, 334}

The two sinuses are separated by a bony septum which, like the crista galli, may be considered a direct upward extension of the nasal septum. The relative size and shape of the sinuses depend much upon the position of this septum, as it is capable of showing great

deviations at the expense of the cavity toward which the deviation occurs (Fig. 115). Complete absence of the septum never occurs,

although one sinus may occupy the entire frontal region. In these cases but one opening into the nose is present.

Tilley ³⁵⁴ has shown the extremes of deviation which this septum may assume. This is sometimes so marked that one sinus overlaps the other (Fig. 110). The importance of this formation, from a surgical stand-point, cannot be over-estimated, for should one open the anterior wall above the superciliary ridges, this condition being present, he would penetrate into the opposite sinus.

The septum, however, is practically always constant in



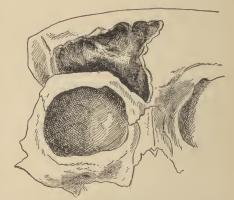

Fig. 109.—Extreme lateral extension of the frontal sinus into the malar bone.

one position, namely, at its origin directly behind the articulation of the nasal bones. At this point it is straight and situated in the median line, and, should a deviation occur, it takes place above this point.

^{332.} Dalla Rosa: Physiologische Anatomie des Menschen, 1898. 333. Zuckerkandl: Anatomie der Nase, Bd. 1, S. 325, 1893. 334. Tilley: An Investigation of the Frontal Sinus in 120 Skulls. Lancet, Vol. 2, p. 866, 1896.

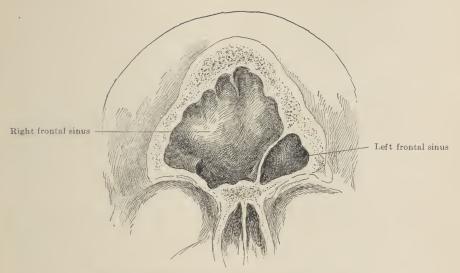

Fig. 110.—Extreme superior extension of the right frontal sinus.

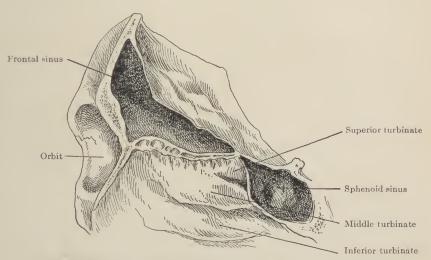

Fig. 111.—Extension of frontal sinus posteriorly into lesser wings of sphenoid.

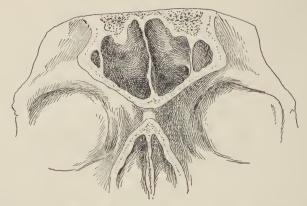

Fig. 112.—Right and left frontal sinuses of the same size and conformation. Septum in median line.

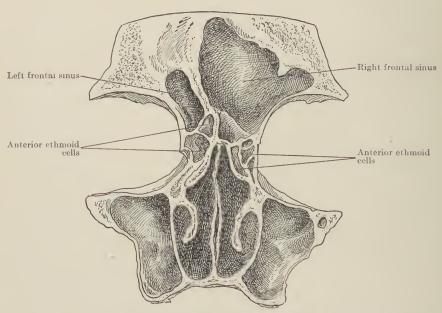

Fig. 113.—Asymmetry of frontal sinuses.

The boundaries of the normal sinus would then be: in front by the supra-orbital portion of the frontal bone, behind by the cerebral wall, and below by the orbital plate of the same bone.

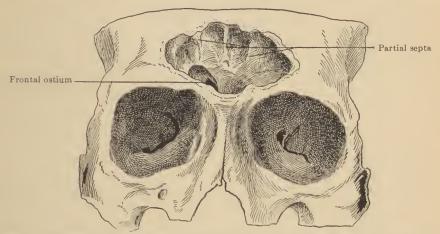

Fig. 114.—Absence of left frontal sinus. Right sinus occupies entire frontal region. One frontal ostium on right.

The inferior wall or base is not flat, but is the shape of a small inverted pyramid, with an ostium at the apex. (Fig. 107.) This aperture is known as the ostium of the frontal sinus.

THICKNESS OF WALLS.

Such a degree of difference as was seen in the maxillary sinus is not present in this cavity; however, a slight inequality in their

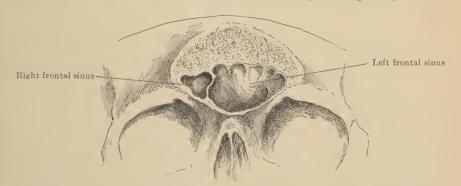

FIG. 115.—Irregularity of frontal sinuses due to extreme deflection of the septum towards the right.

structure exists. The anterior wall is composed of cancellated bone tissue and varies in thickness from 1/16 to 5% of an inch, the heaviest portion being directly over the superciliary ridges.

The posterior wall is much thinner, rarely exceeding 1/16 of an inch; however, it is composed entirely of compact bone tissue, which somewhat compensates for its lack of bulk. This structure forms part of the wall of the anterior cranial fossa and is in contact with the frontal lobe of the brain. The inferior or orbital wall is the thinnest, and at its anterior and internal junction, directly inside of the orbital ridge, seems to show a decided tendency towards thinness,* for at this point swelling and bulging outward of the bone occur in some cases of chronic frontal sinusitis.³³⁵

DEHISCENCE OF THE WALLS.

Defects in the osseous structure have been found in every wall, including that of the septum, and may be congenital or due to trauma, 335 pathological changes, or senile atrophy. 336 The most frequent part affected appears to be the orbital. Zucker-kandl 337 reports several cases of dehiscence in the orbital plate; these were covered with mucous membrane and periosteum, the defect being only apparent in the bone; and Gerber 338 and Onodi have made similar observations. The anterior wall directly above the centre of the eyebrow seems to be a point of predilection, as defect in the bone at this place has also been reported by the above-mentioned authorities.

Congenital defects in the osseous formation of the posterior or cerebral wall have been reported by numerous observers.³³⁹ Dehiscence in the septum so that the two sinuses communicate has been demonstrated by Killian,³⁴⁰ and Menzel.³⁴¹ Hajek is inclined to believe that these perforations are pathological.

INTERIOR OF SINUS.

The interior of the cavity is usually not smooth, but shows various irregularities, particularly at the junction of the posterior and inferior walls. Partial septa hiding great recesses are often seen (Fig. 116), sometimes making the sinus appear to be

^{*} This was shown to be more apparent than real, the swelling often being due to the infection of the emissary veins, which are particularly numerous at this point.

^{335.} Gerber: Die Komplikationen der Stirnhöhlenentzundung, S. 65, 1909. 336. Onodi: Die Dehiscenzen der Nebenhöhlen der Nase. Arch. f. Lary., Bd. 15, S. 62, 1903. 337. Zuckerkandl: Anatomie der Nase, Bd. 1, S. 354, 1893. 338. Gerber (335), S. 152. 339. Cisneros, Jacques, Mouret, Castex: Cited by Gerber. S. 151, 1909. 340. Killian: Ueber communicierende Stirnhöhlen. Munch. med. Woch., Bd. 44, S. 962, 1897. 341. Menzel: Nebenhöhlenanamolien. Mon. f. Ohrenhk., S. 415, 1905.

double.³⁴² According to Sieur and Jacob,³⁴³ these partial septa have two seats of predilection: (1) the junction of the anterior and posterior walls (commonest); (2) the beginning of the orbital prolongation. Long, finger-like projections, reaching high

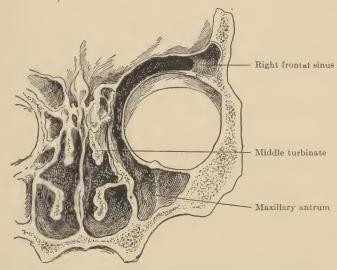

Fig. 116.—Extreme lateral extension of frontal sinus. Direct connection with antrum.



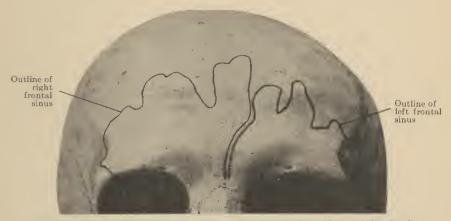

Fig. 117.—Frontal sinus sending projections high up into the frontal bone. (After Onodi.)

up on the forehead or laterally toward the temple, are by no means uncommon. (Fig. 117.) It is the residue in these recesses that often cause recurrence after a radical operation. (See Operation.)

^{342.} M. H. Cryer: Some Variations of the Frontal Sinus. Journ. Am. Med. Assn., p. 284, 1907. 343. Sieur and Jacob: Fosses Nasales et leur Sinus, Paris, p. 409, 1901.

Cases have been reported from time to time in which these septa have been complete, thereby forming an enclosed cell within the frontal sinus which was isolated.³⁴⁴

Hartmann,³⁴⁵ on the other hand, claims that, embryologically, it is impossible for any isolated cell to form within the nasal sinuses, which would seem to be entirely correct, even though Boege ³⁴⁶ and Gerber ³⁴⁷ combat this assertion.

Another form of ridge which sometimes occurs on the posterior medial surface is one which is caused by a prolongation of the olfactory fissure, and has been termed by Boenninghaus 3478 as the dangerous area.



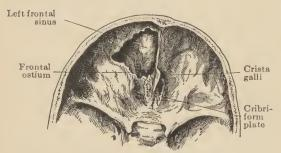

Fig. 118.—Left frontal sinus opened from above, showing relative position of ostium.

It can only occur when the interfrontal septum is deviated posteriorly, thereby allowing the concave extremity of the olfactory fissure to project into the frontal sinus in the form of a small vertical ridge. During an

operation the dura is almost certain to be exposed and meningitis result.

The frontal ostium is not constant as regards position, for it may be found in the following localities: 348 349

- 1. At the superior extremity of the infundibulum.
- 2. Anterior and superior to the hiatus semilunaris.
- 3. On the roof of the middle nasal passage, at the insertion of the middle turbinate. These are only the usual situations of this structure. Anomalies occur with great frequency, as it is even not uncommon to see the frontal sinus empty into an anterior ethmoid cell (Fig. 119). Onodi ²⁵⁰ reports the occurrence of a double nasofrontal duet.

This ostium may empty directly into the nose or into an enclosed duct which leads into the nose (ductus nasofrontalis). In the latter instance we must pass through two ostia before entering the sinus, first the nasal ostium, then the frontal. The ductus

^{344.} Vaeher: Bul. et mem. de la Societe Francaise d'otologie, 1906. 345. Hartman: Anatomie der Stirnhöhle, Taf. iv, Wiesbaden, 1900. 346. Boege: Anatomie der Stirnhöhle, S. 23, 1902. Dissert. Königsberg. 347. Gerber: Komplikationen der Stirnhöhlen, S. 158, 1909. 347a. Boenninghaus: Handbueh der Specialten Chirurgie des Ohres, etc., Bd. 3, S. 159, 1912. 348. Heyman and Ritter: Zeit. f. Rhin., Bd. 1, 1909, for an exhaustive treatise on the ostium frontale. 349. Wilson: Variations of the Ostium Frontale. Trans. Am. Laryn. Assn., p. 178, 1908. 350. Onodi: Die Stirnhöhle, S. 13–71, 1909.

nasofrontalis is not present in every instance, but is formed as follows:

The anterior inferior extremity of the frontal sinus is constructed by the impingement of the anterior superior nasal spine

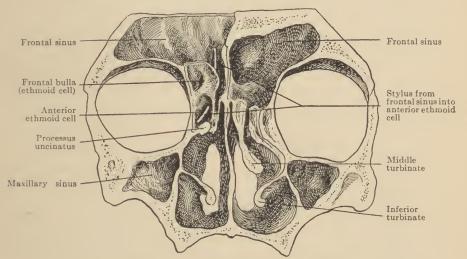

Fig. 119.—Direct communication of the frontal sinus with an anterior ethmoid cell.

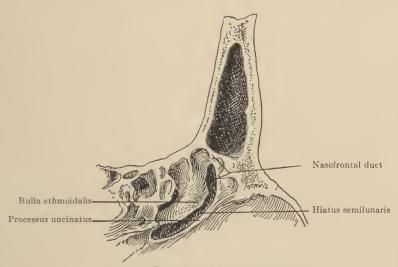

Fig. 120.—Formation of ductus nasofrontalis.

which helps form the frontal ostium (Fig. 20). The ethmoidal bulla is usually situated several millimetres posterior to this structure, thereby allowing the infundibulum to expand; however, when the bulla ethmoidalis lies anterior to its normal position, instead of the infundibulum being wide it is narrowed into a duct which is closed laterally by the anterior attachment of the middle turbinate. (Fig. 120.) This duct (nasofrontal), therefore, has two ostia, a nasal and a frontal, and is situated at the superior end of the hiatus semilunaris—in fact, is a continuation of this structure into the frontal sinus. (Fig. 121.) Its length is variable (½ to ½ inch), depending upon the encroachment of the eth-

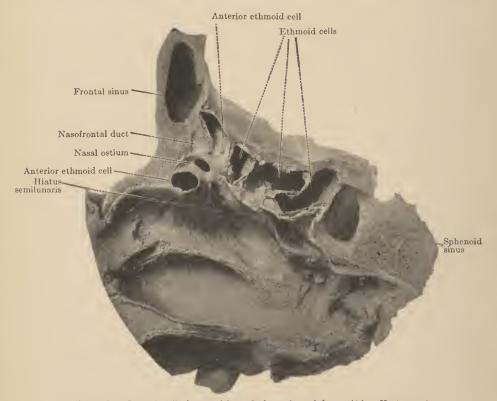

Fig. 121.—Lateral wall of nose with marked nasofrontal duct. (After Hartmann.)

moidal bulla. The boundaries of this structure would then be: anteriorly, uncinate process, agger nasi, and superior nasal spine; posteriorly, lamella of bulla ethmoidalis; internally, anterior attachment of middle turbinate; externally, lamina papyracea.

RELATION OF THE HIATUS SEMILUNARIS TO THE FRONTAL SINUS.

This structure usually lies directly below the frontal ostium and forms a direct continuation of the sinus duct into the middle nasal passage. The hiatus assumes two different anatomical formations: (1) direct method of emptying; (2) indirect method.³⁵¹

1. By direct method is meant that the hiatus leads directly into the ostium of the frontal sinus without the intervention of any anatomical hindrance. (Fig. 122.) 2. The indirect method presupposes the presence of an infundibular cell situated in the hiatus, so that it forms a blind ending to this structure, the frontal ostium being situated farther above. (Fig. 123.)

The indirect method is by far the commonest, and is not, as Hajek **2 says, the atypical formation. In 176 specimens (including the Cryer collection) examined by the author the indirect method or the presence of an infundibular cell was found in 174 cases.

RELATION OF THE FRONTAL SINUS TO THE ETHMOID LABYRINTH.

As embryologically the frontal sinus is merely an offshoot from the ethmoid labyrinth, it naturally follows that this rela-

tion must be a most intimate one. In the disarticulated frontal bone the frontal sinus appears merely as a cavity divided by a septum. (Fig. 124.) The ethmoid closes in these apertures from below, thereby forming the floor of the frontal sinus. (Fig. 125.) It will thus be seen that the floor of the sinus is in reality a portion of the ethmoid capsule. Considering these formations, it readily will be observed that any anomalous formation in the anterior ethmoid labyrinth will exercise no little influence in the configuration of the normal drainage passages of the frontal sinus. At that place

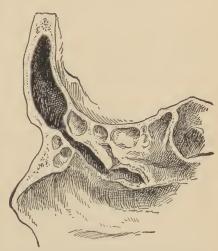

Fig. 122.—Lateral view of a medium-sized frontal sinus with direct passage into the hiatus semilunaris.

where the frontal ostium leads into the nose one of two conditions is usually present: (1) an ethmoid cell lies between the ostium and the lamella of the bulla; or (2) a second ostium is present which leads into an orbital ethmoidal cell.

This cell has frequently been described as a double frontal sinus, 210 but in reality it is only a prolongation of the ethmoid proper, in spite of its being

^{351.} Killian: Die Stirnhöhle. Heymann's Handbuch, vol. 2, S. 1106, 1900. 352. Hajek: Lehrbuch, S. 163, 1909.

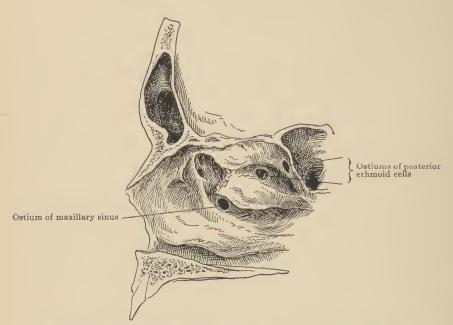

Fig. 123.—Lateral wall of nose with anterior portion of middle turbinate removed.

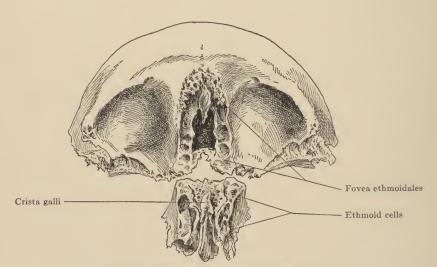

Fig. 124.—Frontal bone and ethmoid capsule disarticulated.

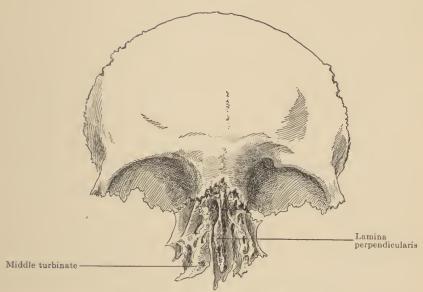

Fig. 125.—Frontal bone and ethmoid capsule in place.

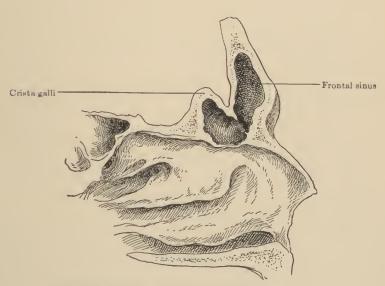

Fig. 125a.—Prolongation of frontal sinus into crista galli.

situated in the frontal bone. Certain authors^{533,354} have reported or demonstrated cases where cells existed over the orbit but had no ostiums into the nose. All these communicated with the frontal sinus and must be considered merely prolongations of, or adjuncts to, this cavity. A backward prolongation may occupy a portion of the crista galli (Fig. 125a).

The actual relation of the frontal to the ethmoid sinus depends upon the position of the ethmoidal bulla. When this structure lies far forward the relation is very intimate, and *vice versa*, (See Anatomy of Ethmoid.)

BULLA FRONTALIS.

A frontal bulla is nothing more than a ballooning upward of an ethmoid cell into the floor of the frontal sinus. It possesses an individual ostium, and is in no way connected with the sinus into which it penetrates. The ostium of the frontal sinus lies to one side of this structure. The frontal bulla is formed in one of three ways: 1. The lamella of the ethmoid bulla may extend upward into the frontal sinus, thus causing a bulging on its posterior inferior wall. 2. An infundibular cell may push its way upward into the frontal sinus. 3. Lamella of uncinate process may continue upward and insert on posterior sinus wall. (See Ethmoid.)

Mucosa of Sinus, Blood Supply.

The mucous membrane is quite similar to that of the other accessory cavities, being exceedingly thin, varying from 22 to $37 \,\mathrm{m.m.}^{354a}$ and adherent to the bone. Mucous glands are even more sparcely met with than in the maxillary. The blood supply is through the ostium from branches of the spheno-palatine. The venous circulation anastomoses in several directions: (a) externally into facial vein; (b) internally into the nose; (c) posteriorly into dura; (d) internally into the orbit. This fact must be continually borne in mind when impending complications threaten.

SOUNDING THE FRONTAL SINUS. 355

If a sound be bent at the end two centimetres perpendicularly and introduced into the semilunar hiatus, and if it disappears until the bend rests on the anterior attachment of the middle tur-

^{353.} Mouret: Rapports de l'apophyse unciform avec les cellules ethmoidales, etc. Revue hebd. de Laryng., T. 22, p. 481, 1902. 354. Freudenthal: Nouvele contribution a l'operation Radicale de la sinusite Frontale. Arch. Intern. de Laryn.. T. 20, p. 761, 1905. 354a. Caliceti: The Mucous Membrane of the Frontal and Sphenoid Sinuses. Ref. Int. Med. and Surg. Survey, Rhino-Laryngology, May, 1921, 8c-242. 355. Jurasz (Ueber die Sondierung der Stirnbeinhöhle, Berlin klin. Woch., Bd. 24, S. 32, 1887) was the first rhinologist to scientifically probe the frontal sinus on the living.

binate, the end of the sound is in one of three places: (1) frontal sinus; (2) orbital ethmoid cell; (3) frontal bulla.

A fourth place might be added—the cranial cavity. We will, however, leave this out of all consideration, as to penetrate into the brain the probe must be on the inside of the middle turbinate in order to strike the cribriform plate. As we have seen, the fovea ethmoidalis of the frontal bone completely covers the ethmoid capsule, and it would require an unwarranted degree of force to make any impression on the comparatively solid bone of these structures, especially if one uses the very flexible sound designated for sounding the sinuses.

TECHNIQUE OF SOUNDING THE FRONTAL SINUS. 356

The sound is bent in the manner described above (Fig. 126), and, after thorough cocainization, is introduced under the anterior third of the middle turbinate.



Fig. 126.—Sound bent for frontal sinus.

In the vast majority of instances this portion of the turbinate must be removed on account of the various anatomical difficulties which are encountered. After this structure has been removed, the sinus may be reached in over 95 per

cent. of all cases, due allowance being made for pathological conditions (polyps, hypertrophies, etc.).

The point of the instrument is worked behind the tip of the uncinate process, and by a gentle forward and upward motion endeavor is made to slide it through the nasofrontal passages into the sinus.

At the first attempt the entrance of the sound will probably be arrested by the end becoming caught in the infundibular cell, which is almost always present. Under these circumstances it will be necessary to slightly withdraw the instrument and endeavor to guide the point in a more median direction, thereby gliding over the obstruction. If this does not succeed, the sound must be entirely withdrawn, the point bent toward the septum, and the sounding again attempted. This will usually suffice. If, however, success is still unattained, we must either again remove the sound and make a different bending or postpone the effort until further resolution of the inflamed parts occurs.*

^{356.} Wells: On Sounding and Irrigating the Frontal Sinus through the Natural Opening. Laryngoscope, Vol. 10, p. 262, 1901.

^{*} The hemorrhage directly following the removal of the middle turbinate, while not severe, is often sufficient to obliterate the landmarks so as often to make sounding impossible. Under these circumstances further attempts must be postponed until bleeding has ceased.

When the sounding has miscarried with the instrument bent in the usual manner success is often attained by bending the sound more in the arc of a smaller circle. In the first instance the sound should be lifted into the cavity; in the latter, slid in, as it were.

For one unaccustomed to sounding the sinus, the great tendency is to direct the point toward the orbit and endeavor to push through in this direction. If one pauses to consider, it will immediately be seen that the infundibular cells prevent passage by this manipulation, and that it is attended with great danger of rupture to the orbital plate (which is of tissue-paper thickness in this locality) and penetration of the orbital cavity.

Under no circumstances should the slightest force be used—at least, no more than is necessary to introduce a like instrument into an ordinary unobstructed cavity.³⁵⁷

It has previously been mentioned that when the sound disappears up to the curve the point is either in the frontal sinus, an

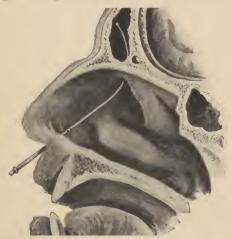

Fig. 127.—Sounding the frontal sinus after removal of the anterior portion of the middle turbinate.

orbital cell, or into a frontal bulla. How, then, can we judge into which of these structures the sound has penetrated? If it is in the frontal sinus the handle will be resting perfectly flat on the lips. A turning of this handle, causing free external rotation of the lips, denotes that it has penetrated into a cavity not in the median line, therefore an orbital cell. If a frontal bulla is present, the penetration will not be so deep as in the other cavities, as these

structures rarely attain any great size. A reliable indication for the depth to which the sound has penetrated is to measure with the thumb and index-finger on the staff of the instrument, then withdraw it and compare the distance by placing it against the external side of the nose of the patient. (Fig. 128.) In this way one can note precisely where the point of the instrument has penetrated.

NATURAL DIFFICULTIES ENCOUNTERED IN SOUNDING THE FRONTAL SINUS.

These will be considered in their order of occurrence.

1. Position of the middle turbinate: When this structure lies

^{357.} Perforations of the posterior wall and the lamina cribrosa (Mermod, Ann. des de l'orielle, Tome 22, 1896) have occurred with fatal results.

close to the lateral wall of the nose, or is rolled in or swollen, the removal of the anterior third is indicated.

Uffenorde ³⁵⁸ has recently advocated the infraction of this turbinate (first suggested by Killian) in suspected cases, thus avoiding any surgical procedure which ultimately might prove to have been unnecessary. He claims to have been able to introduce a sound into the frontal sinus after this manipulation as readily as when the turbinate was absent. The author has also found this to be extremely practicable.

2. Approximation of the bulla toward the uncinate process: A glance at Fig. 174 will show at once that with such conformation a

sound could not be made to penetrate the natural passages into the frontal sinus.

- 3. Abnormally wide uncinate process (Fig. 129): When the lip of the uncinate process is very prominent, the infundibulum must lie that much deeper in the hiatus semilunaris. Under these circumstances the end of the sound will find difficulty in properly engaging itself in the right direction to penetrate the frontal ostium.
- 4. Presence of supernumerary infundibular cells (Fig. 130): The tip of the sound often catches in these cavities, thus adding to the normal difficulties of sounding.
- 5. Presence of nasofrontal duct (Fig. 121): While the contour of the sound may ordinarily be proper, in the presence of such a



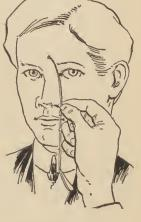

Fig. 128—Measuring the distance the sound has penetrated against the side of the patient's nose.

duct the tip may impinge on the sides and prohibit further ingress.

- 6. Presence of a frontal bulla (Fig. 131): If the end of the sound catches in one of these structures further introduction is, of course, impossible.
- 7. Deflection of nasal septum: In the event of a deflected septum so marked that it is impossible to introduce the sound even in the frontal region it will be necessary, particularly in urgent cases, to perform a preliminary submucous resection.

Complications arising during sounding the frontal sinus:

1. Fracture of the lamella of ethmoid or infundibular cells. As these structures are exceedingly thin, this frequently occurs, but fortunately has no importance unless the fractured plate of bone becomes implanted in the drainage passage in such a manner as to partially or entirely occlude it.

2. Fracture or perforation of the lamina papyracea. This accident is not an uncommon one, but is inexcusable. Fortunately it is followed by little disturbance unless infection has been carried into the orbit, under which circumstances a phlegmonous inflammation can readily be excited.

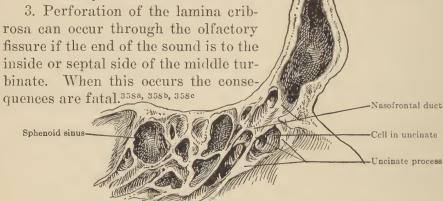

Fig. 129.—Anterior ethmoid cell situated beneath the uncinate process.

ACUTE INFLAMMATION: ÆTIOLOGY.

Generally speaking, what applies to one sinus is equally applicable to another, so far as the atiology is concerned. Regarding the frontal, however, individual points may be emphasized. Pre-

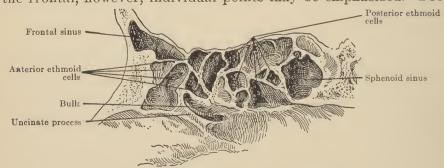

Fig. 130.—Extension of entire ethmoidal labyrinth.

supposing that a general inflammation of the sinus mucosa had gone before, the anatomical configuration of the nose is largely responsible as to whether the mucous lining of the frontal sinus becomes subsequently infected rather than that of the other accessory cavities. If the structures entering into its drainage passages are favorably situated to insure a patulous opening of sufficient size, even though swelling incidental to inflammation occurred, we should naturally expect this sinus to react physio-

³⁵⁸a. Mermod: Lepto-meningite, etc. Archiv.internat.f. Laryng., p. 50, T. 20, 1905. 358b. Weigert; Verh. d. Ver. Süddeutsch Lar., S. 48, 1895. 358c. Ingals: Commun. to Gerber. Cit. in Komp. d. Stirnhöhlen, S. 411.

logically, at least, in the same manner and degree as its fellows. Many factors, however, influence this cavity which do not affect the others. We must recollect that the frontal ostium often empties into a narrow tube (ductus nasofrontalis), while the others have their outlets situated directly in one of the nasal passages. The nasofrontal duct is susceptible to occlusion by swelling of the anterior portion of the middle turbinate, thus offering a more or less impermeable barrier to the outflow of exudate.

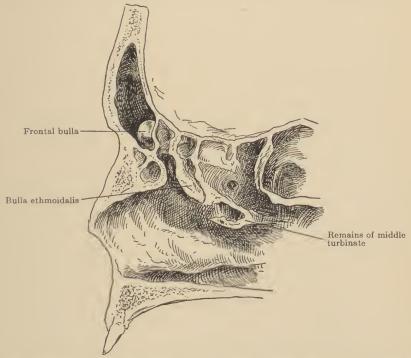

Fig. 131.—Lateral wall of nose with middle turbinate removed. Frontal bulla in floor of frontal sinus.

Deviation of the septum exercises no little secondary influence in this respect from the mere mechanical obstruction of the middle nasal passage, which is doubly emphasized when inflammation sets in on that side.

It would seem that in almost every case of frontal sinusitis deviation of the septum toward the affected side is observed. This is particularly noticeable when an attempt to sound the sinus is made. One cannot attribute this solely to chance, therefore this condition must be an important ætiological factor in the causation of frontal sinusitis. The maxillary sinus cannot be affected to such a degree, because the secretion, after its exit from the ostium, has the chance to flow in any direction, forward, backward, and downward; with the frontal the purulent material must find its way downward until it emerges from the nasofrontal duct.

It must also be remembered that direct primary infection of the sinus mucosa is not necessary to set up inflammation within the sinus. This can be accomplished by inflammatory approximation of the mucosa outside of the sinus leading to the ostium, thereby preventing the ingress and egress of air. The negative pressure thus occasioned, by its sucking action causes the mucous lining to react in no uncertain manner, giving rise to serious inflammation (if no infection occurs) and to purulent inflammation should pathogenic organisms be present. (See Pathology of Acute Frontal Sinusitis.)

Regarding infection from other sinuses, it is, of course, impossible for secretion to flow upward, and the theory of Luc that in lavage of the maxillary sinus the inflammatory products are forced up into the frontal sinus has been successfully contro-verted by Menzel;²⁶⁹ yet another possibility for the infection of a higher sinus by lower lying cavities remains, *i.e.*, by contiguity. In purulent inflammation of the maxillary sinus the continually-forming pus constantly exudes from the normal ostium. As a result of this continual irritation the mucosa around the orifice becomes affected. The infection creeps along the infundibulum to the ethmoidal cells and thence to the frontal sinus.

Presence of foreign bodies in the nose particularly if lodged near the hiatus semilunaris may readily set up an infection which spreads to the mucosa of the frontal sinus. Tampons are especially to be watched while in this region.^{358d}

PATHOLOGY.

The mucous of the frontal sinus differs but little from that of its fellows, and may be regarded as a continuation of the mucous membrane of the nose. During the severer forms of acute coryza it is always co-affected with the later, regeneration occurring simultaneously in both. When for any reason the inflammation persists in the sinus it may take on one of several characters.

Acute Catarrhal.—The sinus mucosa enlarges many times through edema, and, if the irritation be continued, may so seriously encroach upon the lumen of the sinus as to practically obliterate the cavity. The surface is sometimes smooth, sometimes uneven from localized polypoid swellings. Small punctiform hemorrhages are often seen in localized areas. These later may be the initial spots of osseous involvement, and are particularly common directly above the frontal ostium. The general color of the mucosa

³⁵⁸d. Rusconi: Frontal Sinusitis from tampon in nose eighteen years. Ref. Cent. f. Laryng., p. 51, Feb., 1920.

is pale, slightly hyperæmic, or a yellowish-brown. Occasionally an area of marked hyperæmia is present.

Microscopical.—The cilia appear absent in parts, but upon the whole are fairly well retained. The superficial glands are enlarged. The mucosa is enormously thickened, owing to the extensive ædematous infiltration. Some round-cell infiltration is present in the stroma, but particularly around the blood-vessels. The deeper layers appear but little involved. (Plate 2a.)

Acute Purulent.—The acute purulent inflammation principally affects the superficial layer of the mucosa, while in chronic disease all of the layers of the mucosa undergo pathological changes.³⁵⁹ The mucosa is diffusely hyperæmic, swollen, and covered with a greater or lesser amount of purulent secretion. If the secretion is thin, no exudate may be present, owing to the drainage which has occurred through the ostium.

Microscopical.—The epithelial surface shows marked papular irregularities, occasionally presenting areas of true granulation tissue. Large surfaces are present in which the cilia have become entirely lost. Round-cell infiltration is particularly marked directly below the surface, gradually shading off as the deeper layers are approached, except around the blood-vessels and glands. The secretion does not consist entirely of leucocytes, but also contains the débris of exfoliated epithelium. (Plate 3.)

Kuhnt (Fall 3) describes a case of acute gangrenous inflammation in which the mucosa was of a grayish-black discoloration, of normal thickness, loose from the underlying bone, and covered with a most putrid secretion.

DIAGNOSIS.

The accurate diagnosis of this affection usually offers no difficulties. The most prominent symptom being pain in the supraand infra-orbital region, attention is naturally drawn to this locality. The pain does not assume the character of an acute neuralgia over definite areas, but is rather indefinite and embraces, more or less, the entire frontal region, with a culminating point in and around the sinus. The character is dull, with a sense of expansion during the intervals, which quickly assumes a throbbing character that affects the whole system during the super-acute stadium.³⁶⁰ There is always a history of an acute cold, which rhinoscopic examination will substantiate by the character of the secretion which is exuding from beneath the middle turbinate. Unless there exist anatomical malformations in the

^{359.} Froning: Beiträge zur pathologischen Anatomie der Stirnhöhlenschleimhaut im Zustande der Sinusitis frontalis Purulenta. Zeit. f. Laryng., Bd. 4, H. 5, 1911. 360. Compare Coakley: Frontal Sinusitis. Ann. Otol., Rhin. and Laryng., p. 431, 1905.

lateral nasal wall or septum this symptom, viz., secretion in the middle nasal passage, is invariably present.

Deviation of the septum towards the diseased side seems to be present in many cases. As this contributes not a little towards narrowing the nasal passages, it may well be considered an ætiological factor of no little importance in predisposing to frontal sinus affection on that side. In itself it may not have been able to cause the disease, but with a concomitant infection, the drainage passages being so much encroached upon by the septal deformity, the disease may easily become stable, whereas, under normal conditions, it would have succumbed to the regenerative powers of the sinus mucosa.

Tenderness on pressure, particularly at the junction of the inferior and lateral walls, is an almost pathognomonic symptom. It is at this point that the bone is most often affected, and rupture occurs. Careful comparison with this point on the healthy side should be made, as some individuals are more sensitive than others in this locality. Redness and swelling of soft parts sometimes occur, particularly if the infection is virulent. This is the symptom described by the older writers as bulging of the anterior sinus wall, a condition which we know does not occur unless the bone has become badly affected, which, of course, necessitates the presence of a disease of some duration.

Hyperæmia of the middle nasal passage, with more or less swelling, is a constant symptom. Partial or complete occlusion of the nares is common. General disturbances are present in direct ratio to the severity of the disease, although the majority of patients do not consider them of sufficient importance to necessitate confinement to bed.

The general symptoms, unlike those associated with the chronic form, are more continuous, although super-acute exacerbations, particularly in the morning, are not uncommon. In all events, when in doubt, it is our duty to ascertain, so far as possible, the exact source of the secretion, which may be done with the cannula, followed by lavage. If the catheterization is successful and a certain quantity of inflammatory secretion is washed out, we are at least sure of our condition, *i.e.*, the frontal sinus is diseased. Sounding and catheterization should not be employed as a therapeutic measure unless absolutely necessary. (See Treatment.)

Transillumination has proved of little benefit as an adjunct to the diagnosis in acute frontal sinusitis.

Suction by means of negative pressure, when possible to ac-

complish, seems to offer considerable aid, as has been shown by some observers.^{361, 362}

As the hyperæmia of the mucosa is already excessive, theoretically, it would appear that more actual harm than benefit would result in adding to the engorgement already present but, on the other hand, the circulation may be so stimulated as to further rapid resolution. In any event, suction and negative pressure in acute sinusitis should be slowly approached and carefully applied until general experience has proven its range of usefulness in this condition.

Symptoms—Acute. Pain and headache. 363 364

It is now generally agreed that these are the most prominent symptoms of acute frontal sinusitis. They are present from the very inception of the disease, and continue, with greater or less severity, until resolution has thoroughly set in, or until the affection has become chronic. (See Pain in Chronic Form.) The seat of the pain is primarily situated in the region of the affected sinus, and later radiates over the area supplied by the supraorbital branch of the trigeminus. Should the disease continue unchecked, other collateral branches of this nerve become sympathetically affected, with the result that pain is experienced in the vertex, temporal region, or even the occiput and posterior muscles of the neck, although the latter is rare, being more a symptom of posterior sinus affections.

The character of the pain in the beginning is more a feeling of pressure and heaviness; as augmentation of the inflammation occurs, this gradually assumes the character of a true neuralgia, not only being sharp, burning, and lancinating, but dull and throbbing as well. It does not run an even course, but is subject to the utmost vagaries without any apparent reason. These remissions and exacerbations are influenced by almost every act of the individual; thus, if the patient was in a state of comparative quiet and suddenly stooped or quickly turned the head, a severe headache lasting several hours might readily occur. No matter what intensity the pain assumes, it is invariably augmented by blowing the nose, coughing, and straining at stool, or, in fact, any condition which tends to cause congestion of the head.

This explains why alcohol in any form is always followed by acute exacerbations of the headache in sinus disease. This holds good for all the accessory sinuses, but particularly the sphenoid.

^{361.} Sonderman (152): Münch. med. Woch., No. 1, 1905. 362. Mosher: Chronic Suppuration of the Frontal Sinus. Laryngoscope, p. 347, 1907. 363. Kopetzky: The Diagnostic Significance of Headache in Diseases of Nose, etc. N. Y. and Phila. Med. Journ., Dec. 2, p. 1159, 1905. 364. C. R. Holmes: Head Pains Caused by Inflammation of the Accessory Sinuses. Ohio State Med. Journ., Feb., 1906.

Sometimes the pain reaches such an intensity that the sufferer paces up and down the room holding the head between his hands, fearing that he will lose his reason. Fortunately, these acute exacerbations remit with the same celerity with which they appear, and without any apparent cause. The usual history of these cases is that, while headache is a constant symptom, the intense pain is always felt shortly after arising in the morning, and continues for one to three or four hours, remitting as suddenly as it appeared. This phenomenon may be explained in three ways.

- 1. On account of the recumbent position during the night the blood-pressure is equalized, the blood having freer access to the head. As a consequence, the already inflamed sinus mucosa becomes turgid almost to the point of bursting, the two surfaces from the anterior and posterior walls coming in close apposition, so as to fairly encroach upon one another. The lumen of the sinus is obliterated, so that little or no secretion can be present. This can only occur in the early stages of the affection, before mucopurulent or purulent secretion is established.
- 2. While the patient is in bed the ostium of the sinus is in an unfavorable position to allow the accumulating secretion to escape. This purulent collection, by its presence, irritates the mucosa, so that when the patient arises the sinus is not only full of pus but the hyperemia, if possible, is even greater, at least around the ostium. The weight of the pent-up secretion causes more venous stasis, consequently the pain is intense until relief is afforded by natural or artificial evacuation of the sinus contents.
- 3. In this condition the fault lies primarily with the drainage passages, the sinus mucosa being secondarily affected. It is met with more often in the chronic forms where permanent tissue changes have taken place, although the acute are by no means exempt. The changes are as follows: During the night the various structures comprising the drainage passages become hyperæmic and swollen to such an extent that the air changes in the frontal sinus are entirely suspended. As a consequence the blood absorbs the oxygen therein contained, the volume of CO₂ given off being in disproportion; a condition of negative pressure in the sinus results, which causes intense pain until the sinus is again aërated.⁸⁶⁵

I have been able often to produce this pain artificially in the maxillary sinus by needle puncture and by fitting on a large syringe and applying negative pressure. This will not succeed if there is free ventilation through the ostium.

A differential diagnosis of these conditions can be made. In No. 1, lavage or ventilation will not relieve the pain. Reduction of the mucosa must be accomplished by means of ice-bags before an amelioration will set in. In No. 2 lavage, or even aëration which allows the secretion to escape, will speedily cause a reaction for the better; while in No. 3 aëration alone will bring instant relief. This condition will be recognized at once by the complete absence of all secretion.

Headache from negative pressure seems to exhibit some individual peculiarities, in that it follows the course of distribution of the anterior nasal nerve, producing a headache in the orbit, frontal sinuses, and anterior portions of the nose.³⁶⁶

The eye on the diseased side seems to be peculiarly affected by the pain, particularly in the acute form. This is especially observed in the internal muscles when the patient rolls the eyeball upward and inward. Continued reading or attendance on the theatre will always intensify the prominence of this symptom, as well as cause the eye to feel larger and heavier than on the unaffected side. Mental exertion even during the quiescence of the disease will markedly aggravate the tendency toward an acute exacerbation of the headache.

TENDERNESS ON PRESSURE AND PERCUSSION.

These signs rarely fail. Sensitiveness on pressure on the pathognomonic point (the inferior wall near the inner canthus of the eye) is always present, and occasionally one is able to elicit marked tenderness over the entire anterior wall. Percussion will also bring out an area of soreness which is considerably greater than on the opposite unaffected side.

The temperament of the individual must be largely taken into account when applying these tests, as neurotic individuals have a decided tendency to over-exaggerate the symptoms brought out by these methods. Coakley ³⁶⁷ cites a case in which pain on percussion over the frontal surface of frontal bone and intense pain on pressure over the orbital plate of the frontal were present, yet on operation he found that the patient did not have any frontal sinus.

^{366.} Brawley: The Headache of Non-Suppurative Frontal Sinusitis. Laryngoscope, p. 716, 1908. 367. Coakley: Frontal Sinusitis. Ann. Otol., Rhin. and Lary., p. 431, Sept., 1905.

SECRETION.

At the commencement of the acute attack no secretion is formed. The circumstances are precisely analogous to those of an acute coryza: at first dryness, then hyperæmia, and, finally, formation of secretion. The character of the latter is at the onset thin, serous, and watery, and, of course, cannot be distinguished from that of the nasal mucosa. Mucoid, mucopurulent, and, finally, purulent secretion (sometimes streaked with blood) quickly follow in their successive stages, depending upon the intensity of the disease. As the nasal mucosa regenerates, the secretion from the frontal sinus is more and more apparent. If the disease runs its course, the secretion will retrograde in its manner of appearing; thus the final stage will terminate in the serous character of the onset. This usually requires between ten and fourteen days.

LOCALITY OF SECRETION.

In the acute form of this affection the secretion appears in the typical place, *i.e.*, between the middle turbinate and the lateral wall of the nose. This applies only when the patient is in the upright position, for while reclining it would naturally follow the law of gravity and flow in the channels of least resistance or into the nasopharynx.

The reason why the secretion appears in the typical place so much more frequently in this form than is seen in the chronic form is that hypertrophies and polyps have not as yet had time to form, consequently, with the exception of the hyperæmia, we have no obstruction to divert the flow from the natural channels.

The discharge during the acute stadium is fairly constant, and does not always show the remissions and intermissions that are so common with the chronic. If, however, it tends to diminish and the pain becomes more apparent, we can be sure that some obstruction to the outflow has occurred with no real diminution in the secretion. If, on the other hand, the pain diminishes simultaneously with the discharge, regeneration of the mucous membrane is taking place.

APPEARANCES OF THE NOSE.

Internal.—Rhinoscopic examination will show more or less swelling and hyperæmia of the general nasal mucosa, depending

upon the degree of regeneration which has occurred. If the Schneiderian membrane presents little evidences of the preceding coryza, the hyperæmia will be limited to the structures forming and contained in the middle nasal passage (uncinate process, ethmoidal bulla, and middle turbinate). Changes in the anterior extremity of the middle turbinate are constant, ranging from a hyperæmia to beginning polypoid hypertrophies. The uncinate process is also involved in this swelling, which was formerly attributed of pathologic importance in frontal sinus empyema.³⁶⁸ Generally speaking, the nares of the affected side is partially or completely occluded, so far as respiration is concerned, this being one of the chief complaints of the patient.

Post-rhinoscopic examination reveals nothing abnormal, unless the purulent discharge meets with some obstruction to the outflow from the anterior middle nasal passage. Under such circumstances it will be seen issuing into the choana over the posterior extremity of the inferior turbinate.

External.—Redness and dermatitis of the external nares are observed when the secretion is profuse, but, as these occur quite as frequently with a bad cold from the constant use of the hand-kerchief, no special import can be attributed to them.

EXTERNAL APPEARANCE OF THE SINUS.

Usually no difference can be distinguished from that of the opposite side. In rare instances, however, a condition arises at that portion of the floor of the sinus above the inner canthus of the eye. This has been described as bulging of the wall. As a matter of fact, this bulging is often more apparent than real, being due to a periostitis over this region.

Kuhnt has shown that this portion of the sinus wall contains many perforating veins which lead from the sinus mucosa to the external periosteum. During infection of the sinus cavity these vessels may carry the inflammatory products outward, depositing them at their point of exit from the cranium. I have grave doubt that actual dilatation in this locality ever occurs with acute frontal sinusitis.

DISTURBANCES IN OLFACTION.

Anosmia occurs on the affected side, which is but a natural consequence, being purely mechanical, due to the swelling of the middle turbinate against the septum, thereby occluding that por-

^{368.} Kaufman: Ueber eine typische Form von Schleimhautgeschwulst, etc. Mon. f. Ohrenhk., S. 13, 1890.

tion of the olfactory fissure which contains the sensory endings of the olfactory nerve. If sufficient space between the aforesaid structures remains, the secretion finds its way upward by capillary attraction, thereby augmenting the difficulties of the odors in finding their way to this region. Other disturbances, such as subjective cacosmia, in contradistinction to the chronic form, are rare.

General disturbances which accompany an acute infection do not differ materially in the frontal sinus from a similar condition in any of the others. I cannot recollect any one symptom which is pre-eminently associated with this cavity, and what has been said under general symptoms (p. 54) will apply here equally as well.

Prognosis.

The prognosis of acute frontal sinusitis is good, if sufficient drainage be established early in the disease. The etiological factor of complications depends far more on the interference with drainage than upon the virulence of the infection.* The position of the ostium, situated at the lowest extremity of the sinus, is an important factor in this respect, not only to allow the escape of any fluid which might be secreted but also to permit the passage of air and thorough aëration of the sinus. This is proved by the immediate relief experienced when the ostium and drainage passages are freed with evacuation and ventilation of the cavity.

The vast majority of acute frontal sinusitis heals spontaneously and practically all (95 per cent.) after free drainage has artificially been established, either through infraction of the middle turbinate or resection of its anterior third.

We must remember that the frontal sinus shows even greater tendency toward spontaneous healing than the maxillary. The resolution which occurs without artificial aid may be slower and be followed by slight permanent changes (catarrh) of the mucosa, so that during the subsequent exposures to cold and wet the patient comes to note that the "cold in the head" shows a marked predisposition to settle over the eye.

In, one might say, all of those cases in which complications occurred or which had become chronic neither of these intranasal procedures had been applied, or, if so, their application had been

^{*}This does not apply to sinus disease from internal causes, such as scarlet fever.

delayed until too late for therapeutic benefit. The more frequently acute attacks of frontal sinusitis occur, just that much more liability predominates for the disease to become chronic.

COMPLICATIONS.*

Complications occur less frequently in this form of a frontal sinusitis than in the chronic, being due more to a direct extension of the inflammatory process than to mechanical causes. The mode of transmission to neighboring parts is through phlebitis of the perforating veins. Spontaneous rupture is rare, for the reason that such an occurrence does not have time to formulate, owing to the rapidity with which the acute complications mature.

PERIOSTITIS AND OSTITIS. 369-371

These appear to be among the most frequent types of complications occurring in acute frontal sinusitis. Gerber found them to occur as often in acute as in chronic; that is, in fifty-two cases of ostitis and periostitis complicating frontal sinus disease twenty-six occurred during the primary or acute stadium. The walls most frequently affected were the orbital or inferior.

CARIES AND NECROSIS. 372-375

These affections can only be considered an advanced stage of the preceding, as ostitis and periostitis must naturally be primary to them. Gerber considers it not an uncommon occurrence to find them appearing in the course of acute frontal sinus empyema, although not so frequent as the milder affections of the bone. Such has not been the experience of the American 376 and English 377 rhinologists, as well as some of his own German colleagues.378 379

^{*} For an elaborate treatise on this subject consult Gerber. Die Komplikationen der Stirnhohlenentzundungen, 1909.

Stirnhohlenentzundungen, 1909.

369. Axenfeld: Ein Beitrag z. Path. u. Therap. der Frontalen, etc. Deutsch. med. Woch., No. 40, S. 714, 1902. 370. Schmiegelow: Einige seltenere klinische beobachtungen die Nebenhöhlen, etc. Zeit. f. Ohrenheilk., S. 293, 1903. 371. Wilson: Abscess of Frontal Sinus, with Perforations of Outer and Inner Tables. Australian Med. Gaz., Oct. 20, 1898. 372. Ingals: Empyema of Frontal Sinus. Journ. Am. Med. Assn., p. 233, July, 1901. 373. Tilley: Two Cases of Chronic Frontal Sinus Empyema, etc. Brit. Med. Journ., p. 648, Sept., 1900. 374. Castex: Sinusite frontale infectieuse, sequestres, etc. Arch. Internat. de Lary., T. 2, p. 1055, 1906. 375. Winckler: Weitere Beiträge zur Chirurgie der Nebenhöhlen, etc. Zeit. f. Ohrenhk., Bd. 40, S. 295, 1902. 376. Richards: Personal Experiences with Frontal Sinus Empyema. Am. Journl. of Med. Sciences., p. 841, 1905. 377. St. Clair Thomson: Frontal Sinusitis—Two Cases of Death after Operation. Lancet, Aug. 12th, p. 431, 1905. 378. Jansen: Zur Eröffnung der Nebenhöhlen der Nase bei chronischen Eiterung. Arch. f. Laryn., Bd. 1, S. 142, 1904. 379. Maljutin: Zur Kasuistik der Stirnhöhlenentzündung. Arch. f. Lary., Bd. 19, S. 363, 1907.

OSTEOMYELITIS.380-382

Infection of the diploë of the bone is caused by retention of an especially virulent secretion and traumatism (operative or otherwise), and occurs in two forms: circumscribed and diffuse.

Circumscribed.—This begins with ædema, pain, especially on pressure over a circumscribed portion of the sinus wall, and general systemic manifestations (fever, prostration, etc.). The pathological process gradually spreads by continuity until the boundaries of the ethmoidal capsule are reached, where it ceases. Thorough resection of the diseased bone will usually result in a cure. 382a

Diffuse.—This form knows no boundaries, but continues unabated until the entire osseous covering of the brain is affected, unless cerebral infection and death halt the progress of the disease. Operations, even though extensive, offer no bar to the progress of the infection.³⁸³

The mechanism of this infection will be better understood if one studies Fig. 132. It will be noted that these canals through the diploë of the bone serve for the transmission of large veins which carry the blood from the surrounding parts. The veins occupying these canals have their endings both externally and on the dura mater to communicate with the venous sinuses of the brain. Therefore, infection may cause not only inflammation of the bone along their tract but also a subperiosteal or extradural abscess, or both. The various sutures do not necessitate a break in the continuity of these canals, as the veins penetrate from one bone to another at the point of articulation.

When the diploë of the bone in a circumscribed portion becomes infected, sooner or later one of these canals is reached by the purulent process and the infecting micro-organisms are carried to distant points of the cranium through the blood current. If the infection is so virulent that it overcomes the natural resisting powers, a general osteomyelitis of the cranium results; otherwise, the disease manifests itself locally at the point of the original infection.

Pathology.—In an advanced case spongification of the osse-

^{380.} McKenzie, Dan.: Diffuse Osteomyelitis From Nasal Sinus Suppuration. Journ. of Laryng., Rhin. and Otol., p. 6, 1913. 381. Röpke: Ueber die Osteomyelitis des Stirnbeins, etc. Verh. s. Deutsch. Otolog. Gesell., S. 162, 1907. 382: Luc: Complications eraniennes et intracraniens des antrities frontales sup., Ann. d. Mal. de l'oreille, etc., No. 35, p. 265, 1909. 382a. Harris: Vertex Headache, Preceding and following an Operation for Frontal Sinusitis. Laryngoscope, p. 887, 1918. 383. Tilley: Fatal Case of Chronie Frontal Sinus Empyema. Lancet, Aug. 19, p. 534, 1899.

ous tissue along the line of infection is prominent. The bone is bathed in pus not only on its external but internal surface as well. The canals are filled with purulent secretion, and certain portions may have become melted together, forming intradiploic abscesses. At the external points of suppuration the veins are thrombotic.

Symptoms.—Clinical manifestations appear at the very onset of the disease. The part overlying the inflammatory process becomes ædematous and is exquisitely painful on the slightest pres-

sure. The abscess soon points and ruptures, the underlying bone appearing spongy and infiltrated with pus, sometimes throwing off sequesters. Unless the process is immediately arrested new foci of infection appear above, which also suppurate until the entire cranium is involved. (Fig. 132.)

Another form has been described in which the original focus of suppuration appears to heal, followed by secondary foci, occurring consecutively on different portions of the vertex.

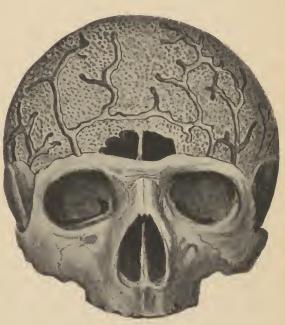

Fig. 132.—External table of skull removed, showing the canals of Breschet. (After Breschet.)

These severe infections practically always terminate mortally in general septicæmia, thrombophlebitis of one of the large intracranial veins, or meningitis.

ORBITAL COMPLICATIONS, 384, 385

When orbital complications associated with acute frontal sinusitis occur, the symptoms usually set in with violent manifestations, due to the diffuse inflammation of one or more walls. As a

^{384.} Paunz: Durch Nasenkrankheiten verursachte Augenleiden. Knapp. Arch. f. Augenheilk., S. 380, 1905. 385. Lafon: Cellulite orbitaire consecutive a un empyeme aigu du sinus frontal. La Clinique ophthal., p. 71, 1906.

result of the rapidity of this process, perforation of the walls occurs and the infectious material is quickly transported to the neighboring tissues, especially those of the eye. All varieties of orbital and ocular conditions have from time to time been reported following acute frontal empyema.

These include inflammation of orbital cellular tissue without suppuration, orbital abscess and fistula, hyperæmia of superior lid, conjunctivitis, chemosis, phlegmon of lid, infiltration of the muscles, immobilization of the bulb, exophthalmos, and even panophthalmitis.

INTRACRANIAL COMPLICATIONS.

Intracranial complications coincident with acute frontal sinusitis rarely result from an actual breaking down of the bony walls with perforation, but rather from the infection being carried to the meningeal structures through the venæ perforantes.³⁸⁶ The actual cause of the complication appears to be an especial virulence of the infecting micro-organism rather than to stagnation of the secretion in the sinus under pressure. The following conditions appear to be the most common: Subdural abscess,³⁸⁷ extradural abscess,³⁸⁹ leptomeningitis,³⁸⁸ thrombophlebitis,³⁹⁰ and brain abscess.³⁹¹

TREATMENT.

The treatment to be instituted when a patient presents himself with acute frontal sinusitis will depend upon what phase the affection has assumed. If threatening symptoms of stagnation prevail, naturally a much more energetic course of treatment must be applied than under ordinary conditions. We shall, however, consider the affection from the case which is usually met with in private practice.

Patients seldom individualize the frontal sinus as the seat of the disease, but rather complain of a severe cold with prominent symptoms referable to this region. As a matter of fact, this is

^{386.} Schulze: Rapid verlaufende Erkrankungen der Nasennebenhöhlen mit cerebralen complication (Fall 2). Beit. z. Anat., Phys., Path u. Ther. d. Ohres, etc., Bd. 4, S. 48, 1911. 387. Hinsberg: Ueber d. Infectious mechanismus bei Meningitis nach Stirnhöhleneiterung. Ver. d. Deutsch. Otol. Ges., S. 191, 1901. 388. Hopfgarten: Akutes Empyem beide Stirnhöhlen nach Influenza (Fall 3). Deutsch. Zeit. f. Chirurg., S. 498, 1896. 389. Freudenthal: Endocranial Complications of Nasal Origin. (Case 1.) Laryngoscope, p. 60, 1910. 390. Denker: Rhinogener Frontallappen Abseess in der Stirnegend, etc. Arch. f. Lary., Bd. 10, S. 410, 1900. 391. Gerber: Rhinogener Hirnabszess. Arch. f. Lary., Bd. 16, S. 208, 1905.

precisely the condition we have to deal with. The nasal mucosa is swollen and inflamed together with that of the sinus on the affected side. To successfully combat this condition our indications are twofold: (1) to procure drainage; (2) to reduce the swelling and inflammation, thereby producing resolution. General treatment should take far precedence over any local manipulations at this stage of the affection.

From my experience, sounding and attempts at catheterization at this particular time do more harm than good, and are distinctly contra-indicated. If we remember that the tissues are engorged with blood, the condition being one of acute diffuse inflammation, and that the sparse secretion is merely an inflammatory product, for the time being having nothing in common, pro or con, with the ultimate course of the affection, we can readily see how little the evacuation of this secretion would influence the result. These things being considered, the certain amount of traumatism from the attempts at passing a catheter which inevitably results even in the most skilled hands will but aggravate the inflammation and prove detrimental to immediate resolution.

Two courses are open to accomplish this end. If the patient is a woman, she should be ordered to bed. With males this advice will usually be rejected, particularly if the headache be not marked; however, complete rest may be obtained in another way, i.e., through the Turkish bath. By this means we can obtain a double benefit—by the sudorific action of the bath, as well as the rest in bed incidental to it. The patient then should be sent to an Oriental bathing establishment, with orders to remain in the caldarium (hot room) as long as possible, or until the heart-beat becomes distinctly rapid or symptoms of weakness appear. Neither a massage nor cold plunge should follow, but the body should be wrapped in a blanket, and the patient retire to bed, remaining there until morning. He should be given two prescriptions, one for calomel gr. iv, with the same quantity of bicarb. of soda and sugar of milk made into one powder, to be taken immediately on retiring, the other for aspirin 5ii, put up in twenty grain powders. One of these should be taken before the bath, another shortly afterward, and the remaining two hours apart when awake. On the following morning the congestion is, for the most part, relieved. The aspirin is continued every two hours, care being taken to withdraw it at the first symptoms of gastric irritation.

This statement cannot be ignored, as we have frequently seen cases of indigestion (eructations of gas and epigastric pain) persist for months, despite all treatment, following the continued ingestion of either aspirin or novaspirin.

The patient is cautioned not to overexert himself, either mentally or physically, and, above all, to avoid all alcohol, tobacco, or draughts wherein there is a possibility of reinfection.

A similar course of home treatment may be established for the gentler sex, the above being, for the most part, inapplicable. She must be confined to bed, with ice-bags to the forehead and hot-water bags to the feet. Hot fomentations by means of wash rags wrung out in hot water are occasionally more comfortably borne by the patients than the ice-bags. The action of heat is similar to that of cold in acute inflammations; therefore, theoretically, either would seem to answer the purpose. Our preference lies with the cold applications, particularly if there is a tendency toward febrile manifestations. Aspirin gr. xx every two hours as before. General sweating may be induced, but this is rarely necessary. Calomel at bedtime must not be overlooked. Twenty-four hours is approximately the time in which we may expect the hyperacute symptoms to disappear.

So far as local treatment is concerned, generally speaking, we look upon it rather with disfavor at this time. Cocaine and adrenalin are the only two substances which will contract the tissues. The cocaine acts feebly in this stage, even in stronger solutions, and the adrenalin, while producing temporary ischæmia, causes reactionary swelling after the first effects have worn off, leaving the patient even more uncomfortable, if possible. Not only that, but often individuals show a decided idiosyncrasy toward this drug, it causing the most miserable symptoms, simulating an acute coryza. If some local application is demanded, a nasal douche of normal salt solution as hot as can be conveniently borne should be tried. Steam inhalations may be substituted for the warm saline douches, particularly if the latter do not appear to be effective. These should be repeated every hour and applied for at least five minutes at a time. As some little effort on the part of the patient is required to successfully carry out this treatment, it is only usually effectively accomplished after several inhalations have been taken. This will often allay the inflammation, and has the advantage of being more or less permanent.

These treatments will usually suffice to break up the acute condition. The after-treatment will consist in the daily application of cocaine to the region of the middle nasal passage, with subsequent lavage, the rationale being to maintain as free ventilation of the accessory sinuses as possible. The acute sinusitis will heal in from ten to fourteen days.

Suppose, in spite of these measures, while the general nasal inflammation subsided, the condition in the sinus showed no signs of abatement. General treatment is now no longer of avail; something more radical is clearly indicated. The pathological condition is as follows: Nasal mucosa normal, with the exception of those portions bordering on the hiatus semilunaris; the frontal sinus mucosa acutely inflamed. This condition will rarely

occur unless some interference with the drainage has taken place; therefore, it is clearly indicated that these passages be made more patulous with the prompt re-establishment of free drainage.

We now have the choice of two courses: (1) infraction of the middle turbinate; (2) high resection of the anterior end of the middle turbinate. In making this choice we must at first consider the anatomical configuration of the nose, for, should the space between the septum and the middle turbinate be narrow, sufficient room cannot be obtained by infraction. The urgency of the symptoms must also be taken into account, for it may not be well to consider a probability (sufficient drainage after infraction) when a certainty (sufficient drainage after resection occurs

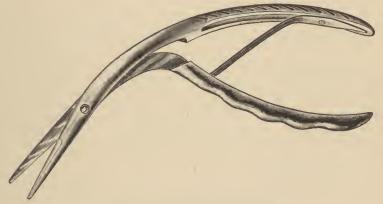

Fig. 133.—Thompson's nasal scissors.

in about 95 per cent.) can be employed. Supposing, however, everything appeared favorable for healing after infraction. How should this procedure be accomplished?

Technique of Infraction of the Middle Turbinate.—1. With twenty per cent. cocaine-adrenalin solution shrink thoroughly the anterior end of the inferior turbinate and anæsthetize anterior portion of the middle turbinate and septum, introducing the pledget of cotton between the processus uncinatus and the middle turbinate as far as possible without using force. Wait five minutes, then bend the applicator and cocainize thoroughly as much of the processus uncinatus and hiatus semilunaris as possible.

2. When anæsthesia is complete (ten minutes), introduce the Thompson scissors (Fig. 133), one blade directly beneath the anterior attachment of the middle turbinate as far as they can be pushed without meeting firm obstruction, and, holding them

in as vertical a position as possible, sever the turbinate from its attachment. (Fig. 134.) (In wide nares this step may be omitted.)

No bleeding follows this procedure, and unless one uses great force it is impossible to wound the lamina cribrosa, because one must penetrate the entire anterior ethmoidal labyrinth from below upward with the external blade before the internal can reach this structure.

- 3. Introduce a blunt submucous elevator between the processus uncinatus and middle turbinate and press the latter forcibly toward the septum (Fig. 135); a slight cracking noise will indicate that the turbinate has been fractured at its attachment.
- 4. Ascertain if frontal sinus is accessible to the sound, and, if so, in what position the sound must be bent.



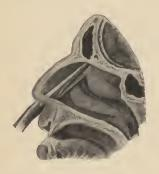

Fig. 134.—Severing the middle turbinate at its anterior attachment to the lateral nasal wall.



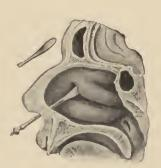

Fig. 135.—Infracting the middle turbinate with a blunt elevator.



Fig. 136.—Position of snare in removing the anterior portion of the middle turbinate. Note the proximity of the shank of the instrument to the cribriform plate.

5. Introduce cannula bent in a corresponding manner to the sound, and wash out sinus with a warm boric acid solution.

The advantages of this method over resection of the anterior end are:

- a. Lessened danger of infection.
- b. Requires much less time.
- c. The ethmoid cells are not opened.
- d. Little or no postoperative swelling, with its attending dangers.

Contra-indicated when great polypoid changes have occurred in the region of the ductus nasofrontalis and hiatus semilunaris.

In the majority of cases this will suffice to allow sufficient ventilation of the sinus cavity to insure resolution. If, on account of the viscidity of the secretion, none has escaped, the expulsion may be facilitated by applying politzerization, as suggested by Hartman,³⁹² thereby driving it, by the sudden compression of air, from the cavity.

Healing may be accelerated by shrinking and lavage, at first daily, gradually reducing the treatments until entire recovery has taken place. If for any reason this procedure is contra-indicated, such as high deviation of the septum toward the affected side, or good results have not followed its application, resection of the middle turbinate is required.

Technique of Resection of Anterior Third of Middle Turbinate.—1. Cocaine as before.

- 2. Use scissors as in infraction.
- 3. Introduce snare, the loop bent slightly downward, and work the end of the instrument well upward until it is firmly in position at the superior extremity of the cut in the middle turbinate. (Fig. 136.)

If a deviation of the nasal septum exists that makes the introduction of the snare difficult, a high submucous resection is absolutely indicated, not only to allow one free access with the necessary instruments, but to remove an obstruction which probably is one of the causative factors of the sinusitis.

Firm pressure is now applied to the handle of the snare, gradually tightening it until very firm resistance is felt, when it will be necessary to use both hands in order to obtain sufficient pressure. If the sliding arm meets the base and the loop is still entangled in the nose, it will be necessary to unscrew the catch on the shank, make it shorter, and again apply pressure.

Care should be taken, in preparing the snare, to see that the loop disappears well into the barrel, when the sliding arm reaches the base. If this has been done, we shall experience no difficulties in severing the turbinate at the first attempt.

A sudden jerk will announce that the turbinate has been severed. Examination with the speculum shows the severed portion lying loose in the nose. This is removed with the fine-tooth forceps, otherwise it might be pushed far back into the nasal chambers, necessitating a search, which causes more or less delay. The nasal cavity is gently washed out with a sterilized normal salt solution in order to clear away the blood. Any shreds are removed with cutting forceps, such as those of Hartman. (Fig. 137.)

^{392.} Hartman: Ueber das Empyem der Stirnhöhlen. Deutsch. Arch. f. klin. Med., Bd. 20, S. 531, 1871.

An attempt is now made to introduce the flexible sound into the sinus. If the first attempt does not succeed, the instrument must be bent corresponding to the configuration of the nasofrontal passage and again introduced.

This manœuvre succeeds in 95 per cent. of cases, for, as Hajek pointed out, the obstruction does not lie in the mucosa of this passage, but rather in the general swelling of the nose, therefore, when this has been overcome by resecting the swollen anterior end of the middle turbinate, the principal obstruction has been removed.

After a sound has been passed into the sinus, the cannula is introduced, a syringe fitted into place, and the cavity gently irrigated. This procedure should be repeated daily until pus is no longer observed. Careful manipulation with the cannula is necessary to prevent needless irritation of the mucosa, thus causing secondary swelling. If such a condition unavoidably arises, the irrigations can be discontinued for a day or two, but if symptoms of stagnation appear it will be necessary to enlarge the drainage passages, preferably with a rasp (see p. 260).

This form of treatment practically never fails in acute frontal sinus inflammation. A conservative estimate of the cases cured by this method may be placed at ninety-five per cent., it being under-

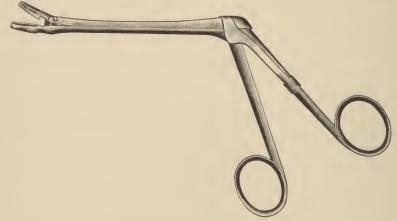

Fig. 137.—Hartmann's cutting forceps.

stood that the disease has been taken in its early stages before pathological changes have occurred in the mucosa or bone.

Cases have been reported in which it was necessary to make a small external opening in the anterior sinus wall in order to relieve the symptoms, but this was in the days before the intranasal methods had reached that stage of perfection to which they have at present attained. Any form of radical operation is strongly contra-indicated, as osteomyelitis and meningitis are especially prone to follow.

Complications.

The treatment of complications ensuing during the course of acute frontal sinusitis will depend largely upon the particular nature of the complication. They may be occasioned by two separate pathological conditions or a combination of both, namely:

1. From obstruction to drainage, with consequent stagnation

(rare). 2. From an especial virulence of the infecting germ. The first condition, unless neglected, will be relieved by simple evacuation of the purulent scretion, either through the nose or externally by means of a small trephination in the anterior wall of the sinus. The second, however, will demand prompt and energetic treatment by means of a more or less radical operation, depending upon the amount of tissue involved. As it is often impossible to differentiate these conditions, it is wise, under such circumstances, to make a simple opening in the anterior wall and thoroughly flush out the sinus cavity. If improvement does not follow in a few hours, the entire wall, with as much neighboring tissue as is deemed proper, should be immediately removed so as to eliminate the original focus of infection, and the parts treated by the open method.

CHRONIC INFLAMMATION: ÆTIOLOGY.

Chronic disease of this sinus does not arise idiopathically, as is sometimes the case with the maxillary, but results always as a sequela of an acute inflammation.

The one great causative factor of chronicity is disturbance of the normal mechanism of drainage. This is not usually dependent upon one certain individual condition, but rather upon a variety of causes, such as deviation of the septum toward an affected side, thereby causing the middle turbinate to lie close to the lateral nasal wall; inflammatory swellings in the middle nasal passage, hypertrophies of the middle turbinate, polyp formations—in short, any condition, pathological or otherwise, which tends to obstruct or arrest the free flow of secretion from the acutely or subacutely inflamed sinus.

When we recall to mind the long, narrow osseous passage (hiatus semilunaris) which forms the sole outlet from the frontal sinus, and how readily any of the above conditions might cause partial or complete obstruction to the outflow of secretion from this cavity, it is small wonder that the ultimate results are those of permanent tissue changes in the mucosa of the sinus.

It is not necessary that this occlusion be either complete or continuous, as is well shown by the cases of chronic sinusitis following repeated attacks of acute inflammation.

This is not due to the severity of the inflammation so much as to the irritation. After the first attack the sinus mucosa does not fully regenerate before another acute attack supervenes. The reaction is now greater than in the original attack; regeneration occurs more slowly. The repetition of this process over and over again will eventually cause pathological changes (hyperplastic degenerations, cyst formations, etc.) to take place not only in the mucous membrane of the sinus but in the drainage passages as well; while these conditions, moreover, in turn tend to further aggravate the disease. This process is well exemplified by those patients who are habitually subject to attacks of acute coryza.

RETENTION OF SECRETION WITHIN THE SINUS.

Too much stress has perhaps been laid upon this alone being a dominant causative factor of the chronicity. Retention of the secretion alone certainly cannot be responsible for the disease becoming chronic, as is proved by the maxillary sinus acting as a reservoir for pus from the frontal for months and even years, and, after one irrigation, remaining subsequently free from any pathological secretion.

Killian's ³⁹³ assumption that individuals suffering from maxillary empyema whose occupations compel them to work with head low, acquire frontal sinusitis from the secretion flowing from the maxillary into the frontal, seems to require corroboration. While the retention of the secretion alone may not result in chronicity, this condition, coupled with pressure within the sinus cavity, is a most potent factor for the formation of severe pathological disturbances.

This pressure may be brought about in two ways: (1) positive; (2) negative.

1. Positive pressure is caused by the complete contact of the pathological secretion on the mucous lining of the sinus. For this to occur some obstruction to its free outflow is necessary. The inflammatory products, being continually secreted, soon fill the sinus cavity, and when the cavity is filled secretion does not cease, but continues with even greater vigor, because of the added irritation.

This is the condition which gives us such stormy symptoms and leads quickly to orbital and cerebral complications.

Fortunately, complete permanent occlusion rarely occurs, as in the event of stagnation under pressure the drainage passages

seem to act in the capacity of a safety valve, allowing the secretion to escape in jets and spurts.

2. Negative pressure results from the absorption by the blood of the air normally contained in the sinus after the closure of the ostium. (See General Ætiology.) If the sinus mucosa were in the secretory stage of acute inflammation, and this condition supervened, both positive and negative pressure would befall simultaneously: positive, from the pressure of the contained secretion; negative, from the vacuous suction in that part of the sinus containing air. The outcome of this double inflammatory condition, if continued for any length of time, must result in acute and severe complications of the neighboring organs. In any event, the injurious effects to the sinus mucosa will be severe and lasting.

PATHOLOGY.

Catarrhal or Fibrous.—This condition is the result of numerous inflammatory attacks which may or may not have been associated with a purulent discharge. It is a condition rather than an actual process, and represents an effort of the mucosa to check the advancement of the inflammation. While the mucous membrane lining of the sinus is thickened to 2–4 mm., it is not uniform, as the surface shows numerous irregularities. The epithelium is but slightly changed, and round-cell infiltration is sparse except in certain areas. The greatest change appears in the sub-epithelial layers, which have become the seat of fibrous connective-tissue formation. This is particularly noticeable around the vessels and over the periosteum. The vessels themselves are dilated and walls thickened. (Plate 2.)

Purulent.—The mucosa does not present a uniform typical appearance, owing to the various degrees of inflammation in different portions of the sinus. The region of the ostium may show all the signs of an acute inflammatory process, while farther away the pathological changes may be fibrous in character, and at the extremities the mucosa can appear perfectly normal. As a rule, the purulent condition is intimately associated with fibrous changes which have occurred during the quiescence of the numerous attacks. In an ordinary case the mucosa is thickened, the surface being irregular, certain areas having the appearance of

velvet, while others are unevenly swollen from regional polypoid hypertrophies.

The color varies from deep red to a grayish translucency. In consistency it is extremely friable, as it tears easily under the forceps, although loosened from the bone. Erosions and ulcerations are not frequently seen, even in those areas which have been subjected to pressure. Masses of granulation tissue are common, particularly in the neighborhood of the ostium. Although polypoid hypertrophies are common, true polyps are rare.³⁹⁴ In old cases pigmentation of the mucosa in osteophytic formations is encountered. Gangrenous inflammation of the mucosa has been reported by several observers ^{394a}, ^{394b}, ^{394c} in which the membrane was softened, dark and more or less loosened from the underlying bone.

Chamberlin ***d reported a most interesting case in which the frontal sinus was filled with polyps which had caused erosion of the cerebral wall with apparent pressure atrophy of the anterior cerebral lobe. Recovery occurred after a radical operation.

The character of the secretion depends largely upon the external influences, as well as upon the species of the infecting micro-organisms, and gives us an indication of the pathological condition of the sinus mucosa.

Microscopical.—As various stages of inflammation are present it will depend upon the portion of membrane examined as to the findings. In a well-marked case certain changes are constant. The mucosa is thickened, all layers being affected in contradistinction to the acute form. The ciliated columnar epithelium in many places shows metaplasia into the squamous type, a manifestation of the chronicity of the affection.³⁹⁵

Round-cell infiltration is marked immediately below the basal membrane and around the vessels and glands. The lamina of the vessels are dilated and the number of the glands apparently increased. The periosteum is decidedly thickened, and the bone in many places shows evidence of rarefaction and new formation, giving the surface a roughened appearance.

^{394.} Knapp: Polypen und Eitersammlung in der rechten Stirnhöhle. Arch. f. Augenhk., Bd. 9, S. 452, 1880. 394a. Hosch: Unsere Erfolge der radikal operation des Sinus frontales. Zeitschr. f. Ohrenhk., S. 347, 1910. 394b. Marschik: Sinusitis frontales bilateralis acuta mit Gangrän der Schleimhaut. Radikal operation Heilung. Monat. f. Ohrenhk., S. 1467, 1912. 394c. Schlemmer: Ueber einen Fall von Panantritis acuta, etc. Monat. f. Ohrenhk., S. 1229, 1912. 394d. Chamberlin: Report of a'case of nasal polypi involving the orbit, frontal sinus and anterior fossa of the skull. Laryngoscope, p. 982, 1913. 395. Oppikofer-Mikroskopische Untersuchung der Schleimhaut von 165 chronisch Eiternden Nebenhöhlen der Nase. Arch. f. Lary., Bd. 21, S. 422, 1909.

SYMPTOMS.

The symptoms of chronic inflammation of this sinus may vary from their total absence to those quite as marked as in the acute stadium. Therefore, they had best be considered as of two periods—those of quiescence and those of excitation.

Pain.—In contradistinction to the acute process, all phases of pain may be absent. Cases have been reported in which great inflammatory changes take place in the sinus mucosa without the patient having ever complained of the slightest symptom of headache.³⁹⁶⁻³⁹⁹

The character of the headache may assume any of the innumerable phases characteristic of pain, ranging from a slight sense of numbness on the affected side to a sickening, splitting cephalalgia, the greatest paroxysms being synchronous with the heart-beat such as are observed in cerebrospinal meningitis. The latter phase is only met with in acute exacerbations during periods of congestion from overindulgence of food and drink, especially alcohol, and after unwonted mental exertion or during the prodrome of a pending complication.

The headache seldom assumes any definite form, but is subject to the greatest vagaries, depending upon even the most trivial occurrences; therefore, the sufferer must exercise certain prudences which are unknown to the healthy individual. Constipation, indigestible foods, alcohol in every form, tobacco, mental and physical exertion, stooping, jarring—in fact, any condition which tends toward circulatory congestion of the head—are prone to give rise to distressing symptoms and must be, therefore, strictly tabooed.

Neuralgic pain in the chronic form is rarely observed, except in acute exacerbations of the inflammation from taking cold.

Unquestionably, the character of the pain depends largely upon the drainage. If all conditions are favorable, little discomfort is experienced; if certain obstructions supervene, the opposite will necessarily hold good. This statement is borne out by the instant relief often brought about by reinstating the patulousness of the drainage passages in these patients.

^{396.} Hajek (6), S. 180. 397. Luc: Empyeme latent du Sinus Frontale Operation, Guerison incomplete. Arch. internat. de Lary., No. 4, p. 216, 1893. 398. 390: Schech: Zur Diagnose u. Therapie der Chronischen Stirnhöhleneiterung. Arch. f. Lary., Bd. 3, S. 165, 1895. 399. Coffin: The Diagnosis of Frontal Sinus Disease. Trans. Am. Lary., Rhin. and Otol. Soc., p. 158, 1902.

Location.—The affected area is above the orbit in the general region of the frontal sinus. (See Fig. 31.) The precise locality often changes with the character; thus during the relative quiescence the cephalalgia is apt to be indefinitely distributed over a larger region than when severe exacerbations occur. In the latter event the pain frequently concentrates in a definite area, manifesting dissimilar characteristics.

Diffuse headache is decidedly uncommon in chronic frontal sinusitis. According to our experiences, the appearance of this form during the course of this disease is an indication of the co-affection of one or more of the other sinuses.

Typical pain located in the frontal sinus may finally be elicited during some stage of the affection. While this may not always be confined to the limits of the affected cavity, nevertheless, the approximation is sufficient to warrant the appellation; the patients complain that the pain always takes its origin in the sinus. The prominence of this symptom is in direct ratio to the pressure within the cavity (both positive and negative). Occasionally the pain is greater in the healthy sinus. No other explanation than that of reflex phenomena can be given to this curious phase.

Constancy.—As mentioned before, the pain shows a decided tendency toward instability. In a long and chronic case there is a well-defined tendency toward periodical exacerbation at certain hours of the day, followed by an equal regularity of remission. This exacerbation usually occurs during one of the morning hours, lasting a variable length of time and remitting as quickly as it appeared. The regularity with which this occurs day after day and week after week is quite inexplicable.

Tenderness on Pressure.—As observed above, this symptom is prominent during the acute stage of frontal sinusitis. As the disease becomes chronic the tenderness subsides and not infrequently disappears. Above the inner angle of the eye, however, at that spot of greatest intensity in the quiescent stage, a certain amount may be elicited. One is often obliged to examine both sinuses simultaneously to obtain this result, and even under these conditions the test is rather uncertain. Only in those cases where severe inflammatory changes have occurred in the mucosa on the sinus floor, or where the osseous wall is abnormally thin, does one procure signs which are unmistakable in their evidence.

The anterior wall of the sinus is, as a rule, insensible to pres-

sure. During an acute exacerbation, or when the osseous structure is affected, tenderness is sometimes observed, but, on the whole, this wall responds more quickly to percussion than to a steady pressure. It must, however, be borne in mind the degree of tenderness may show great variations in the same case. During acute exacerbations it may be marked, while in the quiescent stage it may diminish almost to the point of disappearance.

ŒDEMA OF UPPER EYELID.

An evanescent edema frequently occurs in this locality, especially soon after arising in the morning, and disappears during the day. It is caused by pressure within the sinus on the veins of the mucosa, which freely anastomose with those of the eye and eyelid.

SECRETION.

The discharge in chronic frontal sinusitis varies in consistency from a thin, serous, watery secretion 400 to a thick, inspissated, purulent outflow. It is not distinguished by one characteristic during the entire course of the disease, but changes under different conditions; thus, during the quiescent stage it may remain mucoid; if for any reason an acute exacerbation occurs it will become profuse, mucopurulent, or purulent, and remain so until the temporary acute symptoms abate, when it will again reassume its original mucoid consistency. In contradistinction to that emanating from the maxillary sinus, it is usually inodorous and almost never reaches the extreme fætidity of the latter. This thin, watery secretion between the outflow of the purulent material is due to hypersecretion of the mucoid glands from approximation of the mucous surfaces occasioned by the swelling.

The explanation of this lies in the fact that the frontal sinus during the erect posture lies in the most favorable situation for drainage, the opposite being the ease with the maxillary. In the latter decomposition takes place in the lowest depths of the secretion, which is the last to drain through the ostium. Unless artificially removed there remains always a residual stratum of purulent material which, teeming with saphrophytes, occasions the marked feetidity. This cannot occur with the frontal sinus, because the ostium is situated at the lowest portion, and, should stagnation with saprophytic infection occur, the fetid pus will be the first to drain out as soon as patulosity of the drainage channels is again established. A certain amount of putrefaction may occur in the depths of the finger-like projections or behind partial septa which occur in large sinuses. One thorough lavage, however, is usually sufficient to remedy this defect unless caries or necrosis has set in.

^{400.} Wertheim: Beiträg z. Pathol. u. Klinik der Erkrank d. Nasennebenhöhlen. Arch. f. Laryn., Bd. 11, S. 169, 1901.

The amount secreted during the day depends upon the size of the sinus, as well as upon the severity of the disease. The discharge is not usually constant, but shows a tendency to periodically empty itself. It should not be inferred, however, that during certain portions of the day large amounts of secretion are thrown off, the remaining time being free from any traces. On the contrary, a continual ooze is always present so long as the ostium remains sufficiently patulous to transmit the purulent products.

When the secretion is scanty it shows a decided tendency toward crusting. These crusts are small and light in color and do not resemble those found associated with atrophic rhinitis.

The hours of the forenoon seem to be the usual time for the bulk of the discharge to exude, on account of the amount which had collected during the night; this is best judged by the quantity of handkerchiefs used by the patients at this time. Naturally, if other sinuses are coaffected, the amount of the discharge will be increased. The greater the area of diseased mucosa, the larger the amount of purulent products secreted.

PLACE OF APPEARANCE OF SECRETION.

Normally, one would expect to find the secretion exuding from beneath the anterior end of the middle turbinate. In favorable cases this will occur, but many changes have usually taken place in the nasal mucosa, so that we often find it directed elsewhere. A swollen middle turbinate may guide it to the olfactory fissure by capillary attraction. If the uncinate process is swollen (which is usually the case), the secretion is directed backward over the posterior portion of the inferior turbinate. Polyps in the middle nasal passage may also divert its flow from the natural channels. All of these contingencies must be considered, and, so far as possible, eliminated, before one is able to follow the flow to its natural origin.

DISTURBANCES IN OLFACTION.

Anosmia and occasionally cacosmia seem to be prevailing features in this form of nervous disturbance. Similar to the anosmia occurring during the acute form, it may find its origin in the occlusion of the olfactory space by the swollen middle turbinate. In this condition the sense of smell is present, but is prevented

from performing its function by the inability of odorous substances to reach the terminal filaments.

The second form is caused by purulent secretion being drawn into the olfactory fissure by capillary attraction and being disseminated over the area of olfaction. Power of olfaction is also present in this condition, but is subjugated by the thin layer of secretion, which prevents odorous particles from coming into actual contact with nerve-endings.

It is probable that the constant contact of purulent secretion with the cells of olfaction eventually causes them to undergo some form of degeneration and ultimately lose their function. To bear out this hypothesis one need but cite the numerous cases which, after complete recovery from their sinus affection, never regain the power of olfaction on the affected side.

The subjective appreciation of offensive odors is occasionally complained of by patients suffering from chronic inflammation of the frontal sinus. It would seem that no perversion of function is present with these individuals, as they really perceived something that existed, namely, an actual fetid odor within the nose. Naturally, changes of putrefaction must exist before this symptom can occur, although the secretion itself may be perfectly free from odor.

APPEARANCE OF THE NOSE.

Externally little is seen, with the possible exception of eczematous eruptions around the alæ.

Rhinoscopy.—1. Secretion: In addition to what has been said, it might be well to add that during the quiescent period the discharge is thin and glairy, giving a varnished appearance to the structures over which it flows. During the active purulent stage it is not unlike that seen in the acute stadium.

2. While changes in the mucosa are to be observed, they are not, at first glance, as apparent as those occurring in the acute stadium. In the former, the changes are more of a fibrous nature, with permanent tissue changes; in the latter, active hyperæmia forms the bulk of the hyperplasia. Unilateral obstruction of the nares is generally present to a greater or lesser degree. When we consider that partial stenosis was, in all probability, originally present, only a slight accentuation of this condition would be sufficient to make a marked contraction on that side.

The obstruction is occasioned by a number of causes.

- 1. Hypertrophy of the (a) uncinate process; (b) middle turbinate; (c) tuberculum septi.
 - 2. Formation of true polypoid growths (mucous polyps).

It will be noted that the hypertrophies and polyp formations always occur in the tract of the exudate. The irritation produced by being constantly saturated with this purulent material undoubtedly predisposes to, if not actually causes, these structural changes.

- (a) Hypertrophy of the uncinate process occurs so frequently in cases which have run a chronic course that it has been described as typical for this affection.⁴⁰¹ By anterior rhinoscopy this structure is unduly prominent and takes on a grayish-white, ædematous color. In later stages true polyp formation takes its origin at this point.
- (b) The anterior extremity of the middle turbinate is also frequently hyperplastically enlarged. In the beginning it is dotted, having a sort of salt-and-pepper effect. Later, as ædematous infiltration occurs, the appearance is more like that of the inferior surface of a mucous polyp.
- (c) Hypertrophy of the tuberculum septi:⁴⁰² This occurs directly opposite the anterior end of the middle turbinate, and appears to follow sinus empyema, in which the inflammatory products flow over that portion of the septum. It is not typical for frontal sinus disease, but may occur with any purulent inflammation of the sinuses of the first series.

APPEARANCES OF THE THROAT.

Sclerotic changes are always present, sometimes being atrophic, sometimes assuming the granular form. Unilateral pharyngitis on the affected side is pathognomonic of chronic sinus disease.

DIZZINESS AND VERTIGO.

These are associated, usually, with the frontal ^{402a} and sphenoid sinuses. No especial reason can be attributed to their appearance, unless it is due to some circulatory phenomena. They are, however, not necessarily significant of cerebral involvement.

^{401.} Kaufmann (104), Mon. f. Ohrenhk., No. 24, S. 13, 1890. 402. Schäffer: Zur Diagnose u. Therapie d. Nebenhöhlen d. Nase, etc. Deutsch. med. Woch., Bd. 16, S. 905, 1890. 402a. Hurd: Observations on Some Unusual Cases of Frontal Sinusitis. Laryngoscope, p. 611, 1909.

DIAGNOSIS. 309 403

The diagnosis of chronic frontal sinusitis is often one of the most difficult problems facing the rhinologist. During the quiescent stage of disease (latent empyema) it is often impossible to discover any symptom of pathologic import which points directly to this sinus. A diagnostic needle puncture is out of the question, and one often hesitates to sacrifice a portion of the middle turbinate for diagnostic purposes alone. Absolutely no reliance can be placed on the value of the patient's statements regarding the origin of the secretion, as he may state it forms in the nasopharynx. Our first duty in problematical cases is to make repeated examinations until all doubt as to the actual existence of sinus disease is dispelled. For this purpose, if needs be, all diagnostic agents at our hand should be employed (suction, transillumination and X-ray). When convinced that a sinus disease is actually present, even though the symptoms point toward the frontal sinus, the maxillary should be punctured and irrigated.

This may seem a needless procedure, but I have frequently found pus in the antrum and even a true inflammation of the mucosa by this method, whose existence had never been suspected.

If the antrum is found healthy, no harm has been done, and we have eliminated one source of the suppuration. Attention must now be directed towards introducing a sound and subsequently a cannula into the frontal sinus. Presupposing that an attempt had already been made and had failed, we must either infract or excise a portion of the middle turbinate.

Too much emphasis cannot be placed upon the maxim that the absence of secretion proves nothing. Only the actual presence of pus is of positive diagnostic worth.

Supposing, however, we have discovered secretion oozing from the anterior superior portion of the hiatus semilunaris after infraction, our first thought is to ascertain as far as possible its exact source. To definitely state that the frontal sinus is diseased without coaffection of one or more of the anterior group of ethmoidal cells is out of the question, particularly when one takes the so-called orbital ethmoidal cells into reckoning.*

^{403.} V. Eicken: Zur Diagnose der Stirnhöhlenerkrankungen. Verh. süddeut. Lary., S. 56, 1906.

^{*} Coakley says he has never seen a case of frontal sinusitis in which some of the ethmoid cells did not share in the disease.

Should polyps and hypertrophies further obstruct the view it is indicated that all structures that offer any bar to the free access to the sinus be removed. This is particularly applicable when they obstruct the passage of the sound.

Unilateral hyperamia of the uncinate process and operculum of the middle turbinate, even in the complete absence of pus, is very suggestive of inflammation of the frontal and anterior ethmoidal cells. If pus is seen, we must follow it to its source in order to make a positive diagnosis. So far as the frontal sinus is concerned, this can only be done by means of the sound and cannula, because the ostium lies so far forward in the hiatus semilunaris that to judge without using these instruments whether the secretion comes from the frontal ostium or from the ethmoid cells is almost impossible:

Fortunately this is often of little moment, as the connection between the anterior ethmoid labyrinth and frontal sinus is so intimate that these structures are usually coaffected.

Our next step is to introduce a sound, followed by a catheter, and forcibly inject air into the sinus in order to expel the con-



Fig. 138.—Cannula for irrigation of the frontal sinus.

tained secretion. After the sound has been introduced (see Introduction of Sound) we note carefully if a flow of secretion immediately follows its removal. In any case, the cannula (Fig. 138) is bent corresponding to the curve of the sound and introduced in like manner.

Although the cannula is but slightly larger than the sound, considerable difficulty is often encountered before it finally is brought into the sinus. This is due in great measure to the sharp extremity catching in the swollen mucosa. The only remedy for this is to exercise the greatest patience with the least possible degree of force, for the slightest traumatism will often defeat our purpose.

After the introduction of the cannula has been accomplished the nib is forced in the end and locked by turning. The syringe is filled with air and the latter forcibly injected into the sinus cavity.

This procedure, while apparently harmless, has given rise to most alarming symptoms. Bruhl 404 reports a case of temporary blindness lasting twenty-four hours, immediately following this manœuvre.

^{404.} Brühl: Zur Kasuistik der Stirnhöhleneiterungen. Zeitschrift f. Laryngologie, Bd. 1, S. 637, 1909.

Should secretion be blown out of the ostium, our diagnosis, so far as the frontal sinus is concerned, is made; the question now arises, what is the extent and severity of the inflammation? The possibility of several conditions must be borne in mind. 1. The sinus mucosa may be actively inflamed and constantly secreting and exuding thick pus. 2. Fibrous degeneration may have occurred in portions of the mucosa; as a consequence, the secretion is thin and serous. 3. The mucosa may be so swollen as to almost obliterate the lumen of the sinus with little or no secretion. 4. The inflammation may have disappeared, leaving only a residue in the recesses.

As only a certain amount of the contained pus will be expelled by this method, it will be necessary to irrigate the cavity with a mild sterile fluid, preferably a warm, normal salt solution. The pressure in the beginning must be very light, otherwise considerable distress may be occasioned the patient. The rubber tube connecting the svringe with the cannula must also be held in a certain position (Fig. 139) to Fig. 139.—Position of the hands in irrigatavoid soiling not only the garments of



the patient but the operator as well. If the mucosa of the sinus is diseased, some trace will invariably present itself in the returning liquid.

One is in a position to judge, with an approximate degree of accuracy, the quantity and quality of the inflammatory exudate, an important point when taken into consideration with the symptoms. If the secretion is always scanty, yet the symptoms remain severe and apparently little influenced by the irrigation, we can be sure permanent pathological changes have occurred in the cavity. If, on the other hand, a considerable amount of fresh purulent material is invariably brought to light with the escape of the injected fluid, with immediate alleviation of the symptoms, the disease has probably not affected the deeper layers of the sinus mucosa. This does not invariably hold good, but in our experience is the rule rather than the exception.

Some little criterion of the severity of the disease can be formed by the character of the secretion. If it is thick, inodorous and of like consistency (what the older writers termed laudable pms) the mucosa alone is affected, without stagnation, for no disintegration of the secretion has taken place. This form is generally indicative of a general catarrhal inflammation of the sinus mucosa.

A curdy secretion which separates into broken-down masses in the irrigation liquid signifies an old chronic condition with deep-seated inflammation coupled with considerable tissue changes. Foul-smelling pus is the result of saphrophytic infection and is of greater significance in the frontal than in the maxillary sinus, as in the former the sympathetic affection of the bony walls is to be suspected.

A small amount of secretion appearing after lavage does not necessarily imply that the disease is not extensive, for the mucosa may be so swollen as to almost obliterate the sinus cavity. Partial septa may also be present, dividing the sinus into a number of fossæ which communicate with one another by such narrow orifices that the fluid cannot reach the various interstices. If the injected liquid partially returns from the opposite nostril, a perforation has occurred in the partition between the two frontal sinuses, with a communication of the disease to the opposite side.⁴⁰⁵

This appearance of small amount of discharge, is also true if the anterior ethmoid cells are diseased. How, then, shall we differentiate these two conditions? This is often impossible, at least for the moment. If the discharge is profuse, by allowing the patient to wait for thirty to sixty minutes after the lavage and again making an examination, if the secretion is again seen, even in small quantity, it must have issued from the ethmoid cells, for it is not at all reasonable to suppose that the mucosa of the frontal sinus could secrete an appreciable quantity of pus in such a short interval of time.

In order to determine whether the secretion comes from the frontal sinus or anterior ethmoid cells it has been advised to insert a tight-fitting cotton plug into the nasofrontal passage (hiatus semilunaris) above the ostiums of the ethmoid cells. This is allowed to remain over night and removed the following morning. If the frontal sinus is not secreting, no pus will appear after the removal of the cotton, and *vice versa*.

I do not look with particular favor on this procedure by reason of the inconvenience, not to say discomfort, suffered by the patient due to the damming back with stagnation under pressure of the secretion. The pledget of cotton, moreover, may leak, thus furthering the difficulties of diagnosis.

If, despite our best efforts, catheterization, for any reason, is impossible to accomplish, and the symptoms are such that it is imperative an accurate diagnosis be made, there remains but one procedure—an external exploratory opening in the supra-orbital region.

EXTERNAL SYMPTOMS.

Tenderness on pressure at the junction of the inferior and lateral walls is not nearly so common as in the acute form; however, when distinctly present, it is a symptom of great diagnostic importance.

^{405.} Killian (340), S. 962. Ueber communicirende Stirnhöhlen. Münch. med. Woch., Bd. 44, S. 952, 1897.

DILATATION OF ANTERIOR WALL AND FISTULA FORMATION.

Bulging of the sinus walls occurs usually in connection with a mucocele or tumor; when associated with chronic empyema it must be of years' duration. The following are the pathological changes. The osseous substance of the inner surface of the sinus wall gives way to the constant pressure and atrophies. The physiological formation of new bone on the external surface continues undisturbed, owing to the external periosteum being unaffected by the pressure. In this manner there occurs an excentric dilatation. As the condition progresses the atrophic process gains the upper hand; the new bone formation ceases entirely, and the sinus wall becomes as thin as paper. During this stage the parchment-like crackling is elicited on pressure. Finally the wall loses all its bony substance, leaving a membranous fluctuating tumor.

Perforation of any of the walls as a result of chronic suppuration is a rare condition and comparatively seldom met with. Most of the cases which have come under observation have been due to an unsuccessful external operation. The orbital wall is perhaps most frequently affected, and when rupture occurs it is directly below the inner extremity of the eyebrow, at that portion which contains the small foramina for the passage of the communicating veins. The anterior wall, when affected, usually shows the perforation above the inner end of the eyebrow. The posterior or cerebral wall is affected much less than the two preceding. This is due to the exceptionally good nutrition furnished by the double layer of periosteum.

The septal wall has been found the seat of perforation during operation, 406a which had previously not been suspected. In this manner a diseased sinus may affect a healthy one, causing a double frontal sinusitis.

CAUSE OF THE FISTULA FORMATION.

The perforation has its inception during an acute exacerbation of a chronic inflammation. A small area of the sinus mucosa, from pressure due to occlusion of the drainage passages, or especial virulence of the infective micro-organism, becomes necrotic with thrombophlebitis of the small veins which penetrate the bone. The infection is thus carried to the external periosteum of the sinus wall,

^{406.} Karbowski: Ein Kasuistischer Beitrag zur doppelseitigen Stirnhöhlenerweiterung. Zeit. f. Laryn., Bd. 4, S. 553, 1911. 406a. Killian: Ueber kommunizierenden Stirnhöhlen. Munich med. Wochenschr., 32, 1892.

setting up an external purulent periostitis. The bone thus losing its nourishment softens and breaks down in this circumscribed area.

The extent of the necrosis depends upon the pressure and the virulence of the infection. It may range from the size of a large needle to a considerable area of the sinus wall. Large necrotic sequestra may slough away, as has been reported. 4066, 4066

Fistula formation occurs also in tuberculosis and syphilis of the frontal plate. Whether connection with the sinus proper exists may be learned in the following ways: 1. Should communication exist, when the fistula is irrigated water will appear in the middle nasal passage. 2. If a sound be passed into the frontal sinus through the nose and another directly into the fistulous opening, they will meet one another.

In all doubtful cases it is necessary to have the opinion of the oculist regarding the ophthalmic conditions. Very often impending complications may be anticipated and thwarted through these examinations.

ADJUNCTS TO DIAGNOSIS.

Transillumination. This method was greatly in vogue in the early part of 1900. The rationale is to place double-hooded electric lamps to beneath the inferior floor of the sinus in a darkened room and, after applying the current, note the difference of light intensity over the anterior sinus walls. This was formerly considered of great value in diagnosticating the comparative differences in the pathological condition of the two sinuses. Unfortunately, subsequent observers that have demonstrated the fallacy of this opinion.

It is supposed that either a collection of purulent material or swollen mucosa would act as a barrier to the passage of the rays of light. As a matter of fact, large transilluminatory areas in the supra-orbital region have been observed, yet on subsequent operation the frontal sinus has been found to be the seat of a severe inflammation. This has also been noted where the margo-supraorbitalis was thick and diploic and no sinus existed. Under these circumstances very little dependence evidently can be placed upon

⁴⁰⁶b. Watson: Diseases of the Nose and its Cavities, p. 393. 406c. Sebileau: Sequestre frontal dans un cas de sinusite. Soc. de Chirurgie, Dec., 1913. 407. Vohsen: Berliner klin. Woch., Bd. 27, S. 274, 1890. 408. Claus: Zur Durchleuchtung der Stirnhöhlen. Arch. f. Lary., Bd. 13, S. 103, 1903. 409. Logan Turner: Accessory Sinuses of the Nose, p. 120, 1901. 410. (Double Lamp) Furet: Ann. d. mal de l'orielle, etc.. T. 25, p. 692, 1899. 411. Ziem: On the Transillumination of the Maxillary Antrum. Journ. of Laryng., p. 284, 1903. 412. Zarnico: Lehrbuch, S. 178, 1910. 413. Onodi: Die Stirnhöhle (1200 skulls), S. 57-67, 1909. 414. Hajek (6), S. 200.

this as a valuable consideration in diagnosing frontal sinus affections; however, it is of some value as corroboratory evidence.414

Röntgen Ray. 415-418—After much experimentation it was found that the X-ray offered considerable assistance in ascertaining not only the shape and size of the frontal sinus, but whether disease existed either in the shape of purulent collections or in pathological changes in the lining mucosa. It was found that the best results were obtained by placing the forehead of the patient upon the photographic plate and taking the picture in the posterior-anterior direction.419 On examining the plate it was shown that the contour of the diseased side appeared less sharp than that of the sound and cast a shadow corresponding to the intensity of the disease. The X-ray is of value for diagnostic purposes where great deviation of the nasal septum is present, thereby prohibiting any nasal examination.

DIFFERENTIAL DIAGNOSIS.420

Certain conditions may simulate frontal sinus disease, such as certain forms of neuralgia and headache from Bright's disease.

FRONTAL SINUS DISEASE.

History of acute coryza. Pain at first mild, becoming severer. Little change in intensity. Pain intensified by pressure. Coughing and stooping intensify pain. Alcohol and tobacco intensify pain.

IDIOPATHIC NEURALGIA.

No such history. Pain sharp at onset. Pain paroxysmal with free intervals. Pain relieved by pressure. Muscular movements intensify pain. Not so.

In all doubtful cases the urine should be examined at least several times to make perfectly sure that no kidney lesion exists.

CHRONIC FRONTAL SINUSITIS.

Any age after twenty years. Any age after 20. History of an acute attack.

Subjective symptoms inter- No subjective sympmittent.

Nasal discharge intermittent. No nasal discharge. Dilatation of sinus very rare. Always present.

MUCOCELE. 4271

MALIGNANT TUMOR.

Past forty years of age. No history of acute stages. Subjective symptoms progressive.

May be constant or absent. May or may not be present.

Examination of the nose shows:

Changes in mucosa. No changes. Sounding of frontal sinus Sinus cannot be produces purulent secretion. sounded.

No changes.

Sinus impossible to sound when disease is located around ostium.

^{415.} Coakley: Frontal Sinusitis: Diagnosis, Treatment and Results. Annals of Otol., Lary. and Rhin., Sept., p. 452, 1905. 416. Mosher: The Use of the X-ray in Sinus Disease. Laryngoscope, p. 114, 1906. 417. Goldman and Killian: Beiträge zur klinischen Chirurgie, 1907. 418. Chisholm: Skiagraphy in the Diagnosis of Frontal Sinusitis. Annals of Otol., Lary. and Rhin., p. 979, Dec., 1906. 419. Beck's Atlas of Radiography, 1910. 420. Tilley: Some Points in the Differential Diagnosis of Chronic Suppurative Passinusitis, with Discussions of Chronic Suppurative Passinusitis, with Discussions of Chronic Suppurative Passinusitis, with Discussions of Chronic Suppurative Passinusitis, Poles of Chronic Suppurative Pa sion. Trans. 1st Internat. Lary.-Rhin. Congress, p. 214, 1908. 421. Valude: De la mucocèle du sinus frontal. Annales d'oculistique, Dec., 1899.

PROGNOSIS.

In the strictest sense of the word the ultimate prognosis for chronic frontal sinusitis is good. It must not, however, be inferred that absolute healing, i.e., a return of the normal, invariably occurs; on the contrary, despite all therapy and operative procedures, frequently enough a more or less constant leakage often remains. The immediate prognosis after any form of treatment (the radical methods excepted) is, however, an exceedingly uncertain proposition.

A patient presents himself suffering with an old case of chronic frontal sinusitis which has never been treated. We find hypertrophies occluding the drainage passages, with certain stagnation of the secretion. Can we promise him a cure by intranasal procedures? Probably not. Although every indication points toward favorable results following such measures, nevertheless, certain tissue changes may have taken place in the mucosa of the sinus which preclude restitutio ad integrum. Improvement will undoubtedly take place up to a certain point, then the course of the disease will remain unchanged. Free drainage, while essential in such cases, is not a panacea, as many disappointing experiences have taught us.

During the long course of the disease, areas of degeneration of the mucosa from long-continued suppuration have occurred. No amount of ventilation or drainage will remedy this defect, as those diseased portions of the mucous membrane will continue to secrete so long as they are present. This fact explains the cause of failure in those intranasal operations which depend upon the installation of free drainage by enlarging the drainage passages.

For this reason we must exercise the greatest circumspection in making prophecies after any form of conservative treatment in this disease. So far as the subjective symptoms are concerned (and, after all, these are the source of the patient's complaints), much more can be promised. These depend largely upon the condition of ventilation and drainage. In those uncomplicated cases where absolutely unhindered drainage has been installed, the most distressing symptoms have invariably disappeared.

The pain is always mitigated, discharge is greatly lessened, and, above all, those nervous and mental manifestations which are infinitely the *bête noire* of the entire symptom-complex rapidly disappear. The discharge resolves itself into thin, serous oozing,

which may even cease entirely and the patient, to all intents and purposes, be cured. The first acute coryza, however, will cause the mucosa to again throw off a purulent exudate, which, during the natural course of the disease, again gradually diminishes and finally ceases. This cycle will continue ad infinitum, unless more radical measures are instituted.* Coakley 367 reports 14 per cent. cured by intranasal treatment, 51 per cent. improved, and 35 per cent. result unknown.

So far as the patient is concerned it is a personal equation under the circumstances whether he considers himself cured. Some individuals are but little annoyed by a more or less constant discharge from the nose with occasional headaches. Others brood over such a condition, and, by magnifying in their imagination their symptoms, remain dissatisfied until radical procedures have been adopted.

When the bone has become affected or complications have supervened, the establishment of drainage has little influence upon the course of the disease. The prognosis after a radical operation is exceedingly good, provided complications, particularly intracranial, have not occurred, for by this means it is possible to inspect all parts of the sinus cavity and remove those portions which appear diseased and would protract the period of healing.

TUBERCULOSIS.

That this affection of the frontal sinus is very rare is proved by the fact that but nine cases have been reported, of which two have been recently added by Thomas. These have invariably occurred in individuals who had tuberculosis of some other portion of their bodies. The infections usually ran a chronic course, requiring months and even years after the first symptoms referable to the frontal sinus appeared until a frontal fistula resulted. The perforation of the sinus wall, however, usually occurred during an acute attack. Extensive disease of the surrounding bone is always present with degeneration of the sinus mucosa into a cheesy, necrotic mass. Only an extensive radical operation, thoroughly removing all diseased tissue, offers any hope for recovery.

SYPHILIS.

It is doubtful if a genuine non-gummatous case of syphilitic frontal sinusitis has ever been observed. The frontal bone, however, is a seat of predilection for attack during the third stage of the

^{*}As a matter of fact, simple, uncomplicated cases of chronic frontal sinusitis rarely go on to radical operation.

⁴²¹a. Thomas: Tuberculosis of the Frontal Sinus. Journ. Am. Med. Asso., July 24, p. 308, 1915.

disease. It is possible that this might be confused with a tubercular infection. Should such an uncertainty arise, the Wassermann and luetin tests will speedily establish the diagnosis.

CHRONIC COMPLICATIONS. 421b

That the frontal sinus more often is the seat of complications than its fellow cavities is due to the following anatomical facts:

- 1. It communicates with both the brain and the orbit in a much larger area.
- 2. Intimate connection exists between the veins and lymphatics of the sinus mucosa and those of the dura mater and meninges.
- 3. The walls are frequently very thin and, indeed, often show dehiscences.
- 4. It often contains numerous projections and fossa which allow the infecting micro-organisms to remain undisturbed, thus favoring their virulence and toxicity.
- 5. The cerebral wall contains numerous small foramina for the transmission of veinlets through which micro-organisms can find entrance into the cranial cavity.

The frequency with which complications follow chronic frontal sinusitus is uncertain, as precise statistics are practically unavailable. However, Gerber puts it at 5 per cent., though admitting that his percentage is somewhat higher than other rhinologists.

Complications occur much oftener in (a) older individuals, (b) in males, and (c) on the left side. The larger the sinus the more predisposition toward this eventuality.

POSSIBLE PATHS OF INFECTION.

1. By direct continuity: Ulceration occurs in a given area on the sinus mucosa which communicates to the immediate underlying bone and results in the formation of a carious or necrotic spot. The inflammation continues through the bone, eventually causing some lesion in the neighboring part, depending upon the wall affected: if the orbital wall is diseased, subperiosteal abscess, periorbitis, periorbital abscess, or orbital phlegmon; if the posterior or meningeal wall, various forms of meningitis, sub- or intradural abscess.

421b Gerber: Die Komplikationen der Stirnhöhlenentzündungen. Berlin, 1909.

- 2. Through congenital or acquired dehiscences: When a dehiscence is present, the sinus mucosa lies in direct contact with the dura and perimeningeal structures; therefore, deep infection of the mucosa is practically equivalent to inflammation of the dura.
- 3. Through the venous anastomosis (Fig. 140): The investigations of Kuhnt⁹⁸ have shown that the veins of the frontal sinus communicate freely both with those of the orbit and of the brain. According to Zuckerkandl,⁴²² a direct communication also exists to the superior longitudinal sinus.
 - 4. Through the passages for the optic nerve and ophthalmic vein.
- 5. Through the lymph-channels: Andre,⁴²³ having made a special study of this subject, has conclusively demonstrated the lymphatic connection between the free meningeal spaces and the mucosa of the nose and frontal sinuses. Falcone ⁴²⁴ has also found a direct connection between the lymphatics of the mucosa of the frontal sinus and those of the subdural and subarachnoidal spaces. This was accomplished by injecting substances from the meninges which filled the lymphatic channels in the frontal sinus without entering those of the nasal mucous membrane. Of all these possibilities, the first, *i.e.*, by direct continuity, is by far the most important.

The actual complications may be divided into: 1. Those affecting the sinus itself. 2. The oculo-orbital. 3. The intracranial.

Those affecting the sinus itself; changes in the bones: (a) Periostitis and subperiosteal abscess. These changes may affect any of the sinus walls, although the spot of predilection appears to be on the orbital partition. They are characterized by a point of exquisite tenderness appearing on the inferior wall near the inner angle of the eye. The upper lid is swollen and ædematous, sometimes so inflamed as to completely close the eye. The pathological changes in the periosteum consist of a thickening, agglutination and discoloration; punctiform hemorrhages with thinning and softening of the underlying bone. These forms of complications appear more frequently associated with the acute form of frontal sinusitis.

(b) Caries and necrosis. These osseous affections appear mostly on the inferior and anterior walls and may range from the size of a needle puncture to ulceration of the entire wall. They

^{422.} Zuckerkandl (45), S. 356. 423. Andre: Recherches sur les lymphatiques du Nez et des Fosses Nasales. Ann. des mal. de l'orielle, etc., T. 31, p. 425, 1905. 424. Falcone, quoted by Sieur and Rouvillois: Traitement chirurgical des antritis Frontales. Arch. inter. de Laryn., T. 32, p. 398, 1911. (Original in Il Tommasi, No. 24, 1907.)

are usually due to occlusion of the drainage passages either through an acute coryza or polypoid changes. Influenza and the infectious diseases (scarlet fever, diphtheria, measles, and erysipelas) also appear to play an important causative rôle. In contradistinction to periostitis and ostitis, caries and necrosis appear most frequently associated with chronic frontal sinusitis. The symptoms of these affections are similar to those of periostitis, except greatly intensified, particularly the headache. Occasionally this is so severe as to simulate a true cerebral complication. General symptoms, as chills and fever, nausea, vomiting, sleeplessness, dizziness, and vertigo, and general lassitude, have been observed and described by numerous authors.

(c) Dilatation of walls. This results chiefly from cysts, muco-celes, and hydrops of the sinus, although Gerber ⁷⁸ insists that it may also be dependent upon a pure empyema which has become encysted through occlusion of drainage. We do not propose to dispute this assertion with such eminent authorities (Killian ⁴²⁵ and Gerber), yet from a purely physiological standpoint it would seem curious why a stronger wall (anterior) would yield before a weaker (posterior) to a uniform internal pressure from pent-up secretion. That the condition is a great rarity even these authorities freely admit.

Mucocele.—Several theories have been advanced for the formation of these mucoid collections: 1. From a previously-existing sinusitis which had never become infected or had lost its virulence, absolute occlusion of the ostium being presupposed. 2. From a cyst in the sinus mucosa which had retained its secretion. 3. From an enlarged anterior ethmoid cell. Traumatism is usually the immediate causative factor. These swellings progress slowly and, as a rule, without much pain, and are capable of reaching an enormous size, as is well illustrated by the classical case of Barthausen (Fig. 141), in which the eyeball was dislocated almost below the nasal apertures. Their contents are quite characteristic, being composed of a mucoid substance of grayish, brownish, and even a chocolate color, being inodorous and usually sterile. They are, however, capable of infection, in which event

^{425.} Killian: Heymann's Handbuch. Die Nase, S. 1124, 1900. 426. Logan Turner: Mucocele of the Nasal Accessory Sinuses. Edin. Med. Journ., Nov. and Dec., p. 396, 481, 1907. 427. Onodi: Die Mucocele des Siebbeinlabyrinths. Arch. f. Lary., Bd. 17, S. 415, 1905. 428. Sprenger: Ein Fall von Schleimhauteyste der Stirnhöhle. Arch. f. Lary., Bd. 19, S. 136, 1907. 429. Avellis: Die Entstehung der Nichttraumatichen Stirnhöhlenmucocele. Arch. f. Lary., Bd. 11, S. 64, 1901.

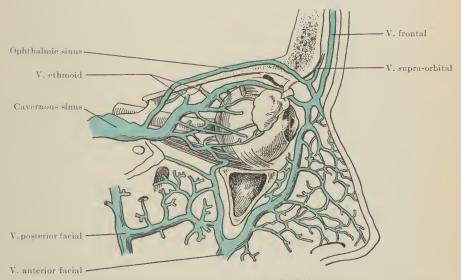

Fig. 140.—Venous anastomoses of the nose and orbit, showing intimate relation. (After Quain.)



a true empyema is formed. The dilatation affects all of the walls of the sinus, and takes on the character of a continual reabsorption and thinning of the osseous structure rather than an actual dilatation. In old cases the walls may have lost entirely the bony consistency, which has been replaced by a tough membrane of connective tissue. The inferior wall is usually the first to show reabsorptive changes, which may in time cause that entire structure to disappear. The posterior or cerebral wall is affected next, or perhaps simultaneously, but is not absorbed as quickly as the former; however, the extent of reabsorption may be so great as to expose three or four square inches of the dura over the frontal lobe. Dislocation of the eyeball occurs sooner or later from mucocele of the frontal sinus, and is always in the direction of downward and outward, in contradistinction to outward from the ethmoid and forward from the sphenoid.

The differential diagnosis between mucocele of the frontal sinus and orbital tumors occasionally offers some difficulties; however, needle puncture with aspiration will acquaint one with the character of the contents. Fluctuation is another sign which malignant tumors of the orbit do not present.

Hydrops 430 of the frontal sinus is, to all intents and purposes, a mucocele with clear watery contents. It is probably due to a serous outpouring into the sinus with closure of the ostium—a condition which has continued for years.

Fro 111 - Fromove muccele of the

Fig. 141.—Enormous mucocele of the frontal sinus dislocating the eye downward and outward. (After Barthausen).

Pyocele is either an infected mucocele or a closed-in empyema in which the virulence of the infecting organism gradually became less effective until it reached a condition of innocuousness, the volume of the collection of purulent material remaining as before. All of these conditions are extremely chronic and require years before attaining any considerable growth.

Oculo-orbital complications: These complications are usually antedated by some of the bone affections, particularly caries and necrosis.

^{430.} Lichtwitz: Ueber die Erkrank. d. Sinus oder Nebenhöhlen der Nase. Prager med. Woch., S. 311,

They may be divided into the following:

- 1. Affections of the orbit and cellular tissue.
- 2. Affections of the adnexa.
- 3. Affections of the bulb.
- 4. Functional disturbances.
- 1. The beginning stage of an orbital complication is an inflammatory swelling of the orbital cellular tissue. This is always associated with a more or less persistent ædema of the upper eyelid. The inflammation may be arrested at this point and gradually recede, only to appear again with greater severity on the next occasion of acute exacerbation of the frontal sinusitis. More often, however, it progresses in ratio to the virulence of the infection, with the formation of an orbital abscess, or, in favorable cases, with a subperiosteal abscess and fistula. Diplopia is one of the most important symptoms in the earlier stages of this affection, as well as interference with the mobility of the bulb. Central scotomas are rare, being associated almost exclusively with affections of the posterior ethmoidal and sphenoidal sinuses.
- 2. Affections of the adnexa.⁴³¹ The lids, tear-sac and duct, and external muscles are also subject to various affections through compression, infection, and toxic influences.
- 3. Affections of the bulb. Dislocation of the bulb depends upon dilatation of the sinus walls, particularly the orbital from mucocele, pyocele, etc., and may take place without inflammatory appearances. Subperiosteal abscess causes forward and outward dislocation of the bulb, usually accompanied with inflammatory symptoms in the latter. The bulb may also become directly infected through the invasion of micro-organisms from the diseased sinuses.
- 4. Functional disturbances. Disturbances of function sometimes occur without the slightest sign of any inflammation outside of the sinus. Various causes have been attributed to this condition, such as nervous reflex disturbances of circulation and reabsorption of toxins from the affection cavities.

Intracranial Complications.* 382—The cerebral complications, like the orbital, are usually dependent upon the primary occur-

^{*} For a detailed and minute treatise on this subject, with extensive references, the reader is referred to the above-cited monograph of Gerber's (also 382).

^{431.} Hoffman: Die Beziehung der entzund. Orbitalerkrankungen zu den Erkrank. der Nebenhohlen der Nase. Verh. deutsch Lary., S. 91, 1907.

rence of some osseous lesion in the sinus walls. Occasionally, however, the bone has been found to be macroscopically intact. Under these circumstances the perforating veins must have transmitted the infection. The various routes by which the infection can find its way into the cranial cavity have been already enumerated (see General Complications). Intracranial lesions dependent upon chronic frontal sinusitis may be classified as follows:

1. Circumscribed plastic inflammation of the dura mater, corresponding to the adjoining area of diseased bone. After the disease has penetrated the bone, that portion of the dura lying in apposition loses its shining aspect and appears hyperæmic, thickened, and occasionally discolored. If the process continues, granulations and plastic exudate begin to form, which soon results

in agglutination of the dura with the overlying bone.

2. Circumscribed purulent inflammation of the dura mater (extradural abscess). The above process (circumscribed plastic) may become purulently affected, thus constituting either a circumscribed ulceration or an extradural abscess. The formation of the latter occurs between the bone and the dura, and is dependent upon the formation of a plastic exudate at the line of demarcation between the healthy and diseased tissue, thus forming a barrier between the purulent collection and the general extradural space.

3. Pachymeningitis interna, intra- and sub-dural abscess. When the inflammation reaches such intensity that the dura is unable to withstand its attack, the infection penetrates it, reaches the pia mater, and causes inflammation of this structure. If the purulent process becomes encysted, an intra- or sub-dural abscess results, otherwise the infection spreads over a considerable portion of the surface of the pia, resulting in diffuse purulent internal

pachymeningitis.

4. Brain abscess. 431a This grave complication of frontal sinusitis is fortunately an exceedingly rare one as up to 1914, Boenninghaus 431b was able to collect but 87 cases. The prodromal symptoms are usually not well marked and are often conspicuous by their absence, however, certain manifestations occur which should be considered as significant, one of these being the headache. If this

⁴³¹a. Leegaard: Cerebral Abscesses of the Frontal Lobe Originating from the Frontal Sinus and Other Intracranial Complications Resulting from Inflammatory Processes of the Nasal Accessory Sinuses. Annals of Otol., Rhino. and Laryng.. March, 1919. 431b. Boenninghaus: Die Operationen bei den intra-kraniellen Komplikationen der entzündlichen der Nebenhöhlen. In Katz, Preysing u. Blumenfeld. Handb. der spec. chir. etc. Bd. 3, 1914.

becomes very violent, more so than even could be reasonably expected in the most severe type of uncomplicated frontal sinusitis, the chances are that some cerebral condition underlies the sinus affection. If the pain persists after the sinus has been opened and completely freed from its pathological contents, it is extremely probable that involvement of the deeper structures has already taken place.

Symptoms pointing directly to the frontal lobe are rarely manifest except when the abscess extends well backward, then signs of brain pressure such as paresis and hemiphlegia appear. In all cases of frontal sinusitis in which improvement does not follow the external operation, brain abscess should be suspected.

Treatment. This, of course, is surgical and consists of evacuation and drainage. The posterior wall of the sinus must be made freely accessible even if removal of more of the anterior wall is necessary. A search is then made for any suspicious area such as a slight discoloration or fistulous opening. If one of these is found, the opening is enlarged at this point but in any event the dura must be laid bare, in area at least the size of a dime or larger. Puncture should then be made with a thick needle in order to avoid wounding the vessels of the pia unless the dura is badly discolored or a fistula is present, in which event the dura is incised with a sharp pointed knife before the puncture is attempted. The needle or knife used for puncturing can safely be inserted up to 2.5 centimetres without danger to the lateral ventricles. If pus is found, a crucial incision is made in the dura and the cavity drained but not in a continuous stream. A strip of iodoform gauze is inserted as far as the abscess cavity in order to keep the wound open and allow good drainage; the first dressing changed in twenty-four hours and thereafter, every two or three days depending upon the amount of secretion. Confinement to bed for four to six weeks is essential even though the patient appears quite well as sudden death has been reported from cerebral ædema in a patient getting up too soon. Macewen^{431c}

Even when a cerebral abscess has been successfully located and

⁴³¹c. Macewen: Progenic infective diseases of the brain and spinal cord. Glasgow, 1893.

opened, there remains the danger of a secondary abscess forming posteriorly. This must constantly be borne in mind as the occurrence of one of these may quickly turn an apparently favorable case into one that is hopeless. In operating, our one thought should centre itself on the installation of a free outlet for the purulent material with the least possible trauma to the surrounding tissues for despite every effort the prognosis is very grave, as up to the present, I have found reported only 33 cures in 88 cases of which had been subjected to operation, 431d, 431e but this is misleading as the mortality of true brain abscess is over 70 per cent. following operation and 100 per cent. where surgery is not applied.

5. Thrombophlebitis results when the purulent material is carried directly into the longitudinal sinus and finds a place of lodgement along the walls. Pyæmia is usually the ultimate sequel of this condition.

Although individual mention has been made of these conditions, yet they rarely occur singly, one being a forerunner of the other, depending upon the virulence of the infection and the

⁴³¹d. Denker, Alfred,: Rhinogener Frontallappenabsces und extraduraler Abscess in der Stirngegend, durch Operation geheilt. Archiv. f. Laryng., etc., Bd. 10, S. 411, 1900. 431e. Butzengeier, O.: Zur Chirurgie des Stirnhirnabscesses. Ein Fall von geheiltem Stirnhirnabscess. Munchener med. Wochenschr. No. 45, 1911. 431f. Cargill: Abscess in the Left Cerebral Frontal Lobe, Originating from Nasal Suppuration in the Left Frontal Sinus. Journ. of Laryng., p. 379, 1908. 431g. Weiner, Alfred,: Abscess in the Frontal Lobe of the brain after chronic frontal sinusitis. N. Y. Med. Record, Oct. 22, 1910. 431h. Grünwald, L.: Stinkende Naseneiterung. Empyem beider Stirnhöhlen, cariose Zerstörung der Hinterwand derselben, rechtseitige Pachymeningitis, Abscess des Frontallappens. Trepanation, Heilung. Münchener med. Wochenschr., No. 20, 1895. 431i. Herzfeld: Rhinogener Stirnlappenabscess, durch Operation geheilt. Berl. kl. Wochenschr., No. 47, 1901. 431j. Rische, Hans: Ein erfolgreich operierter Hirnabscess nach Stirnhöhlenerkrankung. Zeit. f. Ohrenhk., Bd. 62, 1911. 431k. Rawling: A case of Chronic Abscess of the frontal lobe. Trans. Med. Soc. of London, 1907. 4311. McCoy: Report of two cases of Brain Abscess in the Frontal Lobe. Ann. Otol., Rhin. and Laryng., p. 287, 1910. 431m. McCullagh: Abscess of the Frontal Lobe Simulating Frontal Sinusitis. Trans. Am. Laryng., Rhino. and Otol. Soc. 1920. 431m. Walker, N.: Abscess of the Frontal Lobe of the Brain Following Empyema of the Frontal Sinus. Liverpool Med. Chir. Journ., Jan., 1912, p. 189. 4310. Lynch, R. C.: Abscess of Frontal Lobe of Brain. Amer. Laryng. Ass'n., p. 144, 1917. 431p. Lynch, R. C.: Brain Abscess, Recovery. Personal Communication. 431q. Harris: A case of Brain Abscess Dependent upon Empyema of the Frontal Sinus. Annals of Otol., Rhino. and Laryng. Sept., 1919. 431r. Dean: Brain Abscess, Recovery. (Evacuation Through Nose) Personal Communication. 431s. Hardie: Brain Abscess, Recovery. Personal Communication. 431t. Haugseth: Fall von geheiltem rhinogenem Gehirnabszess. Ref. Centralbl. für Laryngologie, S. 181, June, 1920. 431u. Mackenzie, Dan.: Brain Abscess following frontal sinusitis. Operation. Recovery. Laryngological Section, Roval Society of Medicine, Nov. 1914. 431v. Pierce: Discussion. Trans. Amer. Laryngological Assn., p. 75, 1922.

powers of endurance of the patient, for death claims practically all of the sufferers—certainly, if the disease has acquired any considerable headway. As rhinologists our one and only chance lies in the immediate recognition of these cerebral complications at their very onset and the institution of appropriate radical treatment. It must always be borne in mind that a brain abscess, once formed, offers a far better prognosis for ultimate recovery than during its early or formative period, for the fact of a circumscribed collection of pus is proof that the patient is responding to an effort of nature to limit the pathologic process and thus bring about a cure. surgeon can lend timely aid in this direction by establishing early drainage with the least amount of trauma and subsequent infection to the surrounding healthy brain tissue. 431b That this may be successfully accomplished is well illustrated in the case of Stone, 431a in which a cure was brought about in a case of intracranial involvement from frontal sinusitis by exploration and drainage even though the patient had been seized with convulsions, also, two of brain abscess from chronic suppuration of the frontal sinus that were cured by opening and drainage. 431c, 431d That this is most difficult, often impossible, will be shown under the following heading.

Diagnosis.—The symptoms of beginning meningeal complications and those of a severe attack of uncomplicated frontal sinusitis may be, to all intents and purposes, identical. The course of a severe frontal sinusitis may continue for days unchanged, when suddenly threatening symptoms supervene and on operation a meningeal complication of considerable extent is discovered. This is peculiarly applicable to those cases of meningitis following frontal sinus disease. Usually, however, certain symptoms manifest themselves at the onset of the complication.

In the first place, there is a decided but indefinite change in the general condition of the patient. This may take the form of an intensity in the headache, which also changes in location. If the pain was previously limited to the frontal region, the entire cranium becomes involved. The sudden appearance of an ædema of the upper lid on the affected side is of the greatest diagnostic importance, denoting the beginning of cerebral invasion, and de-

⁴³¹a. Stone: Long Island Med. Journ., Nov., 1917. 431b. Berens: Brain abscess From Chronic Suppuration of the Frontal Sinus. Ann. of Otol. Rhin. and Laryng., p. 341, 1917. 431c. Mollison, W. M.: Case of Frontal Sinus Suppuration: Suppurative Meningitis for Fourteen Days: Operation and Recovery. Proc. Royal Soc. Med., Section on Laryng., June, 1918. 431d. Leegaard: Cerebral Abscesses of the Frontal Lobe Originating from the Frontal Sinus and Other Intracranial Complications Resulting from Inflammatory Processes of the Nasal Accessory Sinuses. Annals of Otol. Rhino. and Laryng., March, 1919.

mands instant surgical intervention. Marked changes in the eye-grounds also demand careful attention. Sudden heat flashes frequently appear. The patient at first seems disquieted, sleepless and restless, although no definite cause can be attributed to these symptoms. As the complication develops the physiological changes give way to actual meningeal manifestations, such as vertigo and dizziness, nausea and vomiting, and photophobia. Neither the pulse nor the temperature is characteristic, as sometimes there is fever, sometimes subnormal temperature. The pulse may be fast or slow, but the former is usually the case. When the complication has actually taken place, symptoms of stupor, delirium, etc., with all the appearances of cerebral irritation or compression, appear.

Thrombophlebitis following frontal sinus empyema is such a rarity that it will be described under the sinus from which it most commonly originates (sphenoid).

TREATMENT.

When an ordinary uncomplicated case of chronic frontal sinusitis presents itself for treatment we are confronted by one of the two following possibilities: either that (a) the institution of free drainage and ventilation will bring about a cure, or, at least, an amelioration of all symptoms, so that only a thin serous discharge persists; or that (b) the sinus mucosa has undergone such changes as to preclude the possibility of a cure except through radical operative measures.

A certain amount of information regarding these probabilities may be obtained by rhinoscopy. If the middle passage seems occluded by any of the conditions previously mentioned (see page 246), we would naturally infer that these stand in direct relation to the subjective symptoms. If, on the contrary, the drainage passages seem patulous, the prospect of a successful issue following continued irrigation is considerably diminished. In doubtful cases the radiograph may throw considerable light upon the condition, especially upon the presence of finger-like projections with foci of disease at their extremities, as well as partial septa and fossæ-hiding areas of hypertrophied and granular patches of mucosa.

Let us then consider that we are called upon to treat an ordinary case which has never before been under special treatment. What procedure shall we primarily adopt? Our first thought will be to

ascertain whether the continually-forming secretion in the frontal sinus finds an unhindered passage into the nose. This is the first principle in the treatment of any sinus affection and applies particularly to the frontal, as the ostium lies in the most favorable position for constant drainage. Presuming that no polypoid formations are present, we note that the middle turbinate is either swollen at its anterior extremity so that it encroaches on the middle nasal passage, or it lies sufficiently close to the lateral nasal wall to effectually prevent the passage of a sound into the sinus.

As it is absolutely essential that this structure should be removed from its position, two courses are open: 1. Infraction of the middle turbinate. 2. Resection of the anterior third of the middle turbinate. Infraction of this structure is contra-indicated when the nasal septum is deviated toward the affected side or the turbinate is so enlarged as to prevent its dislocation. Let us suppose, however, that all conditions were favorable for this procedure and it was successfully accomplished. (For technic see p. 233.) As no bleeding to obstruct our vision has occurred, we proceed immediately to the introduction of a suitable sound, which is followed by a catheter and irrigation.

This procedure often temporarily relieves the patient, but a permanent cure rarely results, for the following reasons: The infracted turbinate shows a marked tendency to resume its original position and, the permanent ventilation being thus interfered with at the next attack of acute rhinitis, the sinus will start anew to suppurate with return of the original symptoms.

Suppose, despite the room acquired by breaking the turbinate against the septum, it does not suffice for proper irrigation, what is the next step to pursue? We can now procure more room only by sacrificing a certain amount of tissue, and that best adapted for our purpose is the anterior third of the middle turbinate.

RESECTION OF THE ANTERIOR PORTION OF THE MIDDLE TURBINATE.

Technique: 1. Cleanse the nares with douches of warm saline solution.

2. Cocainize middle turbinate with 20 per cent. solution of cocaine with few drops of adrenalin chloride, care being taken to introduce the cotton pledgets as high up as possible in the middle nasal passage between the bulla and turbinate, as well as between the turbinate and septum. Repeat this several times and wait at least fifteen minutes.

3. Pry out the turbinate from the lateral nasal wall if necessary and introduce scissors on each side of the turbinate at its anterior attachment, pushing them well up until firm resistance is encountered. (Fig. 134.)

The cribriform plate cannot be injured by this procedure, as the outer blade will meet with firm resistance before the inner is near this structure. As the shank of the snare must occupy this incision it is important that it be made correctly and as high as possible.

4. The turbinate is severed by one firm cut of the scissors and the shank of the snare worked gently upward until it reaches the highest extremity of the cut, the loop encircling the turbinate about at its middle. (Fig. 136.)

It sometimes requires considerable patience to successfully carry out this manœuvre, as the loop often catches on various obstacles before finally reaching its position. No end of trouble, however, should be spared, as the successful application of this step has much to do with the ultimate result of the operation.

5. The snare is slowly but firmly contracted until the end of the wire cuts through the turbinate and disappears into the shank of the instrument.

In preparing the snare it should always be tested to ascertain that the end of the loop will completely sink into the shaft, otherwise it may be necessary to readjust it in the midst of the operation.

Little or no bleeding will occur if the parts have been sufficiently adrenalized.

- 6. Remove the severed piece with a pair of serrated alligator forceps; otherwise it may be pushed farther into the nasal cavity and ultimately lost.
- 7. Remove any irregular portions of loose bone or membrane with the cutting forceps. An attempt should now be made to sound the sinus, which will succeed in 95 per cent. of all cases. After the successful introduction of the instrument the patient should be allowed to remain away for several days until healing sets in. Lavage should now be regularly instituted and continued for an indefinite time, depending upon the condition of the patient.

The question as to how long lavage should be continued depends upon a great number of eventualities, including the personal views of the rhinologist as to the indications for radical procedures. This perhaps explains why certain operators report many more operations than their colleagues of equal experience in number of patients treated. If the subjective symptoms are greatly ameliorated and the patient is fairly comfortable, the indications for further operative treatment lies entirely with him, as no complications are to be feared as long as free drainage continues. That this conservative course is the proper policy to pursue is shown by the scores of patients who have recovered after months of treatment. Hajek tersely brings out this point by reporting a case which refused operation although it was apparently indicated. He chanced to meet the patient about a year afterwards, and on noting his perfect health, inquired who had performed the operation. He was surprised to receive the answer that it had completely healed of its own accord.

Should the disease apparently succumb with the exception of a slight discharge, it is well to inject a medicated liquid after the lavage. A 2-5 per cent. solution of nitrate of silver frequently reaches the chronically diseased areas and brings about entire cessation of the secretion. The head of the patient should be inclined strongly forward immediately after the injection, so as to allow the fluid to remain in contact with the diseased mucosa as long as possible. It must, however, always be borne in mind that this sinus once diseased constitutes a weak spot in the human economy which is always liable to become reinfected.



Fig. 142.—Burrell's nasal shave.

Suppose, in spite of frequent irrigations, the condition of the patient showed very little improvement, should we advise an external operation? When we consider the probabilities why improvement has not taken place in that sufficient drainage and aëration have not been established and that intranasal measures are still open to us, this question should be answered in the negative. It is yet possible to obtain considerably more room by resecting the uncinate process and curetting the anterior ethmoid cells lying in apposition to the semilunar hiatus. The fact that the ethmoid cells are practically always involved strengthens considerably the indications for this form of operative procedure.

RESECTION OF THE UNCINATE PROCESS.

Technique: 1. Cocainize the parts as before.

- 2. Introduce a modified hook (Fig. 142) over the uncinate process and by a quick jerk tear it loose from its attachment. (Fig. 143.)
- 3. Curette the hiatus from behind forward and above downward until the opening is considerably widened. (The ethmoidal bulla must be removed if it interferes in any way with this procedure.)

^{432.} Worthington: The Intranasal Frontal Sinus Operation; the Accessibility of the Sinus and the Prognosis of the Operation. Laryngoscope, p. 940, 1909.

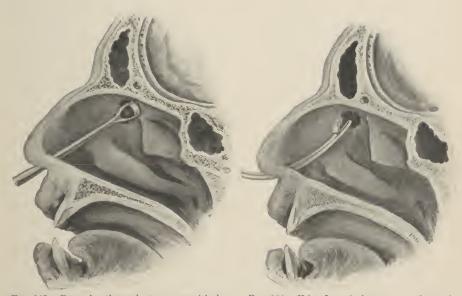

Fig. 143.—Removing the uncinate process with the nasal shave.

Fig. 144.—Using Lange's forceps to enlarge the naso frontal passages.



Great care must be exercised not to forcibly push the end of the curette too far upward, lest the cribriform plate be injured. The direction of the curette must never be outward for fear of traumatism to the orbital plate, particularly through the lachrymal fossa.

4. Remove all hanging débris and projecting bony spicules with a Lange forceps (Fig. 144), sounding the opening from time to time until it appears quite patulous and as large as possible under the existing circumstances. (Fig. 145.)

Bleeding may prove a source of serious inconvenience to the operator at this point, and if it cannot be controlled by the application of gauze soaked in adrenalin 1-1000, the completion of the operation had best be postponed for two or three days.

After this procedure it is often possible to introduce a fairly large hard-rubber Eustachian catheter and irrigate the sinus with a stream of considerable size. The pressure at the beginning, however, must be moderate, otherwise disagreeable results, such as syncope or severe pain, might ensue. This treatment, followed by regular lavage and the occasional removal of exuberant granulations, offers the best possibilities for cure by intranasal treatment.

INGALS'S INTRANASAL OPERATION. 433-435a

The rationale of this operation is to enlarge the fronto-ethmoidal passages with an electric burr to such an extent that good drainage is insured. A self-retaining gold tube is then inserted to prevent narrowing from granulation tissue formation.

Technique: 1. Cannula introduced into sinus and cavity washed out with a warm saturated solution of boric acid.

- 2. Anæsthetize with 20 per cent. cocaine hydrochloride in a solution 1-1000 suprarenalin, applying it to the frontal sinus through the long silver nozzle of a syringe; about one-third minim every ninety seconds, five or six times. A weaker solution is used in the nares before the manipulations are begun.
- 3. Introduce steel pilot and, with the patient in a sitting position, administer ethyl chloride for a minute or two.
- 4. Remove handle from pilot, slipping on the hollow burr, and attach to dental engine.

^{433.} Ingals: New Operation and Instruments for Draining the Frontal Sinus. Laryngoscope, p. 644, 1905. 434. Ingals: Intranasal Drainage of the Frontal Sinus. Laryngoscope, p. 113, 1910. 435. Ingals: Intranasal Drainage of the Frontal Sinus. Journ. Am. Med. Assoc., p. 1502, May 9, 1908. 435a. Ingals: Intranasal Drainage of the Frontal Sinus. Ann. of Otol. Rhin. and Laryng., p. 656, 1917.

- 5. Push burr up into the nares until it engages in the lower end of the nasofrontal canal. (Fig. 146.)
- 6. The electric current is now applied and the burr gently pressed upwards, so that in two or three seconds it cuts its way into the frontal sinus.
- 7. Introduce packer into the enlarged canal and pack sinus with gauze saturated in 20 per cent. solution chloride of zinc, allowing it to remain five minutes.
- 8. A gold tube (Fig. 147), the upper end of which has been sprung together and covered with a gelatine capsule, is slipped



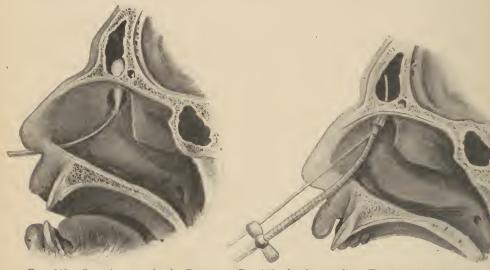

Ftg. 145.—Operation completed. Cotton carrier armed with a large wad of cotton easily penetrating the opening into the frontal sinus.

Fig. 146.—Ingals operation. The flexible burr boring into the frontal sinus.

on an applicator and passed up the canal as far as possible into the frontal sinus.

Leaving the tube in situ concludes the operation.

The gelatine capsule melts in the course of a few minutes, allowing the end to expand. After-treatment consists of regular lavage with a strong boric acid solution: the patient may be taught to do this himself. The gold tube should remain in place about four months, but may remain even longer if deemed necessary. Ingals has treated about fifty cases by this method and reports 95 per cent. of cures.

I have had no experience with this method, therefore, any endorsements or objections here must naturally be of a theoretical nature. The following points, however, may be mentioned:

1. Any rapidly revolving instrument, particularly when hidden in such proximity to the lamina cribrosa, is dangerous, even in skilled hands.

2. When a suppurating orbital cell is present, the body of the tube could

easily occlude the ostium with damming back of the secretion.

3. Where great pathological changes have taken place in the sinus mucosa the operation will probably be unavailing.

Even considering these objections, it must be admitted that in the hands of Ingals, this operation has proved to be of decided worth.

HALLE'S INTRANASAL OPERATION. 436, 437

This author removes the anterior-superior spine which forms the anterior portion of the floor of the frontal sinus, thereby creating a large and permanent opening into the nose.

Technique: After having a Roentgen photograph taken for the purpose of orientation,

1. Remove anterior end of middle turbinate.

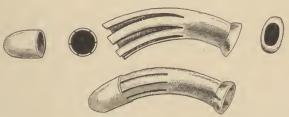

Fig. 147.—Ingals gold tube for intranasal insertion into the frontal sinus. The lower cut shows the tube with the gelatin capsule over the end.

- 2. Cocainize with 10-20 per cent. cocaine and adrenalin solution, and inject into sinus 0.5 per cent. novocaine and adrenalin solution.
- 3. Introduce sound as high as possible into the frontal sinus, over which is slid a soft, flexible metal protector which adjusts itself to the tabula interna posteriorly and to the orbit laterally.
- 4. Remove the sound and introduce drill alongside the protector. Press instrument firmly to the front and apply current, taking care to keep always close to the protector. (Fig. 148.) Any lateral deviation of the instrument must not be permitted.

During the boring it is wise to make a number of interruptions in order to inspect the parts and to allow the burr to cool. It is of the utmost importance to keep the operation under the control of the vision.

^{436.} Halle: External or Internal Operation for Suppuration of the Nasal Accessory Sinuses. Laryngoscope, p. 115, 376, 1907. 437. Halle: Arch. f. Laryng., Bd. 24, S. 249, 1911.

- 5. After the drill has entered the sinus, it is removed and a pear-shaped one substituted, which is rounded off and polished so that it cannot cut in an upward direction. With this instrument the sides of the wound are reamed off until a large, smooth opening is made into the sinus. (Fig. 148a.)
- 6. Remove polyps and degenerated mucosa with a double curette.

After-treatment: Cavity is packed with iodoform gauze, which is allowed to remain in place three to four days. A silver tube similar to Ingals's is now introduced and may remain indefinitely in situ (several months to one year). The patient is not permitted

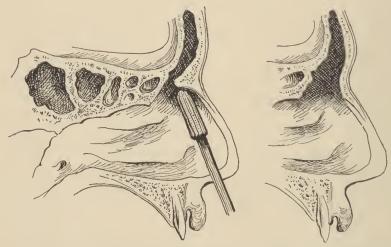

Fig. 148.—Halle's operation. Removing the anterior superior nasal spine with the drill.

Fig. 148a.—Halle's operation completed, showing the large communication between the nose and the frontal sinus.

to practise irrigation on himself, but reports once or twice weekly for this purpose. Nitrate of silver is used to control granulations.

Halle has treated 28 cases by this method, with 18 cures and one death from meningitis. One later required an external radical operation, and even then was not benefited. The entire procedure requires 5 to 15 minutes, and is followed by little or no postoperative shock.

Contra-indications: 1. In those cases in which it is impossible to sound the frontal sinus.

- 2. When the sinus is inordinately large and contains numerous ramifications.
 - 3. When complications have set in.

HALLE'S IMPROVED METHOD.437a

- 1. Cleanse the external nose and neighboring parts with alcohol and iodized benzine. The introitus is sterilized with tincture of iodine applied on a cotton pledget. The head is bound with sterile gauze.
- 2. Anæsthetization. The mucosa of the lateral wall is thoroughly painted with a 10 per cent. solution of cocaine. This is confined to that portion lying anterior to a line drawn from the anterior thirds of the middle and inferior turbinates, particularly beneath the middle turbinate in the region of the bulla. One-half of 1 per cent. solution of novocaine is injected in the mucosa in the region of the agger nasi and externally under the periosteum over the root of the nose.
- 3. Formation of the mucoperiosteal flap on the lateral nasal wall. A long, slender knife is carried as high as possible along the roof of the nose and a curved incision made through mucous membrane and periosteum, beginning in front of the anterior attachment of the middle turbinate and ending below the anterior end of the middle turbinate in the middle nasal passage. (Fig. 149, A.) A second incision is made along the nasal roof anteriorly to about the piriform aperture, then is carried downwards and ends at the anterior attachment of the inferior turbinate (Fig. 149, A). The thus-formed mucoperiosteal flap is now carefully elevated from the bone by means of a thin elevator and turned downwards and backwards, being held in place by a thin strip of gauze (Fig. 149, B). It is astonishing how much larger the operating field is made by this resection.
- 4. The anterior attachment of the middle turbinate is now freed from the ascending branch of the superior maxillary by means of scissors or a chisel and the whole turbinate pushed over towards the nasal septum. If the agger nasi is so situated as to interfere with the view, it can easily be reduced with a few blows on the chisel or smoothed down with the electric burr. All danger is avoided by careful work, as every manipulation is under direct control of the vision. After removing the débris from the broken-down anterior ethmoidal cells the opening of the frontal sinus comes clearly into view.
- 5. Removing the inferior wall of sinus. After sounding for purposes of orientation, the smallest size pear-shaped drill is introduced into the frontal ostium directly under control of the eye, and the

⁴³⁷a. Halle: Die Intranasalen Operationen bei Eitrigen Erkrankungen der Nebennöhlen der Nase. Archiv. f. Laryng., 1, Bd. 29, H. 1, S. 73, 1914.

anterior superior nasal spine (floor of the frontal sinus) removed from behind forward and above downward (Fig. 149, D). The burrs should be changed to larger sizes as necessary. The instrument should never be used on the medial side, for fear of opening the adjoining frontal sinus. The floor of the sinus is removed to whatever extent desired, the size of the opening varying between $1 \times \frac{1}{2}$ to 2×3 cm. (Fig. 149, E).

- 6. Curetting the sinus mucosa. By the introduction of sharp, flexible curettes the interior of the sinus can be thoroughly gone over (Fig. 149, D). Care must be taken not to use great force over the anterior and medial wall. The curettes, however, should be made of flexible copper, so that they will bend on the application of too great force.
- 7. The mucoperiosteal flap is now replaced, extending as far as possible into the sinus, and held in place by a strip of vioform gauze. The middle turbinate is replaced on its original position, and after a few days, even after this extensive procedure, the interior of the nose shows only, on careful inspection, any traces of the operation (Fig. 149, F).

Advantages of this method:

- 1. The middle turbinate is preserved. The function of the nasal mucosa is not impaired.
- 2. The ethmoid labyrinth can be completely exenterated, using the middle turbinate as a guide and protector against injury to the lamina cribrosa.
- 3. The frontal sinus can be opened under continual control of the eye to the greatest possible anatomical extent.
- 4. The mucoperiosteal flap, when properly replaced, prevents the formation of granulations, synechia, and scar tissue, thus guaranteeing a permanent opening into the sinus cavity.

Halle has operated upon 48 cases after this method (9/1/14); 34 have been permanently cured. The remaining 14 have shown great improvement, the secretion having reached a minimum.

GOOD'S INTRANASAL OPERATION.438

The principle of this procedure depends upon the removal of the sinus floor with a rasp after a portion of the frontal process of

^{438.} Good: An Intranasal Method for Opening the Frontal Sinus, Establishing the Largest Possible Drainage. Laryngoscope, p. 266, 1908.

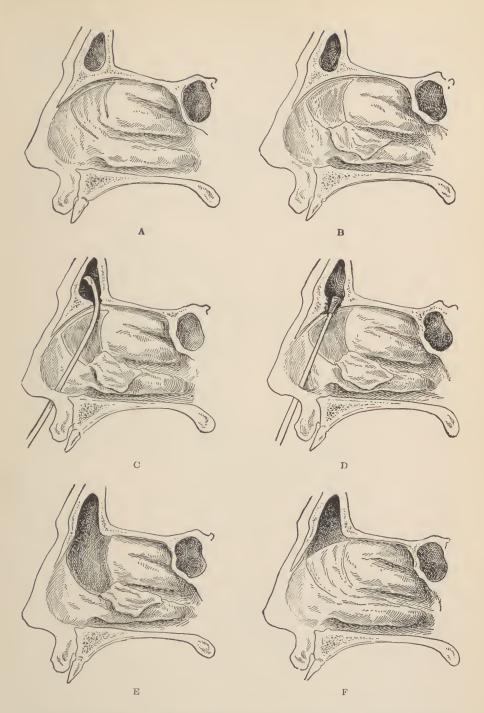

Fig. 149.—Halle's method. A. Preliminary incision. B. Flap turned back. C. Opening sinus with pear-shaped breve. D. Floor of sinus removed. E. Curetting interior of sinus. F. Flap replaced.



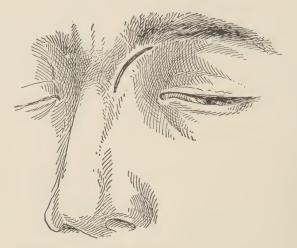

Fig. 150b.—Incision for exploratory opening of frontal sinus.

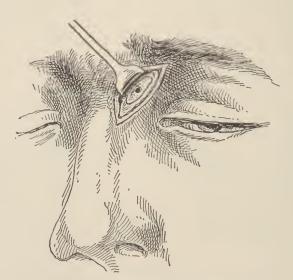

Fig. 150c.—Incision through periosteum and opening in frontal sinus.

the superior maxilla has been chiselled away to gain room for its entrance.

Technique: Under local anæsthesia:

- 1. Removal of middle turbinate.
- 2. Removal of ethmoidal cells and unciform process.

The ethmoidal cells are removed with Ballenger's knife and the uncinate process with a chisel and biting forceps.

3. A small portion of the frontal process of the superior maxilla is now chiselled away and the anterior medial wall of the



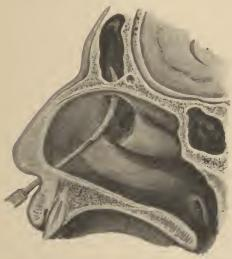

Fig. 150.—Rasp in place for enlarging the frontal ostium.

ethmoid labyrinth separated from its attachment to the frontal spine.

4. The rasp is introduced and the lateral aspect of the frontal spine gradually filed away, thus enlarging the space between the spine and the orbital wall of the sinus. (Fig. 150.)

The rasp is introduced into the sinus externally, to the frontal spine, and by rasping forward and towards the septum the space between the spine and the orbital wall is enlarged. The rasp is so constructed that neither the internal table nor the orbital wall of the sinus can be injured.

is now curetted, if pathological changes have taken place in the

mucosa, after which the cavity is packed with gauze.

After-treatment: The gauze is removed on the following day. In very chronic cases with profuse discharge a gold-plated tube made of coarse wire-cloth is inserted to keep the ostium from closing with granulations. Good states that the operation can be performed under local anæsthesia, but during the rasping it is better to have complete narcosis.

THOMSON'S MODIFICATION OF GOOD'S METHOD. 439

This author, instead of chiselling away the bone in front of the probe, introduces a pointed rasp with a groove in the back so that it fits over the probe, and, passing it up as far as possible under

^{439.} Thomson: A Safe Intranasal Method of Opening the Frontal Sinus. Laryngo-scope, p. 810, 1910.

reasonable pressure, withdraws it, thus cutting away the bone downward and forward. By repeating this movement, inserting the rasp higher into the duct each time, it is possible to work through into the frontal within a very few minutes and with practically no pain to the patient. As soon as the frontal is opened, different sized rasps, curettes, or forceps can be used to cut away all of the diseased bone in the anterior ethmoid cells without destroying the mucous membrane on the posterior wall of the nasofrontal duct. The introduction of a canula, with irrigation, is as a rule not to be recommended immediately following the rasp. This particularly applies to a stiff, inflexible canula, as I have seen two deaths from meningitis, one in ten days, the other in twenty-nine days, follow its use. In both cases, the patients complained of severe pain the

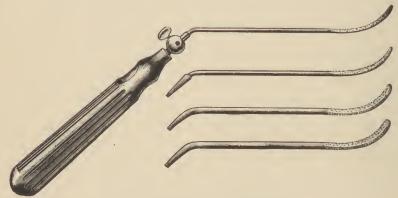

Fig. 150a.—Sullivan's frontal sinus rasps.

moment the injection was attempted, as though the fluid had touched an exquisitely sensitive part. The sinus condition instead of improving appeared to go from bad to worse until meningitis and death finally ensued. I have never seen this in any case where the rasp was used alone. No drainage tube is necessary, as the mucosa left in its natural position without impairment to its nutrition will grow over the bone bared by the rasp. Healing thus occurs more rapidly.

Sullivan^{439a} has improved on this method by using graduated rasps (Fig. 150a). The smallest size which is but slightly larger than the ordinary nasal sound, is introduced first and the nasofrontal passages enlarged by rasping away the thin lamella of the infundibular cells. If the point of the rasp does not enter the sinus at the first attempt, after one or two downward strokes, introducing the point as high as possible each time, sufficient room is gained to enable it to slip easily into the cavity. After several more

strokes the next larger size is used, and so on until the largest rasp easily enters the sinus and by which the operation is completed. The method is quickly performed, reasonably safe, and is to be recommended when simple enlargement of the drainage passage is desired.

COMPARATIVE VALUE OF THE INTRANASAL OPERATION.

Experience teaches us that the vast majority of cases of frontal sinusitis, both acute and chronic, respond favorably to intranasal measures. The entire subject is dependent upon the condition of sufficient drainage to allow free egress of the inflammatory secretion, thus permitting resolution of the infected mucosa. So long as this drainage is free it is of little moment whether the drainage passages are excessively large or only of sufficient size to permit the escape of all the secretion. Either condition will usually result in a cure.

Experience also has taught us that the high removal of the anterior half of the middle turbinate with curettage of the ethmoid cells in the immediate neighborhood of the nasofrontal passages will in most cases suffice to accomplish the desired result.

The various intranasaloperations described require a skill and proficiency that are only obtainable after the sacrifice of a considerable amount of time and trouble by numerous experimental operations on the cadaver. To our minds, they are only indicated after the ordinary intranasal method has been tried and found wanting; even then there is no guarantee that they will prove efficacious.

The average of cures by removal of middle turbinate and curettage is about 95 per cent. The other 5 per cent. go to some form of external radical operation. Certain of this latter 5 per cent. are undoubtedly amendable to the more radical intranasal procedures, but even the authors of these measures state that not all cases are amenable to this treatment. The whole matter then resolves itself into the proposition of drainage. In the 5 per cent. of cases which do not respond to betterment of drainage, pathological changes have occurred within the sinus which demand their removal before resolution will set in. If the sinus is large, with ramifications and partial septa, not to mention the presence of infected orbital ethmoidal cells, any intranasal effort will prove unavailing.

It would, therefore, seem that these methods are only indicated in those cases in which the ordinary, conservative intranasal method had been tried without result, yet were not severe enough to demand an external operation.

^{440.} Hajek mit Diskussion: Ueber Indikationen zur Operative Behandlung bei der chronischen Stirnhöhlenentzündungen. Verh. d. Deutsch. Laryng. Gesell., S. 123, 1907.

INDICATIONS FOR EXTERNAL RADICAL OPERATION. 440,441

Let us suppose we had operated by the intranasal route and although a certain amount of relief was experienced by the patient, nevertheless the disease persisted, how long should we wait before advising an external operation? This question cannot be answered offhand, as every case is almost a law unto itself. Before contemplating any external procedure we should ascertain so far as possible the internal condition of the sinus. The size and shape can be learned by means of the X-ray. Bacteriological examinations must be made to determine the nature of the infection, for should pure cultures be obtained the vaccine treatment by autogenous or stock vaccines is at once indicated.

The temperament, social position, age, and sex of the individual must also, naturally, be considered; as, for example, a woman with chronic frontal sinusitis might easily develop into a confirmed neurotic individual unless measures were taken for the prompt suppression of the symptoms. On the other hand, a patient may experience so much relief from intranasal opening that he would under no circumstances consider an external cutting operation in order to be freed from the discharge and occasional pain. In general, the best plan to follow is to wait as long as no urgent symptoms prevail and the patient does not experience too much discomfort from the discharge and occasional headache, as such cases generally slowly improve. The indications for an external operation then may be divided into: relative and absolute.

- 1. Relative indications: (a) when the X-ray shows a large sinus with many ramifications; (b) when, despite frequent irrigations, the pus continues fætid; (c) when headache continues with no apparent change in the secretion.
- 2. Absolute indications: (a) when the subjective symptoms are severe enough to interfere with the business pursuits of the patient; (b) when severe exacerbations occur; (c) in abscess and fistula formations; (d) in threatened cerebral and orbital complications; (e) actual appearance of complications.

EVOLUTION OF THE EXTERNAL OPERATION ON FRONTAL SINUS.

Before the days of rhinoscopy the operation universally practised was simple trephining, followed by external drainage.

^{441.} Coakley, Kyle, Loeb: Symposium on Accessory Sinuses. Trans. A. M. A., Sec. on Laryngology, p. 193, 1909.

EXPLORATORY OR CONSERVATIVE OPENING.

Method:

- 1. An incision is made through the eyebrow, beginning below its inner margin and extending outward about one inch (Fig. 150b). This is carried down through the periosteum.
- 2. The periosteum is elevated above and below until a sufficient area of bone is exposed.
- 3. A small opening is made in the bony wall immediately above the maxillo-frontal suture (Fig. 150c).
- 4. The sinus is flushed out with sterile salt solution and examined with a sound.

Indications:

- 1. Acute or acute exacerbations of a chronic purulent sinusitis in which the intranasal methods have failed to relieve.
 - 2. As an exploratory operation in doubtful cases.
 - 3. As a preliminary step in all radical operations.

A refinement in this technique occurred when drainage into the nose was also made by enlarging the nasofrontal passages 442 through the small opening in the anterior wall. Resection of the entire anterior wall, with an attempt to bring about an obliteration of the sinus, seems to have been in vogue around the year 1882.443 The sinus was thoroughly curetted and allowed to heal by granulation, keeping the external wound open—a long and tedious process. Ogston 444 appears to have been the first operator to suggest and practise removing the anterior ethmoid cells bordering on the uncinate process through the break in the anterior frontal sinus wall. Luc 445 further modified this procedure by introducing a rubber drainage tube, bringing it out through the nose and closing the original wound.

This procedure proved highly successful, as it permitted immediate closure of the external wound, which usually healed by first intention. It was, however, noted that a marked predisposition to secondary infection occurred. This manifested itself usually about the twentieth day by an ædematous swelling over the operated area, which finally broke down and suppurated, often necessitating a secondary operation. This occurred usually in those cases in which the sinus was large or the anterior ethmoid cells extensively affected; when a small sinus was present and the ethmoid cells but slightly diseased, the results were ideal not only from a curative but a cosmetic standpoint as well.

^{442.} Steiner: Arch. f. klin. Chirurg.. Bd. 13, S. 144, 1872. 443. Kocher: Empyem und Hydrops der Stirnhöhle. Bern, 1882. 444. Ogston: Trephining the Frontal Sinus, etc. Med. Chronicle, vol. 1, p. 235, 1884. 445. Luc: Lecons sur l'suppuration, etc., p. 291. Paris, 1900.

Kuhnt 446 went a step farther in removing the entire anterior wall of sinus, curetted thoroughly the mucous membrane, and applied external drainage with the object of obliterating the cavity by granulation.

Technique.—A horizontal incision is made from inner end of eyebrow to outer third of supra-orbital ridge, a perpendicular incision made from internal end of brow reaching above, thus forming an L-shaped wound. The periosteum with overlying soft parts is elevated and the entire anterior sinus wall removed. The cavity is freed from all ridges and partial septa and the mucous membrane thoroughly removed with the curette. A rubber drainage tube is sewed into the sinus at the junction of the two incisions. After-treatment consists of daily irrigation of the cavity with bichloride solution, and, if granulations are not free, with nitrate of silver or chloride of zine solution.

While Kuhnt brought out two important facts necessary in the healing of a frontal sinusitis, namely, that the partial removal of sinus wall did not reach all diseased hollows, and that very free drainage was indispensable, nevertheless his method has several disadvantages. Chief among these are (a) the length of time the fistula remains open; (b) the postoperative deformity; (c) the complete failure when deep orbital processes are present, and (d) the diseased ethmoid cells are left undisturbed. Coakley 447 modified this method by packing the frontal sinus and nasofrontal duct so that granulations would spring up and first occlude the narrowest part of the cavity, the bottom of the nasofrontal duct, then the remaining portion of the sinus. This author states the degree of deformity depends upon the size of the sinus. Ropke 448 further modified the operation by including the exenteration of the anterior ethmoidal cells in widely opening the floor of the frontal sinus. Drainage was made through the nose and the external wound usually closed. The cosmetic result of this operation was somewhat better than that of Kuhnt's, as external drainage was abandoned.

Jansen,¹⁷⁸ leaving the anterior wall intact, resected the inferior wall and exenterated the ethmoid labyrinth through this opening. The cosmetic result was not only not particularly satisfying, but, on account of the spaces left in the cavity from the inability to reach all portions, recurrences were not uncommon. This author later modified the method by making medial and lateral cuts through the anterior wall, breaking it off high up and

^{446.} Kuhnt: Über die entzündliche Erkrankungen d. Stirnhöhlen, etc., S. 207, 1895. 447. Coakley: The Frontal Sinus. Trans. Am. Lary. Assn., p. 226, 1905. 448. Ropke: Die Radikaloperation bei chronischen Eiterungen, etc. Arch. f. Laryng., Bd. 8, 1898.

applying the bone-flap, together with the soft parts, to the posterior sinus wall. Healing was reported to occur in six weeks to six months.⁴⁴⁹

Riedel ⁴⁵⁰ removed not only the anterior but the inferior wall as well, thereby performing the most radical operation, from a surgical point of view, possible on the frontal sinus. As the soft parts of the forehead closed the cavity by coming into apposition with the cerebral wall, the entire sinus was thus obliterated. The operation, however, has one unsurmountable disadvantage—that of subsequent deformity, which can reach such proportions as to be hideously repulsive.⁴⁵¹

Hartmann 452 removed not only the anterior wall of the sinus, but speaks of making an opening in the orbital wall through the ascending process of the superior maxilla. In this manner a partial bridge must have been made.

Taptas,⁴⁵³ of Constantinople, appears to have been the first one to suggest the advisability of making a bridge of bone across the supra-orbital ridge for the purpose of preventing the depression and deformity following the operation. Whether he had actually performed this operation on the living is not recorded.

Killian,^{454–456} however, was the first operator to develop and popularize this operation, which now bears his name. The purpose of the operation is to obliterate the sinus by allowing the peri-orbital tissues to ascend from below and to apply the skin and subcutaneous tissue originally in front to the posterior wall. In this manner one avoids a distinct disfiguration and at the same time is permitted to exenterate the ethnoid and sphenoid cells without danger of penetrating the cranial cavity.

Technique: After all polyps and hypertrophies dependent upon the sinus suppuration have been removed from the nose and the size of the sinus ascertained by skiagraphy, anæsthesia is induced by chloroform.

The nasal cavity of the affected side is plugged with four cotton tampons, about the size of a cigar, attached to threads.

^{449.} Jansen; Neue Erfahrungen über chronische Nebenhöhleneiterungen der Nase. Arch. f. Ohrenhk., Bd. 56, S. 110, 1902. 450. Riedel: Schenke Inaugural Dissertation. Jena, 1898. 451. Winekler: Beitrag zur osteoplastischen Freilegung des sinus Frontalis. Verh. deutsch Otol. Gesellsch., S. 128, 1904. 452. Hartmann: Atlas der Anatomie der Stirnhöhle, S. 25, 1900. 453. Taptas: Trans. Internatl. Med. Congress, Sec. on Laryn., 1900. 454. Killian and Krauss: Die Killiansche Operation ehronischer Stirnhöhlenenterungen. Arch. f. Lary., Bd. 13, S. 28, 1902. 455. Killian: Bemerkungen zur Radicaloperation, etc. Verh. d. Vereins süddeut. Lary., S. 21, 1904. 456. For complete description in English, see Foster: Killian's Frontal Sinus Operation. Detroit Med. Journ., Oct.-Nov., 1907.

The first one is placed on the nasal floor, the second in the middle nasal fossa, the third in the olfactory fissure, while the fourth is packed firmly along the internal bridge of the nose between the ascending process of the maxillary bone and the septum. This tampon supports the mucosa and pus, preventing injury during the resection of the bone. After the usual cleaning, the head being steadied, an incision, beginning at the temporal end of the eyebrow, is made inward through its middle to the nasal end, where it passes downward in a graceful curve along the side of the nose to the base of the nasal bone. (Fig. 151.) A gauze pad covers



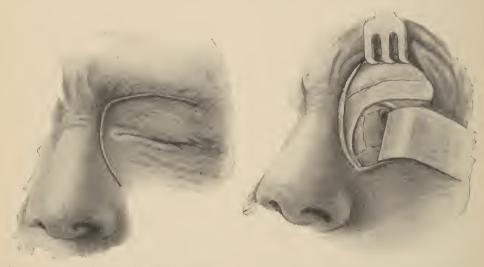

Fig. 151.—Line and extent of incision in the Killian operation on the frontal sinus.

Fig. 152.—Two periosteal incisions. Ist, above the superior orbital rim with periosteum in place on the ridge. 2d, along internal orbital rim with periosteum retracted, thus exposing the lachrymal bone, lamina papyracea, and attachment of trochlea.

the eye. Several cross incisions are made in order to be able to approximate the wound accurately.

Hemorrhage is arrested by hæmostats, which are allowed to remain in place. Edges of wound retracted. The first periosteal incision at temporal end of original incision 6–8 mm. above and parallel to the supra-orbital margin. The second slightly internal to supra-orbital notch, extending downward through the centre of the ascending process of the superior maxillary. (Fig. 152.) The periosteum covering the frontal sinus above the bridge is elevated and retracted. A groove is made in the bone with hammer and V-shaped chisel (Fig. 153), following the curve of the orbital margin until the sinus is penetrated. The lower surface

of this groove forms the upper edge of the supra-orbital bridge.

All of the anterior wall lying above the bridge is removed with bone forceps or chisel and mallet. After complete removal of the anterior wall, the mucous membrane, together with partial septa, is thoroughly curetted, especial care being given to all recesses and hollows; the bridge is smoothed off and the sinus loosely packed with gauze. The resection of the ascending process of the maxillary bone is now undertaken, first elevating the periosteum from the frontal process, lachrymal fossa and orbital portion of frontal bone almost to supra-orbital notch.

A groove is cut through the suture formed by the nasal bone and frontal process of superior maxillary in an upward direction by means of the curved V-shaped chisel. Another groove is made through the frontal process at right angles to the preceding, care being taken not to injure the lachrymal sac or the underlying nasal mucosa. (Fig. 154.) When necessary a third groove is made through the nasofrontal suture, forming the lower edge of the



Fig. 153.—Killian's V-shaped chisel.

bridge. This is important, as otherwise the bridge could easily be destroyed in prying out the resected portion of the ascending maxillary process.

A small opening is made at the junction of these grooves and the bone removed piecemeal so as not to lacerate the nasal mucosa, which is to form the flap leading into the frontal sinus. The extent of bone removed is governed by the size of the sinus, as it should extend well into the floor. The limits for the resection and elevation are: Below, lower part of lachrymal groove; behind, anterior ethmoidal vessels; above, trochlear attachment, supraorbital notch. After the orbital tissues are retracted the ethmoid cells may be exenterated to the anterior wall of sphenoid.

Reflected light will be necessary for this purpose. The resection of the nasal mucosa beneath the resected frontal process, turning it into the sinus, completes the operation. (Fig. 155.) The wound is flushed out with normal salt solution, iodoform insufflated, and the edges are approximated with aluminum-bronze sutures. A gauze strip in the nose which extends upward holds

the flap of mucosa in position. This strip is removed on the second day and the sutures on the fifth.

The operation was immediately taken up by international operators with invariably good results, both from a curative and cosmetic standpoint. It was, however, subject to one great drawback—that of the difficulty in technique (resecting maxillary process without injuring mucosa and holding the trochlea in position, yet reaching the outermost recesses of the sinus). The time consumed (1½ to 3 hours) in performing was also an important factor. Subsequent experience, curiously enough, has taught us that the very eventualities which Killian so studiously endeav-



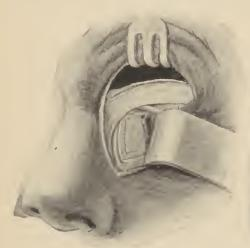

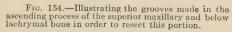

Fig. 155.—Killian operation completed by turning flap of nasal nucosa outward. Forceps in nares shows the wide communication between the nose and the frontal sinus.

ored to avoid did not occur, though, intentionally or otherwise, his technique was utterly disregarded. Thus it was found that the trochlea could be loosened from its position and retracted without fear of permanent diplopia, 464 provided that it was carefully brought back to its original position on the completion of the operation. It was also noted that the careful resection of the ascending max-

^{457.} Von Eicken: Unsere Erfahrungen mit der Killianschen Stirnhöhlenoperation. Verh. d. 1st Internat. Lary. Congress, Wien, S. 322, 1908. 458. F. L. Jack: Report of Four Cases Showing Result of Killian's Operation. Journ. Am. Med. Assn., July 21, 1906. 459. Logan Turner: The Operative Treatment of Chronic Suppuration in the Frontal Sinus. Edinburgh Med. Journ., March, p. 239, 1905. 460. Luc (231), p. 333. 461. Hajek: Lehrbuch, S. 224, 1909. 462. Mader: Beitrag. zur Killiansche Radicaloperation, etc. Arch. f. Lary., Bd. 20, S. 56, 1907. 463. Reichel: Bericht über 60 nach Killian's Methode ausgef. Stirnhöhlen Ver. deutsch. Otal. Gesellsch., S. 115, 1907. 464. Eshweiler: On the Radical Operation for Chronic Empyena of the Frontal Sinus According to Killian. Arch. f. Otology, Oct., 1904.

illary process to conserve the mucous flap was entirely superfluous, as the cases did quite as well when the flap was either destroyed or lacking as when carefully packed in place. The omission of these steps very materially reduced the time of the procedure, and, together with other minor changes, the operation generally in use at the present time might well be termed the radical or modified Killian operation.

KNAPP'S OPERATION. 465—The technique of this procedure differs somewhat from that of Killian in the line of primary incision, as well as the extent of resection of the anterior wall. The intent



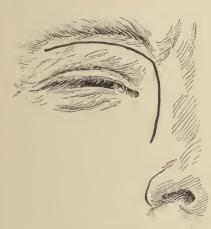

Fig. 156.—Knapp's incision.

is to procure better cosmetic results so far as the depression is concerned.

Technique: An external incision is made along the upper orbital border midway between the eyebrow and the bony margin of the orbit, extending down along the inner wall and the side of the nose to the floor of the orbit. (Fig. 156.) The periosteum is incised at the orbital margin and with a sharp elevator retracted toward the orbit, gently detaching and pushing aside the soft parts and the lachrymal

sac, thus exposing the internal wall and roof of the orbit. The pulley of the superior oblique is slowly detached from the trochlear fossa, care being taken not to disturb the relation between the tendonous ring and the periosteum to which it is adherent, so that during the process of healing it will assume its normal position. The floor of the frontal sinus is now removed and the diseased mucosa curetted. The nasal process of the superior maxilla, the lachrymal bone and a portion of the orbital plate of ethnoid are resected in order to gain access to the ethnoidal labyrinth and middle meatus. The removal of the ethmoidal cells is now accomplished with suitable forceps.

If the frontal sinus extends unusually high up, a window is cut in the anterior bony wall, leaving a broad supra-orbital margin of bone covered with periosteum. This should be only of sufficient

^{465.} Knapp: The Surgical Treatment of Orbital Complications in Diseases of the Nasal Accessory Sinuses. Journ. Am. Med. Association, July 25, 1908.

size to allow proper treatment of the superior margins of the sinus, thus avoiding subsequent deformity. Suture of the cutaneous wound is not practised, and external drainage is made by a gauze strip into the sinus at the internal angle of the wound. The ethmoidal region is lightly packed through the nose.

RADICAL OR MODIFIED KILLIAN OPERATION.—Technique: Pre-

liminary steps before anæsthetization:

Bind up hair securely with sterile towel. Wash out nasal cavity thoroughly with warm normal salt solution. Cleanse forehead, eyebrows and lids with bichloride of mercury 1-5000, followed by alcohol, and cover with wet compress of alcohol and water. Give hypodermic of morphia sulph. gr. ½, atrophia gr. 1/150. Trim eyebrow.

The question of shaving the eyebrow on the side to be operated upon depends upon the operator. It seems, however, to be the general experience that when the eyebrow is shaven it is by no means certain whether it will again grow in or whether it will come in so heavy as to be out of all proportion to its fellow. Under these circumstances, it is better to thoroughly disinfect and leave in situ.

Anæsthesia with ether. Pack nose with long strip of sterile gauze, seeing that the end is introduced well within the choana to absorb the blood from anterior sphenoidal wall.

Killian 400 uses four tampons about the size of small eigars, which are introduced, first between inferior turbinate and septum, the second high into middle nasal passage, the third into the olfactory fissure and the fourth along the anterior angle of the nose. These are fastened to threads which hang out of the nose. It is not necessary to use all these tampons, as one long strip of gauze inserted well posteriorly, completely closing the nares, will answer the purpose quite as well.

Make curved incision through the eyebrow around side of nose ending at a point on the middle of the ascending process of superior maxilla opposite the inferior portion of the lachrymal bone. On the right side the incision should be started at the eyebrow and carried downward and on the left side from the cheek upward. (Fig. 157.) This incision is carried down to, but not through, the periosteum. A half dozen or more hæmostats must be in readiness, as the bleeding will be profuse. Nothing further should be attempted until the hemorrhage is completely controlled, a procedure which will require a delay of one or two minutes. No ligatures are to be used, as they may later superinduce secondary infection. The eye is covered with a pad of gauze, to prevent undue pressure from the hæmostats.

The overlying soft parts are now dissected away from the periosteum both above and below the attachment of the lachrymal bone with the ascending process of the superior maxilla. The periosteum is now incised along the orbital edge and elevated for a space of one or two centimetres. (Fig. 158.)

A small, half-round chisel is used to open the frontal sinus, there being two points of predilection.

1. Below the supra-orbital ridge immediately above the lachrymal bone, and 2. Above the supra-orbital ridge immediately above the frontal articulation of the superior maxillary.



Fig. 157.—1st step. Skin incision for the modified Killian operation on the frontal sinus.

Fig. 158.—2d step. Incision in the periosteum above the supra-orbital rim showing point of election for entering the sinus.

Both positions are practically certain to strike the sinus, but the second is easier and should perhaps be preferred, especially when one has ascertained the exact size of the cavity by means of an X-ray photograph,—a preliminary procedure which should always be applied. After the chisel has penetrated into the sinus, a bent probe is introduced and carried in all directions so that its various dimensions may be ascertained. The periosteum is now incised about a half inch above the superior edge of the orbital ring and carried outward slightly further than the external confines of the sinus and inward and downward the length of the original external incision, but sufficiently internal to alloy the formation of the bony bridge. (Fig. 159.)

This periosteal incision is somewhat important, as one must allow for a certain amount of laceration during the course of the operation, therefore it is better to allow too much in the first place. The redundancy can be used to cover the superior surface of the bony ridge, thus further insuring good blood supply to this structure.

Again using the elevator, the periosteum is raised in all directions slightly beyond the sinus borders, leaving untouched that portion which covers the part of the wall which will ultimately form the supra-orbital bone bridge except to loosen it slightly at



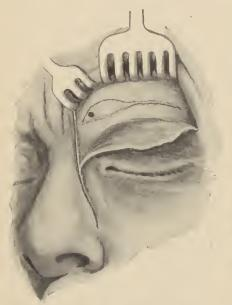

Fig. 159.—3d step. Upper periosteal incision.



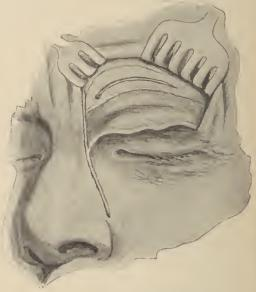

Fig. 160.—4th step. Periosteum elevated above and groove made in bone for the superior edge of the bony bridge.

the superior edge in order to avoid wounding when the preliminary groove for the ridge is made. The soft parts, including periosteum, being retracted and held by an assistant, the angular chisel is now used to make a furrow along the line which will form the superior border of the bridge. This is accomplished by placing the point of the instrument at the external limit of the sinus about one-half inch above the orbital rim, and, by carefully tapping with the hammer, cutting a shallow furrow reaching down to the superior articulation of the nasal bone, always following and keeping a like distance from the curve of the orbital rim. (Fig. 160.)

It is well in the beginning to preserve more bone than will actually be needed for the bridge, as the supra-orbital notch may encroach considerably on the superior cut, making that portion exceedingly weak and liable to fracture on application of the slightest force. If an insufficient amount of osseous structure is left the bridge will be liable to any future traumatism, while if one finds that too much bone remains, it can easily be reduced at the conclusion of the operation. The width of the completed bridge should be at least 5 mm.

This furrow is gradually enlarged until a long slit is made into the sinus. The entire anterior wall above this cut is now removed



Fig. 161.—Alexander's hollow chisel.

piecemeal with larger chisels (Fig. 161), rongeurs (Fig. 162), or other suitable instruments until the sinus is completely bared, particular attention being paid to open all ramifications in their fullest extent, as when a relapse occurs, these are the points of origin. (Fig. 163.)

The diseased portion of the sinus mucosa is now removed with the curette, care being taken to minutely inspect the underlying bone for any traces of necrosis. After controlling hemorrhage the inferior wall is removed in the following manner: The per-

Fig. 162.—Bone cutting forceps for removing the anterior wall of the frontal sinus.

iosteum is incised at the internal angular edge of the orbital ridge, the cut being carried downward to the lower part of the attachment of the lachrymal bone with the ascending process of the superior maxillary. (Fig. 164.) An elevator is then introduced and the periosteum, together with the attachment of the superior oblique and trochlear nerve, is raised and pushed over the orbital fat. Below, the lachrymal duct is raised from its fossa with the periosteum lying over the anterior third of the lamina papyracea. The internal and superior part of the orbital socket is thus laid bare at least in its anterior portion. (Fig. 165.) Considerable hemorrhage often follows this procedure, as the ethmoidal vessels

are usually injured. Packings of iodoform gauze, which are allowed to remain some moments in place, will control the bleeding. After this has been accomplished the sharp angle chisel is



Fig. 163.—5th step. The entire anterior wall of the sinus removed.

Fig. 164.—6th step. Lower periosteal incision extending along the supra-orbital rim.



Fig. 165.—7th step. The soft tissues elevated, exposing the floor of the sinus, ascending process of superior maxillary, lachrymal bone, and lamina papyracea.

Fig. 166.—8th step. The entire floor of the sinus removed.

placed at the superior internal angle of the orbit beneath the sinus floor, and an opening made sufficiently large to permit the introduction of a pair of bone forceps (Jansen's model). The floor is care-

fully removed, using a straight chisel when nearing the osseous bridge in order to incur no danger of breaking it, until the cavity is absolutely without an inferior wall. (Fig. 166.)

It is now necessary to remove a portion of the ascending maxillary process in order to reach the infundibular cells and have free access to the bulla and middle turbinate. After elevating the periosteum, taking care not to denude the bridge, two horizontal furrows are made in the ascending process opposite and anterior to the lachrymal bone. (Fig. 167.) A large concave chisel is now taken and the bone removed between the furrows, thus laying bare the anterior ethmoidal structures. (Fig. 168.)



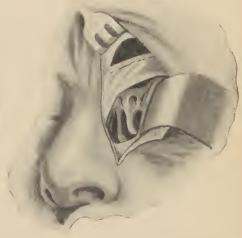

Fig. 168.—10th step. Bony flap resected together with anterior (infundibular) ethmoid cells, exposing the middle turbinate and bulla.

It is not necessary to preserve the underlying nasal mucosa in order to make the flap as formerly advocated by Killian, as results have proved to be quite as good when this plastic formation was omitted.

The superior portion of the lachrymal bone is now removed with the forceps, and the bulla and entire anterior ethmoidal labyrinth exenterated back to the lamella of the middle turbinate.

If the posterior ethmoid cells and sphenoid sinus be diseased it is a simple matter to continue removing the ethmoid cells until the anterior wall of sphenoid is reached. To open this sinus it will only be necessary to remove its wall.

At this point it may be necessary to enlarge the opening anteriorly in order to procure sufficient drainage from the frontal. For this purpose the anterior superior nasal spine may be re-

moved with the bayonet chisel. The gauze packing is removed from the nose and a pair of forceps introduced in the direction of the frontal sinus in order to ascertain whether the communication is sufficiently extensive. Such being the case, the entire wound is thoroughly flushed out with sterile saline solution, a strip of seamed iodoform gauze introduced into the sinus through the nose (Fig. 169a), and the external wound closed with silkworm-gut sutures, except at a small portion corresponding to the internal angle of the eye, in which a small drain is placed. (Fig. 169b.)

Primary closure of the entire wound should only be made when the sinus is very small. Under ordinary circumstances a small drain is allowed to remain in place for two days. If the sinus extends considerably toward the temporal bone, a drain should be placed at the external end of the wound. The presence of acute inflammatory processes, meningeal or ophthalmic complications demand that the wound remain open and secondary sutures only applied after these symptoms have entirely disappeared. Under the latter circumstances daily dressings of humid bichloride gauze should be applied.

The face is dried and iodoform dusted on the wound. Rolled gauze compresses are placed above the bony ridge and internally along the eye, several thicknesses of loose gauze over these and a firm bandage embracing the eye on the opposite side being applied.

Killian applies moist boric acid gauze dressings.

After-treatment: 467 The patient should lie on the sound side and not be permitted to blow the nose, as it might prevent the walls from adhering and cause a permanent pneumocele of the frontal sinus. Secretion which forms in the nose must be drawn into the choana and expectorated. The drain through the nose into the sinus may be removed after twenty-four hours or forty-eight hours.

The day following the operation, the bandage should be removed and the pads over the eye and wound renewed as they are usually saturated with blood and dried, thus being capable of causing injury to the eye if permitted to remain in place.

Unless untoward symptoms develop (fever over 100°, severe headache, etc.), the dressing should not be changed until the third day, when it is necessary to remove gauze under antiseptic precautions, sponge wound with bichloride 1-5000 and remove drain from internal angle of wound. A few drops of thin pus can usually be pressed out, after which the opening is gently irrigated so as not to force apart the anterior wall, and a new iodoform

^{467.} Luc: Treatment after Radical Operation for Chronic Suppurative Frontal Antritis. Ann. Otol., Rhin. and Lary., Dec., p. 963, 1906.



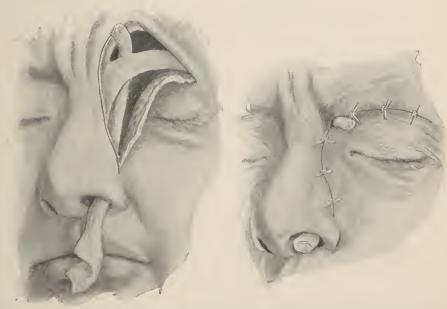

Fig. 169a.—11th step. Seamed iodoform gauze carried through the nose into the sinus.

Fig. 169b.—12th step. A gauze drain is placed in the internal angle of the incision and the wound closed with silkworm-gut sutures, thus completing the operation.



drain reintroduced. This is continued every second day until healing is established. The stitches can be removed any time after the fourth day, according to the appearance of the wound.

Osteoplastic Resection. 468 469—This form of operation consists in turning back a flap of bone with the soft parts from the anterior wall of the frontal sinus, curetting the interior, enlarging the nasofrontal duct, closing the wound by bringing the flap again in apposition.

For cosmetic purposes this method is unexcelled, but is very unreliable on account of the many recurrences of the disease after its application, due to the dead spaces within the sinus. It is only indicated when the sinus is perfectly formed without projections, where the anterior wall may be completely turned back. Involvement of the osseous walls as well as the presence of cerebral or orbital complications are strong contra-indications.

Technique: An incision is made from the inner to the outer end of the eyebrow along its inferior border to obviate any deformity from an irregular position of the brow in the scar formation. The incision is carried through the soft parts and periosteum at least 0.5 cm. from the orbital border. A perpendicular incision beginning at the nasal end of the previous cut is now made, reaching above to the superior limits of the sinus (the extent of the cavity must have been ascertained by an X-ray photograph). This incision should not extend straight upwards, but conform to the position of the intersinus septum and lie slightly outside the sinus boundary, where the bone will be chiselled, thus preventing depression of the sear. The periosteum is elevated away from the sinus, i.e., downward over the supra-orbital ridges and medialward, thus avoiding any interference with the soft parts immediately overlying the anterior sinus wall. A small opening is now made at the deepest portion of the anterior sinus wall by means of a small concave chisel. After the limits of the sinus have been verified by the sound the bone is chiselled through in a horizontal and vertical direction, keeping as close as possible to the sinus borders. A stout elevator is forced into the sinus through the original opening, and the flap pried strongly upward until it fractures at its base. (Fig. 170.) If this does not readily occur owing to the thickness of the bone, some of the basal edges may be removed. The flap of bone and soft tissues is now turned back and the interior of the

^{468.} Winckler (451). 469. Hoffman: Osteoplastic Operations on the Frontal Sinuses for Chronic Suppuration. Ann. O., R. and L., p. 598, 1904.

sinus curetted of all diseased tissue, including ridges and partial septa. The nasofrontal duct being scraped is enlarged by removing the anterior superior nasal spine by means of a chisel. A large drainage tube is introduced which is allowed to remain in situ from six to twelve weeks. It is held in position by a suture through the skin. The flap is brought into position and the wound closed by primary sutures, the bandage being allowed to remain undisturbed for a week to ten days, unless untoward symptoms supervene. No after-treatment is required, except to keep the



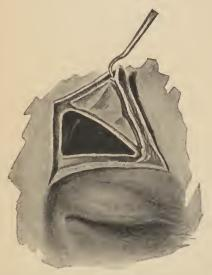

Fig. 170.—Osteoplastic resection of the anterior wall of the frontal sinus. (After Hajek.)

nasal end of the tube free from crusts. Irrigation in any form is not used.

In order that this operation succeed, the following conditions are imperative:

- 1. The bone-flap must rest everywhere on the surrounding bone.
- 2. All recesses and granular tissue in the sinus must have been obliterated.
- 3. The flap must be well supplied with periosteum.
- 4. A wide connection between the nose and sinus must be established.

LOTHROP'S OPERATION. 469 a, b, c_

Preliminary to the external procedure, the front of the middle turbinate and anterior ethmoid cells are removed.

- 1. An incision is made similar to the Killian except not extending as far downward and outward. (Fig. 170a.)
- 2. An area of bone directly above and below the incision is denuded of periosteum and the sinus entered just above the base of the nasal process. (Fig. 170b.)
- 3. The sinus is cleared of inflammatory tissue, the periosteum, however, not being removed, and the cavity explored with a probe to determine the location of the ostium and the probe passed downward into the nose and out the anterior nares. (Fig. 170c.)
 - 4. The ostium is gradually enlarged by small curettes and burr

⁴⁶⁹a. Lothrop: Frontal Sinus Suppuration. Ann. of Surgery, June, 1914. 469b. Lothrop: Frontal Sinus Suppuration With Results of New Operative Procedure. Journ. Am. Med. Assn. July 10, 1915. 469c. Lothrop: Treatment of Frontal Sinus Suppuration. Laryngoscope, p. 1, 1917.



Fig. 170a.—Lothrop operation. Incision.

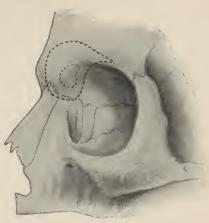

Fig. 170b.—External place of opening.

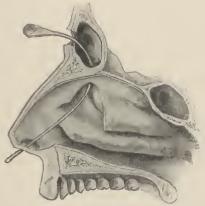

Fig. 170c.—Probe passed through sinus emerging from nose.



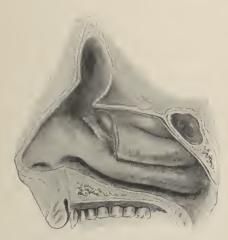

Fig. 170d.—Aspect of lateral wall.

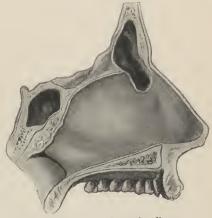

Fig. 170c.—Aspect of septal wall.



drills but only from behind forward, thus avoiding the cribriform plate.

- 5. A small burr is introduced through the nose and the anterior superior nasal process attacked cutting toward the nasal bone and nasal process at about their upper suture line, larger size burrs being gradually substituted.
- 6. The remaining ethmoid cells around the infundibulum, lachrymal bone and agger nasi are broken down and removed. (Fig. 170d.)
- 7. A large part of the inter-frontal septum is now removed, also that portion of the nasal septum just below the sinuses, to the depth of about one inch. (Fig. 170e.)

8. External wound closed, without drain and compress bandage applied. Irrigation is to be avoided for several days.

This operation is to all intents and purposes a Halle (p. 272), performed by the external route. It has several disadvantages from the rhinological viewpoint, that of opening up a healthy sinus, and the unnecessary removal of a portion of the nasal septum.

Beck's Method of Osteoplastic Resection. 470—The exact size of the sinus is ascertained by means of the radiogram and traced on a celluloid film. At the time of the operation this is used as a model and both sinuses opened by sawing off their anterior walls with a Gigli saw. The flap is sawn through at the base and turned downward. Removal of the diseased mucosa, enlarging the natural opening into the nose with the introduction of a large trephine and final replacement of the osseous flap completes the operation.

- 1. An incision is made through both eyebrows, which is carried across the bridge of the nose at a point lower down.
- 2. The skin and subcutaneous tissue are now dissected upwards until the upper limits of the frontal sinuses are reached.
- 3. The celluloid tracing is placed over the sinuses and the periosteum incised around the upper and lateral margins, but not below over the supra-orbital borders or base.
- 4. The external table of the sinus is penetrated along the entire course of the periosteal incision by means of a flat chisel.
- 5. The flap is slightly pried open and a Gigli saw drawn from within outward so as to sever the bone but not the periosteum. The skin flap is reflected upward and the periosteal bone flap downward, thus exposing both frontal sinuses (Fig. 171).
- 6. The diseased mucosa is thoroughly eradicated and the natural opening into the nose enlarged with trephine or rasp. The infundibular cells are also exenterated.
- 7. A rubber tube containing a wick is passed through into the nose and one end of the wicking loosely folded within the cavity of the sinus, the other end protrudes into the nose.

^{470.} Beck: A New Method of External Frontal Sinus Operation without Deformity. Journ. Am. Med. Assoc., Aug. 8, 1908.

8. Replace osteoplastic flap, bring down skin-flap and suture with silkworm gut. The gauze is removed the next day and the third to fifth days the rubber tube is

replaced by one of silver or gold. The use of douches is to be avoided.

WATSON WILLIAMS OSTEOPLASTIC METHOD. 471—An incision is made through the eyebrow to the root of the nose, then downwards along the side of the nose, just outside the median line. The soft tissues with the periosteum are elevated over the anterior wall of the sinus, and the bone removed to within 3 or 4 mm. of the floor. A second incision, about three-quarters inch in length, is now made along the inferior and internal margin of the orbit, exposing the lachrymal groove. The lachrymal duct is elevated and retracted, and by means of a chisel, entrance is made into the nose. A fine saw is passed into the nose and divides the nasal process of



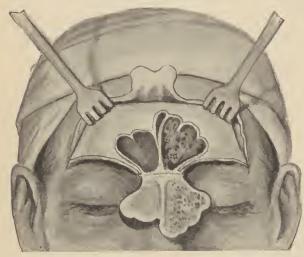

-Beck's method of osteoplastic resection of the frontal Fig. 171.—Beck's method of osteoplastic resection of the frontal sinus. The skin and underlying tissues have been retracted upwards. The bone flap resected and luxated downwards, exposing the diseased sinus on the left. The right frontal sinus is healthy.

superior maxillary through this opening. A second saw-cut is now made from the frontal sinus to the lachrymal fossa from behind forwards so as to leave the soft tissues intact. The saw is now placed at the inner portion of the frontal sinus and the bone divided along the bridge of the nose until the nasal bones are cut through. The osteoplastic flap is now turned out, allowing free access to the frontonasal passage. The interior ethmoid cells can now be removed and, if necessary, the sphenoid sinus penetrated. The mucosa of the frontal sinus is curetted,

ridges removed and the flap replaced and sutured.

CITELLI'S METHOD. 472—This is really a modification of Coakley's open method 473 and consists in removal of the anterior walls of the sinus, with thorough curettage of the mucosa, followed by secondary obliteration by means of Mosetig's paste mixture.

The entire anterior wall of the frontal sinus is removed so that all recesses and hollows, together with the anterior ethmoidal cells, can be reached. The sinus and nasofrontal duct are curetted and thoroughly disinfected. The cavity is allowed to remain open and is daily irrigated with 1/3000 formalin solution and cauterized, especially in the neighborhood of the nasofrontal duet, with chloride of zinc. The cavity is then packed with iodoform gauze. This treatment is continued for two to four weeks until the communication between the nose and frontal sinus is completely occluded with connective tissue and the walls of the sinus are covered with extensive healthy granulations.

When these granulations have formed the sinus is thoroughly disinfected with the formalin solution, followed by peroxide of hydrogen. The walls are now dried with sterile gauze and cotton, and finally with very hot air from a specially constructed apparatus.

^{471.} Williams: Discus. to V. Eichen. Trans. 1st Int. Laryng.-Rhinol. Congress, Vienna. p. 333, 1908. 472. Citelli: Ueber meine methode, etc. Zeit. f. Lary., Bd. 2, S. 339, 1910 473. Coakley (360), p. 457.

Sterilized Mosetig's mixture (Sesame oil and Spermoid aa 40.0, Iodoform 60) is slowly poured into the sinus until full, and the wound closed with stitches.

According to Citelli, this method is particularly to be recommended in small sinuses and in young people, and is preferable to Coakley's, as the duration of healing is greatly shortened. Little or no deformity remains, as the infused material is quickly replaced by newly formed connective tissue.

Engelhardt, 473a however, does not appear to have had the same results, and points out the disadvantages of plugging the sinus according to this method.

COMPARISON OF METHODS. 474

The simple trephination through the anterior wall is seldom practised for a curative procedure, but under certain conditions may be of great value, especially when an extensive operation is not advisable. Perhaps the strongest indication for a small external opening is in symptoms of retention during an acute attack, when all intranasal attempts at drainage have failed. Cure in these cases follows almost immediately. For purposes of diagnosis in chronic conditions trephination is also of value and, indeed, it is always the first step in any radical procedure on the frontal sinus.

The Osston-Luc Operation.—During the later 80's and early 90's probably no operation was more generally accepted and performed on the frontal sinus than this one. The results, however, were far from ideal either in a curative or cosmetic sense. The reason for these failures lay in the fact that all portions of the sinus could not be reached by the operation and on this account the procedure has been superseded by the newer methods. The dangers of this operation are also not inconsiderable, as Boenninghaus has collected fifteen deaths from intracranial complications which were the direct result of this procedure.

Kuhnt's Method for Obliterating the Sinus.—The results obtained from a curative viewpoint by this method were excellent;⁴⁸⁰ the great drawback, however, was the deformity and the

⁴⁷³a. Engelhardt: Empfiehlt sich die Plombierung der Stirnhöhle nach Citelli. Med. Klinik, Aug. 18, 1912. 474. Cobb: Empyema of the Frontal Sinus. (Comparison of Methods.) Boston Med. and Surg. Journal, Aug. 24, 1905. 475. Lermoyez: 17 cascs—9 cured—8 relapsed. Indicat. et Resultat du Traitement des sin. max. et frontales. Ann. des Mal., etc., Nov., p. 436, 1902. 476. Lack: 11 cases—11 relapses. Treatment of Chronic Suppuration in the Frontal Sinus. Edinburgh Med. Journ., vol. 11, p. 542, 1902. 477. Turner: 10 cases—6 cured—4 relapsed. The Operative Treatment of Chronic Suppuration of the Frontal Sinus. Trans. Am. Med. Assn., Sec. on Lary., p. 303, 1904. 478. Mermod (Arch. Inter. de Lary., vol. 20, p. 51, 1905), however, gives the astonishing number of 165 cures in 165 cases. 479. Boenninghaus: Handbuch der speciellen chirurgie des ohres, etc. Katz, Preysing and Blumenfeld, Bd. 3, S. 171, 1911. 480. Boenninghaus (479), S. 177, collected 101 cases from various operators, with 99 cures.

length of time of post-operative treatment required for healing. Jansen's method of resecting only the inferior wall proved a failure from every point of view, even the author finally admitting its limitations. Ritter ⁴⁸¹ practised a modification of this method by resecting also the frontal process of the superior maxillary, and in large sinuses placing a counteropening in the anterior wall. The cosmetic results have been uniformly excellent, and the mortality one death from meningitis in twelve operations. This method, to all intents and purposes, is identical with that of Knapp, ⁴⁶⁵ and can be well applied in those cases where the sinus runs backward over the orbit, but not high anteriorly.

Riedel's operation in which complete obliteration of the sinus is obtained by resecting everything except the posterior wall is the most radical and at the same time the most disfiguring of all the external operations. At first sight it would seem to be never indicated, but under certain circumstances it is distinctly the operation of choice. In old people whose constitutions would not stand the shock of a prolonged surgical intervention, the ensuing deformity makes little difference and the rapidity with which the operation can be completed doubly predisposes in its favor. Necrosis and caries of the walls sometimes make the formation of a bridge impossible; this method is then demanded. When both sinuses are diseased and a double intervention is required, the Riedel operation has been applied with the best cosmetic results.⁴⁸²

Coakley's method of obliterating the sinus secures permanent cures with a very low mortality.* The great disadvantage is the long period of after-treatment while the sinus is being filled with granulations.

Killian's Method.—This form of operation, with minor modifications, is the one generally in use at the present time. The original procedure, which avoids disturbing the trochlea or pulley of superior oblique, has now been abandoned by Killian, as it required an immense sacrifice of time and was found to be unnecessary, as the functions of the eye underwent no permanent disturbances (see p. 283).

This author gives the following indications for his method: 483

^{481.} Ritter: Die Erhaltung der vorderen Stirnhöhlenwand bei der radikal Operation. Verh. d. ver. deutsch. Lary., S. 196, 1911. 482. Kuile: Ueber doppelseitige Stirnhöhlen operation und deren asthetischen Effekt. Zeitschr. f. Laryn., Bd. 1, S. 645, 1909. 483. Killian (455), S. 23.

^{*}Coakley (355) reports 101 absolute cures in 104 cases.

- 1. When other forms of operation have failed.
- 2. The appearance of a fistula, abscess, or necrosis.
- 3. When symptoms of intracranial complications appear.
- 4. When, during the course of a chronic frontal sinusitis, pain and fever suddenly appear and the discharge becomes fetid.
- 5. When the headache referred to the eye is not influenced by intranasal procedures.
- 6. When the discharge remains fetid despite frequent irrigations.
- 7. When the sinus inflammation gives rise to recurrent polypoid hypertrophies and polyp formations.

8. When a simple purulent discharge is not relieved by intranasal measures and the patient is anxious to procure permanent relief from his annoying symptoms.

The osteoplastic resection as practised by Hoffman may be used in carefully-selected cases in which the sinus is regular. It is particularly indicated in actors, preachers, lecturers, and teachers, whose profession requires them to be constantly before the public, as the cosmetic results far surpass those of any other method. The danger of recurrence does not lie so much with the headache and symptoms of occlusion and retention as those of a constant seepage from the nose, due to the formation of granulations within the sinus which do not become covered with epithelium. External fistula formation is of the greatest rarity.

Beck's method has not only the disadvantage of opening a sound sinus, but requires great technical skill and has the same chance for recurrence as the ordinary resection.

Watson Williams's operation is perhaps the most extensive and difficult of all the osteoplastic measures. As it seems to be directly intended to maintain the position of the tendon of the superior oblique, and as this is now known to be unnecessary, the main procedure would seem to have lost its purpose, and the same results can be obtained much more easily by using the ordinary radical method.

Untoward Results Following the Killian Radical Operation.^{483a}
—Occasionally, in spite of every precaution in technique and asepsis, untoward sequelæ appear, which may only be evanescent or may lead on to fatal consequences.

(a) Edema of the Upper Eyelid: This swelling practically always appears on the second or third day following this opera-

⁴⁸³a, R. H. Skillern: Untoward Results Following the External Operation on the Frontal Sinus. A Critical Review of Twenty Cases. Laryngoscope, p. 1063, 1913.

tion, often being so marked as to tightly close the eye. As a rule, absorption will take place slowly under moist boric acid dressings, but it frequently requires several weeks before the lid resumes its normal appearance and function. If the ædema is due to an accumulation in the sinus it will be necessary to insert a probe through the wound, thus permitting its escape, otherwise general suppuration of the tissue may supervene. To avoid these ædematous swellings, the eye should receive the greatest care during the operation by keeping it covered with a gauze pad to prevent pressure from hæmostats, and especially not to apply unnecessary force during retraction.

(b) Diplopia due to the dislocation of the tendon of the superior oblique is not an infrequent symptom immediately after the operation.⁴⁸⁴ The condition gradually disappears after a few days, unless permanent injury has been done. Permanent diplopia following the modified Killian operation appears to be of great rarity.

Hajek, 485 in 10 cases in which the trochlea was resected, did not have permanent diplopia in a single instance.

Killian, 486 in 106 cases, observed diplopia in only five cases, four after four

weeks, and one after ten months.

Kahler, 486 in 30 cases, observed one case of permanent diplopia.

Siebenmann, 487—none in 34 cases.

Ritter ** reports three cases of persistent diplopia and recommends stitching the trochlea to the periosteum of the supra-orbital ridge at the end of the operation. The author has had two cases which have persisted over one and two years respectively. The double vision is more apparent in the lower fields when the patients look downward. The condition in both has been relieved by wearing appropriate glasses and in one case appears to be disappearing. The trouble in the first case is undoubtedly due to the tendon of the superior oblique becoming involved in the scar tissue, as the diplopia did not manifest itself until several weeks after the operation.

- (c) Pneumatocele 489 over the sinus: This occurs when the anterior flap has not adhered to the posterior sinus wall, and is due to the patient forcibly blowing the nose, thus loosening the tissues by inflation. The best means of preventing this is to apply a roll of gauze over this portion at each dressing and hold it firmly in place by the bandage until adhesion has taken place.
- (d) Anæsthesia of forehead over area supplied by the supraorbital nerve. It is, of course, impossible to avoid this occurrence, as the nerve must be divided. As time gradually wears on, sen-

^{484.} Bousseau: De la paralysie de grand oblique dans les operations sur le sinus par voie frontale. Arch. Internat. de Laryng., T. 31, p. 640, 1911. 485. Hajek: Ueber Indikationen zue operat. Behandl. bei der ehron. Stirnhöhlenentzundung. Wien. med. Woehenschr., June 27, S. 1466, 1908. 486. Killian, Kahler, Ritter: Verh. 1st internat. Lary. Kongress, S. 332, 336, 1909. 487. Siebenmann: Zeitschr. f. Ohrenhk., Bd. 61, S. 353, 1910. 488. Ritter: Kosmetische Stirnhöhlenoperationen. Zeit. f. Lary., Bd. 5, S. 30, 1912. 489. Levinger: Pneumocele des Sinus Frontalis. Arch. f. Lary., Bd. 19, S. 528, 1907.

sation slowly appears, until the parts become supplied by collateral branches or the main trunk reunites.

- (e) Supra-orbital neuralgia sometimes appears, due to the involvement of the end of the nerve in the fibrous tissue formation of the scar. Under such circumstances a resection of the nerve is required; therefore, to avoid a second intervention, many operators resect a portion of the nerve at the time of the original operation.⁴⁹⁰
- (f) Stitch abscess: Undoubtedly, many fatal cases have originated from one of these abscesses. The parts, being completely closed by sutures, are in favorable condition for secondary infection, which goes on to meningitis and death. On this account most operators abstain from complete closure of the wound without external drainage, and allow the internal inferior margin of the incision to remain open for forty-eight hours. In cerebral or orbital complications of any sort the entire cavity is packed with iodoform gauze; no sutures are applied until after the fourth or fifth day.

In case of a stitch abscess occurring, the suture must be removed and the wound thoroughly irrigated with 50 per cent. solution of euthymol in water and a small gauze drain inserted.

- being due either to injury to the optic nerve or to the lengthy pressure of the blood-soaked and hardened dressing. One case occurred in my practice 483a the cause of which was never apparent. Nothing unusual presented itself during the operation, nevertheless the optic nerve must have become injured. This can only be explained by either fracture of the lamina papyracea into the optic foramen or a dehiscence in the superior wall of sphenoid, the sheath of the nerve being injured when the sphenoid sinus was opened.
- (h) Osteomyelitis: Postoperative osteomyelitis does not appear to be infrequent, judging from numerous reports of cases from all sides, 493, 494 but, fortunately, every case does not go to fatal termination, as the disease may become localized in a portion of the frontal bone. 494a On the other hand, the entire table of the cranium can become necrosed, as is illustrated in the well-known case reported by Tilley. 495

The only precaution possible against this occurrence while oper-

^{490.} Laurens: Chirurgie du Sinus Frontal. Ann. des mal. de l'oreille, T. 1, p. 521, 1904. 491. Kanapp: Cecite consecutive a l'operation d'une Emphyseme du sinus frontal. Annal d'ocul., T. 126, p. 67, 1901. 492. Freudenthal (354). 493. Sieur et Louvillois: Traitement chirurgical des Antrites Frontales Etude critique des accidents consecutifs (osteomyelite). Arch. Internat. de Laryng., Med. T. 31, p. 733, 1911. 494. Luc (42). 494a. Tilley: Acute Osteo-myelitis of the Frontal Bone. Operation; Recovery. Brit. Med. Journ., July 7, 1917. 495. Tilley: Reported at the meeting of the Brit. Assn., in Portsmouth, 1899.

ating is to keep the raw edge of the bone as sterile as possible by frequent applications of gauze moistened with bichloride of mercury, and, in curetting the sinus, avoid opening up the lymph-channels in the bone.

(i) Meningitis: Suppurative inflammation of the meninges appears to have resulted from operations on the frontal sinus more frequently than any other fatal complication.

The Ogston-Luc method would seem to bear the brunt of most of these cases, 496 the exciting factor being the incomplete removal of all the suppurating ethmoid cells. 497 Injury to the lamina cribrosa also plays an important rôle.

After the Killian operation a number of deaths from meningitis have been reported, although the path of infection has not always been made clear. Tearing out the olfactory filaments in exenterating the ethmoid cells is undoubtedly a prolific source of this postoperative complication, as the autopsy on many of these cases proved that no injury had been inflicted on the lamina cribrosa, yet the path of infection had occurred through that structure. The osteoplastic resection has also been followed by unpleasant sequelæ, and in one case by death from meningitis. 504

THE ULTIMATE AND PERMANENT CONDITION OF THE OPERATED FRONTAL SINUS.

It has unquestionably been the hope of operators that after the primary healing had occurred the sinus would ultimately be covered by normally regenerated mucosa. This, however, is rarely the case, and never takes place in those sinuses in which any considerable areas of mucous membrane have been denuded, for, in regenerating, the ciliated columnar epithelium is replaced by the squamous or pavement type, thus losing the action of the cilia in distributing secretion and expelling extraneous substances. Despite this, it has been shown that it is possible to cause nature to entirely obliterate the sinus cavity with newly-formed spongy tissue.

^{496.} Coffin: Intracranial Complications of Diseases of the Accessory Sinuses. Med. Record, vol. 72, p. 767, 1907. 497. Luc (Soc. Franc. d'otol., T. 20, p. 18, 1904) himself advances this opinion, and has abandoned the operation bearing his name for the procedure of Killian. 498. Mermod: Lepto-meningite apres une operation de Killian. Arch. inter. de Lary., T. 20, p. 51, 1905. 499. Oppikofer: Sinusite Frontale purulente chron. avec abces orbitaire. Arch. inter. de Lary., T. 24, p. 811, 1907. 500. Von Eicken (457), S. 238. In one of these cases the infection occurred through a tampon saturated with pus from a suppurating maxillary sinus. The path lay through the lymph-channels around the olfactory fibres through the cribriform plate to the olfactory bulb and thence to the pia mater. 501. Reinking: Dis. zu Hajek's Vortrag. Vehr. d. deutsch. Lary. Gesell., S. 131, 1907. 502. Hajek: Wein. Lary. Gesell. Mon. f. Ohrenhk., S. 118, 1909. 503. Boenninghaus (479), S. 190, has collected the number of deaths in relation to the number of operations following the Killian method: 375 operations, with seventeen, or 2.6 per cent., deaths. Hajek 503a adds nine cases to this, three having been published and six remain unpublished. I must unfortunately add another to this latter class.

Name of author	Cerebral complications.	Details
7. Jacques 504e	Meningitis 48 hours after operation	Infection through the lymph-sheaths of the olfactory nerves.
8. Jacques ^{504e}	Meningitis 48 hours after	Infection through the lymph-sheaths of the olfactory nerves.
9. Ki'lian-Eieken 504f	Meningitis	Infection through the lymph-sheaths of olfac- tory nerves. Simultaneous purulent maxil- lary sinusitis.
10. Killian-Eicken 5041	Progressive osteomyelitis after primary suture	
11. Killian-Eicken 504f		From splenoid sinus which has not been opened
12. Koschier ⁵⁰⁴ g	Metastatic abscess in the lungs	
13. Lindt 504h	Meningitis eight days after operation	
14. Mermod 504i	Meningitis two days after operation	
15. Noltenius 504k	Meningitis four days after operation	
16. Oppikofer 5041	Meningitis two days after operation	
17. Ritter 504m 18. Report of Seraphin Hospital 504n	Postoperative meningitis	Large defect in lamina cribrosa.
19. Siebenmann 5040	Progressive osteomyelitis after primary suture	Through maxillary sinus which had not been opened.
20. Van den Wildenberg 504p	Death from progressive osteomyelitis	After primary suture and from subsequently operated maxillary sinus.
21. R. H. Skillern	Meningitis immediately following operation. Death on fourth day.	Probably through sheath of olfactory nerves. No autopsy.
21a. R. H. Skillern	Meningitis. First manifestation 48 hours after operation. Death on 3rd day	Autopsy. Intense congestion of brain. Ven- tricles filled with turbid fluid. No pus Original focus of infection not discovered 504 q.
22. Freudenthal 504r	Meningitis. Thrombus in lung. Sinus	No autopsy.
23. Herzfeld *	Epidural abscess Meningitis—third day Meningitis	Purulent meningitis. No autopsy.
26. Imperatori ^{504t}	Second operation five years after first. Splen- oid curetted.	Basal meningitis. Bone intact. Influenza bacillus.
27. Phillips 504s	abscess	
28. Smith, H. ^{504s}	Septicæmia two weeks	No autopsy
30. Richardson ^{504s}	Meningitis five days Osteomyelitis and brain abscess	Beginning meningitis at time of operation. Frontal lobe abscess entire brain injected.
32. Brown 504x	Meningitis. Death two months after operation	Subdural abscess in frontal lobe.
33. Scruton 504s	Meningitis. Death on fourth day.	Autonsy. Dura bulging, Purulent exudat
34. Leopold ⁵⁰⁴ y	Purulent leptomeningitis Death on fourth day	over right frontal lobe. Longitudinal sinu filled with pus.
35. Shurley ^{504z}	Meningitis Meningitis. Third day. Death same night	No details. Chronic suppurative meningitis. Pneumo coccie

503a. Hajek: Lehrbuch, 1915. S. 252, note. 504. Hoffman: Ueber Osteoplastische Operationen der Stirnhöhle. Verh. d. deutsch. Lary. Gesell., S. 132, 1907. 504a. Grant: Cent. f. Larynx, S. 157, 1910. 504b. Hajek: Die Behandlung der Empyeme der Nasennen-

Ssamoylenko * operated on the frontal sinuses of dogs and cats, using the following technic: One sinus was opened by resecting most of the anterior wall; the lining mucosa was thoroughly removed by curettage and the cavity dried with hot air. Tincture of iodine was painted over the denuded surfaces, and the wound closed under antiseptic precautions. The sinus on the opposite side was left untouched for purposes of control. After various lengths of time the animals were killed and sinuses opened, with results as follows: After two weeks the sinus begins to close from the lowest angle with a marrow-like substance, which eventually fills the cavity, ossification commences about the third month. In this manner complete obliteration of the sinus with new-formed bone tissue occurs. As the bony structure of these animals is identical with that of man, it is certain that under similar conditions these changes also occur in the human being.

Name of Author	Cerebral Complications	Details
1. Grant 504a	Meningitis	Apparent infection through the veins.
		Apparent infection through lymph-vessel.
3. Hajek 504b	Death from meningitis three days after op- eration	
4. Hajek ^{504b}	Subdural and intra- dural abscess six days after operation	
5. Heine 5040	Osteomyelitis. Puru- lent lepto-menin- gitis	
6. Hoseh 504d	Meningitis three days after operation	Fracture of the crista galli and laceration of dura.

benhöhlen. Zeit. f. Laryng, Bd. 2, S. 481, 1910. 504c. Heine: Berl. Otol. Gesell. Monat. f. Ohrenhk., S. 568, 1906. 504d. Hoseh: Unsere Erfolge der Radikal Operation des Sinusitis frontalis. Zeit. f. Ohrenhk., S. 347, 1910. 504e. Jacques: Congres Francais d'Oto. Rhino. Laryngologie. Ann. d. Mal. de l'orielle du Laryngology, T. 36, p. 610, 1910. 504f. Killian-Eicken: Unsere Erfarungen mit der Killianschen Stirhöhlen operation. Verh. d. 1 Internat. Laryng. Kongr. Wien, S. 328, 1909. 504g. Koschier: Wein. Laryng. Gesell. Monat. f. Ohrenhk., S. 428, 1910. 504h. Lindt: Cited by Luc. Complic. Craniennes et intracraniennes des Antrites Frontales suppurees. Ann. d. Mal. de l'orielle du Laryngology, T. 35, p. 325, 1909. 504i; Mermod: Lepto-Meningite apres une operation de Killian. Archiv. int. de Laryng., T. 20, p. 48, 1905. 504k. Noltenius: Cited by Thiele. Archiv. f. Laryng., Bd. 14, S. 543, 1903. 504i. Oppikofer: Sinusite Frontale purulente chron. et Archiv. int. de Laryng., T. 24, p. 811, 1907. 504m. Ritter: Berl. Otol. Gesell. Monat. f. Ohrenhk., S. 569, 1906. 504n. Report of Scraphin Hospital, Stockholm. 504o. Siebenmann: Zeit. f. Ohrenhk., S. 362, 1910. 504p. Van den Wildenberg: Tod. nach. progressiver Osteomyelitis, etc. Yahres-Versam. d. Belgisch. oto-rhino-laryng. Gesell. Cent. f. Laryng., S. 467, 1909. 504q. Skillern: Death Following Double Killian Operation on Frontal Sinuses. Penna. Med. Journ., p. 302, Sept., 1920. 504r. Freudenthal: Brain Infection in Sinus Disease. Trans. Am. Ac. Ophthal. and Oto-Laryng., 1913. 504s. Personal Communication. 504t. Imperator: Report of a Case of Chronic Frontal Sinusitis, etc. Laryngoscope, p. 580, 1915. 504w. Personal Communication by D. J. G. Wishart. 504x. Personal communication by Hill Hastings. *Cited by Freudenthal (504r). 504y. Leopold: Journ. A.M.A., May 27, 1916. 504z. Shurley: Personal Communication. 504za. Butler: Meningitis Due to Frontal Sinus Suppuration with a Report of Three Fatal Cases. Ann. Otol., Rhin. and Laryng., p. 666, Sept., 1920.

*Ssaymoylenko, Postoperative Verördung der Stirnhöhlen. Arch. f. Laryng., Bd. 27, p. 137, 1913.

PART IV.

ETHMOID LABYRINTH.

ANATOMY.

The ethmoid labyrinth embraces all that portion lying between the two lateral plates of the orbit. (Fig. 14.) It is composed of two capsules, with a partition (lamina perpendicularis) between. The capsules have a prolongation at their internal inferior angle which corresponds to the middle turbinate. The external inferior angle or body of the capsule represents the ethmoidal bulla, and is the most dependent portion of the cellular structures. Immediately beneath the bulla may be observed the cross section of the uncinate process, which at its curve is the lowest portion of the ethmoid bone.* It will be noted that the ethmoid occupies approximately one-half of the entire space between the floor of the nose and the cribriform plate. The lamina cribrosa and lamina papyracea do not meet, but allow a vacant space, which is covered in by the fovea ethmoidalis of the frontal bone. (See page 13.) Along the internal lateral wall of the capsule a projection occurs which represents the superior turbinate. It will be at once apparent that this is not a true turbinate bone, but rather formed by an indentation in the body of the ethmoid. If the section is made through the anterior ethmoidal cells this structure will not be visible. The ostia of the anterior ethmoidal cells lie beneath the middle turbinate in the middle passage, while those of the posterior labyrinth empty into the superior nasal passage below the superior turbinate.

LATERAL NASAL ASPECT.

The relation of the ethmoid capsule to the lateral wall of the nose will be observed in Fig. 9. The anterior boundary is apparently formed by the anterior border of the middle turbinate, although the actual boundary is represented by the uncinate process. The posterior border corresponds to the anterior sphenoidal wall, or, when present, to the spheno-ethmoidal fissure. The pendulous portion of the middle turbinate enters so slightly into the formation of the capsule proper that it should be removed

^{*}The pendulous middle turbinate not being considered.

in order to minutely study the lateral wall. (Fig. 10.) It will be observed that the capsule is composed of several furrows running in an oblique direction from behind forward and below upward. As these represent the fundamental ground-work of the entire structure it would be well to apply the scheme of Seydel ⁵⁰⁵ for our further consideration of this labyrinth.

For the purpose of understanding the construction of this capsule let us suppose that a box was fitted up with four curved

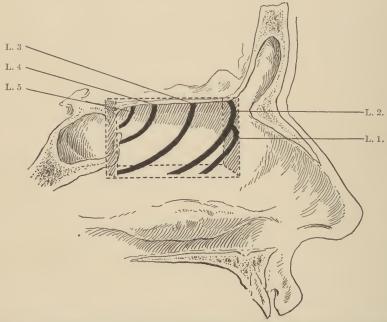

Fig. 172.—Schematic reproduction of the construction of the ethmoid capsule. L. 1. Partition of uncinate process. L. 2. Partition of the ethmoidal bulla. L. 3. Partition of the middle turbinate. L. 4. Partition of the superior turbinate.

partitions, three complete and one partial. (Fig. 172.) The three posterior partitions extend completely from the top to the bottom, making these closed spaces, while the anterior incomplete one reaches from the bottom but halfway to the top. The box is now covered by a lid which extends some distance below the lower edge. The ethmoid capsule may be compared with this structure. The lid which corresponds to the middle and superior turbinate is raised, bringing into view the partitions which correspond to the lamellae of the various structures which enter into the forma-

^{505.} Seydel: Ueber die Nasenhöhle der höheren Saugethiere u. d. Menschen. Morpholog. Jahrebücher. Leipsig, 1891.

tion of the labyrinth. (Fig. 172.) Partition or lamella No. 1 represents the uncinate process, lamella No. 2 the bulla ethmoidalis, lamella No. 3 the middle turbinate, and lamella No. 4 the superior turbinal passages. Above these grooves lie the network of cross lamella which form and constitute the ethmoid cells. The number and size of these cells depend upon the position of the lamella.

LAMELLA OF UNCINATE PROCESS.

Unlike the remaining, this structure does not reach the frontal bone (fovea ethmoidalis), but takes its origin from its fellow (lamella of bulla). By curving downward below and at equal

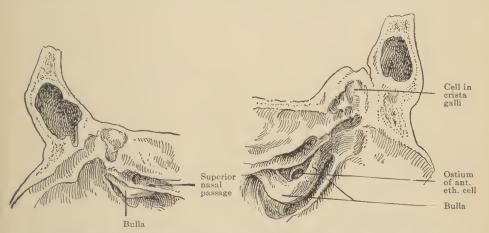

Fig. 173.—Small bulla ethmoidalis.

Fig. 174.—Unusually large bulla ethmoidalis.

distance from the bulla it forms the passage known as the semilunar hiatus. Its partial failure above allows the frontal sinus to empty into the hiatus semilunaris, otherwise this sinus would be occluded. At that point where this lamella joins with that of the bulla a pocket is formed, causing the hiatus to end blind. This to a greater or lesser degree may be found on nearly every specimen. Occasionally an ethmoid cell buries itself under the lamella of the uncinate process, a condition which adds to the difficulty of sounding the frontal sinus. This cell is situated for the most part directly under the prominence of the agger nasi causing a marked enlargement of the hiatus semilunaris at this point or directly at the junction with the frontal sinus. The surgical importance of this will at once be apparent, for should the wall on the nasal aspect be opened, it immediately constitutes a short cut to the frontal sinus from the nose.

LAMELLA OF THE BULLA.

This represents the first complete partition of the ethmoid capsule and reaches from the pars orbitalis of the frontal bone to the capsular base as well as from the lateral nasal surface to the lamina papyracea. When the inferior portion of this lamella is opened, the lowest part of the ethmoid capsule is penetrated. The shape of this structure varies greatly in the normal individual, sometimes it is quite flat and inconspicuous (Fig. 173), sometimes considerably enlarged and very prominent (Fig. 174). The largest and most constant ostium of the anterior ethmoid cells lies in the passage between this structure and the middle turbinate about in the centre of the bulla. (Fig. 174.)

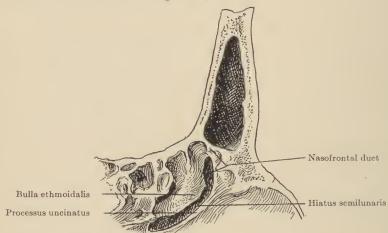

Fig. 175.—Formation of ductus nasofrontalis.

The presence or absence of a nasofrontal duct is due to the position of this lamella. If the lamella of the bulla is situated far forward at its superior extremity it encroaches upon the floor of the frontal sinus, causing the latter to become fore-shortened. Under these circumstances a narrow passage is formed before the ostium of the sinus is reached. (Fig. 175.) The length and breadth of this duct depend entirely upon the position of the bulla lamella. It is formed by the following structures: In front by the superior nasal spine, externally by the lamina papyracea, behind by the bulla lamella and internally by the external surface of the middle turbinate.

LAMELLA OF MIDDLE TURBINATE.

This also represents a complete partition, being the longest of all the lamella, and is of particular importance because it represents the dividing line between the anterior and posterior ethmoidal labyrinth. If this lamella lies in front of its normal position, the posterior labyrinth is correspondingly enlarged, and vice versa. All of the ostiums of the posterior cells empty above and behind this structure.

It is not possible to judge from mere position whether a certain cell belongs to the anterior or posterior labyrinth, as it is possible for one lying directly over the bulla to empty into the superior nasal passage. As the lamella of the middle turbinate separates the middle from the superior nasal passage, this structure is necessarily the partition which separates the anterior and posterior labyrinths; therefore, it would be more correct, from an anatomical point of view, to designate the cells according to their drainage, *i.e.*, cells of middle nasal passage and cells of superior nasal passage.

LAMELLA OF SUPERIOR TURBINATE.

While this partition is short, nevertheless it is complete, reaching to the posterior base of capsule. It assists in forming the

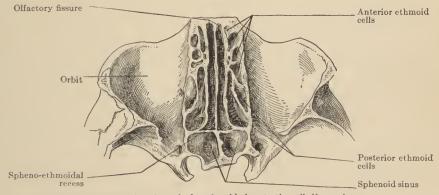

Fig. 176.—Cross section through the ethmoid close to the cribriform plate.

superior nasal passage, and contains the ostiums of the posterior ethmoid cells. This plate of bone holds an intimate relation with the anterior wall of the sphenoid and enters largely into the formation of the spheno-ethmoidal fissure. If it inserts near the median line, this fissure is not well marked, while if it curve backward and outward, a considerable recess between the posterior body of the capsule and the anterior wall of the sphenoid results. (Fig. 176.)

The number of cells in each labyrinth varies in the normal subject, the lowest number being two or three (Fig. 177), the highest about ten or twelve (Fig. 178). They appear to bear no especial relation to one another, and their form and size vary to

such an extent that two ethmoidal labyrinths rarely present the same formation, although from the orbital aspect it is usually possible to trace out the different lamellæ. (Figs. 179, 180.) On this account the ostiums must vary in number. Each cell has its

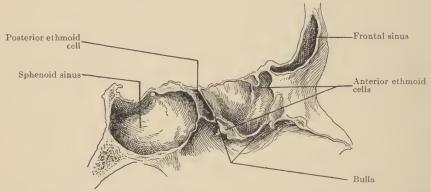

Fig. 177.—Entire ethmoid capsule is composed of three cells: two anterior and one posterior. Enormous ethmoidal bulla.

separate outlet, although some may empty into others before finally apearing in the nasal cavity. The total capacity of the entire labyrinth approximates 8 to 10 cubic centimetres.⁵⁰⁶ The



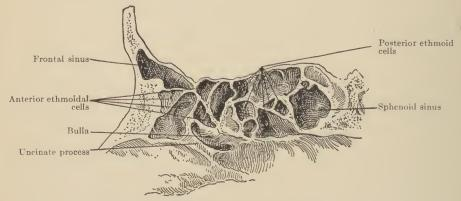

Fig. 178.—Extension of entire ethmoidal labyrinth.

anterior cells empty into the hiatus semilunaris and into the middle nasal passage, and are not confined to any given number.

Anterior cells consist of those of the infundibulum (infundibular cells), those of the pre-ethmoidal recess, and those of the bulla.

Infundibular cells can occur in three places: Anterior, superior and posterior

(Fig. 181). The usual positions are anterior under the uncinate process, and superior under the attachment of the ground lamella of the bulla to that of the uncinate process.

The anterior cell, when present, lies beneath the agger nasi, and, as its ostium in the hiatus semilunaris is situated directly below the ostium of the frontal sinus (Fig. 181), it has been suggested that the sinus may be reached by the probe by this route with greater facility than by the old method of first going beneath the middle

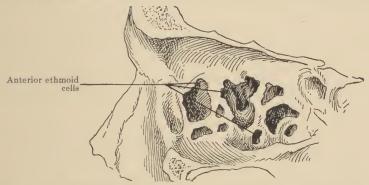

Fig. 179.—Ethmoid labyrinth opened from the orbit, showing the size and number of component cells. turbinate. Fig. 1 attempting this procedure it is, of course, necessary to resect the nasal wall of the agger nasi.

Pre-ethmoidal recess. Cells which empty into this space are those lying between the lamella of the middle turbinate, lamella of the bulla and orbital plate of frontal (Fig. 182). The fronto-ethmoidal cells may be included in this category.

These cells by impinging upon the naso-frontal duct cause it to assume a tortuous course, thereby interfering with drainage in the event of infection of the frontal sinus (Fig. 183).

Bulla cells. The ostiums of the cells entering into the formation of the bulla are situated in the recess formed by the bulla and middle turbinate and sometimes in front, emptying directly into the hiatus semilunaris.

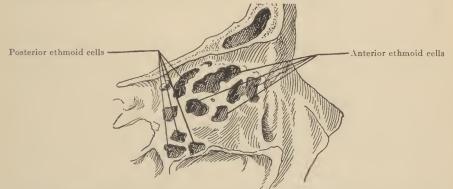

Fig. 180.—Another labyrinth opened from the orbit. Mark dissimilarity in structure from Fig. 179.

The posterior cells are somewhat more regularly placed, one being forward at the junction of the middle and superior turbinate, one lying laterally and one posterior and superior.

506a. Mosher: The Applied Anatomy and the Intranasal Surgery of the Ethmoidal Labyrinth. Trans. Am. Laryng. Assn., p. 25, 1912.

The anterior of these lies immediately behind the bulla, so that the posterior wall of the bulla represents the anterior wall of the posterior ethmoidal cell. This cell may occupy a large portion of the inner wall of the orbit or may be prolonged into the orbital vault or even the frontal bone.

Lateral cell. Sometimes this cell pushes itself into the lesser wing of the sphenoid, under which circumstances it lies beneath the optic nerve and ophthalmic

artery.

Posterior cell. This cell forms the posterior boundary of ethmoid labyrinth and at the same time the anterior wall of the sphenoid.

Strictly speaking, cells of the anterior and posterior labyrinth are misnomers, as frequently a cell will be found situated in the anterior portion of the capsule which empties into the superior nasal passage. Under these circumstances it would be better to divide the labyrinth into cells of the middle nasal passage and cells of the superior nasal passage. The gross relation of the ethmoidal labyrinth to the true sinuses may be seen in the schematic drawing taken from Hajek. (Fig. 21.)

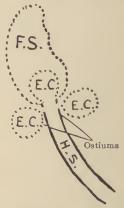

Fig. 181.—Diagrammatic representation of infundibular cells. F.S., frontal sinus. E. C., ethmoid cell. H. S., hiatus semilunaris.

A horizontal section of the entire ethmoid labyrinth shows that it is broader behind at its junction with the sphenoid than in front where it is in relation to the frontal sinus. (Fig. 176.) The posterior measurement between the nasal wall and lamina

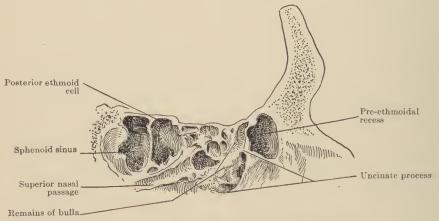

Fig. 182.—Section through ethmoid labyrinth. Frontal sinus absent.

papyracea is about 1.5 cm., while anteriorly in the region of the lachrymal bone it may only measure 0.5 to 0.8 cm. This is of great importance to remember while using a hook or Ballenger

knife, as a much deeper incision can be made posteriorly without fear of injuring the os-planum, but if the instrument is drawn straight forward the lachrymal bone is sure to be encountered.

RELATION OF ANTERIOR ETHMOID LABYRINTH TO FRONTAL SINUS. 507

One can hardly speak of a strict normal relation between these two structures, as deviations and irregularities are found in almost every skull examined, yet for purposes of comparison a certain standard must be accepted. If the lamella of the uncinate process and bulla are normal in every respect (size, shape and position), the frontal sinus coming down in the shape of a funnel, we can



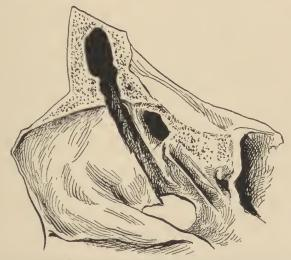

Fig. 183.—Frontal sinus and hiatus semilunaris forming a straight passage.

consider this the normal type. Under these circumstances the semilunar hiatus and the frontal sinus would form a continuous and straight passage, the bulla lying posterior and somewhat superior. (Fig. 183.)

ANOMALIES OF ETHMOID LABYRINTH.

Deviations from the normal may occur in several ways:

- 1. By malposition or displacement of the lamellæ.
- 2. By partial or complete absence of lamella.
- 3. By projections of the air spaces beyond the borders of the ethmoid capsule into other structures.

^{507.} Heyman and Ritter: Zur Morphologie und Terminologie des mittleren Nasenganges. Zeitschr. f. Laryngologie, Bd. 1, S. 1, 1909.

- 4. By dehiscences.
- 1-2. As these anomalies are dependent upon irregularities in the lamella, they will be considered under one head.
 - (a) In the lamella of uncinate process: The principal anoma-

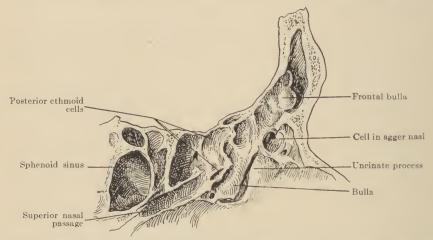

Fig. 184.—Frontal bulla formed by the upward and forward displacement of the lamella of bulla ethmoidalis onto the posterior wall of the frontal sinus.

lous formations of the structure occur in the following ways: (1) upward extension of lamella; (2) partial failure of lamella; (3) cell dividing lamella.

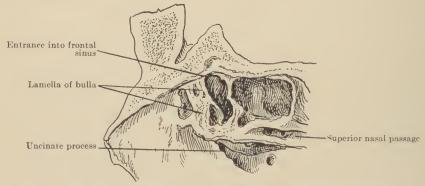

Fig. 185.—Anomalous situation of the uncinate process. Frontal sinus emptying into an anterior ethmoid cell.

(1) Upward extension of lamella (Fig. 184). This plate, instead of taking its origin from the bulla, rises upward into the frontal sinus, forming a cell at the base of this cavity. This is one of the forms of the so-called frontal bulla.⁵⁰⁸ It would be

^{508.} Shambaugh: Construction of Ethmoidal Labyrinth. Ann. Otol., Rhin. and Lary., Dec., p. 771, 1907.

difficult to sound the frontal sinus in the presence of this anomaly, as the point of the instrument would find lodgment in the frontal bulla unless the sound closely followed the mesial side of the middle turbinate.

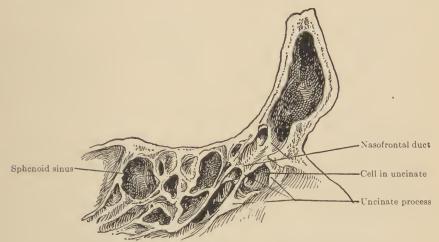

Fig. 186.—Anterior ethmoid cell situated beneath the uncinate process.

(2) Partial failure of lamella (Fig. 185). The uncinate process takes its origin from the base of the ethmoidal bulla, thereby obliterating the anterior portion of the hiatus semilunaris. The

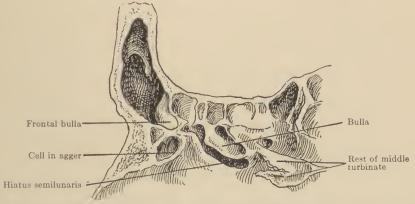

Fig. 187.— Frontal bulla formed by encroaching of an infundibular cell into the frontal sinus.

frontal sinus opens into an anterior ethmoid cell (bulla), which in turn communicates with the middle nasal passage through its normal ostium. This formation absolutely precludes the possibility of introducing a sound into the frontal sinus. (3) Cell dividing lamella of uncinate process (Fig. 186). When an air space is formed in this process it is always situated at the base or at that portion of the lateral nasal wall which is known as the agger nasi. The ostia of these cells always empty

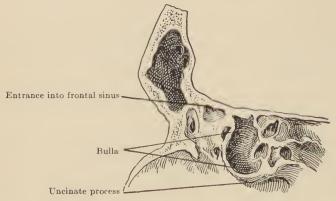

Fig. 188.—Downward displacement of bulla with obliteration of the hiatus semilunaris.

into the infundibulum and are known as infundibular cells. (Fig. 186.) An infundibular cell at the anterior extremity of the hiatus may bulge into the frontal sinus, forming another variety of a bulla frontalis. (Fig. 187.)

(b) In the lamella of the bulla ethmoidalis: The bulla is prac-

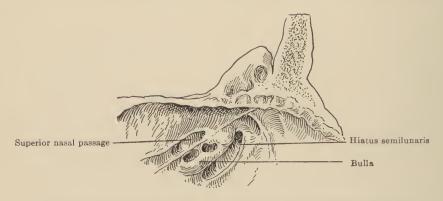

Fig. 189.—Upward displacement of bulla with enlargement of the hiatus semilunaris.

tically always constant, but is subject to various deviations from the normal. These irregularities are seldom due to an absence of portions of the ground lamella, but rather to some malposition or displacement. These displacements may be (1) downward, (2) upward, (3) forward, and (4) backward. (1) Downward displacement of ethmoidal bulla (Fig. 188). Comparing this with the normal, it will be seen that the bulla is situated further downward and backward, causing a considerable space to be formed between the connecting lamella of the

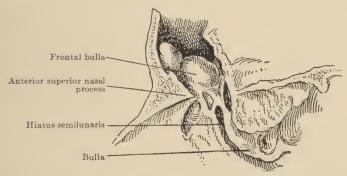

Fig. 190.—Formation of a frontal bulla through the upward extension of the lamella of the uncinate process,

uncinate process and bulla and the frontal ostium. Under these circumstances the hiatus has absolutely no relation with the frontal sinus. In order to sound this cavity the instrument must be introduced far above the bulla.

(2) Upward displacement of the bulla (Fig. 189). This

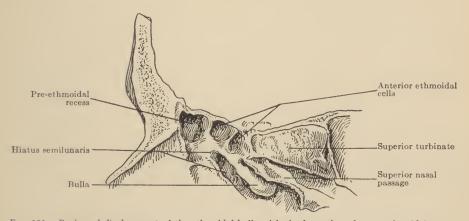

Fig. 191.—Backward displacement of the ethmoidal bulla with the formation of a pre-ethmoidal recess.

formation is, in reality, due to lack of development in the bulla. The ground lamella does not project into the middle nasal passage in any marked degree, but leaves a large free passage into the frontal sinus. This is one of the most favorable formations for introducing a catheter into the frontal sinus.

(3) Forward displacement of bulla (Fig. 185). The bulla lamella is pushed forward against the uncinate process, thereby obliterating the hiatus. In our specimen the only apparent outlet to the frontal sinus is situated close to the cerebral wall. In



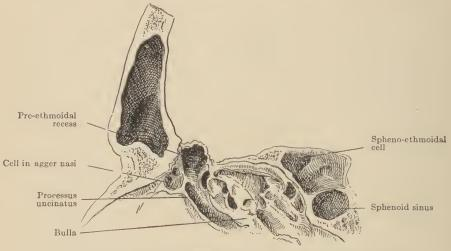

Fig. 192.—Lamella of middle turbinate displaced forward. Large spheno-ethmoidal cell.

order that the frontal sinus may have an outlet, an opening is formed in the lamella of the bulla. When the lamella runs up into the frontal sinus another variety of frontal bulla is formed. (Fig. 190.)

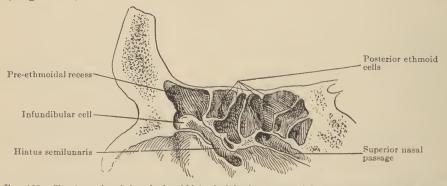

Fig. 193.—Showing reduced size of ethmoid labyrinth in the absence of the frontal and sphenoidal sinuses. Well-marked infundibular cells.

(4) Backward displacement of bulla (Fig. 191). When this structure is displaced backwards a vacant space occurs above the end of the hiatus and in front of the lamella of the bulla. As this space lies in front of the ethmoid capsule proper, yet communicates with the nose inside of the semilunar hiatus, it might be well to designate it as the pre-ethmoidal recess. When this anomaly is present the frontal sinus finds its outlet at this point.

(c) In the lamella of the middle turbinate: The only change of note observed in this lamella is that of malposition forward or backward. In the first instance, if the ground lamella lies too far forward, it naturally, being the boundary between (Fig. 192) the anterior and posterior labyrinth, reduces the size of the space occupied by the anterior cells and enlarges that for the posterior.

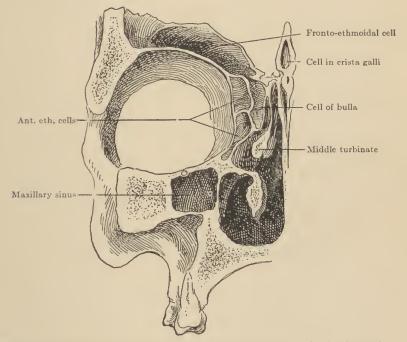

Fig. 194.—Fronto-ethmoidal cell extending almost the width of the orbit. Cell in crista galli.

If it lie too far backward, the opposite is the case; therefore, the relation of the anterior to posterior group of cells depends entirely upon the position of the ground lamella of the middle turbinate.

- (d) In the lamella of the superior turbinate: When the lamella of the superior turbinate assumes a horizontal direction the posterior ethmoidal cell will occasionally override the sphenoid sinus, giving the appearance on section as though the sphenoid sinus was divided by a partition. (Fig. 192.)
 - (e) Extension of entire labyrinth (Fig. 178): The anterior

cells extend over the hiatus almost into the nasal bones, while the posterior occupy some of the space normally held by the sphenoid sinus. The number of cells in both labyrinths is fourteen—six in the anterior and eight in the posterior.

(f) Contraction of the entire labyrinth (Fig. 193): The cells are pushed together antero-posteriorly, occupying much less space than normally. The entire labyrinth is composed of but six cells, all of them having the appearance as though compressed from behind, forward. Neither sphenoid nor frontal sinus is present.

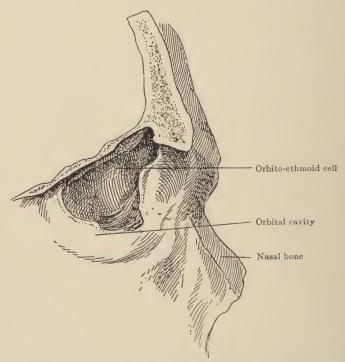

Fig. 135.—Fronto- or orbito-ethmoid cell. Frontal sinus lies directly in front and does not communicate.

- 3. By Projections of the Air Spaces.—Normally, the cells of the ethmoid labyrinth are contained within the limits of the ethmoidal capsule. Under certain circumstances they may extend far beyond these boundaries into the (a) frontal, (b) maxillary, and (c) sphenoid bone, and occasionally into the (d) middle turbinate.
- (a) Fronto-ethmoidal cells: These are formed by burrowing their way between the orbital plate of the frontal bone, and may, in extreme cases, extend almost the entire width of the orbit.

(Fig. 194.) They frequently present themselves in the supraorbital ridge outside of the frontal sinus, from which they are always separated by a thin partition. (Fig. 195). The ostiums of these cells are usually situated in the superior portion of the middle nasal passage, directly posterior to that of the frontal sinus, so that in case of their presence, in sounding it would be impossible to judge into which the instrument had penetrated.

(b) Maxillo-orbital cells: These are caused by the bulla occupying a lower position than normal, whereby the outer wall of the lowest cells is formed by the orbital wall of the superior maxillary instead of the lamina papyracea of the ethmoid. (Fig. 40.) No especial significance need be attached to these, as they are readily reached through the nose when necessary.

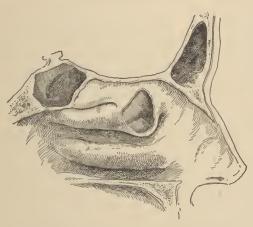

Fig. 196.—Anomalously situated ethmoid cell occupying the anterior extremity of the middle turbinate.

(d) Cell in middle turbinate: This anomalous formation consists of one or more cells which have hollowed out the body of the middle turbinate. (Fig. 196.)

It was formerly supposed that these cells were hone cysts and of pathologic origin. Investigation, 609 510 511 however, has shown that this theory was false, for the following reasons:

1. They contain ostia as any other ethmoidal cell.

2. The whole structure from a microscopical point of view is similar to a corresponding healthy portion of the ethmoid capsule.

3. No evidence is presented that any pathological process has contributed to the formation of the structure.

These cells may be of any size, from a mere indentation in the base of the middle turbinate to an enormous distention of the entire structure, completely occluding the naris on that side. They undoubtedly grow during adult life under normal circumstances. The ostia of these cells are usually situated in the superior nasal passage at the angle of junction of the middle and superior turbinates, but occasionally empty into the middle nasal

^{509.} Kikuchi: Der histologische Bau der Knochenblasen in der Nase, etc. Arch. f. Laryn., Bd. 14, S. 308, 1903. 510. Lothrop: The Anatomy of the Inferior Ethmoidal Turbinate Bone, etc. Annals of Surgery, vol. 38, p. 233, 1903. 511. R. H. Skillern: Beitrag zur Kenntnis der Sogenannten Knochenblasen der mittleren Muschel. Arch. f. Lary., S. 254, Bd. 23, 1910.

passage, the ostia there being situated on the external aspect of the middle turbinate opposite the ethmoidal bulla.

4. Dehiscences.⁵¹²—Congenital defects have been noted in certain portions of the ethmoid capsule, particularly the lamina papyracea. In the recent state the break in the continuity of the bony structure is covered in by fibrous tissue. The significance which these anomalies bear is in direct relation to the facility with which infection may travel from the diseased ethmoid cells to the orbital structures. Emphysema of the orbit has been observed on forcibly blowing the nose or sneezing, a circumstance which must be attributed to the pressure of dehiscences in the bony partition between the nose and the orbit (lamina papyracea). Defects have also been noted in the superior wall of the posterior cells.⁵¹³

The mucosa lining the cells of the ethmoid labyrinth is similar to that of the sinuses, except somewhat thinner. It contains some few glands—sufficient to keep the surface moist. The olfactory filaments are situated on the superior turbinate, about in its centre.

BLOOD SUPPLY.

The ethmoid obtains its blood supply from the superior nasal branch of the sphenopalatine, as well as the anterior and posterior ethmoidalis, which spring from the ophthalmic artery. (Plate Ia.) None of these arteries is of any considerable size.

VENOUS ANASTOMOSES.

Veins are divided into two groups: 1. Ethmoidal veins returning along the course of their respective arteries, penetrating the anterior and posterior ethmoidal foramina into the orbit, finally emptying into the ophthalmic vein which empties into the cavernous sinus. (Plate Ib.)

2. The ethmoidal veins on the cribriform plate anastomose freely with the veins of the dura mater and the superior longitudinal sinus. These explain why thrombosis of the longitudinal and cavernous sinus can occur from purulent ethmoiditis. They also explain why cases of meningitis following ethmoiditis have occurred without the intervening bone being affected.

^{512.} Onodi: Die Dehiscenzen der Nebenhöhlen der Nase. Arch. f. Lary., Bd. 15, S.62, 1903. 513. Sieur and Jacob (506), p. 253.

RELATION OF POSTERIOR ETHMOIDAL CELLS TO OPTIC NERVE. 514

The normal relation of this nerve to the posterior ethmoidal cell of moderate size is only at the posterior, superior and external angle, and is separated by several millimetres. (Fig. 197.) As the optic nerve leaves the chiasm it courses through the optic groove toward the centre of the eyeball, taking, of necessity, an outward and forward course. The normal ethmoid labyrinth being directed solely forward, it stands to reason that these two structures diverge as they run anteriorly. In certain anomalous

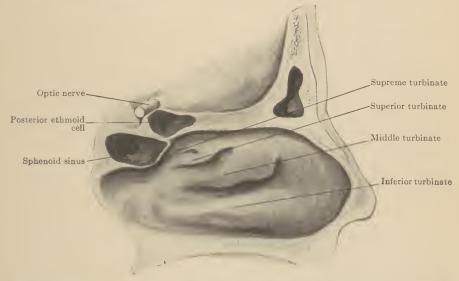

Fig. 197.—Lateral wall of nose with spheno-ethmoidal cell showing intimate relation of optic nerve. (After Onodi.)

formations the posterior ethmoid cells may extend into the lesser wings of the sphenoid. Under these circumstances the optic nerve lies for several millimetres of its course almost within the cavities of these cells, being separated from them by a thin layer of mucosa, or, at best, by an incomplete bony canal. (Fig. 198.) It depends entirely upon the amount of reabsorption that has occurred as to the proximity of the nerve. The importance of being cognizant of this anomalous possibility is obvious, particularly when considering blindness of nasal origin.⁵¹⁵

^{514.} Onodi: Das Verhältniss des Nervus opticus zu der Keilbeinhöhle u. d. hinteresten Siebbeinzellen. Arch. f. Lary., S. 360, Bd. 14, 1903. 515. Loeb: The Optic Nerve and the Accessory Cavities of the Nose. Ann. Otol., Rhin. and Lary., p. 243, 1909.

PHYSIOLOGY OF THE ETHMOID.

A different function must be attributed to the ethmoid cells from the sinuses proper, however great our ignorance of the physiological significance of the latter may be. In the first place the anatomical configuration of the two structures is totally dissimilar. The sinuses (frontal, maxillary and sphenoid) are true cavities enclosed by bony walls and outside of, or adjunct to, the nasal cavity proper. The ethmoid labyrinth, on the other hand, may be likened unto a sponge and is contained within the boundaries of the respiratory portion of the nose.

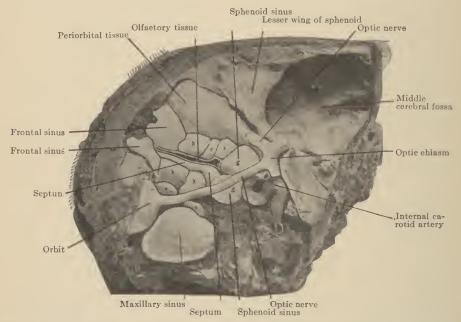

Fig. 198.—Normal relation of optic nerves to sphenoid sinus and posterior ethmoid cells. xx Ethmoid cells. S. Sphenoid sinus. (After Onodi.)

From these anatomical facts and from the experiments of Paulsen,⁵¹⁶ Zwaardemacher,⁵¹⁷ and others on the air currents passing through the nose during inspiration and expiration (Fig. 199), we can state definitely that this structure exercises great influence on the warming and moistening of the inspired air.

The air, on inspiration, describes a half-circle on passing through the nose from the entrance of the nares to the choana. It first impinges on the anterior end of the middle turbinate and is divided into two streams, one passing through the

^{516.} Paulsen: Mitth. d. Vereins Schleswig-holst. Arzte. Heft 10, 1885. 517. Zwaardemacher: Die Physiologie des Geruchs. S. 50, 1895.

olfactory fissure, the other, which is smaller, beneath and through the middle nasal passage. On expiration the posterior extremity of the middle turbinate acts as a shield and diverts the main stream outward through the middle meatus. The devious passage thus taken by the air currents insures the greatest possible absorption of heat and moisture before entering the larynx.

ÆTIOLOGY AND PATHOLOGY.

Before discussing the cause of ethmoidal disease we must consider the various pathological conditions to which it is susceptible. 518 These may be divided into:

- 1. Acute catarrhal inflammation.
- 2. Acute suppurative inflammation.

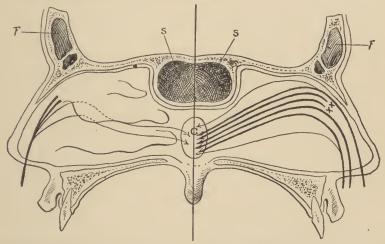

Fig. 199.—Direction of air currents through the nose. Right side, lateral nasal wall. Left side, septum. S. Sphenoid sinus. F. Frontal sinus. C. Choanæ.

- 3. Chronic catarrhal inflammation. (Hyperplastic ethmoiditis.)
- 4. Chronic suppurative inflammation. (Empyema.)
- 5. Chronic catarrhal inflammation with suppuration.*

1. ACUTE CATARRHAL INFLAMMATION.

This condition occurs to a greater or lesser degree with every acute coryza, depending upon the length and severity of the attack.

518. Uffenorde: Die Erkrankungen des Siebbeins. Jena. 1907.

*To Bosworth (Various Forms of Disease of the Ethmoid Cells, New York Med. Journ., Nov. 7, 1891) belongs the priority of first recognizing and describing the different affections of the ethmoid cells, as he anticipated Uffenorde by some sixteen years. This classification was the following:

1. Myxomatous degeneration without purulent discharge.

2. Extracellular myxomatous degeneration with purulent discharge.

3. Purulent ethmoidities with polypi.

4. Intracellular polyp without pus discharge.

5. Intracellular polyp without pus discharge.
This was later endorsed by Rice (Relations of Pathologic Conditions of the Ethmoid Region to Asthma. Trans. Am. Laryn. Assn., p. 91, 1899). It will be noted in Bosworth's classification that several of the divisions are in reality the same affection, thus number four and number one are practically identical, the former being an advanced condition of the latter, and, again, number two and number five represent different stages of the same pathological condition.

The mucosa of the uncinate process, bulla and external surface of middle turbinate become swollen, having the appearance of a myxomatous degeneration with punctiform hemorrhages on various parts of the surface. The interior of the cells shares in these pathological changes. Resolution occurs more slowly than in the general nasal mucosa. That this condition may result from irritation alone is shown by the results seen in the mucosa following resection of a portion of the middle turbinate.

2. ACUTE PURULENT INFLAMMATION.

Acute empyema of the ethmoid cells per se is, generally speaking, a uncommon affection, at least in our country. It is usually associated with acute frontal sinus empyema (anterior cells) or if arising idiopathically may be traced to one of the infectious diseases (influenza, diptheria, scarlet fever, measles, etc.). Resolu-

Scarlatinal infections of the ethmoid tend to spread toward the orbital wall and are so virulent that the underlying periosteum and bone are early involved. This accounts for the great tendency to break through into the orbital cavity or externally near the inner corner of the eye, thus causing a fistula which usually persists until the infected bony portion is either thrown off as a sequestrum or removed by operative means. The extent of osseus infection is usually small, although it may be so extensive as to lead to phlegmon of the orbit. This complication is fortunately relatively rare. Schilperoort finding but three cases in 450 of scarlatina.

tion occurs more readily than in the sinuses proper on account of the relatively good drainage of each cell, together with the action of the cilia, which, on account of the small mass of secretion to be expelled, are not so taxed as in the larger cavities.

During the later stages of a fresh coryza it is frequently observed that large masses of purulent secretion are continually blown from the nose with immediate relief of the "stuffiness." Much of the secretion has been thrown off from the ethmoid cells.

In this form of disease the mucous membrane is deep red and covered with a thick purulent secretion. In contradistinction to the catarrhal type this form is directly due to micro-organismal invasion.

Symptoms.—It is difficult to enumerate the precise symptomatology of acute ethmoiditis, for the reason that the disease is rarely met with dissociated from other conditions. In general, it may be compared to a particularly severe cold in the head. Absolute occlusion of nares, particularly in the superior portion between the eyes. (The inferior turbinates are sympathetically engorged.) Headache is, of course, constant, taking on a tense character with occasional neuralgic outshoots towards the deeper structures of the eyes; ocular symptoms are prominent as tender-

^{518†.} Schilperoort: Purulent Ethmoiditis in Scarlatina: Acta Oto-Laryngologica Vol. 1, p. 612, 1919.

ness of the bulb, pain on rotating, epiphora, orbital neuralgia on reading or otherwise concentrating the gaze. Anosmia is marked as long as the nasal obstruction exists. The general disturbances are analogous to those occurring during the course of a severe coryza.

Diagnosis and Prognosis.—The diagnosis of these acute forms of ethmoiditis must be largely conjectural, for the reason that any satisfactory rhinoscopic examination owing to the enormous swelling is out of the question. Adrenalin and cocaine do not act well in these affections; therefore, our means of ascertaining the precise conditions are greatly limited. As a matter of fact, the differential diagnosis between an acute ethmoidal disturbance and an acute cold in the head is an impossibility, as the two conditions are to all intents and purposes inseparable. For practical purposes we might say that the condition is one of acute ethmoiditis when the cold in the general nasal cavity has abated, while the ethmoid appears yet to continue unduly inflamed.

The prognosis is precisely the same as that of an acute coryza. One point, however, must be emphasized. Each attack predisposes toward another, leaving the disintegration of the mucosa more and more marked, until a condition of chronicity develops, together with a marked tendency toward catching cold; therefore, it is wise during the interim between attacks to make a comprehensive examination of this region with the view of ascertaining and suppressing the cause of the discomfort.

Treatment.—Acute catarrhal inflammation: The indications for the treatment of this affection are similar to those of acute catarrh, a frontal or maxillary sinusitis, except in this instance we have to combat inflammation in the interstices of numerous cells instead of one continuous cavity. For this purpose we observe the following rules:

- (1) The patient should be ordered to bed.
- (2) The blood should be depleted from the head by opening the bowels with 1/10 calomel and soda every hour until free purgation is established.
- (3) This may be assisted with a Dover's powder, followed by a hot mustard foot-bath.
- (4) Ice-bags should be applied to the head, covering the eyes and bridge of the nose.
- (5) Inhalations of vapor arising from hot water with tr. benzoin. comp., tablespoonful to quart.

This treatment, if instituted early and energetically carried out, will usually cut short the attack. Local treatment, such as applications of adrenalin, cocaine, etc., are badly tolerated, as the after-effect only supplements the discomfort of the original condition and undoubtedly protracts resolution.

Acute Suppurative Ethmoiditis.—A similar treatment to that outlined above is indicated. As the secretion is usually loosened by the vapor inhalations, operative measures are rarely if ever required. If, however, such a contingency arises, resection of the uncinate process with ablation of the ethmoidal bulla may be demanded (see page 349).

Occasionally a fulminating case may be encountered which resists all intranasal measures and rapidly invades the orbital structures causing ædema, swelling and great pain. Under these circumstances it is wise not to delay further, but perform an external operation at the earliest possible moment, thus permitting free drainage externally. ⁵¹⁸a

3. CHRONIC INFLAMMATION OF THE ETHMOID LABYRINTH.

The ethmoid cells are subject to three different chronic inflammatory processes, two being entirely separate and distinct, and the third a combination of these. They are:

- 1. Chronic catarrhal inflammation (hyperplastic ethmoiditis).
- 2. Chronic suppurative inflammation (empyema).
- 3. Chronic catarrhal inflammation with suppuration.

ÆTIOLOGY.—In contradistinction to empyema, the causative factor for hyperplastic ethmoiditis depends rather upon a protracted and more or less continual disturbance in the nutrition (circulus vitiosus) of the ethmoidal capsule than upon inflammatory changes with bacterial invasion. Mechanical causes would seem to be pre-eminent. Repeated attacks of coryza, each one leaving greater changes in the mucosa, certainly contribute to the ultimate formation of polypoid tissue. Particularly wide nares, allowing the inspired air to act as a distinct irritant, are often found associated with polypoid degeneration of the operculum of the middle turbinate.

It is a well-known fact that once polypoid tissue is formed in the nose, just that much greater tendency the mucosa exhibits to transmit this hyperplasia to neighboring cells; therefore, the longer the process has been standing, the greater in all probability the polypoid infiltration.

Pathology. 519—The continual slight irritation of a certain por-

⁵¹⁸a. Frank: A Case of Fulminating Ethmoiditis with Metastasis. Laryngoscope p. 425, July 1919. 519. Skillern: The Comparative Pathology of Hypertrophic and Suppurative Ethmoiditis. Journ. Am. Med. Assn., Dec. 17, 1910.

tion of the mucosa causes at first hyperæmia with subsequent outflowing of serum into the interstitial spaces of the connective tissue. If the irritation be mild the hypertrophy will tend to spread itself over a broad area, gradually losing its polypoid character in the surrounding tissues. If, however, it be great, the continual collection of serous elements, assisted by the force of gravity, will soon cause the appearance of a true mucous polyp. These changes occur principally upon the anterior end of the middle turbinate, along the uncinate process or in the region of the ethmoidal bulla (floor of ethmoid capsule). When the changes occur in the cells proper, some interference has taken place in the collateral circulation from partial occlusion of their ostia or direct continuation of the process from one cell to another.

To E. Woakes, of London, belongs the distinction of first calling attention to the relation between nasal polyps and ethmoid disease.520 This author considered the polyp as symptom and result of a necrosing condition of the underlying ethmoid bone and attempted to prove his assertion by microscopic observations. He was unfortunately assailed on all sides by his colleagues, so that no further elucidation of the subject was accomplished until Hajek 522 made systematic microscopical examinations of not only the polypoid tissue, but also the place of their attachment to the bone. The findings of this investigator were totally dissimilar to those of Woakes, at least as far as their translation was concerned. Hajek found the polyp took its inception in the external layer (columnar) of the epithelium and worked its way inward, finally attacking the bone. The osseous changes were those of apposition and reabsorption, but not the slightest trace of carious or necrotic process was anywhere to be observed. This proved that the name, necrosing ethmoiditis, as given by Woakes to the pathological process, was decidedly a misnomer, as what Woakes considered necrotic bone, from examination with the sound, was in reality a condition of osteo-porosis. Hajek's findings were later substantiated by Cordes 523 and Uffenorde; 524 hence, polyps and polypoid hypertrophies are due to external causes, and the many changes in the underlying bony structures are the result and not the cause of these pathological conditions.

Microscopic Examination.—The external lining membrane before polypoid changes occur shows considerable round cell and leucocytic infiltration. No metaplasia of the ciliated epithelium into squamous occurs until the tissues assume a marked polypoid character except over the area which has been subjected to irritation. There is marked connective-tissue formation beneath the basement membrane, the meshes of which become dilated and filled with exudate. The mucous glands are primarily hypertrophied, not infrequently showing enormous cystic dilatation of their acini. The

^{520.} Woakes: Necrosing Ethmoiditis. Brit. Med. Journ., April 14, 1885. Lancet, July 18–25, 1885. 521. Pathology of Necrosing Ethmoiditis. Brit. Med. Journ., March 12, 1892, June 10, 1893. Heath, Martin, Watson, Browne, and Taylor: Brit, Med. Journ., Dec. 10, 19, 22, 1892, and Jan. 3, 16, 1893. 522. Hajek: Ueber Die path. Veränd. d. Siebbeinknochen, etc. Arch. f. Lary., Bd. 4, S. 277, 1896. 523. Cordes: Ueber die Hyperplasie, die Polypöse Degeneration der Mittleren Muschel, etc. Arch. f. Lary., Bd. 11, S. 280, 1900. 524. Uffenorde (518), S. 35.

blood-vessels are surrounded by leucocytes and soon begin to atrophy. The periosteum is hypertrophied and shows fibrous degeneration along the bone, numerous bone-cells range themselves, some forming new osseous tissue (osteoblasts), others causing reabsorption (osteoclasts). In well-marked cases the osteoclasts appear to predominate. These pathological changes are transmitted directly through the bone to the periosteum and subjacent tissues.

Symptoms.—In the earlier stages of hyperplastic ethmoiditis a condition resembling chronic coryza predominates. Every exposure to cold, draughts, damp feet, etc., brings on attacks of sneezing, increased watery secretion from the nose, ocular manifestations, etc. When the disease has become outspoken one of the principal symptoms is the headache, which is marked in the region of the nasal base above and below the eyes and often radiating toward the temples. It is not constant, but seems to depend largely upon the state of congestion of the head. Occasionally the pain is so intense as to simulate an idiopathic neuralgia and lead to resection of a nerve. Unlike pain from the sinuses, it is not so markedly affected by indulgence in tobacco or alcohol or by stooping or sudden jarring. A marked feeling of fulness is present in the upper portion of the nose, and not infrequently the patient complains of intra-ocular pressure.

Secretion: The exudate may, on account of its abundance, be one of the most prominent and annoying symptoms. It is of thin watery consistency, straw colored, leaving no perceptible stain upon the handkerchief. During attacks of acute coryza it often assumes a purulent consistency, but after the disappearance of the cold resumes its former appearance.

Olfactory Function: Disturbances in the sense of smell are common on account of the occlusion of the olfactory space by the encroachment of polypoid tissue. Anosmia is naturally most frequently met with, although occasionally a subjective unpleasant musty odor is now and then perceived by the patient. This is undoubtedly due to stagnation of the secretion in some of the interstices behind the polypoid swellings, with invasion of saprophytic micro-organisms. An unpleasant taste in the mouth is often present in the morning, due to stagnation and fermentation of the secretion, which has collected in the choane during the night.

Pharyngeal and Bronchial Symptoms: Certain disturbances met with in the pharynx are often associated with this disease. Granular hyperplastic pharyngitis, particularly behind the posterior tonsillar pillars, is common. Hypertrophy of the tonsils, as well as Eustachian catarrh, may be classed as concomitant affections.

By far the most common bronchial affection occurring with hyperplastic ethmoiditis is asthma, an association which has long been recognized by laryngologists. How far this may have a bearing upon the ethmoidal disease is well shown by the numerous cures reported after removal of the diseased ethmoidal structures. The precise relation between nasal polyps and asthma has, as far as I am able to learn, not been clearly explained. Bronchitis in various degrees also accompanies this disease, and in Uffenorde's statistics occurs in about 30 per cent. of all cases.

Orbital Symptoms: In contradistinction to sinus empyema the eye symptoms connected with the hyperplastic form of ethmoiditis are usually of mechanical origin. In the former the reabsorption of pus plays a prominent rôle, while in the latter the pressure exerted by the new tissue formation, together with the consequent disturbances in circulation, are the exciting cause.

The subjective symptoms consist of scotoma, neuralgic pains in the bulb, ciliary neuralgia and photophobia. In severe cases vasomotor disturbances, such as hyperæmia of conjunctiva and ædema of eyelids and periorbital tissues, may occur. The appearance of these reflex neuroses is but to be expected, when one recalls that the orbital and nasal cavities are supplied by the same sensory nerves.

Diagnosis.—When the general symptoms point to ethmoidal disease our first thought would be to examine the middle turbinate and as much of the capsule as possible. For this purpose a long Killian speculum is necessary. The blades should be introduced between the uncinate process and middle turbinate, and forced apart, thereby giving us a good view of the bulla and surrounding tissues. A sound must now be employed to ascertain the condition of the mucosa. Frequently the base of the bulla will be lined with pearl-like polyp buds, which assume considerable size after the turbinate has been infracted. It is impossible to estimate the degree of polypoid changes that have taken place within the capsule until the cells are laid bare. Posterior rhinoscopy is now

⁵²⁵a. Brown: Asthma Associated with Ethmoidal Disease. Ann. Otol. Rhin. and Laryng., p. 397, 1917.

applied to determine the condition of the cells of the superior nasal passage. The maxillary sinus should be punctured to exclude empyema of that cavity. If no signs of purulent secretion or crusts be present, yet polypoid degeneration of the ethmoid mucosa apparent, we can safely make a diagnosis of chronic hyperplastic ethmoiditis.

TREATMENT.—No conservative treatment will suffice after the development of this disease. A certain amount of tissue must be removed, according to the extent of the inflammation. Two forms of the disease are recognized: 1. Large polyp formations, few in number, with circumscribed areas of inflammation. 2. General

polypoid inflammation of more or less of the entire ethmoid capsule.

1. Let us suppose we have a patient with several large polyps hanging from beneath the middle turbinate and have satisfied ourselves that no purulent process is present. Naturally our first thought is to remove the polyps. To introduce a snare and remove them without further investigation is bad surgery, for in this way the subsequent hemorrhage will make it impossible to learn their exact source or to ascertain the extent of the polypoid degeneration. should endeavor to follow up the polyps to their attachment by examining the ethmoidal capsule after refraction of the middle turbinate. If

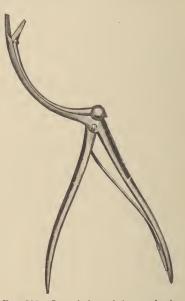

Fig. 200.—Lange's frontal sinus and ethmoid punch.

the polyps be so large or numerous that this is impossible, it is almost certain that the greater portion of the ethmoid is diseased; however, in any case an attempt should be made to learn their origin. Suppose it has been found that they spring from the region of the uncinate process and bulla. We can choose between two lines of operating: (1) simple ablation of the polyps; (2) ablation of polyps and removal of all polypoid tissue.

(1) Simple Ablation of Actual Polyps: The parts must be thoroughly cocainized and made bloodless with the cocaineadrenalin solution. The loop of the snare should be made to encircle the polyp, and the end of the tube carried up around the base as high as possible by working the wire with a wabbling motion, gradually constricting the loop until firm resistance is encountered. The wire is now slowly tightened until it is felt that any further constriction will cut through the neck of the polyp. After making certain that it has firm hold on the tissue, the entire instrument is suddenly jerked out of the nose. This procedure causes no particular pain, and at the same time, instead of merely severing the polyp from its attachment, leaving a portion of the neck behind, it often removes a considerable part of its bony attachment, thereby obtaining tissue which, if left behind, would serve as a means for the recurrence of the hyperplasia. This manœuvre is repeated until all the visible polyps have been removed.

(2) Ablation of Polyps with the Removal of all Polypoid Tissue: The secret of the successful performance of this operation depends upon the thoroughness of the ischæmia produced; therefore, in addition to the cocainization, pure adrenalin chloride should be sprayed up into the ethmoid region after the parts have been cocainized. Twenty minutes should elapse from the time of the first application of adrenalin to the inception of the operation. The polyps are removed with the snare as before by ablation. If any bleeding occur, it can be controlled by the application of cotton pledgets saturated with pure adrenalin chloride. The double Grünwald forceps, which seize but do not bite, are now used, and, always working beneath the middle turbinate, the osseous tissue forming the base of the polyps is removed piecemeal until healthy tissue is reached. This is easily recognized by the whitish, tense, thin membrane which lines the normal ethmoid cells. Several cells may be resected as described on page 350. In this manner, by slow and careful work, incipient hyperplastic ethmoiditis is often effectually combated with preservation of the middle turbinate.

If it is found necessary to remove a portion of the middle turbinate in order to expose the floor of the ethmoid capsule, the following method will be found of peculiar advantage.

SLUDER'S METHOD. 525b

(1) A knife similar to Hajek's is introduced between the middle turbinate and the septum "on the flat," then turned so that the point engages in the anterior end of the superior nasal passage. (Fig. 200a.)

⁵²⁵b. Sluder: A Method for the Removal of the Whole or a Part of the Middle Turbinate. Journ. Am. Med. Assn., June 29, 1907.

- (2) The knife is drawn forward with a slight upward pressure until it has completely severed the anterior attachment of the middle turbinate above.
- (3) The wire loop of a nasal snare is now passed over the detached portion and as much of the turbinate removed as desired. (Fig. 200b.)
- 2. General Polypoid Inflammation of the Ethmoid Capsule.— This form of the disease is merely an advanced stage for the former, although it often occurs without the primary formation of polyps of any considerable size. During the advanced stadium the polyps may be so numerous as not only to occlude the nares but to cause a widening of the nasal arch.

A case of this character has been reported in which the polypoid mass was removed intact and measured four inches long, one and one-half inches wide anteriorly and posteriorly and one inch in thickness. 525c

The only effective treatment available for this condition is complished by the method described on page 349 but is better accomplished by the method recently advocated by Ballenger. ⁵²⁶ by the method recently advocated by Ballenger. ⁵²⁶

Ballenger's Method: The rationale of this procedure is to exenterate the ethmoid labyrinth *in toto* with the least possible number of incisions and in the shortest possible time. The author does it as follows:

- (1) Cocainization and adrenalization as before.
- (2) A Ballenger knife is introduced beneath the bulla to the posterior attachment of the middle turbinate and pulled forward, cutting along the lamina papyracea and as far up as possible. This incision is repeated until the capsule is free from the orbital plate. Care must be taken not to injure this plate at the anterior end of the incision near the inner angle of the eye.
- (3) The angular knife (Fig. 201) is now introduced until the short blade rests against the anterior wall of the sphenoid, the long blade occupying the cut previously made. The handle is now depressed and the short blade forced through the ethmoid cells slightly below their attachment to the frontal bone.

On performing these cuts the knife must be brought forward with a wabbling motion, thereby fracturing the thin plates of the ethmoid cells in its progress forward.

The knife is drawn completely forward until it emerges from the nose, leaving the severed portion of the capsule lying free in the nares. (Fig. 202.)

⁵²⁵c. Orton: An Unusually Large Polypus of the Ethmoid. Laryngoscope, p 684., 1917.526. Ballenger: Diseases of Nose, Throat and Ear, p. 233, 1909.

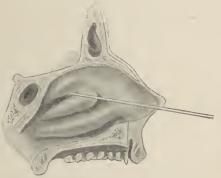

Fig. 200a.—Sluder's method—Knife incision.

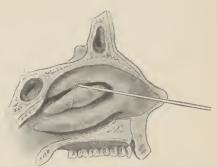

Fig. 200b.—Sluder's method—Removal of turbinate with snare.

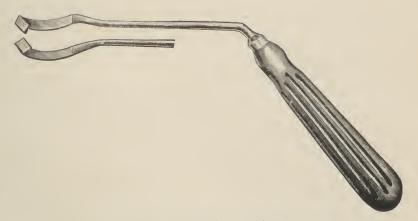

Fig. 201.—Ballenger's ethmoid knives.



(4) Remove fragment with stout pair of forceps. In this manner polyps, hypertrophied tissue, et al., are removed in one piece, the capsule being entirely ablated. Bleeding is rather smart for



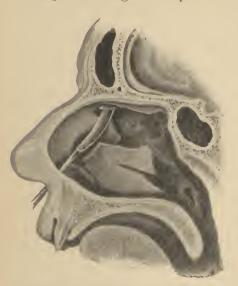

Fig. 202.—Exenterating ethmoid capsule en masse with the Ballenger right-angle knife. The ethmoid capsule with the middle and superior turbinate has been severed from its attachment and has dropped on to the floor of the nose.

a few moments, but ceases shortly of its own accord. The attending pain is not great and the entire operation requires but a few moments.

When this method was introduced, considerable opposition was encountered from all sides, many rhinologists considering it entirely unjustifiable. The free to admit that I also shared in this opinion, but after the many excellent results obtained without even an untoward symptom the operation has now become a routine practice with me. It should not be particularly painful to the patient, and any tendency toward dryness in the nose after healing seems to be successfully prevented by compensatory swelling of the inferior turbinate.

After-treatment consists merely in keeping the parts free from crusts and débris, which

can be accomplished by daily irrigation with warm sterile normal salt solution, followed by insufflation of bismuth-formic-iodide powder. Tampons of any sort to control hemorrhage are usually superfluous, and only add to the discomfort of the patient.

4. CHRONIC SUPPURATIVE INFLAMMATION. (EMPYEMA.)

Suppurative processes in the ethmoid cells may occur in two forms: (1) open or manifest empyema; (2) closed-in or latent empyema. In the first instance the purulent secretion forming in the cells escapes through the ostia and appears in the nose, while in the latent variety some occlusion prevents the pus from escaping, so that it gradually is secreted under pressure until it bursts or is evacuated by artificial means.

ÆTIOLOGY.—Suppuration in the ethmoid cells usually is but an accompaniment of empyema in one of the larger cavities; however, it may occur as a separate process. Acute infectious diseases

^{527.} Ballenger: The Exenteration of the Middle Turbinate Body and Ethmoid Cells en masse. Trans. Am. Lary., Rhin. and Otol. Soc., p. 497, 1909.

seem to exert a peculiar influence toward ethmoidal suppuration, in all probability by lowering the vitality of the lining mucosa.

When one considers that at least half of the respiratory mucosa belongs to the ethmoid capsule it is rather a wonder why cases of suppuration in these cells are not more frequently encountered.

Another atiological factor of no little importance is the forcible blowing of the nose during a coryza, thus forcing pus and inflammation into cells that would otherwise remain normal. (Roe.)

Suppuration in the ethmoid cells not infrequently follows packing the nose after an intranasal operation. Cauterization with the actual cautery after the removal of polyps often causes purulent infection, as the direct result of the intense inflammatory reaction.

As the maxillary antrum or the frontal sinus or both are often coaffected, it is frequently a question which has been the primary seat of the disease. Luc believes the ethmoidal cells are always secondarily affected either from the frontal or maxillary sinus.

It is also possible for infection of the ethmoid cells to occur through the lamina papyracea following orbital abscess of idiopathic origin. If we revert a moment to the anatomy and consider the delicacy of the orbital plate separating the ethmoid cells from the orbital structures, it is small wonder that such an infection readily occurs.

Pathology.—Chronic suppuration in the ethmoid cells is invariably due to bacterial infection. The changes in the mucosa are similar to those in empyema of the large sinuses, being thickening with a marked formation of fibrous tissue. There is a marked tendency toward occlusion of the ostia through swelling of the mucosa, particularly in the smaller cells—a condition due to the especial tenderness and looseness of the ethmoid mucosa. Round-cell infiltration is prominent; gradual proliferation of the epithelium occurs, which in severe cases is often absent in spots, being replaced by granulation tissue.

HYPERPLASTIC TYPE.

Metaplasia of ciliated epithelium into squamous only where parts have come into contact with other structures.

Meshes of subepithelial connective tissue dilated.

Round cell infiltration scanty. Glands hypertrophied primarily.

Reabsorption changes in bone predominate.

SUPPURATIVE TYPE.

metaplasia where secretion comes into contact with mucosa.

Subepithelial connective tissue shows fibrous formation.

Round cell infiltration well marked. Glands primarily atrophied.

Apposition of bone predominates.

Symptoms.—It is impossible to enumerate a given set of symptoms that will apply equally well to all cases of suppurative ethmoiditis, as, perhaps, no one affection will exhibit such a variegated clinical picture. It not only depends upon the virulence of the infection and the extent of the process, but upon the disposition of the individual as well. The suppuration usually shows a marked tendency to run its course without causing a great deal of subjective discomfort, and, as Hajek well says, the patient often comes to us complaining rather of pharyngeal or laryngeal disturbances than of trouble located in the nose. Another point to be remembered is that ethmoidal suppuration is usually combined with frontal or maxillary sinus empyema, and in such cases it is difficult to differentiate the symptoms caused by these from those of ethmoidal derivation.

The headache present in these cases shows a marked difference from that caused by the hyperplastic variety unless associated with polyposis. In the uncomplicated form, where free drainage exists, there is often no history of headache whatsoever, while in the closed-in variety, where stagnation has occurred, the head pains are sometimes unendurable. During an acute exacerbation of a chronic ethmoidal suppuration the headache is often diffuse. The typical region for the localization of the pain in ethmoidal disease appears to be over the root of the nose and directly on the vertex, occasionally radiating downward into the mastoid processes. Deep-seated pain in the eyes or tension on the bulb is not present unless stagnation and pressure occur.

Secretion.—The exudate in contradistinction to that emanating from hyperplastic ethmoiditis is distinctly purulent, invariably exhibiting the greatest tendency toward drying and forming crusts not only in the nares, but in the pharynx and even the larynx. The quantity secreted depends, as before, upon the extent and degree of the inflammation; sometimes in the same case it may continue profuse for days, then suddenly reduce itself to a minimum, only to break forth violently at the first acute exacerbation. Pus cells, however, may always be discerned with the microscope—a condition which is not often present in the exudate from the hyperplastic form.

Olfactory Disturbances.—Anosmia is frequent, being due to two conditions: 1. Swelling of the middle turbinate, thus occluding the olfactory fissure. 2. Anatomical changes due to degeneration of the terminal olfactory filaments from the constant bathing in purulent secretion, and cacosmia is the rule rather than the exception, and differs from the sourish or musty smell observed associated with hyperplasias, in that the odor is distinctly fetid. This is undoubtedly caused by putrefactive changes in the various foci of pus, which have become isolated in the numerous interstices of the ethmoid capsular wall. No secretion is observed in the closed type.

The pharynx is hypersensitive, due to the constant rasping and hawking, particularly in the morning, in order to clear the throat of the crusts and particles of dried secretion which have formed during the night. Nausea and vomiting can easily ensue from this cause, giving the appearance of a gastric affection.

Rhinoscopic Examination.—It will be apparent that secretion is present by the signs of crust formation, particularly around the external nares. The middle turbinate is hypertrophic, and traces of pus are visible between it and the lateral nasal wall. If this turbinal be infracted a quantity of secretion often wells out from the middle nasal passage, and if the uncinate process appears swollen it is almost pathognomonic of the disease.

Polyps in the recent cases are not present, and, when due to the irritation from the constant bathing with the purulent secretion, are large and spring from those portions of the ethmoid which are low down and prominent (uncinate process, bulla and middle turbinate). In hyperplastic ethmoiditis without suppuration they are small and numerous, and occupy the various ethmoidal cells. The inferior turbinate is often distinctly atrophic.

Pharyngitis sicca is always present in advanced cases, being due to the evaporation and irritation of the secretion which continually finds its way into the pharynx during sleeping hours. Laryngeal affections, as with the true sinuses, may also occur as a result of the irritation from the down flowing secretion. Chronic dyspepsia has also been reported as a sequel of this condition.

Orbital symptoms are uncommon with suppurating ethmoiditis when the drainage is not interfered with. In long-standing cases symptoms of auto-intoxication from reabsorption of toxins or transmission through the venous system may occur, but as yet such cases have not come under my observation.

Diagnosis.—The diagnosis of free purulent suppuration in the anterior ethmoid cells is not usually a matter of great difficulty, provided the proper examinations are made. The first examina-

tion may not suffice to attain this object, but repeated endeavors will surely bring to light the source of the secretion. Every attention must be paid to the lesser symptoms, such as crusts in the middle nasal passage, unnatural hypertrophies in the region of the uncinate process, etc. Let us, however, take up the diagnosis in a systematic manner. Suppose on examination we discovered an enlarged middle turbinate and traces of pus in the middle nasal passage, both symptoms of disease of any or all of the anterior sinuses. Our first thought is to insert the long-bladed Killian speculum and obtain a view of the middle nasal passage and contained structures. On the application of this instrument more pus is seen to issue from the depths of this fossa. We now thoroughly wash out the nose with the saline solution so as to cleanse the cavity from all free pus, crusts and detritus, and observe carefully whether the secretion immediately reappears. This symptom being positive, we make the customary puncture of the antrum beneath the inferior turbinate with a negative result. Turning next to the frontal sinus, we sound and catheterize this cavity, ultimately washing it out with our salt solution. If no pus appears in the returning fluid a tentative diagnosis of ethmoidal suppuration can be made. It is necessary, however, to go still further and ascertain the exact source of the secretion. Resection of a portion of the middle turbinate will probably be demanded not only for diagnostic purposes, but to create sufficient drainage as well. After healing of the wound has occurred it may be possible to directly observe the purulent matter exuding from the middle nasal passage. This with the reappearance of crusts in this locality which conceal foci of pus, together with the exclusion of maxillary or frontal disease, will substantiate the diagnosis.

Transillumination.—Although this method of diagnosis has its devotees, ⁵²⁸ ⁵²⁹ we have found it thoroughly unreliable in ethmoidal suppuration. This is probably due to the fact that it is impossible to place the light in such a position as to send the rays through the bulla and surrounding structures. At best the shadows in the normal individual are indefinite, and in disease one is obliged to call on the imagination in order to perceive a definite picture. We have long since abandoned this procedure in examination of the ethmoidal region.

^{528.} Rault (142). 529. Luc: Lecons sur le suppuration de l'oreille, etc., p. 347, 1910.

The X-ray not only acquaints one with the condition of the ethmoid cells, but the exact location of the purulent collection as well. This is particularly exemplified if one has the exposures so taken that they may be used as stereoscopic plates. By this method the ethmoid capsule and cells appear in natural form, although transparent, thereby simplifying the picture to such an extent that it can be read and interpreted by any one familiar with the anatomy of this region.

Abnormal difficulties in the diagnosis, such as the maxillary sinus acting as a reservoir for pus from the ethnoid cells, suppurating orbital cells, have been dis-

cussed under the frontal sinns.

DIFFERENTIAL DIAGNOSIS.

CHRONIC HYPERPLASTIC ETHMOIDITIS.

Often bilateral. Secretion clear and watery.

Never crust formation.

Headache most prominent symptom.

Ophthalmic manifestations due to pressure of hypertrophic nucous membrane on vessels.

Gastric disturbances absent.

Neurasthenic symptoms predominate.

CHRONIC PURULENT ETHMOIDITIS.
Usually unilateral. Secretion purulent.

Always crust formation.

Headache often light or absent.

Ophthalmic manifestations due to infec-

tion from purulent secretion.

Gastric disturbances frequent.

Neurasthenic symptoms not marked if
flow of secretion be free.

CLOSED-IN OR LATENT EMPYEMA.

This affection is caused by the primary infection of a cell, whose ostium during the course of the disease has by swelling of its own mucosa or the coaptation of a neighboring structure become closed, the suppuration within the cell continuing.

Under these circumstances one of four things must occur:

1. The inflammation subsides with subsequent absorption of the secretion.

2. The secretion continues up to a certain stage, then remains dormant.

3. The inflammatory products continue to be secreted with dilatation and ultimate rupture of the cell.

4. The formation of a mucocele.

- 1. Resolution with absorption of inflammatory secretion: This can occur only in the presence of germs which by successive growth gradually lose their virulence. The frequency with which this occurs is a matter of surmise, as after a length of time it would be impossible to ascertain on the autopsy table whether any pathological changes had taken place in a given cell which had thus undergone resolution.
- 2. Secretion forming and then becoming latent: This form of purulent ethnoiditis results from repeated attacks which finally produce a semi-permanent closure of the ostium. The inflammation does not appear severe enough to cause dilatation of necroses of the walls, neither is it absorbed, but remains in a

dormant state. A certain amount of drainage occurs, for at long intervals the affected cells empty themselves into the nose. Usually but few cells are affected, the most frequent being those of the bulla. The diagnosis of this variety, particularly from an empyema of the frontal sinus, is very difficult, and only by repeated examinations with the free use of the sound is one able to determine definitely the source of the secretion.

- 3. Empyema with dilatation (pyocele): This is but an advanced form of the latent variety in which the closure is absolute, the dilatation resulting from the pressure of the continued secretion of the purulent products. The disease often is confined to one cell, which, in dilating, encroaches upon the walls of the neighboring cells, absorbing them in its progress until a considerable portion of the ethmoid capsule is hollowed out into one large cavity. Four seats of predilection occur: (1) the free end of the middle turbinate; (2) the middle turbinate in its entirety; (3) the bulla ethmoidalis; (4) the posterior ethmoid cells situated beneath the superior turbinate.
- (1) A congenital middle turbinate cell must be present for this pathological process to take place. On rhinoscopic examination the middle turbinate appears to balloon downward, occupying much of the middle nasal fossa. (Fig. 203.) When pressed on with the sound it gives one a parchment-like impression. The contents are purulent, sometimes containing cheesy flakes.

It is difficult to determine—unless the case has been followed up—whether dilatation has occurred through the internal pressure of the secretion or whether simple infection has taken place in physiologically enlarged cells in the middle turbinate. It is, however, only of theoretical interest, as the therapy is precisely the same in either instance, *i.e.*, opening at the lowest extremity with complete evacuation of the contents.

On opening this enlargement with the hook and Grünwald forceps it will be noted that the cavity only extends upward as far as the attachment of the turbinate to the body of the ethmoid capsule. Information as to the true condition which confronts us will be at once obtained by the character of the contents. The lining mucosa of the cavity exhibits the characteristics of any purulently inflamed ethmoid cell.

(2) When the entire middle turbinate is the seat of a pyocele the superimposed ethmoid cells are continuous with that of the turbinate, forming a large cavity which extends from its tip to the frontal wall of the cribriform plate. (Fig. 204.) Rhinoscopic

inspection will only show the enlarged extremity of the turbinate, but on opening with a hook and using a sound the condition will at once become clear.

(3) Purulent dilatation of the ethmoidal bulla. This form consists of a purulent collection in the cells of the bulla which extends to the orbital plate. The bulla projects outward into the middle nasal passage, often reaching the septum, forcing the middle turbinate inward and upward in its progress. (Fig. 205.) Rhinoscopic examination reveals a picture which is often difficult to solve correctly. The dilated bulla occupies the position of a swollen turbinate, the latter structure being often completely hidden from view. A differential diagnosis is for the most part

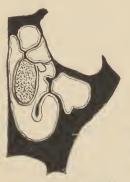

Fig. 203—Cell in middle turbinate filled with pus. Remaining portion of the ethmoid capsule unaffected. (After Hajek.)



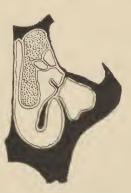

Fig. 204.—Middle turbinate and superior lying cells filled with pus. (After Hajek.)



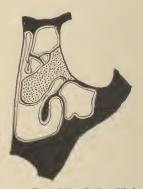

Fig. 205.—Bulla filled with pus. Remaining portion of ethmoid unaffected. (After Hajek.)

impossible until the dilatation has been completely removed, when the turbinate will appear in situ. Confusion of this pathological condition with a normally enlarged ethnoidal bulla will hardly occur, as in the former instance some pathological changes are always present in the affected nares.

It must be remembered, when considering these forms of dilatation, that in no instance are they arbitrarily confined to the boundaries mentioned. In perhaps the majority of cases the process embraces a large portion of the ethmoid labyrinth, regardless of the individual structures. The process of dilatation continues until rupture occurs; therefore, it depends entirely upon the resistance of the walls as to the size and extent of the cavity.

4. Mucocele of ethmoid labyrinth: A mucocele may occur in

either the anterior or posterior cells, although the former variety is by far the most common. It is characterized by a swelling at the superior internal portion of the orbital cavity, which progresses slowly without any symptoms of inflammation. The difference in the situation of the frontal and ethmoidal swelling may be too slight to be of any real differential diagnostic value. The protrusion is rounded, even, and, in the beginning, of bony hardness. The overlying cutaneous tissues show no changes from that of the surrounding skin.

As the swelling progresses (sometimes requiring months and even years) the osseous walls become very thin from reabsorption until at the most prominent part a distinct fluctuation is observed. The permanent ædema of the eyelid assumes greater proportions, and the eyeball becomes very gradually dislocated downward and outward until in very old cases it is forced far out of the socket. Spontaneous rupture can now occur. Within the nose a bulging of the ethmoid capsule toward the septum, with the formation of a smooth, rounded tumor, occurs, which shows decided elasticity when pressed upon by the sound. Pain in the eye is sometimes noted after the swelling has encroached upon the orbital structures, although it assumes more the sensation of a feeling of pressure and tension.

The contents of these cystic structures is usually of a thick, mucoid consistency, variable as to color, quite sterile, and sometimes difficult to remove on account of its cohesive qualities.

As regards sterility micro-organisms have occasionally been found, but upon culture were shown to be devoid of virulency. Microscopical examination shows the contents to be composed of fatty degenerated epithelial cells, detritus, a few red and white blood-cells, and cholesterin crystals.

As with the frontal sinus, it is not necessary that the ostium be occluded in order that a mucocele should form, as the contents are often too thick to escape. This would account for the not infrequent history of occasional discharge into the nose.

The middle turbinate may be the seat of a mucocele. Under such circumstances the symptoms will be similar to those associated with an ordinary cystic enlargement in this locality. An opening at the most dependent portion will give immediate information as to the character of its contents.

The posterior ethmoidal cells have been reported as the seat of a mucocele. When this takes place the swelling occludes the posterior nasal passages and may extend into the choana. This condition, unassociated with a similar affection of the anterior cells, must be one of extreme rarity. The simultaneous occurrence of a mucocele on both sides of the ethmoid has also been observed. 530

MUCOCELE.

Growth extremely slow.

No inflammatory symptoms.

Tenderness absent.

Firmness on palpation.

Mild orbital complications.

Puncture shows mucoid substance.

Secretion sterile.

PYOCELE.

Growth rapid.
Inflammatory symptoms predominate
Tenderness marked.
Fluctuation.
Severe orbital complications.
Puncture shows pus.
Secretion infected.

When infection of a mucocele occurs a pyocele results.

5. CHRONIC HYPERPLASTIC INFLAMMATION WITH SUPPURATION.

This classification has found considerable opposition, ^{531–532} most observers contending that the suppuration precedes, and does not follow, the polypoid hypertrophies.

It has been an old and accepted view that the constant drainage of a purulent secretion over a given area of nasal mucosa will sooner or later give rise to polyposis; therefore, these hyperplastic structures are the result of secondary irritation due to the outflow of secretion. This statement was accepted in its literal sense, no modification being observed, and, indeed, some authorities even considered the mere presence of polyps in the nose as pathognomonic of sinus suppuration. While occasional dissent was made, 533 it was not until Uffenorde put himself on record by stating that the suppuration was more often secondary to the polyposis, 534 and endeavored to prove the same, that interest was given to this thought. He reasoned as follows: From repeated attacks of simple catarrh, numerous polyps made their appearance from the ethmoid region until a greater portion of the nasal chamber was occluded. Ventilation, as well as the possibility of cleansing by blowing, was so seriously interfered with that the continually-forming secretion became stagnated between the polyps. Putrefaction followed and infection resulted, particularly during an attack of acute coryza. As the ostia of the sinuses are more

^{530.} Flath: Ein Fall von doppelseitiger Mucocele. Dissertation Giessen, 1902. 531. Ballenger: Discussion to Various Infections of Ethmoid. Trans. Am. Acad. Ophthal. and Oto-laryngology, p. 126, 1909. 532. Casselberry, Freer, Ballenger: Pathology of Ethmoiditis, Sec. on Lary. Am. Med. Assn., p. 200, 1910. 533. Sieur and Jacobs: Les Fosses Nasales et leurs Sinus, p. 268, 1901 (note). 534. Uffenorde (518), S. 64.

or less occluded, the infection spreads along their mucosa and results in its permanent involvement. This theory took its inception form the reports of Alexander⁵³⁵ and Skrodski,⁵³⁶ who found, on the section table, absolutely no relation between the occurrence of polypi and the existence of sinus empyema.

Our views on this subject have already been advanced (see Relation of Polyps to Empyema), so that no further comment is necessary. It might, however, be added that we do not accept Uffenorde's views in their entirety, but believe nasal polyps, under certain circumstances, result entirely from irritation of the purulent secretion exuded from diseased sinuses.

Sluder^{536a} seems to consider that the purulent infection preceds the hyperplasia for he says "as the inflammatory process continues the secretion loses all purulent character and the hyperplasia begins." If this is true I have frequently overlooked the purulent stage as in most of my cases this has been absent.

Complications.—External Rupture with Fistula Formation.— This seems to be the most frequent form of any complication resulting from purulent sinus affections. This is not at all unnatural when we consider the anatomical configuration of these parts in which the orbital structures are separated from the ethmoid labyrinth by only the thinnest possible plate of bone (lamina papyracea) which frequently shows defects throughout its entire formation.

The point of predilection for perforation to occur is in the region of the ethmo-lachrymal suture. In a large number of instances the lachrymal bone is the seat of numerous pin-point perforations, or if the process has well advanced, an entire melting down of this thin bony structure is observed.

The frequency of abscess and fistula formation, and infrequency of severe orbital affections, is in a very large measure due to the orbital periosteum of the lamina papyracea. The infection penetrates this bony plate and reaches the orbital periosteum. Here considerable resistance is encountered, which may result merely in a slight plastic form of periostitis, or, if the infection

^{535.} Alexander (111). 536. Skrodski: Zur Aetiology der Nebenhöhlenempyem. Intern. Zentralblatt für Laryng., S. 332, 1897. 536a. Sluder: Headache and Eye Disorders of Nasal Origin, p. 137, 1919. 536b. Myers (Quoted by). Blindness as a Symptom of Obscure Ethmoid Disease. Journ. Ophth. Otol. and Laryng., p. 127, April, 1921.

is persistent, the new-forming purulent secretion, not being able to penetrate the periosteum, will burrow beneath in the line of least resistance, finally emerging at the superior internal angle of the eye.

Ocular disturbance of vision from infections of the posterior cells occupies almost as prominent a position as that resulting from sphenoid involvement. It was formerly believed that in order to cause serious interference with the visionary functions, a purulent collection or collections within the ethmoid cells preferably closed in and under pressure was necessary, therefore after a thorough examination if no sign of this was present the ethmoid cells were ruled out as a possible causative factor of the occular condition. Since the advent of the recognition of hyperplastic ethmoiditis, these older theories have been discarded for it has been definitely proven that this hyperplasia of the mucosa can be a forerunner of all sorts of disturbances of vision from a transitory shadow to complete and permanent blindness. The importance of this relationship can be judged when authorities 535a state that these posterior cells are found to be the foci of infection in at least 40 per cent, of all cases of obscure blindness. The onset of the occular disturbance may be so insidious as to be lightly regarded by the patient as a slight cloudiness of vision and remain neglected until permanent pathological changes have resulted in the optic nerve. Experience shows more and more the longer the condition remains undisturbed, the less liklihood of improvement in vision after operation. In other words, the more the choking of the optic disc, the less the return of vision. (See p. 401 Retro-bulbar neuritis).

Orbital: Acute and Chronic Rupture into the Bulbar Cavity.—Acute: Acute rupture into the orbit is characterized by sudden outward dislocation of bulb, swelling and infiltration of eyelids, intense pain in the eye which radiates over that side of the forehead, high fever, and general prostration. Fluctuation may be felt above the inner canthus if the purulent mass be forward.

The following case, seen in consulation with Dr. John A. Brophy, well illustrates this condition:

Henry A., 16 years old. History of previous nasal occlusion. Awoke on the morning of August 13, 1911, with right eye enormously swollen, exophthalmos, lids tightly closed with total blindness on affected side. Pulsating pain in parietal

and temporal regions on right. No pain in eye. Total occlusion of right nares. Temperature 102°. On August 17, operation. Usual curved incision. On exposing lachrymal bone it was found to be so necrosed that the tip of the little finger was easily passed through into the anterior ethmoidal labyrinth. The entire ethmoid capsule was found to be polypoid, degenerated and bathed in pus and was therefore completely exenterated. Sphenoid sinus empty. Wound partially closed, drainage into nose and externally. Following day, temperature 100°. Pulse 100. Entirely free from pain, but no change in appearance of eye (Fig. 206). August 19, exophthalmos much reduced. Patient begins to distinguish light. August 30, patient discharged from hospital.

Unless prompt measures are taken to evacuate the pus, it will quickly find its way backward along the sheath of the optic nerve and penetrate into the eranium, causing lethal intracranial complications.

Chronic: Chronic rupture occurs in a totally different manner from the acute, having none of the stormy symptoms found in the former. It usually begins gradually, becomes larger without pain or any inflammatory symptoms. The eyeball is, little by little, dislocated in the usual direction. Chronic ædema of the lids make its appearance early in the process. Rupture may occur without symptoms, or, if an acute exacerbation has set in,



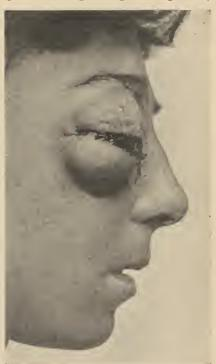

Fig. 206.—Marked exophthalmos due to rupture of an ethmoidal empyema through the lamina papyracea into the orbit.

with all the appearance of an acute process.

Orbital abscess formation can occur without any perforation of the lamina papyracea through the ethmoidal veins. In such case there are two distinct foci of purulent material—one in the ethmoid cells, the other in the orbital tissues. It is often difficult to differentiate these conditions; however, two manipulations may be tried, which, if successful, will clear the diagnosis. By pressing on the swelling or by allowing the patient to hold the nostril and forcibly blow, as in the Valsalva method, pus may be made to exude into the nasal cavity. In the later instance the swelling will become larger, but returns to its original size as soon

as the pressure is relieved. If the abscess has already ruptured, blood mixed with pus will be forced out.

Inflammation of the Lachrymal Duct.—This affection is not rarely associated with purulent conditions in the anterior ethmoid cells, largely due to the arrangement of the circulation. The lachrymal sac is surrounded by a network of arteries, a number of which pierce the lachrymal bone, penetrating into the infundibular cells and those of the uncinate process. The returning veins can carry infection from the cells to the lachrymal sac, thus setting up inflammation.⁵³⁷

Functional disturbances are largely due to the hyperæmia and pressure from circulatory disturbances. As most of the ethmoidal veins empty into the ophthalmic, engorgement of these vessels causes a damming back of blood into the veins of the orbit, and particularly in the ciliary network, producing an exaggerated tension in the interior of the eye, which in turn causes disturbances in the circulation of the retina and a beneficial influence upon the nervous tissues.⁵³⁸

Cerebral: Intracranial Complications.—These usually occur through the cribiform plate, either by direct extension or through the ethmoidal veins, which richly anastomose with those of the dura in this region. In the latter instance the bone may be absolutely intact.

Meningitis: 539 Phlebitis of cavernous sinus and brain abscess appear to be the most common forms of intracranial infection following purulent ethmoiditis. The infection seems, for the most part, to have penetrated the lamina cribrosa either through the natural channels or by caries and necrosis. In contradistinction to the frontal sinus, these meningeal complications occur more frequently with the acute than the chronic ethmoiditis.

Cavernous sinus thrombosis results from the direct infection of the ethmoidal veins which empty into the ophthalmic and thence into the cavernous sinus.

Prognosis.—Chronic purulent ethmoiditis always requires a certain degree of operative interference before a cure can be obtained. If the pus is limited to a few isolated cells, and these are freely opened, a speedy cure will always result. If the entire

^{537.} Antonelli: Sinusite ethmoido-frontale suite de cellulite orbitaire provoquee par une dacryocystide. Soc. d'ophthalmol. de Paris, Feb. 6, 1900. 538. Ziem: Apropos des Rapports des maladies du nez avec les maladies des yeux. Ann. des mal. de l'oreille, etc. p. 491, 1892. 539. Krauss: Two Cases of Acute Suppurative Ethmoiditis in Children, Resulting in Death. N. Y. Med. Journ., vol. 89, p. 839, 1909.

labyrinth is suppurating, we face a totally different proposition, as one or two cells are almost sure to escape any intranasal intervention. The presence of necrotic tissue very materially adds to the length of time required for complete resolution, and if extensive necrosis has occurred, subsequent healing may be indefinitely posponed, particularly if the process has invaded the cells of the fovea ethmoidalis.

Certain authors lay stress upon the species of infecting microorganism being in direct relation to the ultimate prognosis;⁵⁴⁰ thus, a pure staphylococcic infection may be considered good; streptococcic, pneumococcic, and that resulting from the bacillus of Friedlaender are unfavorable. An infection due to the pneumococcus exhibits a decided predisposition towards meningeal infection (some form of meningitis).

After all has been said, the entire prognosis hangs upon the question of free drainage. If this has been installed it is good; otherwise it is bad in direct proportion to the number of foci of suppuration which have been left undisturbed by the operation.

Conservative Treatment.—Presupposed that the frontal and maxillary sinuses have been excluded and that the ethmoid is purulently affected, the indications are to remove crusts and purulent secretion and at the same time place the nose in such a condition as to cause free drainage from the ostia of the affected cells.

In ordinary cases, where no retention symptoms are present, this may be attempted by systematic lavage after the middle turbinate has been refracted or partially removed as indicated. Any alkaline non-irritating liquid may be used. The patient should be instructed to syringe the nares morning and evening, care being taken not to forcibly blow the nose immediately afterwards on account of the danger of driving the fluid into the middle ear.

If the case is not so cronic that ordinary drainage will suffice to bring about resolution, this form of treatment under regular rhinoscopic supervision will often bring about a complete cure. Should polyps and polypoid hypertrophies be present before instituting any form of treatment, either at the office or at home, it will be necessary to completely remove these hyperplasias, for the rationale of this treatment depends absolutely upon the installation and continuance of free drainage.

The length of time this treatment should be continued depends upon many contingencies. If all subjective symptoms are allevi-

^{540.} Sobernheim: Bakt. Untersuchung z. Prognos. u. Behandlungswahl, etc. Arch. f. Laryng., Bd. 23, S. 159, 1910.

ated, only the annoyance from the discharge remaining, the choice of an operation or of continuing along the same lines lies entirely with the patient. If on the other hand, the disease recurs with increasing severity with each fresh attack of coryza, the indications are as with the vermiform appendix, to remove the diseased structure.

Treatment by Vaccination.—In old and persistent cases this method has been found of service, particularly when the cells are inoperable from an in intranasal standpoint. A culture is made from the discharge. After isolating the infecting germs a vaccine is made from sub-cultures of them. This is given hypodermatically in increasing doses until a positive reaction occurs. A prompt subsidence of the secretion will follow in those cases which respond favorably to this form of treatment.

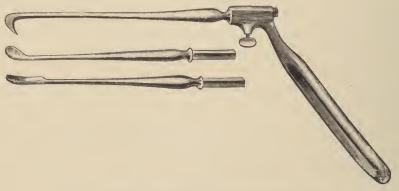

Fig. 207.—Hajek's instruments for removing the ethmoid cells.

Intranasal Method.—This procedure may be termed the semiradical method through the nose, as it consists in removing intranasally all cells which show signs of suppuration. It is indicated in all cases of uncomplicated suppurating ethmoditis which require an operation.

Method: (1) Cocainize with cocaine adrenalin as before.

- (2) Remove all polyps.
- (3) Remove anterior extremity of middle turbinate high up.

It is important to control all hemorrhage before proceeding further, as an unobstructed view of the base of the ethmoid capsule is absolutely necessary, else it would be impossible to judge the extent of the suppuration. To accomplish this cotton mops saturated with adrenalin chloride and held firmly against the bleeding structures will generally in a few moments control the oozing. The naris on that side should be washed out.

(4) The bulla is opened with Hajek's hook (Fig. 207) by inserting the point at the posterior portion and drawing sharply forward. (Fig. 208.)

This is easily accomplished, as the diseased bone gives way quite easily before the hook. By this manipulation the lowest cell of the ethnoid is opened so that drainage is at least insured at that particular locality. Little bleeding occurs at this point.

(5) Enlarge opening by biting away walls of the cells together with the mucosa by means of the Grünwald forceps until all diseased structure has been removed. (Fig. 208a.)

The operation may end at this point, or, if necessary, may be carried further by resecting the uncinate process, thus reaching the infundibular cells. Curetting is very dangerous, and should be applied, if at all, with the greatest caution. While using the



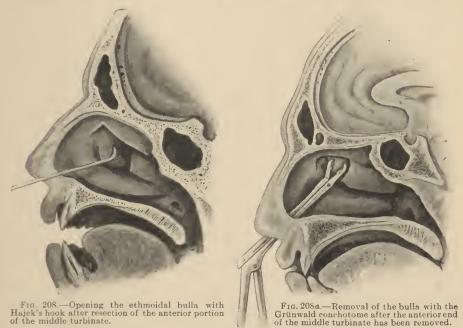

forceps it is well to remember that the lower edge of the middle turbinate is approximately the half-way line between the nasal floor and the lamina cribrosa. It must always be borne in mind that it is better to do too little than too much, for if a focus of suppuration is overlooked, it can be reached at a subsequent operation. Unless undoubted signs point to posterior cellular involvement the lamella of the middle turbinate should be our posterior boundary for the operation, and never broken through, as an infection of the cells of the superior nasal passage will result.

After finishing the operation the nose is again flushed out with the warm saline solution, and bismuth-formic-iodide powder insufflated over the operated areas. A plug of cotton in the opening of the nares closes the procedure. Packing the nostril with gauze is distinctly contra-indicated in purulent conditions of the ethmoid. The danger of complications from damming back the pus far exceeds the benefits derived toward the prevention of post-operative hemorrhage. As a matter of fact this bleeding is little to be feared. While a certain amount of oozing is sure to occur, coagulation will follow if the patient remains quiet and does not assume a reclining position. We have never been called upon to tampon the nose after this operation.

The immediate result of the operation is a distinct increase in the amount of the discharge due to the free drainage established as well as to the postoperative irritation. This secretion usually diminishes little by little until it either ceases entirely or continues to a minimum degree. After healing is established (about two weeks) if the secretion continues profuse it is wise to gently syringe about 1 dram of a 3–5 per cent solution of silver nitrate directly into the wounded parts. This will often bring about a great amelioration in the amount and purulent character of the discharge.

The ultimate results of this operation are good as regards alleviation of the distressing symptoms and uncertain as to the future course of the suppuration. Sometimes the discharge is entirely checked, other times it is continuous as before as far as the profuseness is concerned. The cause of continued secretion lies either in a diseased cell which has been overlooked, or, what is more frequently the case, in an infected cell which is situated beyond the reach of an endo-nasal procedure. Such cells are the fronto-orbital and orbital. The advantages of the operation, however, far overshadow any discomforts attending the more or less constant discharge, for free drainage has been established, thus doing away with the subjective symptoms (headache, mental disturbances, etc.) as well as preventing as far as possible the occurrence of cerebral and orbital complications.⁵⁴¹

This operation will often, particularly in the acute stage, suffice when actual complications have occurred, and, indeed, Farlow⁵⁴² says he has found no cases where other than persistent intranasal treatment has been advisable.

Certain cases where sufficient room exists between the middle turbinate and the septum or in which the middle turbinate is not too thick, it is often possible to open and drain the anterior ethmoid cells without sacrificing any portion of the middle turbinate itself. This is accomplished by, first, opening the cell in the agger nasi well in front of the anterior attachment of the middle turbinate either with a suitable curette or Grünwald forceps; then by going under

^{541.} Hajek: Akutes Empyem des Siebbeinlabyrinthes, etc. Zeitschr. f. Lary., S. 629, 1909. 542. Farlow: The Ethmoid Sinus. Trans. Am. Laryn. Assn., p. 238, 1905.

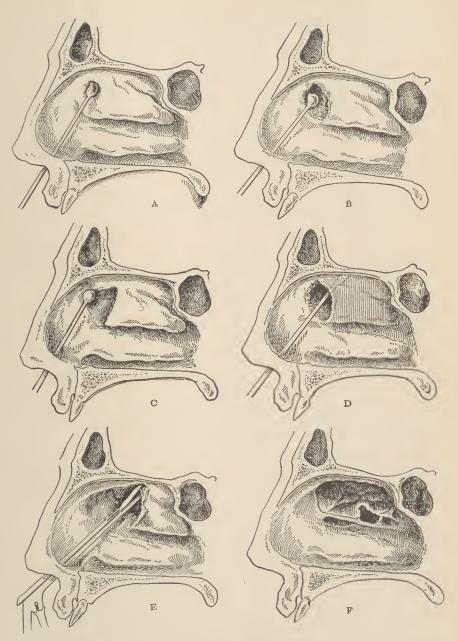

Fig. 209.—Mosher's operation. A. 1st step. Curette in place. B. 3d step. Middle turbinate borne through. C. 4th step. Curetting away processus uneinate. D. Ethmoid cells removed with curette underneath middle turbinate. E. Middle turbinate being removed with scissors. F. Complete.



the middle turbinate and pushing it toward the septum to attack the bulla and open it up as widely as possible, thus giving aëration and drainage to these cavities. By continuing upward and forward the infundibular cells and eventually the frontal sinus can be reached.5410

Mosher's Method of Complete Exenteration of the Ethmoid Capsule. 541a,541b—Anæsthetize the middle turbinate and middle nasal passage with the 20 per cent. cocaine-adrenalin solution.*

- 1. Introduce a long thin-beaked curette well up anteriorly between the middle turbinate and the septum, about one-third the distance posteriorly (Fig. 209, A).
- 2. Press the beak of the instrument against the middle turbinate until it penetrates this structure and comes to rest in the hiatus semilunaris.
- 3. The curette is now brought forward and downward, thus tearing through the anterior third of the middle turbinate and exposing the surrounding structures (Fig. 209, B).
- 4. The cutting surface of the curette is now brought forward until the anterior lips of the hiatus semilunaris is encountered. A few strokes of the curette remove this structure, thus bringing the entire anterior ethmoidal labyrinth into view (Fig. 209, C).
- 5. The ethmoid labyrinth is now removed from before backward with the curette, beginning at the bulla and ending at the anterior wall of the sphenoid (Fig. 209, D), keeping the remains of the middle turbinate as a landmark and guide.
- 6. The remaining portion of the middle turbinate may now be removed with the scissor-punch, thus completing the operation (Fig. 209, E).

Method of Luc. 543—Anæsthetize by packing three strips of gauze soaked in 20 per cent. cocaine-adrenalin solution in the following places: (1) in middle nasal fossa between middle turbinate and lateral wall of nose; (2) between middle turbinate and septum as high as possible; (3) along the free edge of the middle turbinate. Allow these to remain in place fifteen minutes, after which time the parts will be thoroughly ischæmic and insensible to the touch.

thetic.—Personal Communication.

⁵⁴¹a. H. P. Mosher: The Applied Anatomy and the Intranasal Surgery of the Ethmoidal Labyrinth. Laryngoscope, p. 881, 1913. 541b. Mosher: The Surgery of the Ethmoidal Labyrinth. Transactions, Sec. on Laryng., A.M.A., p. 232, 1914. 541c. McGinnis: Intranasal Drainage of the Frontal Sinus and Anterior Ethmoid Cells. Ann. Otol., Rhin. and Laryng., Sept. p. 631, 1920. 543. Luc (231), p. 355.

*In complete removal of the ethmoid labyrinth Mosher now prefers a general angesthetic.

- (1) Seize the anterior end of the middle turbinate, using the author's forceps (Fig. 210), and by a twisting motion tear as large a portion as possible loose from its attachments. Repeat this maneuver until all of the structure is removed.
- (2) The bulla now being exposed is grasped in like manner and torn out from its attachment.
- (3) The remaining ethmoid cells are removed piecemeal without regard for the lamella until the entire ethmoidal capsule is exenterated to the anterior wall of the sphenoid.

After the nose is washed free of the fragments, tampons sat-

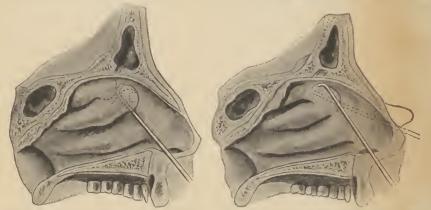

Fig. 210a, -Sluder's method, superior knife incision.

Fig. 210b.—Sluder's method, inferior knife incision.

urated with peroxide of hydrogen are applied for several minutes. He warns against the application of permanent tampons.

Sluder's Method. 542a—Anæsthetize in the usual manner.

- 1. The ethmoid knife is introduced under the anterior third of the middle turbinate as far back as the uncinate process and as high as the cribriform plate, cutting edges facing forward. The blade is rotated inward and drawn forward and downward. (Fig. 210a)
- 2. The knife is now introduced between the middle turbinate and septum until its smooth elbow is in contact with the cribriform plate about half way back to anterior sphenoidal wall, the cutting edges facing downward. The blade is rotated until its cutting edges point outward and slightly upward (Fig. 210b) and again drawn forward and downward.
- 3. Remove the portion of the middle turbinate left hanging by the incisions with a snare. (Fig. 211c.)
- 4. The ethmoid cells can now be broken down with the knife-hook and débris removed with the Knight forceps. (Fig. 211d.)

⁵⁴²a. Sluder: A Surgical Consideration of the Upper Paranasal Cells. Ann. of Otol. Rhin. and Laryng., June, 1917.

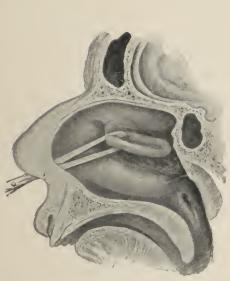

Fig. 210.—Seizing and twisting the middle turbinate from its anterior attachment.

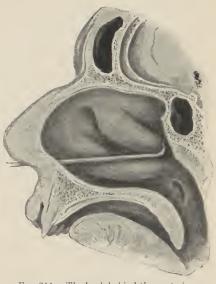

Fig. 211.—The hook behind the posterior portion of the middle turbinate in position for severing the turbinate from its attachment.

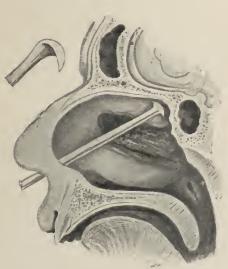

Fig. 212.—The ethmoid hook in position for reducing the superior turbinate to fragments.



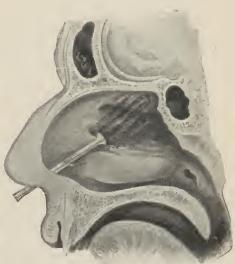

Fig. 213.—Finishing the stroke with the hook in complete exenteration of the ethmoid capsule.



This method has a decided advantage where the nasal septum is markedly deviated toward the affected side as the knives required are exceedingly slender, requiring little room to obstruct the vision. If the snare cannot well be introduced, the resection of the middle turbinate can be completed with the knife.

Hajek's Method for Removing Posterior Ethmoid Cells.—(1) Anæsthetize in usual manner.

(2) Pass hook behind attachment of middle turbinate and cut forward, thereby severing it completely from its attachment. (Fig. 211.) The posterior end is then seized with the forceps and drawn forward in order to remove as much as possible at one attempt, thus exposing the superior turbinate.

(3) Pass hook backward point downward until it reaches the highest point attainable on the anterior sphenoidal wall (Fig. 212),

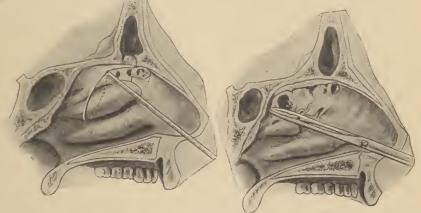

Fig. 211c.—Sluder's method, removing turbinate Fig. 211d.—Sluder's method, removing debris with snare.

then turn point outward, burying it as deeply as possible into the superior turbinate.

No fear need be entertained regarding injury to the orbital plate, as the length of the hook is not so great as the depth of the ethmoid capsule at this point.

(4) Freely open cells by withdrawing hook forcibly toward the nasal outlet, and repeat procedure until that part of the capsule is reduced to shreds. (Fig. 213.)

(5) Remove fragments with suitable forceps (Luc or Grünwald), and see that no recesses or partitions remain. (Fig. 214.)

(6) After thoroughly washing, powder thoroughly with bismuth-formic-iodide powder.

Slight Complications Sometimes Following Intranasal Operation.—Hyperæmia of conjunctiva. This is a not infrequent sequela. The discoloration is often intense, being due to the traumatic stagnation in the ethmoidal veins leading to that portion of the eye. No fear need be felt for the outcome, as wet compresses of hamamelis virginiana will always reduce the hyperæmia and swelling in a few hours.

Emphysema of the Upper Eyelids on Blowing the Nose.—When this condition makes its appearance we can be sure that either a dehiscence exists in the orbital plate or we have broken through with our instrument. It is characterized by a sudden swelling of the lid, accompanied by a sharp, lancinating pain. On examination distinct crepitus may be felt. In treating this condi-

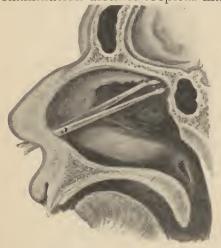

Fig. 214.—Removing the fragments and shreds left by the hook, thus completing the operation.

tion we must, as far as possible, guard against purulent infection of the orbital structures. For this purpose absolute rest at home with cold compresses of equal parts of euthymol and water will cause the emphysema to disappear in the course of several days without the development of further complications.

EXTERNAL OPERATION

If, despite every intranasal effort the suppuration and general symptoms continue, an external operation is indicated.544 Threatened rupture, abscess and fistula formation, beginning

If perforation has already occurred before operating, it is wise to introduce the sound into the fistula and endeavor to ascertain whether the perforation extends through the orbital place and, if present, the size and situation of the opening.

cerebral complications also call for external interference.

Fatalities following the intra-nasal method have occasionally been reported. 543a I have seen but one case under my own observation which terminated fatally after an exenteration of the ethmoid with the Luc's forceps under ether. In this instance, the patient was discharged from the hospital, apparently in good condition, on the second day and on the fourth day returned to the office in a semidazed condition. He was sent back to the hospital and in fortyeight hours was dead from acute meningitis.

⁵⁴³a. Ostrom: Ethmoid Operations During the Latent State Followed by Death. Report of Cases. Annals of Oto., Rhino, and Laryng., p. 556, June, 1921. 544. Coffin: External Operation for Relief of Ethmoiditis. Ann. Otol., Rhin. and Laryn., p. 491, 1905.

Technic: Under general narcosis a curved incision is made from the eyebrow to a point about one-third of an inch below the inner canthus of the eye. The incision is continued down to the bone. The periosteum and soft parts are elevated, pushing aside the trochlea until the lachrymal fossa is reached. The lachrymal sac is pushed out of its bed and the entrance to the anterior ethmoid labyrinth lies before us.

A hollow chisel is used to open the cells, removing a portion of the frontal process of the superior maxillary if found necessary to gain room. The cells are removed, piece by piece, with the Grünwald or similar forceps until the damella of the middle turbinate is



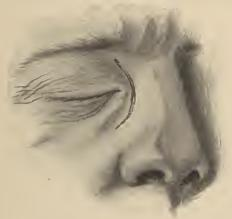

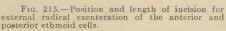

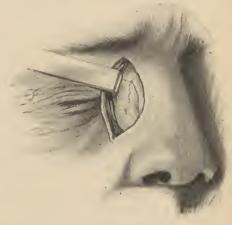

Fig. 216.—Periosteum retracted and bone bared, bringing out the various relations, including the landmark (lachrymal groove).

reached Orbital and even frontal cells can easily be followed up to their endings. After all the diseased parts have been removed a large counter-opening is made through the bulla into the nose, and the external wound permanently closed.

If for any reason drainage is deemed necessary a wick of iodoform gauze is inserted into the depths of the cavity and the external wound closed only at its extremities. If the symptoms of the threatening meningeal complications disappear, the gauze is removed after three days and the incision allowed to heal.

Method of Guisez.⁵⁴⁵—(1) Eyebrow shaved and region thoroughly disinfected, nose lavaged with hydrogen peroxide.

(2) Under general narcosis an incision through the inner fourth of the eyebrow is made, descending towards the inner angle of the

^{545.} Guisez: Du Traitement ch'rurgical de l'ethmoidite purulente. Ann. des Mal. de l'orielle, etc. Aboût, p. 116, 1902.

eye, but passing around it several millimetres below the lachrymal fossa. (Fig. 215.)

At the internal and terminal portions the incision will penetrate to the bone, but in the middle, in the region of the caruncula, it must be superficial to allow very delicate dissection.

Bleeding will be free at this point and must be controlled by hæmostats before proceeding further. The supra-orbital nerve must also be entirely severed, so as not to become bound up with the cicatrix.

(3) Dissect carefully layer by layer, cutting successively the tendons of the orbicularis and muscle of Horner, until the lachry-

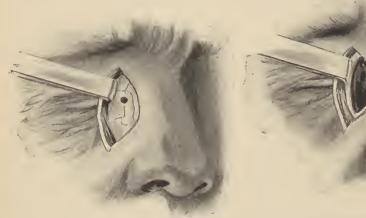

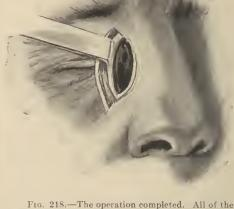

Fig. 217.—Point of election for opening the ethmoid labyrinth. The ridge between the lachrymal groove and the lamina papyracea.

Fig. 218.—The operation completed. All of the ethmoid cells have been removed to the anterior sphenoidal wall. The sphenoidal ostium is visible in the depths of the wound.

mal sac is seen in the depths of the incision. This structure is now carefully lifted out of the fossa and pushed as far as possible to one side, in order to avoid wounding it during the later stages of the operation. (Fig. 216.)

During this stage of the operation one must avoid injuring the anterior ethmoidal artery, as hemmorhage from this source is not only difficult to arrest, but also entirely masks the field of operation.

- (4) Denude the surface of the lachrymal bone and os planum from the periosteum as far as possible. The occular globe with the capsule of Tenon is entirely separated from the internal orbital surface, avoiding the tendon of the superior oblique. (Fig. 216.)
- (5) The internal wall of the orbit being bared, one of two conditions may be present: (a) the bone may be intact, or (b) a spontaneous rupture may have taken place.

- (a) If the bone is intact, make a small opening with the chisel behind the lachrymal suture. (Fig. 217.) Enlarge this orifice with the forceps and curette, resecting completely the lachrymal bone as well as a portion of the frontal process of the superior maxilla. This is necessary in order to lay bare the lachrymal-ethmoidal cells. Posteriorly the orbit is separated from the os planum with a blunt retractor, or, better, with the index-finger, thus avoiding injury to the opthalmic artery and optic nerve. The superior boundary of the operation will be the fronto-ethmoidal suture. The entire opening in the os planum should measure about 2.5 cm. in height by 4 cm. in depth (anteroposteriorly). (Fig.218.)
- (b) If spontaneous rupture has already occurred, the sound should be used to ascertain the direction of the perforation, after which the bone will be resected in the direction of the fistula.
- (6) The ethmoid cells are now curetted with the greatest care, never using undue force, avoiding particularly the region of the olfactory fissure. The ethmoid labyrinth can thus be completely exenterated to the anterior wall of the sphenoid.

This step of the operation must be quickly accomplished, as the hemorrhage will be rather profuse. To control this, sterile gauze is saturated with adrenalin chloride and packed in and allowed to remain for a few minutes. After gauze has been quickly removed, by means of reflected light it is possible to inspect and remove any fragments of bone and mucosa which remain in the depths of the wound.

(7) After complete exenteration of the cells has been made, shall the subsequent approach be orbital or intranasal? If pus is present in the nasal fossa the treatment should be both orbital and nasal. All fungosities and polyps must be removed, the middle turbinate resected and a large counter opening made into the nose. The cavity is lightly tamponed through the orbital wound with iodoform or sterile gauze, one end of which is brought out through the nose. The nasal fossa is tamponed by a separate strip. The orbital wound is sutured except at the inferior extremity where a small drain is allowed to remain for 24 to 48 hours. One thus avoids retention of blood which would favor infection or the production of a hæmatoma. After-treatment: The tampon is removed on the third day, after which daily cleansing of the nasal fossa is made by means of tampons saturated with hydrogen peroxide. Crusts, débris from the cells and portions of mucosa which have escaped the orbital operation are removed as they appear. A mild discharge often persists for several weeks, but is easily controlled by the antiseptic treatments and applications of tincture of iodine. The mucosa of the remaining cells resumes little by little its normal aspect. At the end of several weeks of patient and regular treatment a cure is obtained. Even in those cases in which no communication with the nose is present it is well to install one, as the better drainage thus procured will facilitate recovery much more quickly than when it is attempted solely through the orbital wound.

Untoward Symptoms Following the External Operation.—Persistent ophthalmic changes. Chemosis of the conjuctiva, ædema of lids, restricted motion of the eyeball. Even if these conditions are of recent occurrence, they are apt to remain more or less permanent after the external operation, therefore one should be extremely guarded in the prognosis as to the immediate resumption of the tissues to their normal appearance.

Blindness.—Complete loss of sight on the affected side following operation has been reported by Smith.^{545a}

⁵⁴⁵a. H. Smith: Blindness Incidental to External Ethmoidal Operation. Laryngocope, p. 216, 1915.

DIAGNOSTIC INDICATIONS

A patient, usually of importance, has been under our care for some time with a profuse chronic unilateral muco-purulent discharge, for the most part post-nasal, particularly annoying in the morning, chiefly on account of the glue-like secretion which accumulates in the throat and naso-pharynx. After weeks of treatment and having convinced ourselves that the frontal, maxillary and sphenoid are not diseased, we suggest opening and curettage of the ethmoid cells. We are surprised how small the quantity of purulent secretion is evacuated, as well as how apparently healthy mucosa, or at least but slightly affected, is removed during the operation. It occurs to us that the macroscopic pathology of the removed fragments did not justify the assumption that they were solely the cause of the troublesome discharge which had proved of such annoyance to our patient. Following along this train of thought, the suggestion and even the appreliension arises that we have not been as thorough in our exenteration as we might have been and indeed, as subsequent events prove, as was necessary for the eradication of the infection. However, we are quite optimistic and feel that after all with the cells opened by regular applications of argyrol or similar pigments, at least a great amelioration of the symptoms will be brought about. After many more weeks of treatment, the fact gradually forces itself home that the condition of the patient is unimproved despite our careful and painstaking surgery.

It will be of little avail to state that we should not have operated in the first place, at least, in the method that was followed. Indiscriminate removal of all the ethmoid cells within reach of our forceps was as unnecessary as it was unscientific. Here it was that we departed from the old maxim in sinus affections, "Find the pus and follow it to its source." We used our best judgment and by a sweeping operation hoped to include all the infected parts within the scope of our surgical procedure. From the very first, however, we were practically certain to fail on account of the almost insurmountable obstacles which are for the most part present in suppurative ethmoiditis. In the vast majority of cases, it is difficult and often impossible to adequately open all ethmoid cells by intra-

nasal methods. The cells which are most severely infected are usually those lying in the most inaccessible places, as for example, a supra-orbital cell in the anterior group or a deep-lying supramaxillary cell in the posterior group. These can be and, as a matter of fact, usually are left undisturbed after even a complete intranasal exenteration where they remain to reinfect the remnants of the previously healthy cells which have been reduced to a disorganized mass by our forceps and curette. In the ordinary run of these cases where the discharge was the predominating symptom, we should have systematically studied the conditions with all the means at our disposal. This can properly be preceded by complete removal of the middle turbinate followed by a satisfactory stereoscopic X-ray. Careful and persistent study of these negatives will disclose the anatomic formation of the cells, even if they fail to show the diseased area which, in my experience, they seldom do in a convincing manner. The so-called extra capsular cells (frontoethmoidal, orbito-ethmoidal and maxillo-ethmoidal) are plainly seen in both shape and extent. This knowledge is of inestimable value in making subsequent deductions as to the probable origin of the pathological secretion and will very materially influence and limit the extent of the surgical interference. How much more satisfactory it is to have as a definite object the opening and draining of one or two large suspicious cells than to indiscriminately clean out the whole ethmoid in the hope of removing the diseased with the healthy structures.

The exact method to be followed will, of course, vary with each individual case and is dependent upon following the pus to its source which may be long and tedious, but if carried to a successful termination will more than repay one by the conservation of tissue and prevention of the chronic state, not to mention the satisfaction evolved.

To revert then to our patient, we will presume that conservative means have been applied for a sufficient length of time with little or no influence upon the course of the disease. The suppuration continues with but slight abatement and it becomes apparent that it can only be greatly influenced by some form of surgical intervention. What shall this consist of? To open the lid of the ethmoid by removing the middle turbinate or by assuming the entire labyrinth should be removed and proceeding according to the method of Mosher? Obviously the latter is preferable if we are

convinced that a complete exenteration is indicated, but in our case we are by no means certain that the infection is not localized to a few cells where it will be possible to bring about a cure and at the same time conserve a large portion of the ethmoidal structures. Under these circumstances, the removal of the middle turbinate is unquestionably to be preferred, but it is right at this point, we are most apt to disregard our patience and continue the operation by removing those cells which lie convenient to our forceps. This has proven, in my hands at least, to be an irretrievable blunder. Had our better judgment been followed, we would have contented ourselves with the turbinectomy and, after healing has occurred, continued with the further study of the case. In this way not only would the patient have had the benefit of the doubt as to whether resolution of the parts would have set in due to the resultant aëration and drainage incident to the removal of the turbinate, but the operator would have been in a far better position to follow up and judge the origin of the purulent secretion. In this way the offending cells can usually be detected and by constant and persistent attention to these, the infection is finally eradicated.

Suppose, however, we have followed our first inclinations and after removal of the turbinate, attacked with forceps and curette, all cells within reach not neglecting to open the sphenoid. What is the result? Either we have, among other things, reached the diseased parts and removed them sufficiently to bring about a cure, or the patient returns in a few weeks with the most intractable case of suppuration ethmoiditis we have ever had on our hands. The symptoms of particular discomfort consist in the morning accumulation of glue-like masses in the naso-pharynx and constant nasal and post-nasal discharge. On examination, the ethmoidal region appears to be bathed in pus which does not seem to take its origin from any particular locality but fairly exudes from the whole of our former operative field. Removing this secretion, as careful as we will, either by cotton mop or lavage fails to disclose its precise origin and no form of conservative treatment from the application of aseptic irrigations, followed by medicaments to suction seems to have more than the slightest temporary influence upon its course. Now let us consider the precise pathological condition that confronts us. We have indiscriminately removed all ethmoid cells within reach, to be sure to the best of our ability but, nevertheless,

unavoidably left portion of those originally affected, with the result that instead of the infection being eradicated it gradually spread through the broken down and macerated structures until the whole mass was involved. This presents a very different problem from that which originally confronted us, particularly when one considers the pathological changes that have been wrought. primary condition was one of purulent infection of one or more, possibly a group of cells, the mucosa of which was thickened and inflamed, but the osseous structures were unchanged both as to form and position. In other words, the labyrinth was intact. Now in its place we are dealing with a disorganized and suppurating mass, the landmarks having been more or less obliterated. bone has attempted to regenerate with the formation of proliferations of new osseous tissue through the trabecular of the cell remnants as well as the basic structures (lamina papyracea). Fibrous connective tissue has replaced the exuberant granulations which had succeeded the torn and traumatized mucosa with the result that now a semi-dense, suppurating, disorganized mass occupies the position of the operative area. Further operative procedures are soon found to be worse than useless owing to the fibrous character of the attacked tissues making the removal difficult, and on account of the force required, even dangerous. Given, however, that in an exceptionally favorable case, a large portion of this mass was removed, in but a comparatively short time, reinfection from the original focus would occur with a return to the old condition.

Let us consider one of these operated cases has presented himself for treatment. Examination has elicited the facts and conditions enumerated above. What shall be our line of procedure? Experience has taught us that further haphazard removal of tissue will avail nothing nor can conservative measures be continued indefinitely. We must revert to the old maxim. Find the pus and follow it to its source, but if it was difficult to apply this before, now it has become almost impossible; nevertheless, this must be attempted in order to scientifically and accurately bring the case to a satisfactory conclusion. When one examines the affected region even after thorough irrigation, the task appears thoroughly hopeless, purulent secretion everywhere but apparently coming from nowhere. Even the most painstaking probing fails to find a reservoir, although irrigation into any cavity or recess never fails to bring forth traces of pus. In order to ascertain the source of the

discharge, we must begin the systematic study of the case by excluding both the sphenoid sinus and maxillary antrum which almost invariably have become infected during the course of the disease. Needle puncture will bring forth the contents of the antrum, while the cotton-tipped applicator introduced into the opening of the sphenoid will disclose the nature of its contained secretion. Let us suppose that both of these cavities contained an appreciable amount of pus, the question instantly arises in our minds, how much of this is responsible for the amount which accumulates daily in the nose and naso-pharvnx of the patient? To obtain this information, it is necessary that these sources be excluded. Several methods have been advanced to accomplish this purpose but I have found the most satisfactory to consist of the introduction of a small quantity of powdered methylene blue on a cotton pledget into the sphenoid after thorough cleansing and drying. Into the maxillary sinus it can be insufflated through a Lichtwitz needle. The patient is instructed not to blow the nose or clear the throat as far as possible until the next morning, then use a large cloth or towel. Comparison of the masses of blown or hawked-out secretion will at once show the amount that is tinged with blue and that which is clear of coloring matter, thus giving one reliable data from which to draw a conclusion. For corroborative purposes, this can be repeated until no further doubts exist. If it is shown that the mucosa of the sphenoid or maxillary is secreting a considerable amount, a differential diagnoses between these two can be made by alternating the application of the methylene blue between them.

Let us presume we have disclosed that both these cavities contribute sensibly to the whole amount of secretion, our first endeavor is to eliminate these from further participation in its production. This can be accomplished in the case of the sphenoid by removing the entire anterior wall particularly toward the floor and the application of nitrate of silver solution in suitable strength (gr. xxx-Lx to oz.). In the case of the antrum, other measures may be necessary, such as a large opening below the inferior turbinate. Only after the discharge from these has been controlled should the ethmoid be attacked, but it should be remembered that the antrum can and often does act as a receptacle for the secretion exuded from the ethmoid. The proposition that now confronts us is to determine what portion of the ethmoid mass is responsible for the discharge. This is beset with so many difficulties as to make it

ofttimes impossible, but should be attempted before ultra-radical measures are resorted to. The differentiation can proceed by considering the anatomical division into the anterior and posterior group of cells and endeavoring to ascertain whether either of these groups or both are exuding the pathological secretion. At this point, it is well to recall that the anterior cells are small and shallow, while the posterior are large and deep; therefore, the chances are overwhelmingly in favor of the latter being at fault, particularly if the presence of a fronto-orbital cell is excluded which can be done by study of the stereoptical plates. If repeated inspection and the use of the probe shows that one of the constant sources of the secretion lies in the region of the uncinate process, it can pretty well be taken for granted that the secreting area lies in the immediate proximity. If, on the other hand, the discharge is for the most part post-nasal and irrigation over the spheno-ethmoidal region invariably produces shreds and irregular globules of pus, it can hardly be controverted if one states that the infecting source lies in the posterior cells. When both these symptoms are present, which more often is the rule in these cases, the entire mass is usually involved. Suppuration in the anterior cells demands the removal of the uncinate process in order to uncover those situated along the infundibulum as well as in the agger nasi, but it has been my experience that this alone is of little avail, as that portion of the ethmoid lying posterior to the lamella of the middle turbinate is always co-effected and requires resection before the infecting process can be brought to a halt. By reason of the operative space thus gained by removal of the uncinate process, the lamella of the middle turbinate can be broken through and the remnants of the posterior cells reached with much greater facility and thoroughness than was previously possible. One is often enabled to make a complete exenteration to the orbital plate and into the sphenoethmoidal fissure. The basic remains of the bony partitions can be fairly well smoothed off by sand-papering with compact wads of cotton held in the jaws of the nasal forceps. After treatment should consist of daily irrigations with a suitable solution such as hyperchlorite of sodium. Excessive granulations may be touched with a strong solution of silver nitrate. Even should it be determined that the posterior cells are solely involved, this method will give better results than attempting to remove them over the remains of the middle turbinate lamella, as a much wider field is present after the uncinate process is resected and there is less likelihood of overlooking pockets of infected mucosa. If this fails, I know of nothing that remains except the external operation.

Guisez's method or the external operation through the orbital plate is rarely indicated in these cases simply because the patient will not permit it, his symptoms not being of the severity to warrant such a radical procedure. At the most, he has a post-nasal discharge which is particularly irritating on arising, but after being cleaned out, he is fairly comfortable during the day. Headaches are usually not particularly disturbing and retention symptoms rarely present, as the cells have for the most part been widely opened and their points of least resistance are toward the nasal cavity.

On the other hand, absolute indications for the external operation occur after intra-nasal methods have been tried when certain eventualities prevail such as (1) the pressuse of a large infected fronto-ethmoidal cell which cannot adequately be opened and drained intra-nasally; (2) the occurrence of frequent and severe headaches traceable to the infection despite treatment; (3) progressively increasing septic condition of the patient; (4) external fistula formation; (5) threatened or actual orbital or cerebral complications.

ULTIMATE RESULTS FROM OPERATIVE PROCEDURES.

In the uncomplicated case of purulent ethmoiditis without polyp formation after the removal of the middle turbinate, the results obtained are usually inversely to the extent of the surgical disturbance; in other words, the greater the operative interference the less likelihood of return to normal and ultimate cure. Experience shows that once the middle turbinate is disposed of, the ethmoid labyrinth lends itself to conservative treatment and responds correspondingly with much greater facility than heretofore. In addition to this, the relations having been undisturbed, the ethmoid capsule and cells remain uninjured and intact. After a week or ten days, in how much more favorable a position are we to study and treat the pathological process, not to mention the benefit derived from the aëration and drainage effected by the turbinectomy. The infec-

tion will have a tendency to limit itself to one or a small group of cells which only the most careful and ersistent study will disclose. This being finally accomplished it is a comparatively easy matter to install a large opening in their most dependent parts with a suitable hook thus permitting æration and drainage which coupled with irrigation, soon eliminates the active infection and puts the parts on the road towards resolution. In this instance the actual surgical interference has been small; therefore, the function of the nose will be unimpaired and the cure may be termed physiological, as well as therapeutic, leaving nothing to be desired.

Unfortunately, this termination has been rarely observed owing to the fact that we have not followed a rational and systematic line of procedure. Our errors were either of omission or commission, we did not operate at all or having decided to operate, were not satisfied with a simple middle turbinectomy, but continued by removing certain of the ethmoid cells. The results of this are, of course, a continuation of the suppurative process, together with a disorganization of the ethmoid structures which makes a comprehensive study almost impossible. We can therefore state that the ultimate results of this form of operation are to all intents and purposes disappointing and unsatisfactory.

The next step is the complete intra-nasal exenteration, after removal of the uncinate process. This, in my hands, except in isolated instances, has been disappointing for the reason that it has been applied only as a semi-final resort when the pathological process has invaded the basic structures to such an extent that any intra-nasal procedure has been practically hopeless from the first. In those cases where the anatomical configuration lent itself easily to intra-nasal measures, the ultimate results have been crowned with success, but the cures have never been so striking as in the first instance, as the patient was subject to more or less permanent discharge, particularly on the inception of every fresh cold in the head.

As far as the external radical operation is concerned, my experience has been limited to a dozen or more cases. The patients are always relieved, but are never physiologically cured. The operated side of the nose remains a locus minor resistentia, always prone to more or less infecting disturbances, with the usual accompanying symptoms.

PART V.

SPHENOID SINUS.

ANATOMY.

The sphenoid sinus occupies the body of the sphenoid bone, being situated directly behind the ethmoid capsule at the posterior and superior portion of the nasal cavities. (Fig. 13.) In the fully developed stage it represents a cavity which may be regular, irregular, large or small, depending upon the amount of reabsorption of spongy bone which has occurred. If the sinus is small, the walls are correspondingly thick. In very large sinuses the walls may be of paper thinness, which at once explains the relatively greater orbital

and cranial complications occurring in larger sinuses. Complete absence of both sphenoid sinuses is not uncommon (Fig. 193). When this occurs a small dimple is always present on the anterior wall corresponding to the position of the ostium. The average capacity of the sphenoid sinus

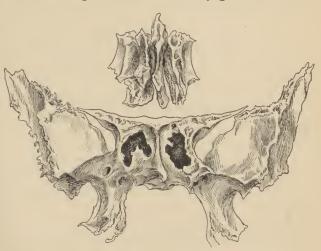

Fig. 219.—Sphenoid bone and ethmoid capsule disarticulated.

from 180 specimens taken at random may be placed at 5–6 cm.⁵⁴⁶

If we take a disarticulated specimen and view it from the

anterior aspect, it will be noted that the anterior walls of both sinuses seem to be entirely lacking. (Fig. 219.) These are completed by the articulation of the ethmoid capsule (Fig. 220), the apposition of which entirely closes the opening except for a small aperture towards the median line, the ostium sphenoidale. The sinuses are separated from one another by a partition (septum), which, like that of the frontal sinus, may be considered as a continuation of the nasal septum. Along the anterior

attachment this septum is usually in the median line, but as it extends backward it frequently deviates to one side, thus making one sinus much larger than its fellow (Fig. 221). Complete absence of this partition, throwing both sinuses into one large cavity with a single ostium, has also been observed.

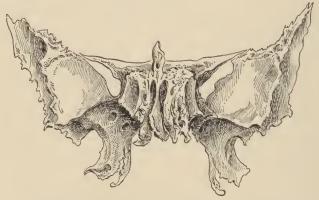

Fig. 220.—Sphenoid bone and ethmoid capsule in position.

The normal sphenoid sinus may be compared to a cube with six sides (walls): (1) the anterior or naso-ethmoidalis; (2) posterior or basilar; (3) superior or cerebro-pituitary; (4) inferior or choanal; (5) external or cavernous; (6) internal or septal.

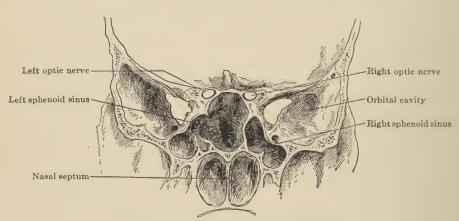

Fig. 221.—Section through both sphenoid sinuses.

1. The anterior wall is the most important rhinologically, because it contains the ostium and is the point of attack in operations on the sinus. It does not assume a true perpendicular position, but points backward and downward, thus forming an obtuse

angle at its junction with the cribriform plate (Fig. 222), and gradually becomes thinner and thinner as it nears this articulation. As the ethmoid enters largely into the formation of this structure, it is divided into two portions: ethmoid (pars ethmoidalis) and nasal (pars nasalis). The proportion of these two parts depends largely upon the depth of the recess separating the internal portion of the posterior ethmoidal wall from the internal portion of the anterior wall of sphenoid. This groove is known as the recessus spheno-ethmoidalis (Fig. 176). It will thus be noted that the deeper this recess the larger becomes the pars

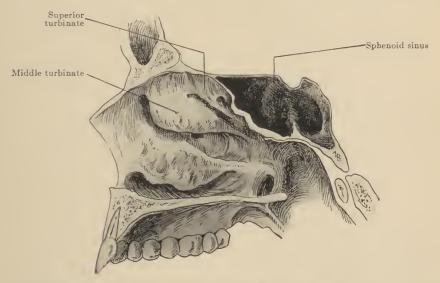

Fig. 222.—Sphenoid sinus enlarged anteriorly, encroaching upon the space occupied normally by the posterior ethmoidal labyrinth.

nasalis of the anterior sphenoidal wall and vice versa. The average depth of this structure may be placed at 3-4 mm.

The ostium of the sinus is situated in the nasal portion of the wall, usually in the upper third and seldom below the median line (Fig. 223). Whether it lies close to the nasal septum appears to depend largely upon the depth of the spheno-ethmoidal recess, as the deeper the recess the further away from the median line it seems to find its location. This is of great importance to bear in mind when attempting to pass the sound into this sinus. The position of the ostium in relation to the sinus floor is similar to that found with the maxillary, *i.e.*, in a very unfavorable position for drainage. Its shape is oval in the long axis or round,

and measures approximately 1-3 mm. in diameter.⁵⁴⁷ The size of the opening in the recent state is usually smaller than in the bone itself, for the mucosa of the nasal cavity and sinus meet and form

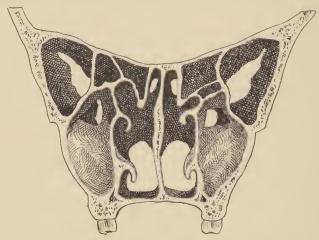

Fig. 223.—Section behind the uncinate processes, showing superior turbinates and position of sphenoid ostiums. (After Sieur and Jacobs.)

a partial diaphragm over the bone, thus considerably narrowing the lumen of the ostium. (Fig. 224.) The size of the anterior wall depends largely upon the shape of the sinus, as is shown in Fig. 222.

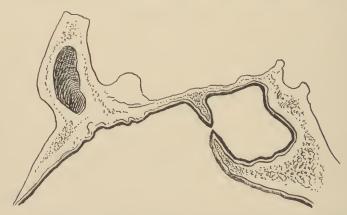

Fig. 224.—Position of sphenoidal ostium. Black line represents mucous membrane.

2. The posterior wall is not subject to such variations as its fellows, as it is composed of thick cancellated bone tissue which does not usually yield to instruments of the calibre which are used in operating endonasally on the sphenoid sinus. When, however,

^{547.} Hansberg: Die Sondirung der Nebenhöhlen der Nase. Mon. f. Ohrenhk., No. 2, S. 48, 1890.

the sinus is of excessive size from over-reabsorption, all of the walls may suffer from the hyper-distention, and the posterior be reduced to such a thinness that carcless or clumsy handling of instruments can cause a fracture or even perforation. Fortunately this anomaly is of rare occurrence.

3. The superior wall is subject to many vagaries not only in shape and position but also in extent and thickness. 225.) It is usually composed of thin but very compact bone, vet may be quite thick, containing a considerable amount of cancellated structure. (Fig. 226.) Dehiscences have been reported in this structure in which the sinus mucosa lay in direct contact with the dura. 548 According to the size and shape of the underlying sinus this wall is in direct contact with most important intracranial structures: anteriorly, the right and left optic nerves and optic chiasm; 549, 550 above or slightly posterior, the coronary sinus and pituitary body in the sella turcica. In this region the wall may be very thin, almost the

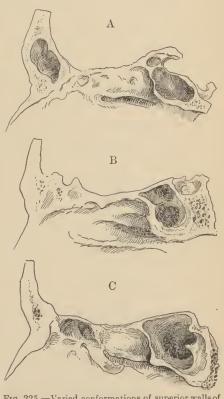

Fig. 225.—Varied conformations of superior walls of the sphenoid sinus.

thickness of tissue paper, so that these structures come practically in actual contact with the mucosa of the sinus. The predisposition of intracranial complications is apparent when this condition prevails. The relation of the sella turcica to the cavity of the sinus is variable, depending upon the size and shape of the latter. Sometimes it lies directly superior and other times posterior. (Fig. 225.)

The intimate relation with the optic nerve (Fig. 221) is a predisposing factor to retrobulbar neuritis following purulent sphenoidal sinusitis, particularly if a dehiscence, not unknown in this region, is present.

^{548.} Zuckerkandl: Anatomie der Nase, S. 339, 1893. 549. Onodi: Der Sehnerve und die Nebenhöhlen der Nase. 1907. 550. Loeb: Relation of Optie Nerve to Accessory Sinuses. Ann Otol., Rhin. and Lary., June, 1909.

No regularity exists as to the thickness of bone separating the sinus from the nerve. Investigations 651 652 have shown that these measurements undergo great variations in different heads and even on different sides of the same head, as in one instance the nerve may lie almost in direct apposition to the mucosa of the sinus, while on the opposite side several mm. of spongy bone will intervene (Fig. 229).

4. The inferior wall lies half within the nose, half within the choana (Fig. 4), forming a portion of the vault of the nasopharynx. It is formed of compact bone seldom less than 3 mm. in thickness and may reach even up to 10 mm. It furnishes but one point of interest to the rhinologist, which is that the pharyngopalatine artery traverses the outer angle of its inferior surface,

which if wounded gives rise to severe and even fatal hemorrhage. This fact must be borne in mind when operating in this vicinity.⁵⁵³

Through the inferior wall was formerly the operation of choice of several operators.^{554, 555} The opening was accomplished through the mouth with the aid of a laryngeal mirror. The method has been entirely abandoned, as it was difficult to accomplish and by no means certain that the sinus would be found.

5. External wall. This structure helps to form a portion of the middle cerebral fossa, and is in direct communi-

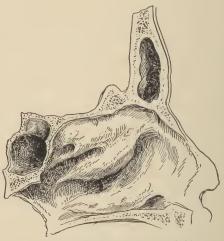

Fig. 226.—Entire sphenoid sinus surrounded by cancellated bone tissue.

cation with the cavernous sinus and internal carotid artery (Fig. 227). It is one of the thinnest walls, being often of the thickness of ordinary writing paper, and if the sinus is large may show points of dehiscence, as have been frequently noted. On this account any manipulations in this vicinity with a curette are strongly contra-indicated. Numerous minute openings are visible in the bone for the passage of veins which anastomose with the cavernous sinus.

6. Septal wall presents nothing of importance unless marked deviation occurs. (See Anomalies.) Dehiscence in this struc-

^{551.} Berger and Tyrmann: Die Krankheiten der Keilbeinhöhle und des Siebbeinlabyrinthes. Wiesbaden, 1886. 552. Onodi: The Optic Nerve and the Accessory Cavities of the Nose. Ann. Otol., Rhin. and Lary., March, 1908. 553. Myles: Trephining and Curettage of Sphenoid Sinus, profuse secondary hemorrhage requiring ligation of carotid. Laryngoscope, p. 293, 1903. 554. Ingals: Discussion on Accessory Sinuses. Trans. Am. Lary. Assn., p. 91, 1895. 555. Rolland: Montreal Med. Gaz., Aug., 1889.

ture are rare, but have been occasionally noted. Complete absence of the septum has been reported, in which case but one ostium was present. The interior of the sinus usually contains irregularities, such as circumscribed recesses, ridges, spurs, and partial septa (Figs. 225, 227 and 230). These are much more commonly found in the sphenoid than in either the frontal or maxillary sinuses.



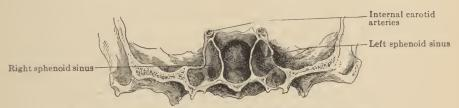

Fig. 227.—Relation of internal carotid arteries to posterior sphenoidal wall.

PECULIAR ANOMALIES AND FORMATIONS.

These are of three causes: (1) over-reabsorption, causing unnatural enlargement of cavity and prolongations; (2) deviations of inter-sinus septum; (3) over-extension of posterior ethmoidal cells.

1. Over-reabsorption often causes the sinus to be prolonged in various directions:
(a) into the lesser wings and clinoid processes; (b) into the antero-inferior angle (palatine); (c) into the pterygoid processes; (d) into the basilar processes of the occipital bone; (e) into the rostrum of the sphenoid (rare).



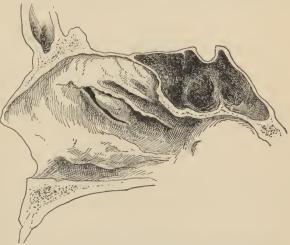

Fig. 228—Reabsorption of sphenoid sinus into the lesser wings of sphenoid bone.

(a) Into lesser wings. (Fig. 228.) When reabsorption occurs in this direction the sinus encroaches upon the optic nerve, often to such an extent that the nerve comes to lie almost within the sinus cavity. The importance of this anatomical configuration cannot be overestimated, especially in connection with ophthalmic

complications resulting from infection of the nerve through inflammation of the sinus mucosa.

- (b) Palatine. (Fig. 229.) When this recess occurs the maxillary sinus is in direct relation with the sphenoid, only a thin partition of bone separating the two cavities. This formation is rare, but when present is particularly favorable for operation on the sphenoid *via* the maxillary sinus route.
- (c) Pterygoid. (Fig. 230.) Reabsorption into these processes causes circumscribed depressions to be formed in the floor of the sinus. These are of importance in that they favor stagnation of secretion and lavage cannot be thorough.

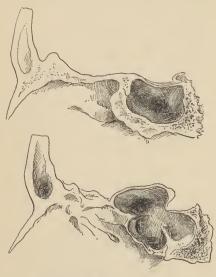

Fig. 229.—Reabsorption into palatine fossa, and lesser wing of sphenoid.

2. Deviations of Septum: Inequalities in the size and shape of the two sinuses are usually due to a deviation in the septum. This deviation may be slight and confined to the posterior portion or be so great as to practically throw both sinuses into one large cavity with a small cell (representing the other sinus) in the anterior external portion. (Fig. 221.) Ordinarily the curvature is in the anteroposterior direction, but it sometimes also takes on a lateral deviation, thus placing one sinus in relation to the sella turcica, both the cavernous sinuses and both the optic

nerves. Incomplete septa are frequently formed on the posterior sinus wall. These sometimes reach such dimensions as on section to give one the idea of the presence of a triple sinus. (Fig. 227.)

3. Over-extension of Posterior Ethmoidal Cell: Occasionally one sphenoid sinus is poorly developed; a posterior ethmoidal cell pushing it downward and backward and occupying the place where the sphenoid is normally situated, forming a spheno-ethmoidal cell. (Fig. 231.) Under these circumstances the posterior ethmoid cell is then in relation to the superior structures (optic chiasm and pituitary body). Not infrequently this cell is in relation to the sphenoid sinus of the opposite side, so that if diseased, it could easily communicate the infection to this cavity.

MUCOSA OF SPHENOID.

The mucous lining of the sphenoid sinus is of a dull grayish color and extremely thin, but somewhat thicker than that of the frontal sinus being from 24 to 40 mm., denoting a lack of super-

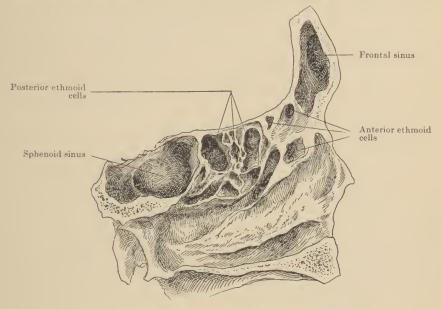

Fig. 230.—Reabsorption into pterygoid process.

ficial vascularity. It does not adhere strongly to the underlying bone, but may readily be removed with the forceps. As with the

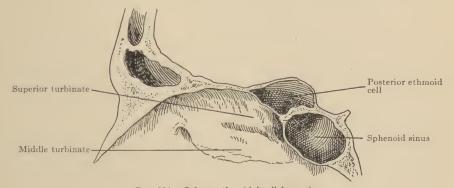

Fig. 231.—Spheno-ethmoidal cell formation.

other sinus three layers may be separated: mucous, submucous and periosteal. Glands are sparcely supplied except in the region of the ostium.

The veins of the anterior wall empty into the nose through the ostium and into the ophthalmic, and those of the sides and roof into the coronary and cavernous sinuses. These form an important factor in cerebral complications, for in the periosteal layer a network is present which penetrates the bony wall in numerous places and empties directly into the cavernous and coronary sinuses. The arterial supply is obtained from the spheno-palatine, pterygo-palatine and vidian arteries, the spheno-palatine through the ostium of the sinus and the spheno- and pterygo-palatine through the floor.

Acute Inflammation.

ÆTIOLOGY. — The deep-lying position of the sphenoid sinus prevents the observation of primary changes in its mucosa; therefore, little is known of the initial pathology of incipient sinusitis affecting this cavity. One factor, however, plays an important rôle, and that is the anatomical situation and peculiarities of the ostium. Being situated comparatively high upon the anterior wall in an unfavorable position for drainage, it resembles in some respects that of the maxillary sinus. The extreme narrowness of the spheno-ethmoidal fissures also predisposes to occlusion, particularly during the engorgement coincident to an attack of acute coryza. This would react in a double sense, for the inflammation from the nasal mucosa would spread to that of the sinus as well as causing occlusion of the ostium with subsequent rarefaction. Under these circumstances we can state with a certain amount of assurance that the sphenoid is more or less affected during the course of every acute coryza. In the vast majority of these cases resolution of the sinus mucosa sets in as soon as the primary factor (the coryza) abates; whether the sinus disease becomes chronic, depends largely upon the condition of the passages for sufficient drainage and aëration of the diseased cavity.

It is rare that the sphenoid becomes acutely infected per se without some of the other accessory sinuses, particularly the posterior ethmoid cells, sharing the infection. The latter, however, by reason of their better drainage may entirely recover, leaving the disease isolated in the mucosa of the sphenoid. This is particularly true in those cases which follow the infectious diseases, notably influenza.

Pathology.—The pathological changes found in the mucosa of the sphenoid sinus differ but little from those in its fellows. During the acute stage the entire mucosa in conjunction with that of the nose is involved, being intensely hyperemic and swollen. As resolution in the former sets in, the sinus involvement generally continues, only returning to normal at a later period, thus giving rise to the impression that the sinus was primarily affected.

Microscopic Histo-pathology.—But little difference is observed from similar conditions in the other sinuses, the mucosa, markedly edematous, being 1–2 mm. thick, depending upon the intensity of the inflammatory process. In severe cases it may become so swollen as to convert the lumen of the sinus into a narrow slit. ^{555a} Round-cell infiltration is particularly marked beneath the epithelial layer, gradually shading off as the centre of the connective-tissue layer is reached. The vessels are dilated and full.

Symptoms.—When the mucous lining of the sphenoid becomes greatly affected from the general inflammation of the nasal mucosa, certain symptoms ordinarily not present even with a severe cold in the head manifest themselves.

The headache is more severe and becomes vaguely localized in the parietal and temporal regions, often radiating to one or both ears. Ocular symptoms, particularly tenderness of the eyeball, are often marked. Fever higher than usual with an ordinary coryza, sleeplessness, more or less dizziness and general malaise complete the chain of symptoms. The diagnosis is comparatively certain if these symptoms continue after the time one would reasonably expect those of an ordinary cold in the head to show signs of subsiding.

Diagnosis.—From a rhinological point of view, the diagnosis of acute empyema is seldom made, for the following reasons: The general nasal mucosa is in a state of acute inflammatory hypertrophy and the nasal cavities filled with secretion. Cleansing and shrinking with cocaine or adrenalin is only to be partially accomplished, owing to the extreme tenderness of the parts, as well as to the lowered efficiency of these medicaments reducing the swelling in acute processes sufficiently to obtain views of the sphenoethmoidal region.* Even should the sinus be sounded and cath-

⁵⁵⁵a. Goetjes Pathologisches Anatomie und Histologie der Keilbeinhöhle. Archiv. f. Laryng., Bd. 20, S. 129, 1908.

^{*} Coakley states: "We have never been able in acute cases, even after the most thorough contraction of the nasal mucosa, to get a view through the nose of pus issuing from the normal opening of the sphenoid sinus." The Sphenoid Sinus. Trans. Am. L., R. and O. Soe., p. 151, 1902.

eterized, it would be impossible to state with certainty whether pus was or was not present. The only reliable sign we have is the relief experienced by the patient after the catheterization and cleaning of the cavity.

The general symptoms, at least at the commencement of the attack, furnish no clue pointing toward any particular sinus, as they are identical with, or perhaps only a slight exaggeration of, those commonly associated with the ordinary acute coryza.

TREATMENT.—If after the acute stadium of a coryza the sphenoid is still found to be secreting purulent material with symptoms of retention, it will be necessary to further the outflow by keeping the drainage passages as patulous as possible. This is best accomplished by daily opening the space between the middle turbinate and septum with cocaine-adrenalin solution, and, if necessary, introducing a cannula and washing out the sinus. As a rule, the first procedure will suffice to bring about a cure in ten days to two weeks. Aspirin in x grain doses every three hours will greatly facilitate resolution. Only in rare cases of threatened complications is an operative enlargement of the ostium necessary.

CHRONIC INFLAMMATION.

ÆTIOLOGY.—The vast majority of acute inflammations within the sphenoid sinus recover either with or without direct treatment, but it must be remembered that following every attack there remains a greater predisposition for the sinus to become again involved at every fresh attack of coryza. Under these circumstances we must consider that successive attacks of acute inflammation play no inconsiderable rôle in the ætiology of the chronic form. Any anatomical irregularities, such as deviated septa or pathological products, as polyps or hypertrophies. which contribute towards partial occlusion of the spheno-ethmoidal fissure, must also be classed as predisposing factors.

Tuberculosis of the sphenoid is a rare condition but very occasionally has been found. 5555b

Pathology.—The changes seen in the mucosa during chronic inflammation depend upon the intensity of the pre-existing acute process. As a rule, regeneration has occurred in some parts, leaving islands of inflamed or degenerated mucous membrane. The areas of predilection for these polypoid swellings would seem

555b. Kernan: Tuberculosis of the Sphenoid Sinus. Laryngoscope, May, 1919.

to be in the region of the ostium and on the floor of the sinus. A peculiarity almost indigenous to this sinus is the tendency of the lining mucosa of the floor to become detached from the underlying bone, thereby predisposing to osseous involvement from the inflammatory products lying in direct apposition to the bony floor.

Microscopic Histo-pathology.—Unless the entire lining of the sinus is chronically affected, two conditions are usually found: (a) edematous and (b) sclerotic. The first represents a condition where the mucosa has but recently become infected or it has possessed sufficient regenerative power to partially combat the inflammatory process. The second, or sclerotic condition, represents an advanced stage of pathological degeneration of the mucous membrane. In certain cases the mucosa is enormously thickened and has a velvety consistency. This inflammatory hyperplasia is, for the most part, uniform, as it is extremely rare that one finds true pedunculated polyps springing from the mucosa of the sphenoid sinus, although occasionally they have been encountered. 556-557

Symptoms.—Perhaps no other sinus presents such a wide deviation in the subjective and objective symptoms as the chronically-diseased sphenoid. A chronic empyema of this cavity frequently exists without especial manifestations which would direct the attention of either the patient or examining physician to this portion of the cranium. On the other hand, sufferers from this disease have been so seriously affected as to seek relief from their misery with such extremes as suicide. 558 The subjective symptoms, therefore, would depend upon certain conditions, and these conditions are at once referable to, and largely dependent upon, the drainage of the sinus. We can, therefore, roughly divide the cases into: (1) those with free drainage and insignificant symptoms, and (2) those with intermittent or deficient drainage and striking symptoms.*

1. Those with Free Drainage: These are the cases which occupy not an inconsiderable proportion of those diagnosed in our dispensaries as rhinitis sicca, chronic rhinopharyngitis, postnasal catarrh, etc. The actual condition present is a low-grade form of inflammation in the mucosa of the sphenoid sinus, dis-

course of the disease.

^{556.} Zuckerkandl: Anatomie der Nase, Taf. 6, Fig. 1, 1892. 557. Kubo: Sur les Polypes Spheno-Choanaux. Archiv. Internat de Laryng., p. 390, 1913. 558. Schaeffer: Die Krankheiten der Keilbeinhöhlen. Heymann's Handbuch, S. 1186, 1900.

* Both of these conditions can, of course, occur in the same case during the natural

charging a thin, mucopurulent secretion which, by reason of sufficient drainage, is never confined under pressure within the sinus.

The most prominent symptoms in these cases are referred to the nasopharynx. The patients often complain of an almost constant postnasal discharge, which has a tendency to dry in the pharynx and is so difficult to dislodge that they are often required to use the finger for this purpose. The secretion has the consistency of pasty glue, and during the night forms into crusts. Discharge through the anterior nasal passages is scanty and often entirely absent, but occasionally, on violent blowing, some particles may be observed in the handkerchief.

Little occlusion or other sensations in the naris of the affected side are complained of by the patient; however, intermittent subjective cacosmia, which takes the form of either putrid or burned flesh, is often the cause of much discomfort. Headache, in the common meaning of the term, is absent; only occasionally is there a vague fulness behind the eyes, which tends to dull the faculty and create a condition of apathy.

Examination of the nose anteriorly gives little data upon which to base, or even to surmise a diagnosis. The nasopharyngoscope will often prove a valuable adjunct here, as with its use it is frequently possible to see purulent secretion issuing directly from the sphenoidal ostium (Plate 2b). On posterior rhinoscopy the choana is usually unnaturally moist, and there may be traces of crust formation, but it is in the pharynx that we obtain a key to the situation.

The mucosa of the posterior wall is either smooth and covered with a thin layer of dried secretion which gives to the parts a varnished aspect, or shows numerous crossed furrows between which the papilla are prominent. In either event, the condition is one that denotes inflammation due to the constant irritation from overflowing and drying secretion. The treatment of this condition is to thoroughly flush out the sinus and keep the ostium as patulous as possible. This may be accomplished by the use of the long-bladed Killian speculum, if no deviation of the septum towards the affected side is present. After thorough cocainization, particularly between the middle turbinate and septum, by means of pledgets of cotton gradually increased in size, the long blades of the speculum are passed between these two structures in the direction of the anterior sphenoidal wall until they meet with firm obstruction. The blades are gently but firmly sprung

apart, thus crowding the middle turbinate against the lateral wall of the nose and bringing into view a portion of the anterior wall of the sphenoid.

It requires considerable proficiency before much can be distinguished through the blades of this speculum, for the reason that only a very small slit at best is present and the reflected light must be carefully focused before it penetrates to the spheno-ethmoidal recess.

The nasal sound is now introduced, and, by gently feeling the sphenoidal wall, the point is made to penetrate the ostium into the sinus. A long cotton carrier saturated with the strong adrenalin-cocaine solution is introduced into the ostium and allowed to remain several minutes until the mucosa around the opening is shrunken, thereby enlarging the ostium. At this point it is an easy matter to introduce a cannula and flush out the sinus. This treatment should at first be continued daily, later less frequently until the diseased sinus mucosa no longer secretes.

The main difficulty with this treatment is the initial sounding of the ostium; however, once the anterior sphenoidal wall comes under our vision, the introduction of the sound into the sinus is only a matter of time and patience.

2. Those with Intermittent or Deficient Drainage: These are the cases in which both the subjective and objective symptoms are conspicuous.

Headache.—This is one of the most prominent, at the same time one of the most unreliable, symptoms connected with the disease. Its presence depends upon the pressure of the secretion or of swollen mucosa within the cavity, in contradistinction to the sense of fulness behind the eye which is due to mechanical pressure from the actual ædema of the parts from venous stasis. As the internal sinus pressure, except in extreme instances, is not constant, it naturally follows that the headache must occur in periodical attacks, the severity of which is dependent upon the degree and prolongation of the pressure of the contained secretion.

These attacks occur, as a rule, daily and last a varying length of time, from one to several hours, the patient being usually prostrated for the time being. When remission occurs it is seldom complete, as a dull, indefinable ache continues until the next paroxysm; in the severe cases it is this ache that reacts so upon the patient's nerves as to make every succeeding paroxysm of pain anticipated with the greatest dread.

The exact location of the head pains is impossible to determine, as it varies with different degrees of inflammation as with different individuals, and even in similar cases is not localized in any definite spot.⁵⁵⁹

Generally speaking, it begins on the vertex and radiates downward to the temples and sometimes into the mastoid region. Again, it may centre in the occipital region, extending into the muscles at the nape of the neck. The deep-seated pain is located behind the eyeballs, and, when severe, even embraces these structures. During the paroxysms or stage of retention the cephalalgia changes its character to an intense sickening throbbing, synchronous with the heart-beat. During the stage of quiescence it assumes more the character of a heavy pressure upon the top of the head. Indulgence in alcohol or tobacco, constipation, or any slight irregularity which would tend to cerebral congestion, exercises a marked influence on the severity of the pain. Dizziness and vertigo are often prominent, and manifest themselves on any sudden change of the position of the head, such as stooping, sudden turning or jarring.

Mental Symptoms.—As the sphenoid sinus lies in the closest relation to the base of the brain, certain cerebral manifestations appear as soon as pressure is established within the sinus. Inability to concentrate the mind, with extreme aversion to mental work, commonly ushers in this train of symptoms. As the disease progresses these manifestations become more and more marked. ⁵⁶¹ (See General Symptoms, page 72.)

Cacosmia is a frequent symptom, owing to the stagnation and putrefaction of secretion in the immediate proximity of the olfactory fissure. This symptom is more strongly marked during expiration through the nose than on inspiration. When the olfactory fissure is occluded through the hypertrophy of the middle turbinate, or polypoid excrescences, partial or complete anosmia sets in.

Secretion.—A history of postnasal discharge can always be elicited from the patient, and, indeed, this symptom, or some symptom directly connected with this cause, is not infrequently the principal source of the patient's complaint. The amount of the discharge

^{559.} Hinkel: Symptoms and Treatment of Chronic Empyema of the Sphenoid Sinus. Trans. Am. Lary. Assn., p. 93, 1902. 560. Skillern: Ein Fall von geschlossen Empyem, etc. Zeit. f. Lary., Bd. 1, S. 337, 1909. 561. Jonathan Wright: A Case of Isolated, Unilateral, Latent Empyema of the Sphenoid Sinus, with Delirium and Mental Symptoms. Operation and Recovery. Ann. Otol., Rhin. and Lary., Feb., p. 17, 1902.

is not so troublesome as its continuation, particularly during the morning hours. Its consistency may vary from a mucoid to a fætid purulent, but, as a rule, it is thickly mucopurulent, with a decided tendency to dry on the surface and cohere to the nasopharynx, lateral walls of pharynx, and sometimes the fornices of the larynx. If this occurs in a given case it will always be seen in the morning on arising.

Anteriorly little discharge escapes from the nose, as it would be obliged to pass through the narrow olfactory fissure in order to find its exit in this direction. Even violent blowing of the nose will not force it out anteriorly, though it succeed in dislodging the secretion from the spheno-ethmoidal region.

Sore throat is practically always present, being one of the cardinal symptoms, and, indeed, is often the first thing that calls the attention of the rhinologist to some postnasal disturbance. This pharyngitis is often unilateral, manifesting itself on the diseased side.

Hoarseness, and, in rare cases, intermittent aphonia, is occasionally met with, particularly in those cases in which the postnasal discharge is so profuse as to collect around the laryngeal structures. There the arytenoids become irritated, and, finally, chronically ædematous, causing interference with the function of the inter-arytenoidal muscles and, consequently, with the mobility of the cords. In all cases of vocal disturbances associated with nasal catarrh the sphenoid sinus and posterior ethmoidal cells should be thoroughly investigated.

Bronchial and gastric disturbances, also occurring concomitantly with this affection, have already been referred to. (See General Symptoms, page 69.) Tinnitus aurium, without perceptible diminution of hearing or changes in the aspect of the eardrum, associated with this disease are due to the reabsorption of toxins, causing incipient neuritis of the auditory nerve.

Ocular Symptoms.⁵⁶²—Scintillating scotoma is most frequently observed. Enlargement of the blind spot is almost pathognomonic for some disturbances in the posterior ethmoid or sphenoid sinuses. Exophthalmos, when present, is due to either (a) ædema of the orbital tissue from some obstruction to the returning venous circulation; (b) paralysis of the external ocular muscles from

^{562.} Schroeder: Ocular and Orbital Symptoms in Diseases of the Sphenoidal Cavity. Archives of Otology, p. 277, 1907.

toxæmia, or (c) retrobulbar swelling due to extension of the purulent process. These may also occur in combination.

Objective Symptoms.—Anterior rhinoscopy: The nose presents a totally different picture than that encountered with acute inflammation. On superficial inspection no striking changes are for the moment visible, but on careful examination several pathological conditions will be brought to light. On directing the attention to the olfactory fissure, it will be noted the mucosa in this region is distinctly hyperplastic. The classical symptom of purulent secretion exuding between the middle turbinate and septum. thus occluding the olfactory fissure, is not always present, but is sometimes represented by a small crust in this locality. On removing this crust with a cotton mop a more or less purulent secretion will be seen beneath, which will reappear on wiping away. If the turbinate is so hypertrophied that it presses tightly against the septum, this symptom will be entirely lacking, for under these circumstances the secretion, finding no anterior outlet, will be directed backward into the choana with the main body. Only in exceptional cases, where the olfactory fissure is abnormally wide, do we meet with free pus flowing out and down along the side of the septum to the floor of the nose.

Hyperplasia of the septal and middle turbinate mucosa is always marked when the secretion finds its way in this direction. Sometimes the hyperplasia follows a direct course towards the anterior sphenoidal wall. Occasionally the mucosa of the septum opposite the anterior end of the middle turbinate is so swollen as to give one the impression that a localized abscess existed. This hyperplasia is due to the fact that the secretion from the sinus dries on this portion of the septum, causing continued irritation to the underlying mucosa.

Posterior Rhinoscopy: As the secretion must escape through the choana, we would naturally seek, in this locality, for some trace of its existence. At this point I must state that in my experience I have rarely seen the nasopharynx filled with free pus and crusts, as has been so often described in text-books. Only in rare instances has this been noted, and never in the profusion so commonly believed. Occasionally, particularly in the morning, one can observe isolated crusts of varying size in the nasopharynx, particularly on the posterior wall. On removal these appear to have been floating

^{563.} Tilley: The Symptoms, Diagnosis and Treatment of Chronic Suppuration in the Sphenoidal Sinus. Brit. Med. Journ., vol. 2, p. 1198, 1905.

on a layer of pus. When this condition is present it is almost pathognomonic of posterior sinus disease. The average case at the time of examination shows a slight mucopurulent or purulent line coming down over the posterior end of the middle turbinate. As for the vault being filled with crusts, this has never come under my notice. Occasionally pus will accumulate in such a manner as to give one the impression that suppurative inflammation has occurred in the pharyngeal tonsil.

The greatest accumulation is present in the morning, directly on arising, as during the night the secretion has a better chance to leave the sinus on account of the lowered position of the ostium.

Changes are invariably present on the posterior and often the lateral pharyngeal walls. Pharyngitis sicca is perhaps the most common, the following variety being pathognomonic of sinus disease. The posterior wall of the pharynx is dry and smooth, having an appearance as though covered with a thin coat of shellac. The condition seems to be intensified as it disappears upward behind the uvula, while there is a gradual shading off into comparatively healthy mucous membrane as it descends toward the larynx. This is readily explained when we consider that the secretion comes from above and, being hawked out, but a comparatively small quantity descends below the pharyngeal orifice.

Another form of pharyngeal inflammation, which is also pathognomonic, is known as pharyngitis lateralis. In this variety the mucosa at the junction of the posterior and lateral walls shows a marked hypertrophy, being hyperæmic and swollen so that it has the appearance of a raised tract about half the size of an ordinary lead-pencil, situated on the diseased side. It is along this tract that the secretion finds its way into the throat. Free purulent secretion in the choana and throat is more often missed than met with; therefore, its absence proves nothing, so far as chronic sinusitis is concerned. A symptom which is sometimes of import is a foul smell to the breath. This is most perceptible to the examining physician and does not resemble any other nasal condition. It is a sweetish, fætid odor, and when present is pathognomonic of purulent sinus affection.

Diagnosis.—Let us suppose we had a case that presented certain symptoms (excessive postnasal discharge, parietal and occipital headaches, and purulent secretion in olfactory fissure) which led us to suspect disease of the sphenoid sinus. What course do we pursue in order to arrive at a positive diagnosis? For this purpose one and only one condition confronts us,

namely, we must prove that the purulent discharge not only issues from, but is secreted by, the mucosa of the sphenoid sinus. As the pus usually makes its appearance anteriorly between the middle turbinate and septum, let us first apply our investigations to this region. Before attempting any manipulations we must thoroughly apply the strong cocaine-adrenalin solution, not only for its anæsthetic qualities, but also in order to gain as much room as possible. After anæsthetization is complete the naris is thoroughly cleansed with a warm salt solution. Remembering now the cardinal principle that pus must shortly reappear after being removed if coming from a reservoir or sinus, we take a cotton mop and gently cleanse the olfactory fissure. If the secretion has formed from a localized inflammation of the mucosa it will not reappear.

During the waning of an acute cold, pus is often seen in the olfactory fissure.

Let us suppose that it reappeared in the same position, our next step is to follow the flow to its origin. The extreme narrowness of the olfactory fissure prevents this; therefore, we must endeavor to artificially dilate the parts until the sphenoidal ostium is brought into view. The mucosa of the middle turbinate and septum is exquisitely sensitive; therefore, much care and patience will be expended before this is finally accomplished. We begin by introducing a small cotton mop saturated with cocaine-adrenalin between the middle turbinate and septum, forcing it back until some resistance is felt. This is allowed to remain a few moments in situ, then removed and a large one inserted, the procedure being continued until the mop passes back and rests against the anterior sphenoidal wall.

Thus we not only anæsthetize the parts, but cause a slight dilation as well. The long-bladed Killian speculum is now introduced until the ends are in approximation with the spheno-ethmoidal fissure and the blades gently sprung apart. If this manipulation has been properly accomplished, no blood will be seen between the blades; if, however, the tips have lacerated the mucosa of the anterior sphenoidal wall, the entire field will be swimming in blood, making further examination difficult, not to say unavailing. Supposing the introduction of the speculum has been successfully accomplished, we are enabled to see a very small portion of the anterior wall of the sphenoid under reflected light. Only in exceptional cases does the ostium come under our vision, on account of its anatomical situation in the spheno-eth-

moidal recess; however, an attempt should be made to find it by first cleansing the anterior wall with the cotton mop and, if still invisible, by resorting to the sound.

The sound having been introduced in the usual manner (for technique see page 382), on withdrawing it we should note whether pus follows or any trace is present on the tip of the instrument. As a negative finding proves nothing, in order to ascertain whether pathological secretion is actually within the sinus it is necessary to introduce a catheter and, if the ostium be visible, forcibly blow air into the cavity, otherwise flush out the interior with normal salt solution. If pus appears on either of these procedures our diagnosis is made. (See Differential Diagnosis, page 384.)

Grayson ⁵⁶³a does not lay great stress on finding the ostium for purposes of diagnosis. When it is suspected that the sinus contains pus he uses a small cone-shaped burr on the end of a long shank and makes an opening in the anterior sphenoidal wall at the most favorable locality. (See p. 384.)

Cases in which it is impossible to obtain a view of the anterior sphenoidal wall.—In more than 50 per cent. of the cases anatomical peculiarities, such as deviated septum, abnormally narrow nose, and enlarged middle tu binate, are present which absolutely prevent the application of the long-bladed Killian speculum. Sounding followed by lavage, depending upon the sense of touch, is seldom successful, and when effectively accomplished is most unsatisfactory, for the following reasons: We do not know that purulent secretion is in the sinus, but depend upon the returning flow from the syringe to contain particles of pus. As a matter of fact, unless there is a considerable quantity of thick, purulent secretion present, little evidence will be seen with the returning fluid, as the sinus lies at such a distance from the nasal orifice that most of the pus will be arrested in the various interstices of the posterior ethmoidal region and in the nasopharynx. Under such circumstances, but one course lies open to us, and that is to lay bare the anterior sphenoidal wall a procedure which will necessitate the removal of some of the intranasal structures. In the majority of instances this will mean resection of the posterior half of the middle turbinate or resection of a deviated septum, or both, as the case may be. In order to arrive at a definite diagnosis we are perfectly justified in these procedures, as in the event of disease being present a step in the therapy has already been applied, while, should the parts be found healthy, no particular damage has been done.

⁵⁶³a. Grayson: The Exploratory Opening of the Sphenoid Sinus. Penna. Medical Journal, p. 558, April, 1913.

MUCOCELE.

This condition occurs but rarely, as only nine cases have been reported up to the present. It is always associated with some inflammation in the spheno-ethmoidal region (usually posterior ethmoditis), which also accounts for its origin, the sphenoidal ostium being first closed by the spread of the neighboring inflammation.

The disease begins insidiously and runs a chronic course with mild symptoms which only become significant after the mucocele has attained some considerable size. The symptoms, when present are those referable to the eye such as beginning disturbances of vision from pressure with or without exophthalmos, those to the nose such as occlusion to respiration on affected side; very rarely deformity and displacement and those to the head as headache and dizziness on stooping or exertion. These symptoms are rarely present together, at least in the early stages, but as a rule are limited to a single phase as in one case there will be no occular disturbance, in another the headache will be absent, while in the third, nasal manifestations will be lacking.

The early diagnosis is on this account, difficult even the X-ray plates, on account of the rarification of the osseous walls, being difficult to properly interpret. A complaint of intranasal tension of indefinable character is highly significant and of great diagnostic value.

Treatment consists in opening the cavity at the earliest possible moment. This will not only give relief, as far as the actual symptoms are concerned, but also by lifting the pressure from the eye, remove the cause of the gradual diminution in the vision. The sight, however, will rarely return even in those comparatively recent cases and never after a few months duration of constantly increasing pressure upon the optic nerve.

Sounding the Sphenoid Sinus.

In the normal nose it is difficult to sound this sinus, for the following reasons: 1. The posterior half of the middle turbinate completely hides the anterior sphenoidal wall from view. 2. The

⁵⁶³b. Van der Hoeve: Mucocele of the Sinus Sphenoidalis. Acta Oto-Laryngologica, vol. 2, p. 505, 1921. 563c. Rhese: Ueber Keilaeinhöhlen Mukozele. Zeit. f. Ohrenhk., Bd. 64, A 169, 1912.

spheno-ethmoidal recess being a variable structure, the ostium has no constant place of situation. 3. The parts are exquisitely sensitive and do not bear well the various manipulations of the sound. Under certain conditions, however, this manœuvre may be accomplished even though the ostium is not visible. Naturally, the most favorable conditions for sounding are: (1) when the middle turbinate lies closely unrolled against the lateral nasal wall; (2) when a deviation of the septum occurs toward the opposite side.

TECHNIC OF SOUNDING.

Before attempting to introduce the sound in the spheno-ethmoidal region it is always advisable to cocainize the parts. If there is sufficient space between the middle turbinate and septum this can be accomplished by means of a cotton carrier saturated with a 20 per cent. cocaine solution; if not, a 2 per cent. spray may be used. A fine, flexible, graduated sound with measurements at 7, 9 and 11 cm. from the tip is now introduced into the nose between the septum and middle turbinate, crossing the later structure exactly at its centre, and carried backward until it is arrested by coming in contact with the anterior sphenoidal wall.

The most important step of this manipulation is to cross the middle turbinate at a point corresponding to its centre. If the sound is carried too far forward the lamina cribrosa will be touched, while if it is directed too far backward the point will come out with the choana.

The ostium of the sinus is now sought for by gently probing in all places accessible to the point of the sound, using as little force as possible, as the anterior wall is extremely thin in this locality and may easily be broken into—an accident to be carefully avoided unless it is unmistakable that the sinus is diseased.

Much has been said regarding the danger of perforating the cribriform plate during this manœuvre. This is more apparent than real, for that structure lies too far forward and the posterior portion of the roof of the olfactory fissure is quite thick at its junction with the sphenoid sinus and does not readily yield to an instrument as delicate as a probe. Indeed, I have intentionally endeavored to puncture this plate on numerous cadavers, but have failed in every instance, the sound bending before infraction of the bone was accomplished.

In the majority of instances this will fail to find the opening, as the sound, being straight, cannot penetrate into the depths of the spheno-ethmoidal recess where the ostium is probably situated. Under these circumstances it will be necessary to entirely withdraw the instrument from the nose and bend the tip slightly outward and downward: outward in order to penetrate the recess, downward

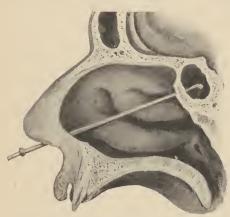

Fig. 232.—Sounding the sphenoid sinus. In this instance the ostium is situated much lower on the anterior wall than is usually the case.

as the ostium is usually situated below the junction of the roof and anterior sinus wall. The sound is again introduced and the ostium sought for by probing with the new carved tip. Sometimes this will succeed, sometimes fail. How do we then know that the point of the sound is actually within the There is where the sinus? measurements on the sound have their importance. The distance from the anterior in-

ferior nasal spine to the anterior wall of the sphenoid is 7-8 cm. (Fig. 232). 564-565 Even in the largest heads these measurements are rarely exceeded.* The first notch on the sound represents 7 cm. If the sound does not enter beyond this mark it is doubtful if one is beyond the anterior sinus wall. If, however, this mark is exceeded, the sound disappearing to the second notch, we are either in the sphenoid sinus or a sphenoid-ethmoidal cell, provided the direction across the cavity has been true.

It sometimes occurs that the sound penetrates up to and even past the 11 cm. notch after the tip has passed through the ostium. Under these circumstannees we at once know that the sinus extends far backward on that side.

Unfortunately, in the majority of cases our attempts at sounding will prove futile under the usual conditions, for not only lrave we the normal difficulties to contend with, but also those resulting from inflammation (hypertrophies, polyps, and crusts). Killian speculum may be used to partially overcome these difficul-

^{564.} Schaffer (402), S. 906. 565. Hansberg: Die Sondierung der Nebenhöhlen der Nase (Keilbeinhöhle). Monat. f. Ohrenhk., S. 50, 1890.
*The distance between these two points rarely exceeds 8 cm.; indeed if one has passed a sound in this direction 8 cm. in small heads and 9 cm. in large heads, measuring from the anterior inferior nasal spine, the ostium of the sphenoid sinus is almost certain to have been penetrated.

ties, but, as with the frontal sinus, it will probably be indicated to remove a portion of the middle turbinate; while with the sphenoid it will be the posterior half of this body. The object of sounding



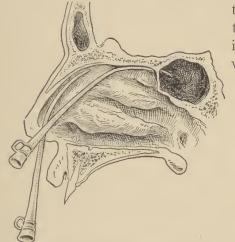

this sinus is to ascertain the location of the ostium and be able to introduce a catheter, aspirate, or wash out as desired.

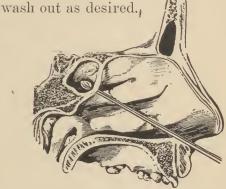

Fig. 233.—Jacob's method of sounding and catheterizing the sphenoid sinus.

Fig. 233a.—Grayson's method of opening the sphenoid sinus with a hand burr.

In difficult cases, particularly when hypertrophies and polyps obstruct the view but are passable to the sound, the nasopharyngoscope can often be conveniently used. It is first passed through the inferior nasal passage and the anterior sphenoidal wall inspected. Keeping the eye to the instrument, the sound is passed above it until the end is seen through the scope to strike the anterior wall. Manipulation of the sound is made under guidance of the scope until the tip is observed to penetrate the ostium into the sinus cavity.

Hand-Burr: The idea of this instrument was conceived by Grayson^{565a} for the purpose of making an exploratory opening into the sinus which can also be utilized for therapeutic purposes. The perforation is made as close as possible to the angle of junction of its floor with its internal wall (Fig. 233a) and is 2 mm. in diameter, a size claimed to be quite sufficient to permit the escape of any fluid from within the sinus or the introduction of the jaw of a biting forceps for the purpose of enlarging the breach. He contends that the opening is perfectly situated for drainage and one through which the cavity can be thoroughly cleansed, and also advocates beginning the radical operation at this point.

Advantages.—Anatomic: All things being considered, it attacks that portion of the sinus wall most available to instrumentation. It is easy to accomplish as far as the actual manipulations are con-

⁵⁶⁵a. Grayson: The Exploratory Opening of the Sphenoid Sinus, Laryngoscope, p. 65, 1915.

cerned. It can be applied when the anterior face of the sinus is difficult of access.

Disadvantages.—Anatomic: The thickness of the sinus wall as well as the hypertrophy of the diseased lining mucosa may prevent reliable conclusions from being drawn as the pathologic state of the interior. Even if the sinus contained large quantities of pus, the opening is so small that during lavage such a slight amount would be brought out at once that it would be lost in the interstices of the posterior nares before it appeared in the pus basin. Another factor: the burr is so short and dull that it enters so slowly as to easily lift up the thickening mucosa from the underlying bone, thus causing the attempts to irrigate abortive. Accepting, however, that the exploration had been successful and pus had been found, the opening is too small to permit sufficient drainage or effective treatment, which are made more difficult by the tendency of the wound to close, which it does, as Grayson admits, in twenty-four hours.

As a starting point for the radical operation, such a small opening (2 mm.) particularly when the bone is thick, as it is so prone to be in this particular locality, offers but a poor hold for any sphenoid forceps except possibly the Faraci, which one would hesitate to use on account of the grave risk of breaking the point off in the sinus.

DIFFERENTIAL DIAGNOSIS.—Owing to the manifold and curious symptoms that occur during the course of a chronic purulent inflammation of the sphenoid sinus this disease often remains undiagnosed, being confused with some condition associated with the throat, bronchi, or even the general system (anæmia, neurasthenia, etc.). In these doubtful cases one local symptom, when elicited, is the keynote to the situation, *i.e.*, the postnasal discharge. Unfortunately, one is obliged to rely largely upon the description of the patient as to the amount and character of the discharge, but, should this symptom be complained of, it must be followed up to the end in order to determine the exact source.

A chronic postnasal discharge, other things being equal,⁵⁶⁶ results usually from: 1. Inflammation of the sphenoidal mucosa.

2. Inflammation of the posterior ethmoidal labyrinth. 3. Combined inflammation of both sphenoid and ethmoid. 4. Purulent inflammation of the nasopharynx (adenoids, lues, tuberculosis, etc.). Let us suppose a patient presented himself with subjective symptoms of posterior ethmoidal or sphenoidal suppuration with a postnasal discharge which we are able to trace to the spheno-

^{566.} Empyema of the sinuses of the first series, in which the purulent discharge finds its way backward into the choana, is, of course, not taken into consideration.

ethmoidal region. Posterior rhinoscopy shows us that the source is not in the nasopharynx, but somewhere above, as the purulent secretion appears to be coming down over the posterior end of the middle turbinate. Anterior rhinoscopy, even after the removal of a portion or all of the middle turbinate, only shows us that pus is present in the spheno-ethmoidal region, but not particularly located in any individual sinus. As with the maxillary in the anterior sinuses, in this instance we first turn our attention to the sphenoid. Our first thought is, of course, to find the ostium or, in certain cases where this is impossible, to break in the anterior wall with a dull curette. If, however, the ostium is seen, the anterior wall is wiped off with a cotton pledget and the parts again inspected. Suppose we are still unable to find any pus around the sinus orifice.

This may be either due to the thick consistency of the pus, the small size of the ostium, or to the fact that no secretion is present within the sinus. Under any circumstances our next procedure is to introduce a small cotton pledget saturated with cocaine-adrenalin solution within the ostium and allow it to remain several minutes.

We now cause the patient to bend the head over so that the chin rests upon the chest and remain a few moments in that position. After a varying length of time (two to five minutes) the spheno-ethmoidal space is again examined, and if any pathological secretion is in the sinus it will be seen exuding from the enlarged ostium. Does this finding warrant the diagnosis of sphenoidal empyema? No, as we are not certain that the pus did not trickle in from the posterior ethmoidal cells.

As a matter of fact this possibility is largely exaggerated, for in the vast majority of instances where pus is seen exuding from the sphenoidal ostium, particularly under pulsation, the mucosa of the sphenoid is responsible for the secretion.

Accepting, then, the possibility of a sphenoidal sinusitis, how can one differentiate from which region the purulent secretion occurs? In order to accomplish this with a more or less degree of certainty, it is necessary to cleanse the sphenoid as well as the entire postnasal space, so that no secretion is visible in either anterior or posterior rhinoscopy. After this has been done, the patient should either lie on the back or in a sitting position, leaning the head backward until the eyes point toward the ceiling, and keep the position for some minutes.

The rationale of this manœuvre is to place the parts in such a position as to favor the drainage of secretion from the posterior ethmoidal cells into the sphenoethmoidal fissure. A glance at Fig. 26 will at once make this apparent.

^{567.} In the experience of Rhese (Entzündungen der Siebb. und der Keilbeinhöhle, Arch. f. Lary., Bd. 24, S. 426, 1911) empyema of ethmoid coëxisted with Sphenoid empyema in 663 per cent. of all cases.

The patient is again examined, using the long Killian speculum if necessary, and if secretion is seen in the vicinity of the sphenoidal wall where it was absent immediately before, we can safely assume that it has its origin in the posterior ethnoidal cells, as it would have been impossible for the mucosa of the sphenoid to have secreted such a quantity in so short a space of time. A negative result is not necessarily of value, as the cells may be empty at the time of examination.

Let us suppose, then, that we found purulent secretion not only in the sphenoid sinus, but externally to it as well. What are the possible conditions that can confront us? 1. An empyema of the posterior ethmoidal labyrinth and sphenoid sinus. 2. An empyema of the posterior ethmoidal labyrinth in which there has been a seepage of pus into a healthy sphenoid sinus.

What means have we at hand to differentiate between these two conditions? To accomplish this successfully it is absolutely necessary that we have a free view into the spheno-ethmoidal space; at least, that the sphenoidal ostium is freely visible. This being the case, after thorough lavage and cleansing of this region, including the sphenoid cavity, a pledget of cotton or gauze is introduced into the ostium of the sphenoid, making it inpervious to the passage of secretion, and further examination deferred until the following day. On the return of the patient he is closely questioned whether any unnatural or severe headache or other cranial symptoms have developed in the interim.

The structures lying anteriorly to the sphenoid are thoroughly contracted with cocaine and adrenalin in order to obtain the best possible view of the deeper regions, care being taken not to disturb in any way the plug introduced the previous day. Close examination of the spheno-ethmoidal region will now show one or two things: either pus is absent or it is present, covering the external surface of the plug. A positive diagnosis is now possible. If pus is present, the posterior ethmoid cells are diseased and have thrown off the secretion which covers the anterior wall of the sphenoid.* To discover whether the sphenoid shares in the inflammation with the posterior ethmoid cells is now a simple matter. After cleansing the posterior nares of all crusts and purulent secretion, the utmost care being taken not to disturb the location of the plug, under direct vision the cotton is seized with

^{*}If any doubt exists as to whether leakage occurred through the cotton plug, this manipulation may be repeated.

the forceps and quickly removed, noting instantly whether secretion of any kind escapes with its withdrawal.

If the ostium appears clean and the sinus cavity is found to be dry and empty, we can exclude the sphenoid from any participation in the affection. If, however, pus appears welling from the ostium, we are certain that it was secreted within the cavity, and, consequently, disease is present in the sinus. Under these circumstances the diagnosis would be combined posterior ethmoidal and sphenoidal sinusitis.

EMPYEMA OF A SPHENO-ETHMOIDAL CELL.

The occurrence of such a condition would be most confusing, for one would encounter pus coming from above the normal ostium of the sphenoid. Such a case would probably remain unrecognized as such until operation disclosed an apparently horizontal partition dividing the sphenoidal sinus into a superior and inferior compartment.

EMPYEMA OF THE POSTERIOR HALF OF A DOUBLE MAXILLARY SINUS.

Recollecting that the ostium of the posterior half of a double maxillary sinus finds itself in the superior nasal passage, an empyema affecting such a cavity could early be confused with sphenoidal disease. Hajek (p. 364) mentions such a case, and was only after many days with the greatest difficulty, able to make a correct diagnosis. This was accomplished by tamponing the sphenoid and sounding the posterior ethmoid cells, thereby assuring himself of their healthy condition. The sound was then passed into the ostium of the posterior half of maxillary sinus. This cavity was later opened through the socket of the second molar tooth.

Prognosis.—If once the mucosa of the sphenoid sinus becomes chronically diseased it is very doubtful if spontaneous regeneration ever occurs, even though naturally favorable conditions supervene. There is no doubt, however, that it may at times become so latent as to give even the patient the impression that a cure has resulted. This period of latency may last until some unfavorable condition arises (exposure to wet feet, change in the weather, etc.), when the inflammation again breaks forth with renewed vigor. So long as there is free drainage existing little danger to life, or even of complications, exists, but as soon as any interference to the free outflow of the secretion manifests itself, at that moment we have an etiological factor for serious consequences.

The formation of these obstructions can almost be designated as autogenetic, for, while the anterior sphenoidal wall exhibits a marked tendency to osteoporosis with enlargement of the natural ostium during the course of a chronic infection, the mucous membrane, of the sinus and spheno-ethmoidal fissure by reason of the

constant irritation of the escaping pus, becomes distinctly hypertrophic. On account of the narrowness of the spheno-ethmoidal fissure these hypertrophies can present a serious obstacle to the escape of the continually-forming secretion within the sinus. Stagnation of the secretion, even though only partial, seems to heighten the virulence of the infection. Whether this is due to an actual increase in the virulence of the organism or to a decrease in the resisting power of the sinus mucosa is a debatable matter. In all probability, both of these factors act in common.

If the ostium be of sufficient calibre to insure the free outflow of any secretion which may form, the patient may go for months, and even years, without any other disturbance than that which naturally follows the escape of more or less purulent or mucopurulent discharge into the nasopharynx. This is well illustrated in those cases which have undergone operation. It is notable to remark the frequency with which operated patients become reinfected without exhibiting the primary subjective symptoms (headache and mental disturbances) incident to the disease. Reviewing these facts, we can state that prognosis of chronic sphenoidal suppuration is good, so far as life is concerned, provided that the drainage passages be kept patulous. The prognosis for cure is good if an opening of sufficient size is made in the anterior wall of the sinus that will enable one to reach all portions of the diseased mucosa, but the proneness of the lining mucosa to constant, reinfection is a probability which must not be overlooked.

Complications.—Owing to the deep lying situation of the sphenoid sinuses and their intimate relation to the base of the brain, cavernous sinus, and the optic chiasm and nerve-trunk (Fig. 35), complications embracing these structures as a result of prolonged or virulent inflammation of the sinus mucosa are more frequently observed than with the other sinuses.

Several causes may be ascribed as responsible for their occurrence, as: a. intimate anatomical relation of the walls of the sinus to these structures. b. The hidden position of the sinus causing the disease to be unrecognized. c. The defects and dehiscences in the bony walls, thus bringing the sinus mucosa in direct contact with intracranial structures.

Chief among these, and, indeed, almost peculiar to this cavity, are thrombosis of the cavernous sinus and affections directly implicating the optic nerve (retrobulbar).^{567a-b}

RETROBULBAR NEURITIS

This affection constitutes the most common occular complication one meets with resulting from sphenoid sinusitis. The usual history of such a case is a gradual diminution of vision most frequently on one side which is progressive and unless checked, results in complete blindness.

Etiology. The process was formerly attributed to direct pressure on the optic nerve lying in close proximity to the sinus, in other words, due to an extention of the inflammation from the sinuses to the optic nerve but recovery so often rapidly followed the evacuation of the pus or simple aëration of the sinus, that it would point to a toxic neuritis being the cause rather than to a purely inflammatory condition resulting from direct extention by continuity. However, the following conditions may be concerned:

1. Direct spreading of the infection from the sinus mucosa to the sheath of the optic nerve.

2. Toxemia from infection in the sinuses.

3. Hyperplasia beginning in the sinus mucosa.

White 5075 believes the hyperplasia more a predisposing factor than the principal etiologic condition and that poor ventilation and faulty drainage appear to be the more important factors. I agree with this postulation in the main although one must always admit the presence of some sort of an infection. The most prominent symptom is of course loss of vision but neither its onset, progress or degree of intensity, shows uniformity which could be considered characteristic; however, when an inflammatory process attacks that portion of the optic nerve which is contained in the optic foramen, the symptoms are more or less definite. These consist of foggy vision affecting one eye rapidly progressing until complete blindness supervenes. 567b

Pain may or may not be present at the onset depending very largely upon the amount of pressure exerted and not so much on the toxicity but during the course of the disease it frequently manifests itself, often characterized by its severity, particularly in the fulminating type of the disease.

Examination will frequently reveal infection and even free pus in the sphenoethmoidal region but this is just as frequently absent as present. It is often possible to note pathological changes only after careful and minute examination with the naso-pharyngoscope and even then ofttimes but a hyperplastic condition of the sinus mucosa is discovered. It must be remembered that an advanced hyperplasia of the ethmoid proper may be present without the slightest involvement of the middle turbinate, therefore, this structure should unhesitatingly be sacrificed in order to bring the spheno-ethmoidal region under observation.

567a. Bell, G. H.: Case of bilateral papilledema due to empyema of sphenoid and ethmoid sinuses. Operation and recovery. Arch. Ophthalmol. July, 1918. 567b. White: Accessory Sinus Blindness. Differential Diagnosis and Operative Technic. Laryngoscope, p. 579, August, 1921. 567c. White: Retrobulbar neuritis from posterior accessory sinus disease. Ann. Otol., Rhin. and Laryng., Sept. 1919, p. 793. 567d. Vail: Monocular Retrobulbar Optic Neuritis from Hyperplasia of the Ethmoid Bone. Trans. Am. Acad. of Ophthalmology and Oto-Laryng; p. 431, 1917 and 1918. 567e. White: The Diagnosis and Prognosis of loss of vision from accessory sinus disease. Journ. Am. Med., May 29, 1920. 567f. Caldwell: Diseases of the pneumatic sinuses of the nose and their relation to certain affections of the eye. Medical Record, p. 1893. 567g. Schimer: Optic nerve affections due to ethmoiditis. Am. Med., p. 424, 1910. 567h. Risley: Optic neuritis associated with disease of the sinuses accessory to the nose. Journ. of Nervous and Mental Diseases, p. 270, 1909. 567i. Stark: Retrobulbar Neuritis Secondary to Diseases of the Nasal Sinuses. Journ. A.M.A., vol. 77, No. 9, 1922. 567j. White: Aëration of the Posterior Accessory Sinuses in Acute optic neuritis. Laryng., p. 382, 1922. 567k. Husik reports a remarkable case in a boy 7 years old who suddenly became totally blind. The sphenoids were immediately opened and vision returned to normal in a few weeks. Laryngoscope, p. 874, 1922.

Beginning pallor of the fundus or undue congestion constitutes an immediate indication for operative intervention for the purpose of relieving these conditions which of course are only fore-runners to the loss of sight.

Treatment. These symptoms should be met with prompt and energetic treatment at their earliest onset. Every hour of delay will mean that much permanent diminution in the vision of the patient. Hold while improvement always follows the operation during the early stages, a certain amount of permanent impairment of the vision is always taking place during the progress of the process owing to the destruction of the fibres of the optic nerve. The longer this process is permitted to continue, just that much less vision we must expect after operation and full recovery of the patient. We are very much in the same position as we were with the frontal sinus. Just as removal of the anterior end of the middle turbinate was indicated to give operation and drainage, now we are called upon to remove those structures obstructing free access to the anterior sphenoidal wall, namely, the posterior end of the middle turbinate and the posterior ethmoid cells. In this way not only is the source of the infection reached but the bleeding incident to the operation depletes the neighboring parts and relieves the congestion and pressure around the optic nerve.

In cases operated upon within three weeks, improvement can be confidently expected even up to normal vision; while those in which the operation is delayed beyond two months, the improvement is usually so slight as to be almost neglible. 5676 The earlier the operation, the better the chance of return of vision to normal, and the earlier improvement should manifest itself and once having set in, may continue to show progress for months after the operation.

To bear out the importance of early surgical interference, numerous cases of optic atrophy resulting from delayed surgical intervention in which the vision would have been saved have been recorded. 5676,567f I do not know of a more insistent indication for immediate operative interference than the appearance of an incipient retrobulbar neuritis.

THROMBOSIS OF THE CAVERNOUS SINUS.

On account of the normal anatomical position of this venous sinus against the lateral walls of the sphenoid cavities, the former may readily become infected through the bony walls, either by direct extension of the pathological process through the canaliculi (lymph) or by means of the perforating veinlets. The mucosa of the sinus may become loosened from the underlying bone and infection take place without the mucous membrane becoming much involved.

Process of Infection-Mechanism.⁵⁶⁸—After the inflammatory process has penetrated the sphenoidal walls, septic infiltration of the venous walls occurs with the production of an endophlebitis, which predisposes to coagulation of the blood along the line of inflammation. The clot formed by this coagulation accumulates layer by layer until the lumen of the vein at this point is partially or completely obliterated with a corresponding stagnation of the circulation. Pathological changes now take place in the thrombus. At first fibrous degeneration sets in with adherence to the walls of the vessel. If the infection is virulent the clot soon breaks down in a semi-purulent mass, at first in the centre, gradually spreading to the extremities. The thrombus being now soft and pliable, small portions are being continually thrown

^{568.} St. Clair Thomson: Cerebral and Ophthalmic Complications in Sphenoidal Sinusitis. British Med. Journ., vol. 2, p. 768, 1906.

off into the circulation at the distal end of the clot which cause thrombi in other veins. Various forms of meningitis, as well as brain abscess, metastatic abscess and infarcts in the lungs appear to be common sequelæ of this affection when the patient's life is prolonged.

Symptoms. 569—The onset is similar to that of meningitis: rapid pulse, profuse perspiration and pyæmic temperature. Pain is usually present, referable to the affected side of the head and behind the ear. Any form of cerebral symptoms may be present, from delirium to coma, although a condition of stupor from which the patient may be aroused seems to be the rule.

Ophthalmic Manifestations.—These are always prominent, and by their early appearance (six to sixteen days after the onset) are almost characteristic of the affection. The first symptom to be noted is ædema of the lids and the lower part of the frontal region on the affected side, which gradually spreads until the opposite side is also involved.

Exophthalmos gradually begins to make its appearance with impairment of the ocular movements. The visual changes do not appear to be characteristic, as there may be little or no impairment of sight, 570 or, on the other hand, intermediate stages to total blindness; 571 however, little reliance can be placed on these tests, as the mental condition of the patient is such as to preclude the possibility of obtaining satisfactory answers.

The pupillary reactions become sluggish, and, if the patient continues to live, purulent infection with ulceration of the conjunctiva results. During these local changes aggravation of the general condition is occurring, which finally results in delirium, coma, and death.

Meningitis.—This is even more frequently observed than thrombosis as a complication of sinusitis. The infection spreads directly by contiguity through the mucosa and bone to dura and meninges. It is often possible to determine macroscopically that portion of the bony wall through which the infection found its passage. When the infection follows the course of the communicating venæ perforantes causing a thrombo-phlebitis, pathological changes in the bony walls are not apparent.

DURAL ABSCESS.

Circumscribed abscess of the dura due to sphenoiditis is exceedingly rare as meningitis is the usual form of meningial compli-

^{569.} St. Clair Thomson: The Causes and Symptoms of Thrombosis of the Cavernous Sinus. The Ophthalmic Review, p. 293, 1908. 570. Jessop: Infective Thrombosis Involving Cavernous Sinus. Trans. Ophth. Soc., United Kingdom, vol. 23, p. 184, 1903. 571. Reber: Differential Diagnosis of the Orbital Conditions Caused by Sinusitis, Including the Report of a Case of Thrombosis of the Cavernous Sinus. Penna. Med. Journ., p. 790, 1910. 571a. Leegaard: Intracranial Complications arising from the sinus Sphenoidalis. Anna. Otol., Rhin. and Laryng. March, p. 48, 1919. 571b. Brawley: Case of Subdural abscess Secondary to Sphenoid Infection. Ann. Otol., Rhin. and Laryn, p. 788, Sept., 1921.

cation. Even in the event of its presence in the diagnosis of abscess is rarely made except at the autopsy. One case, however, has been reported which was operated upon through the posterior sphenoidal wall intra-nasally with complete recovery.^{571b}

TREATMENT.

It depends considerably upon what intranasal measures have been adopted to make the diagnosis as to what form of treatment



Fig. 234.—Position of the hands of patient and surgeon in irrigating the sphenoid sinus.

will be instituted; thus, if it has been necessary to resect a portion of the middle turbinate and enlarge the sphenoidal ostium before disease in this sinus was discovered, already the surgical end of the treatment will have been accomplished, and nothing remains, at least for the time being, by simple irrigation and perhaps the insufflation of some antiseptic powder. If on the other hand, had but a tentative diagnosis been made, during which time the augmentation of the symptoms became alarming, it is not only justifiable but absolutely indicated to institute at once such surgical

procedures as will disclose the precise condition of the mucosa of the suspected cavities.⁵⁷²

Let us, however, take a case which by reason of sufficient width of the olfactory fissure we have been able to diagnose without removal of any portion of the nasal structures. We see the pus exuding from the spenoidal ostium. Our first thought is to introduce a catheter and irrigate the sinus, applying this principle daily until amelioration and subsequent cure results.

Technic of Catheterization and Irrigation.—When the middle turbinate has not been disturbed and the sphenoidal ostium remains invisible, it is absolutely essential, before attempting this manipulation, that the sound shall have, beyond doubt, penetrated into the sinus in order that one may have exact knowledge as to the direction, proper curve to the catheter, etc. The catheter is now bent in a curve corresponding to that of the sound and introduced in the same manner until it penetrates the ostium. Holding it in place with the left hand, the syringe is filled with the right and given to the patient to hold while the nib on the end of the rubber tube is fitted into a catheter. (Fig. 234). These are then held together by the left hand, the syringe being taken into the right, and the patient lowers the head and gentle pressure is made upon the piston until the injected fluid issues from the nose. Pus does not usually escape at the first few drops, but appears after several drachms have escaped, depending upon the consistency of the secretion. It may even occasionally happen that none is observed, particularly when freely miscible with water, as it may lodge in the various interstices of the posterior ethmoid capsule; therefore, this procedure cannot be considered as reliable a one as lavage of the maxillary sinus. Several ounces (8-12) of fluid should be injected, and preferably caught in a black hard-rubber pus basin, in order to more thoroughly differentiate the color of the returned liquid.

This manipulation is not always unattended by danger, as syncope and unconsciousness⁵⁷³ have been reported following simple irrigation; therefore, one must exercise great care to use

^{572.} Curtis: The Sphenoidal Sinus and its Surgical Relation. Laryn., p. 860, 1904.573. Schech: Zur Pathologie der Keilbeincaries. Verh. d. ver. Sudd. Lary., S. 198, 1898.

slight pressure, at least at the beginning.* The therapeutic value of simple irrigation is doubtful except in acute cases, which, however, are rarely recognized. The unfavorable situation of the ostium tends to allow the accumulation of a certain amount of residual pus which cannot be removed entirely without opening the drainage passages. This can be accomplished only by enlarging the sinus ostium.

According to our experience, amelioration usually occurs, but the cure remains unaccomplished. This is undoubtedly due to the permanent changes which have taken place in the sinus mucosa. It is now clear that we cannot expect regeneration to follow the mere mechanical cleansing of the sinus. Something further must

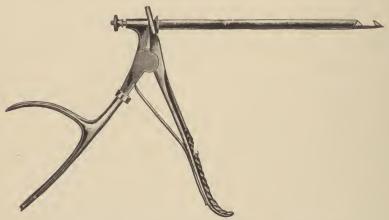

Fig. 235.—Faraci's bone-cutting forceps for enlarging the sphenoidal ostium.

be done to facilitate better drainage and aëration of the cavity. This can be accomplished only by enlarging the normal ostium, a procedure which occupies but a few moments and is entirely free from pain.

Technique of Enlarging the Normal Ostium. — Cocainize thoroughly the septum and septal side of middle turbinate, forcing back the cotton mop until the anterior sphenoidal wall is encountered, using, if necessary, the long-bladed Killian speculum as an aid in reaching the deeper-lying portions. When these parts have lost their sensation, introduce the cotton well within the spheno-ethmoidal fissure and allow it to remain therein, thus anæsthetizing the anterior wall, especially around the ostium.

^{*}Undoubtedly dehiscence of the walls was present in these cases, as we have never met with such symptoms in several hundred irrigations.

During this manœuvre it is wise to cause the patient to hold the head with the chin resting on the chest to prevent the cocaine solution from escaping backward into the nasopharynx and being swallowed. It is rather the systemic effect of the cocaine than the shock of the operation which causes syncope in patients while operating in this locality.

After several minutes the cotton carrier is removed and another smaller one, wrapped tightly around the extremity, is dipped into adrenalin 1/1000 and gently forced within the ostium, using a screwing motion to facilitate its entrance. This is in a few moments again removed, and it will be noted that the calibre of the ostium

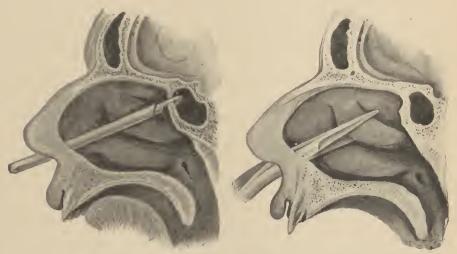

Fig. 236.—Enlarging the natural ostium of the sphenoid sinus without removal of middle or superior turbinate.

Fig. 237.—Severing the middle turbinate in the centre prior to the removal of the posterior half.

is considerably enlarged. At this stage it is a comparatively simple matter to introduce the spear-shaped point of the cutting forceps (Fig. 235) and resect piecemeal the anterior wall in a downward (Fig. 236) direction until the opening is flush with the sinus floor. To guard against too early closure of the wound it is also advisable to remove a portion in the lateral direction.

Some little practice will be necessary until one becomes entirely accustomed to these forceps, as the spring is so strong that during closure of the jaws, the shank has a tendency to jump, thereby disengaging itself from that portion to be removed. This can be overcome by holding the cutting portion firmly in place and pressing the handles together with a slow, steady motion.

This entire procedure should be accomplished without pain and with very little hemorrhage. The interior of the sinus is now cleansed by flushing and wiping with cotton, and the operation terminated by insufflation iodoform or a like dressing powder. The after-treatment consists of daily irrigation, followed by drying and insufflation of powder until the discharge abates and finally ceases. In moderate cases this will usually suffice to bring about a cure, but occasionally this procedure will not give the desired space for complete drainage, when the radical operation with removal of all structures encroaching upon the anterior sphenoidal wall (posterior end of middle turbinate and superior turbinate) is indicated.

It is the rule rather than the exception to find the olfactory space so narrow that it is impossible to reach all parts of the anterior sphenoidal wall even with a fine sound. This is due not only to the natural configuration of the parts, but, in the event of inflammation, to the various hyperplasias of the mucosa incident thereto. Under such circumstances it is impossible to conserve all of these anterior structures even in making a proper diagnosis, to say nothing of the conservative operation (removal of a portion of the sphenoidal wall). These conditions being present, we can only resort to the more extensive operative measure, *i.e.*, the radical operation.

Indications for the Radical Operation.^{573a}—It must not be considered that the conservative operation has failed when a certain amount of discharge continues to be secreted. The main indication was to relieve the symptoms and dangers incident to the obstruction to free drainage, and when this has been accomplished the most serious menace has been removed. On the other hand, the annoyance, and even harm, incident to the continual post-nasal discharge must not be minimized but, with the distressing subjective symptoms a thing of the past and with a free opening in the sinus wall, we are in a much better position to deal with the secreting mucosa than under the former conditions. The instillation of a few drops of 5 per cent. solution of nitrate of silver or a weak solution of zinc chloride will often yield brilliant results in these cases.

⁵⁷³a. Skillern: Sphenoid Sinus. Present Day Value of Surgical Procedure. Journ. Am. Med. Assn., Dec. 23, 1916.

1. In all cases of threatened complications.

In acute, and particularly in chronic, cases with insufficient drainage cerebral or orbital complications are liable to occur at a moment's notice. At the first warning of these the radical operation should be performed without a moment's delay, as many cases can be saved where procrastination would cause permanent injuries, and even death.^{574,575}

That this applies also to orbital and ophthalmic complications has been well shown by Holmes⁵⁷⁶ and Coppez,⁵⁷⁷ who, by curettage of the ethmoid and sphenoid, was able to restore sight in two cases in which blindness had resulted from the sinusitis.

2. When acute exacerbations frequently occur.

There is no question that the sphenoid mucosa, after once being the seat of an inflammatory process, even after complete recovery, exhibits a marked tendency toward renewed inflammation with every slight change in the nasal mucosa. When these exacerbations become so frequent as to be the source of almost constant annoyance to the patient, and, considering the rapid tendency of the opening to close through excessive granulation, an enlargement of the opening by means of the radical operation is indicated.

3. Upon the occurrence of ocular manifestations.

One of the most important symptoms associated with chronic sphenoidal empyema is a gradual diminution in the field of vision. While this is often dependent upon stagnation or special virulence of the secretion, such is not always the case, as the inflammation in the sphenoid need not necessarily be purulent in order that orbital complications occur; a rarefying ostitis can also cause infection of the optic nerve.

4. Pulsating Sphenoiditis. 577a

It has been shown that the presence of pulsations in the secretion are transmitted from the mucosa which in turn receives the impulses from the internal carotid situated within the cavernous sinuses. This is proof positive of an especial thinness

^{574.} Snellen, Quix: Bericht. d. Niederl. phys. u. mediz. Kongress, Utrecht, 1909. 575. Kander: (Meningitis beim Kielbeinhöhlenempyem mit Ausgang in Heilung, Verh. suddeütsch. Lary., S. 109, 1907.) This case, which has been reported in extense, illustrates well the value of early surgical intervention. See also R. H. Skillern: The Importance of Rhinological Examination in all Cases of Meningitis of Doubtful Origin. Penna Med. Journ., Aug. 1909 576. Holmes: The Sphenoidal Cavity and its Relation to the eye. (Case 1.) Archives of Ophthal., vol. 25, p. 460, 1896. 577. Coppez: Deux cas de eccite par sinusite sphenoidale. La Presse Med. Belge., No. 11, p. 528, 1906. 577a. Pollock: Pulsating Sphenoiditis. Annals of Otol., Rhin. and Lary., p. 744, Sept., 1921.

of the lateral bony wall and experience has shown that the infection in these cases is particularly difficult to eradicate being very resistant to treatment. It is wise to remove as much of the anterior wall as possible thus obtaining the greatest possible drainage and aëration but under no circumstances to curette the lateral wall as is obvious under such conditions.

Radical Operation of Sphenoid.^{578–589}—1. Cocainize the entire side of the nose to be operated on with 20 per cent. cocaine-adrenalin solution until tactile sensation is entirely lost.

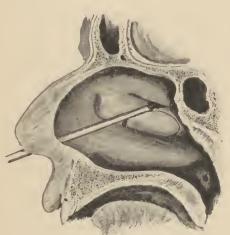

Fig. 238.—Radical intranasal operation on sphenoid. Removing posterior half of middle turbinate with the snare.

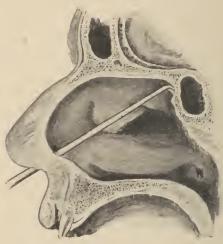

Fig. 239.—Radical intranasal operation on sphenoid. Hajek's hook in position for breaking down the superior turbinate.

- 2. Endeavor to sound sinus and get general bearing with probe. (Fig. 232.) (a) See how much of anterior wall of sphenoid can be reached with point of probe. (b) Approximate the depth of the spheno-ethmoidal recess. (c) Whether posterior deviation or thickening of the septum exists which might interfere with operation. (d) Whether polypi or polypoid tissue is present. (This is important on account of the bleeding which will tend to obscure the field, once the operation is started.)
- 3. Introduce scissors over the centre of the middle turbinate and press firmly into place so that the entire dependent portion will be severed in one cut. (Fig. 237.)

^{578.} Hajek: Zur diagnose u. intra-nasalen chirurg. Behandl. d. Eiterung d. Kielbeinhöhle, etc. Arch. f. Lary., Bd. 16, S. 105, 1904. 579. Laurens: Chirurgie du Sphenoide Archiv. Internat. de Laryn., T. 17, p. 81, 1904. 580. Skillern: The Present Status of the Radical Operation on the Sphenoid Sinus. Journ. Am. Med. Assn., Dec., 1908.

- 4. Sever turbinate with one firm cut. (The bleeding after this is usually light and can be completely controlled by the application of adrenalin chloride 1/1000 on cotton pledgets.)
- 5. Pass snare around posterior fragment, working the end of the instrument well up into the cut, and remove that portion. (Fig. 238.) (The hemorrhage here will be more profuse, owing to the spheno-palatine artery being severed close to its entrance into the nose. The patient should have experienced no pain thus far; the only annoyance is purely psychical, due to the sound of

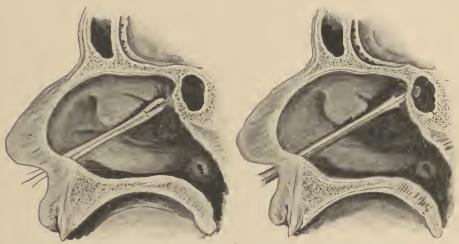

Fig. 240.—Radical intranasal operation on sphenoid. Removing the débris with the Grünwald forceps.

Fig. 241.—Radical intranasal operation on sphenoid. The evulsor introduced closed into the sinus.

erunching which is caused by the breaking down of the eth-moidal cells.

6. Pass Hajek's hook, point downward, along the olfactory fissure until it meets the anterior superior wall of the sphenoid sinus, and turn point forward and outward toward eye, thus burying it in the posterior ethmoidal labyrinth (Fig. 239), and draw firmly toward the nasal outlet, thereby opening these cells in their entirety from above downward.

One need have no apprehension of injuring the orbit by this procedure, for the posterior ethmoid labyrinth is always thicker than the length of the hook, and if by chance dehiscence of the lamina papyracea was present the orbital fat, being one-half inch thick, would protect the orbital contents from serious injury.

The posterior portion of the nasal roof behind the lamina cribrosa varies from 1 mm. to 2.5 mm. in thickness, which precludes the possibility of injury by the back of the hook in this direction.

- 7. This procedure should be repeated several times until the entire posterior labyrinth is reduced to shreds.
- 8. The fragments are now removed by grasping and pulling out with a Grünwald forceps, not fenestrated. (Fig. 240.) The object of this is twofold: 1. By grasping and pulling out, much larger pieces are removed than by cutting. 2. The length of the operation is materially shortened.

Bleeding is now more or less profuse, but is usually controlled with the adrenalin tampons. In rare cases, however, the operation must be suspended at this point to be finished at a later date. The pain may also be severe, especially when the fragments which contain the naso-palatine nerve are grasped and torn out.

The anterior wall of the sphenoid is now in plain view, although so covered with blood that the ostium, unless large or exuding pus cannot readily be found. This must be sought for with the probe.

An anatomical condition which is frequently present may now be the source of much confusion, causing one to believe that the sphenoid sinus has already been opened and is now presenting its posterior white shining wall. *i.e.*, when the posterior cell of the posterior ethmoid labyrinth forms the greater part of the anterior sphenoidal wall (see Fig. 182). Sometimes the pars nasalis is so narrow that this cell seems to occupy the entire posterior inferior portion of the nasal cavity, the sound only penetrating to its posterior wall. This error may be discovered in two ways: 1. By careful palpation with the sound one feels that there is a ridge between the septum and the sinus cavity, in other words, the sound does not glide off gently from the septum into the sinus, but meets with a narrow cleft. 2. By measuring the greatest depth of the supposed sinus one will find it only reaches as far as the normal measurement to the anterior sphenoidal wall.

9. The sphenoidal ostium is now penetrated with the double evulsor (Fig. 241), the blades opening apart (Fig. 242) and the instrument withdrawn (Fig. 243), this being done several times, by cutting in different directions until the hole is made as large as possible with this instrument.

The size of the opening obtained depends upon the thickness, shape and condition of the anterior wall. Naturally one could not expect to obtain as large an opening in Fig 225a as in Fig. 225c.

If the ostium is not visible and cannot be found with the probe, several procedures are at the command of the operator:

- (1) Breaking through with Shaeffer's or Hajek's curette or Andrew's knife.
 - (2) Boring a small opening with a hand drill.
 - (3) Using an electric trephine (not recommended).
 - (4) Using Gmeinder's chisel (not recommended).
- 10. Enlarge the opening as far as possible in all directions with the sphenoid forceps. (Fig. 244.) This is, perhaps, the most important and most difficult step in the operation, so far as

a permanent cure is concerned—most important because the larger the hole the better the drainage, and most difficult because the more one bites away, the thicker the bone becomes. (Fig. 245.) If possible, the entire floor should be removed, thus obliterating

the sinus, as it is almost incredible the celebrity with which a hole as large as the end of one's thumb after a few weeks will close up to the size of a small pea. One need have but little fear of extraordinary hemorrhage here, as there is no artery of importance to be injured; in fact, Zuckerkandl states that the sphenoidal is the smallest branch of all the turbinal arteries. (Plate I.)

This stage of the operation is the most trying for the patient, as there is always more or less pain connected

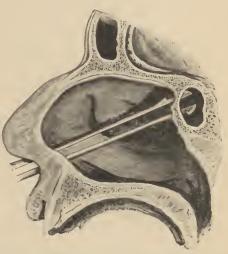

Fig. 242.—Radical intranasal operation on sphenoid. The blades of the evulsor sprung apart ready to be withdrawn.

with the bone-biting process. If the patient shows a tendency to syncope, he should be allowed to lie down for several minutes, after which the operation can be finished without applying more cocaine.



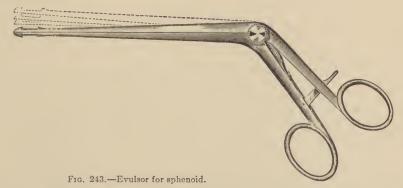

11. Insufflate powder and unless bleeding avoid packing with gauze.

Shall we curette the sinus? Personally, I am opposed to this, for several reasons. 1. The danger of wounding neighboring

structures with fatal consequences.⁵⁸¹ The cavernous sinus is most to be feared, as it lies against the lateral walls of the sphenoid sinus. (Fig. 33.) Dehiscence frequently occurs here, so that the operator may have only the thickness of the mucous membrane and venous wall between him and practically instant death. 2. The mucous membrane of the sinus is rarely so diseased and degenerated as

to even require partial removal. Even though it be so ædematous as to fill the entire cavity like a baggy mass, it is surprising how quickly regeneration occurs after opening the sinus. Scarification or the application of a 20 per cent. zinc chloride or 1–5 per cent. AgNO₃ solution will often hasten this resolution. Polyps of this sinus resulting from empyema seem to me so rarely met with that they demand little consideration.

After-Treatment.—Do not treat the nose for four or five days, unless one or more of the following symptoms occur: (1) post-operative bleeding; (2) chills, fever, and symptoms of pus retention; (3) inordinate headache over vertex in occiput.



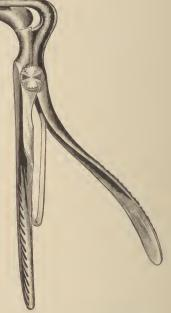

Fig. 244.—Hajek's modified sphenoid forceps.

After the fourth or fifth day, in the vast majority of cases, one will note that the swelling of the mucous membrane has subsided; our most important steps now are to cleanse the sinus and to prevent the opening in the anterior wall from gradually growing smaller.

I have discontinued the packing with iodoform gauze as in a number of cases cerebral symptoms developed which were most alarming and only disappeared after removal of the gauze.

The reason this wall shows such a tendency to renew itself is easily explained when one takes into consideration the method nature adopts to bring about healing. In regeneration of the mucous membrane the deeper layer of epithelium is formed from the periosteum and bone, the superficial layer from the mucous membrane of sinuses and nasal cavity. When the bone is wounded, the granulations springing up from the bone are so luxurious that the lateral growths from

581. Emerson: Report of a Fatal Operative Case Showing Absence of the Outer Sphenoidal Wall, etc. Laryngoscope, p. 43, 1909.

the mucous membrane of the sinus and nose cannot grow fast enough to form a covering for the former (bone), and complete healing only occurs when this continuity of membrane takes place. This condition we attempt to further by periodic cauterization of the edges with chromic acid or nitrate of silver. About ten days after the operation, when the parts have fully recovered from the post-operative swelling, a bead of chromic acid, fused on the end of a long probe, is carried back to the opening in the sinus and the edges thoroughly cauterized. This should be continued every week until the edges are covered with scar tissue, which prevents further closure of the sinus.

In applying either chromic acid or nitrate of silver, care must be taken that the part is thoroughly dry so that the substance will not run. It is also of importance not to touch any part of the nose with the acid while the probe is being introduced, as sometimes severe reaction follows which materially interferes with the resolution of the part.

Halle's Operation.^{581a}—1. If the nasal septum interferes with a free passage to the anterior sphenoidal wall, a submucous resection will be necessary.

- 2. The middle turbinate is forcibly dislocated against the lateral nasal walls by means of any suitable instrument.
- 3. A cross incision is made through the mucosa and periosteum of the anterior sphenoidal wall, having for its centrum the sphenoidal ostium.
- 4. The four mucoperiosteal flaps are now elevated from the bone of the anterior wall as far as possible.
- 5. The smallest burr is now used to enlarge the ostium to a dimension that will permit the employment of the pear-shaped burr.
- 6. The large, pear-shaped burr is now used on every portion of the anterior wall until the structure has been removed. No fear need be entertained of injury to the internal walls of the sinus, as the burr has a smooth extremity.
- 7. The mucoperiosteal flaps are packed into the cavity and there retained by tightly packed gauze.

ULTIMATE CONDITION OF THE OPERATED SINUS.

With practically all the anterior wall removed, even though a certain amount of closure through granulation takes place, should reinfection occur no great damming back of the secretion is possible. On this account the old symptoms caused by retention and stagnation of the secretion do not return. The flow of secretion becomes thinner and thinner until it finally ceases. This cessation is not permanent, for the mucosa shows a great tendency to become reinfected with renewal of the secretion during every succeeding attack

⁵⁸¹a. Halle: Die Intranasalen Operationen bei eitrigen Erkrankungen der Nebenhöhlen der Nase. Arceiv. f. Laryng., Bd. 29, H. 1, S. 105, 1914.

of acute coryza. However, with the subsidence of the cold the discharge from the sinus gradually ceases until it disappears spontaneously, to reoccur at the next attack. This condition may continue for years without apparently causing great annoyance or injury to the general health of the patient. If, on the other hand, the discharge becomes thick, granular, or fœtid, it will be necessary to enlarge the opening and apply cotton pledgets saturated with a 10 to 20 per cent. nitrate of silver solution directly to the diseased mucosa, allowing them to remain there five minutes. This treatment, continued every other day for ten days, will speedily bring about a cessation of the discharge.

Maxillary Route. 582—By this method the sphenoid sinus is reached through a large opening made in the anterior wall of

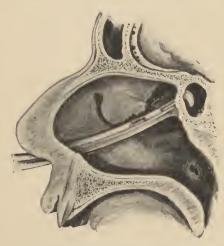

Fig. 245.—Radical intranasal operation on sphenoid. Hajek's modified forceps introduced and ready to remove the thick osseous base of the anterior wall.

the maxillary sinus. This is Jansen's method, although Furet⁵⁸³ has so modified it that the ethmoid cells are spared.

Jansen's Method. 584-585—1. Incision in gingivo-buccal fold as for Caldwell-Luc operation.

- 2. Removal of entire anterior wall.
- 3. The posterior wall is broken into at its superior portion, thereby exposing the posterior ethnoidal cells.

The posterior ethmoid cells are removed, thus bringing into view the anterior wall of sphenoid.

5. Removal of the entire anterior sphenoidal wall.

The indications for this operation, as given by Laurens. are:

- 1. When the nasal route is difficult or impossible, even though the maxillary sinus is not diseased.
- 2. When maxillary sinusitis complicates the sphenoidal affection.

⁵⁸² Jansen: Zur Eroffnung der Nebenhöhlen der Nase bei chronischer Eiterung. Arch. f. Larv., Bd. 1, 1894. 583. Furet: Trepanation des deux sinus sphenoidaux a bravers un sinus maxillaire sain. Presse Medicale, p. 61, 1901. 584. Mosher: The Anatomy of the Sphenoidal Sinus and the Method of Approaching it from the Antrum. Laryngoscope, p. 177, 1903. 585. Berens: Fourteen Cases of Chronic Multiple Sinusitis Operated upon by Way of Maxillary Route. Trans. Am. Lary., Rhin. and Otol. Soc., p. 89, 1904.



 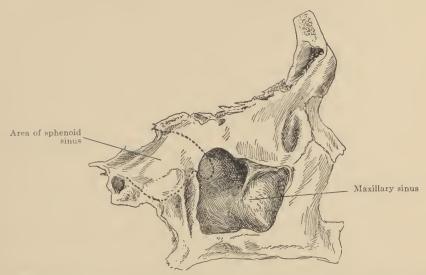 $\begin{tabular}{ll} F_1 \&. & 246. \end{tabular} \hline \begin{tabular}{ll} Relation of an unusually large sphenoid sinus to the maxillary antrum. & Dotted line shows extent of sphenoid sinus. \\ \hline \end{tabular}$



 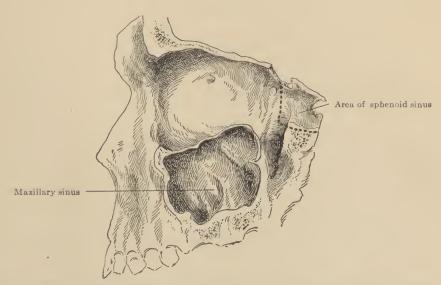 F_{IG} . 247.—Relation of a small sphenoid sinus to the maxillary antrum. Dotted line shows the extent of the sphenoid sinus.

- 3. When cerebral complications of sphenoidal origin appear. This method has certain well-defined disadvantages:⁵⁸⁶
- 1. A healthy sinus is needlessly opened and exposed to infection.
- 2. In spite of the utmost care, there is danger of wounding structures situated in the pterygo-palatine fossa and causing profuse hemorrhage and subsequent disturbance of the sensibility of the face, to say nothing of fatal consequences.
 - 3. Danger of wounding the optic nerve.

Sieur and Jacobs, while practising this operation on the cadaver, perforated the internal wall of the orbit immediately below the groove of the optic nerve, which was dangerously near the nerve and accompanying vessels. In other instances perforation of the sella turcica immediately behind the optic groove and fracture of the external nasal wall in the superior meatus occurred. The favorable anatomical formation for this operation is shown in Fig. 246, while unfavorably in Fig. 247. Weighing the advantages and disadvantages, it would appear that, in the main, the operation is not advisable. The only indication that is debatable is when disease co-exists in the maxillary and sphenoid sinuses.

^{586.} Onodi: Das Verhältness Kieferhöhle zur Keilbeinhöhle und zu deren vorderen Siebbeinzellen. Arch. f. Lary, Bd. 11, S. 391, 1901.

PART VI

COMBINED EMPYEMA, OR MULTIPLE SINUSITIS. PANSINUSITIS.

COMBINED EMPYEMA OR MULTIPLE SINUSITIS.

These synonymous terms are applied when two or more sinuses of one or both sides are simultaneously diseased.

While in fulminating cases this condition may have been multiple from its inception, nevertheless in the vast majority of instances one sinus has been the original focus of infection. Certain combinations are practically always present: thus in frontal sinusitis the anterior ethmoid cells are frequently involved; frontal with maxillary sinusitis, as sphenoid with posterior ethmoid, are not uncommon combinations. It is, however, rare to meet one sinus belonging to the anterior series and one belonging to the posterior simultaneously involved, with the possible exception of the antrum and sphenoid. The occasional intimate anatomic relationship of these two (see Fig. 246) would account for this combination, although, despite this fact, its actual occurrence is much less frequent than one would naturally suppose.

When two sinuses are diseased one usually shows further advanced pathological changes and is more resistant to treatment than the other. This one is the first affected, regardless of its position. Thus if the original focus of infection is in the frontal sinus, and the antrum becomes subsequently infected, one or two irrigations will completely clear up the latter, while the condition of the frontal, even after all intranasal procedures had been applied, may require an external operation to bring about an absolute cure.

The opposite also holds as quite true; that is, a frontal sinusitis depending upon a preëxisting maxillary infection will often clear up without further treatment after the maxillary disease has been eradicated.

The question as to the possibility of a maxillary sinus empyema causing the mucosa of the frontal sinus to become infected has now been definitely established. It has been contended that on account of the high position of the frontal ostium and the inability of the purulent material to run up hill, infection from this source would be impossible. We must, however, recollect that an individual is not always in the erect position, and during reclining and sleep the frontal and the maxillary ostium may be on the same level, and, even though a direct communication between the

sinuses did not exist, the constant bathing of the mucosa of the hiatus semilunaris (which is continuous with both sinuses) with infectious secretion could and does set up an inflammation which, spreading by continuity, sooner or later reaches the lining membrane of the frontal sinus.

It depends almost entirely upon the configuration of the maxillary ostium, hiatus semilunaris, and frontal ostium whether or how soon this secondary infection occurs, as it is far less frequent than maxillary sinus involvement depending upon

frontal sinusitis.

The symptoms of a combined empyema in which one sinus was first involved rarely exceed in severity those that accompanied the primary infection. The signs and complaints usually point toward the sinus which was the seat of the primary involvement, with the possible exception of maxillary sinusitis, in which the symptoms from the onset often simulate frontal disease.

The diagnosis will be difficult unless one carefully examines each sinus individually. The symptoms from one sinus are so apt to completely overshadow the other that combined sinus affection is not suspected, and the examiner is often well enough satisfied when he finds one cavity secreting purulent material without delving into the possibilities of other sources from which this discharge could come. The guiding principle is that one given on page 73, under "Diagnosis." Follow up each sinus step by step in methodical order, rather proving the non-existence of disease in every suspected sinus than, on finding unmistakable evidences of pus in one particular cavity, to rest content and consider the diagnosis made.

Treatment.—This should always be directed against the original source of infection when it is clear which sinus was primarily involved. Thus with frontomaxillary empyema depending upon the antrum, this cavity should first demand our attention, the treatment ranging from ordinary irrigations to a radical operation, depending upon the indications and severity of the case. The frontal condition will often spontaneously heal; thus by removing the cause the effect will often disappéar of itself. This holds good for frontomaxillary or fronto-ethmoidal empyema depending upon the frontal sinus. In the ethmoidal region, however, it may be necessary to remove polypoid hypertrophies which may remain long after the frontal suppuration has ceased, even though they owed their origin to this source. When the disease appears to be of equal intensity in two sinuses, and it is found necessary to operate, which one shall first demand surgical intervention? The best possible answer to this question is that both sinuses should be operated upon at the same sitting. In many combinations of sinus disease this will be merely a step of one operation, as in combined frontal and ethmoidal suppuration the partial removal of the anterior ethmoid cells is but an integral portion of the intranasal operation on the frontal sinus. The same may be said of the posterior ethmoid cells in the radical intranasal operation on the sphenoid sinus. Suppose, however, the frontal, together with the maxillary, is diseased. If the operation is to be endonasal, two procedures will be necessary—one on the frontal sinus, the other on the antrum. Suppose, however, for various reasons, it has been decided to operate on but one sinus, which one shall be attacked and what shall be done with the other? The primary object of every operation is either to save life or to relieve suffering. If the first exigency was indicated during a sinus disease we would probably not consider either an intranasal procedure or the number of sinuses to be operated upon, but rather perform an external operation to whatever extent deemed necessary, as we would then be dealing with a matter of life and death. This, however, is the exception rather than the rule, and the second condition, or that to relieve suffering, is the proposition that more often confronts us. I, therefore, in combined empyema always operate on that sinus which apparently is causing the most suffering, either from pain, secretion, or mechanical disturbances (engorgement of nose, crust formation, etc.), and at the same time endeavor to secure better drainage for the other. In this way a cure is often obtained without a subsequent operation, the second sinus healing sui generis.

Thus in chronic frontomaxillary empyema, which probably had its origin in the frontal sinus with supra-orbital headaches, frontal tenderness, and discharge of fœtid pus, with more or less occlusion of the nares on the affected side, I remove the anterior end of the middle turbinate and enlarge the frontal passages with the rasp, destroying all anterior ethmoid cells which would interfere with subsequent drainage. The maxillary sinus is either broken into with the Welhelminski trocar through the inferior nasal passage or more often simply irrigated by means of a Lichtwitz needle introduced through the same place. The after-treatment consists simply in keeping that side of the nose free with normal saline douches and frequent needle punctures and lavages of the antrum. If improvement in this cavity (antrum) is not observed within ten days, it is opened as soon as the postoperative swelling will permit.

In frontomaxillary suppuration of dental origin it is necessary to adopt a different procedure. Here the offending tooth must first

be removed. Suppose this has been accomplished but the pathological process had continued—pain in the alveolus on the affected side, profuse purulent discharge, almost complete nasal obstruction, and more or less frontal headache. Here it will be necessary to first attack the antrum. The best intranasal operation at our command is the preturbinal method, therefore this is carried out, and after irrigation the interior of the sinus is carefully inspected with the nasopharyngoscope. If advanced pathological changes have occurred in the mucosa, particularly on the floor near the apices of the roots of the teeth, the curette is vigorously used until the diseased area is obliterated. After irrigation the cavity is loosely packed with one-half or one-inch seamed iodoform gauze. In order to facilitate regeneration of the frontal sinus the anterior third of the middle turbinate is now removed and any enlarged anterior ethmoid cells opened. The after-treatment is largely directed toward the maxillary sinus, and consists principally in changing the gauze every day or two, depending upon the profuseness of the secretion. The frontal sinus is carefully watched, and if it still continues to secrete in undiminished quantity after the postoperative swelling has disappeared, the drainage passages can easily be enlarged with the graduated Sullivan rasps and irrigation practised until the purulent secretion ceases.

Maxillary and sphenoid sinus empyema is a rare combination, and when present will require a double operation—one on the maxillary and one on the sphenoid sinus—provided the endonasal route be chosen. The external maxillary route for both sinuses is not to be recommended (see page 403). Posterior ethmoid and sphenoid disease is rather a rule when one of these structures is affected. As exenteration of the posterior ethmoid cells is but an integral part of the endonasal radical operation on the sphenoid, and while operating on the posterior ethmoid cells the sphenoid is usually, intentionally or unintentionally, opened, it will be seen that these structures are so intimately associated with one another that surgical intervention upon one will usually embrace the other. (See "Diagnosis of Sinuses," 2d series.)

When two sinuses of opposite sides are affected, such as a double frontal sinusitis, the indications are usually clear; *i.e.*, an external radical operation. In the vast majority of instances the double condition is due to a perforation of the septum dividing the sinuses by the pathologic process, and the condition is so far advanced at the time it comes under observation that an external operation is

demanded. In this instance both sinuses should be attacked at the

one operation.

The same can be said when the frontal sinus and antrum on opposite sides are diseased. Both sinuses should be operated upon at the one intervention whenever practical, as it is as unwise as it is useless to subject the patient to the unnecessary suffering which a second operation would entail.

PANSINUSITIS.

By this term is implied a general inflammation involving all of the sinuses of one or both sides. While pansinusitis of one side is uncommonly met with, that where all the sinuses are simultaneously involved belongs to the greatest rarity. This affection is more often dependent on a purulent inflammation of the bone and spreads by continuity, thereby assuming the characteristics of the latter rather than those of a sinus affection in which only the mucosa or lining membrane is involved. In all probability the inflammation starts in the mucous membrane (and possibly bone) of one sinus, and, either through excessive virulence or a debilitated general condition, or both, spreads on all sides to the bone and to neighboring sinuses. Sinusitis following scarlet fever is a striking example of this process. This affection shows a peculiar tendency towards necrosis, and on this account has been termed "Pansinusitis necrotia."



INDEX

Abscess of brain, 146, 230, 261 Abscess and fistula formation on face, 96 Absence of frontal sinus, 201 of sphenoidal sinns, 369 Accessory ostium of maxillary sinus, 9, 112 Acute inflammation of ethmoid sinus, 325 of frontal sinus, 216 of maxillary sinus, 143 of sphenoid sinus, 378 Ætiology of accessory sinus disease, 34

Agger nasi, 3 Alexander's chisel, 289

Alveolus, 109

relation of, to roots of teeth, 109, 110 Anatomy of the lateral wall of the nose, 3 of the nose in frontal section, 13 Anosmia as a symptom, 68 Antrum of Highmore (see Maxillary sinus) Articulation of inferior turbinate, 5 Asthma in sinns disease, 70

\mathbf{B}

Bacillus of influenza, 30, 31 Bacteria in sinus disease, 29 Bacteriology of the accessory sinuses, 28 Basic structure of the lateral nasal wall, 4 Beck's osteoplastic rescetion of frontal sinus, 295 Blood- and lymph-channels, extension of inflammation through, 41 Blood supply of lateral nasal wall, 21 Bronchial symptoms, 70 Bulla ethmoidalis, 7 cells of, 311 circumscribed empyema of, 341 displacement of, 316 excessive size, 307 under-development, 308 frontalis, 212 formation of, 212 lamella, 308 anomalies of 316,

Cacosmia as a symptom, 62 Calcareous formation, 53 Caldwell-Luc operation, 190 Canine fossa, 108 operation through, 190 Cannula bent for frontal sinus, 248 for maxillary sinus, 167 for sphenoid sinus, 393 Carcinoma, 53 Caries of sinus walls, 227 Catheterization of frontal sinus, 248 of maxillary sinus, 167 of sphenoid sinus, 392

sinusitis in, 101 Cholesteatoma formation, 53 Chronic inflammation of the ethmoid sinus, 328, 335 of the frontal sinns, 237 of the maxillary sinus, 147 of the sphenoid sinus, 380 Chronicity, cause of, 43 Circulatory disturbances, 72 Citelli's method of operating on frontal sinus, 296 Closed empyema, 140 Combined empyema, 417 Complications of sinus disease, 50, 91

Cerebral complications, 101 Children, empyema in, 101

causes of, 93 manner of occurrence, 94 Contamination from an overlying sinus, 43 Cowper's method of opening the maxillary

sinus, 126, 138, 178 Cribriform plate, 2 Crista galli, 14

lachrymalis, 10 Czerney's osteoplastic resection on the frontal sinus, 293

D Dahmer's intranasal method of opening the maxillary sinus, 183 Dehiscence in the sinus walls, 93 Denker's external method of opening the maxillary sinus, 196 Dental caries as a cause of inflammation, Dentigerous cysts, 131 Depression in sinus affections, 73 Development of the sinus, 22 rationale of, 24 of the ethmoid labyrinth, 23 of the frontal sinus, 23 of the maxillary sinus, 22 of the sphenoidal sinns, 23 Diagnosis of sinus inflammation, first series, 73 second series, 76 by suction, 84 by transillumination, 78 by tuning fork, 85 by X-ray, 81 Dilatation of sinus walls by internal pressure, 51 Diphtheria as an atiological factor, 31 Diplopia or double vision, 300 Displacement of eyeball, 331

photograph of, 259, 347 Distribution of trigeminus nerve, 56

Ductus nasofrontalis, 206, 207, 308

Dizziness, 70

E

Eczema of face in sinus suppuration, 67, Empyema of ethinoid cells, 326, 335 of bulla ethmoidalis, 342 of frontal sinus, 219, 237 of maxillary sinus, 143, 147 of middle turbinate, 341 of sphenoid sinus, 394 combined, first series, 73 second series, 76 Enlargement of the blind spot, 98, 100 Erysipelas as a cause of inflammation, 36, Ethmoid bone, 13 boundaries, 16 bulla of, 7, 120 cribriform plate of, 17 cells, 309 labyrinth, 305 anomalies of, 313 anatomy of, 305 anterior group of cells, 310 Ballenger's operation on, 334 blood supply of, 322 capacity of, 310 compared to a box, 306 complications following operation on, 355 contraction of, 310 dehiscences in, 322 exenteration of, 350 extension of, 310 external operation on, 356 general polypoid inflammation of, 328 Guisez's operation on, 357 Hajek's method for removing posterior, 355 infundibular cells, 312 intranasal method of operating on, 350 lamella of bulla, 308 of middle turbinate, 308 of superior turbinate, 309 of uncinate process, 307 latent empyema of, 340 Luc's method of operating on, 353 Mosher's method, 353 mucocele of, 342 mucosa of, 322 number of cells in, 309 ostium, 310 physiology of, 324 posterior group of cells, 311 projection of, 310 pyocele of, 341 differential diagnosis from mucoccle, 344 relation of, to frontal sinus, 313 to lateral nasal wall, 305 of posterior cells to optic nerve, venous anastomoses, 322 untoward symptoms following external operation, 360

Ethmoiditis, acute catarrhal, 326 purulent, 326 ætiology of, 325 chronic, 328 hyperplastic, 328 suppurative, 335 auto-vaccine in, 350 Ballenger's intranasal method for, 334 cerebral complications of, 348 chronic inflammation, 328 suppurative, 328 classification of, 328 complications of, 345 diagnosis of acute, 327 of chronic, 331, 361 differential diagnosis, 336, 340, 344 Guisez's external operation for, 357 hyperplastic, 328 with suppuration, 344 intracranial complications of, 348 latent empyema, 340 Luc's operation in, 353 Mosher's method, 353 olfactory disturbances in, 337 orbital complications of, 346 pathology of chronic, 328, 336 prognosis of acute, 327 of chronic, 348 rhinoscopic examination in, 338 Sluder's method, 333, 354 symptoms of chronic, 330, 337 transillumination in, 339 treatment of acute, 327 of chronic, 332, 349 suppurative, 349 by auto-vaccination, 350 by operation, 350 X-ray in, 340 Evolution of the external radical operation on the frontal sinus, 280 Examination of the maxillary and frontal sinuses at various times after death, of the nose for sinus disease, 1 Exophthalmos, 99, 346 Exploratory needle puncture of the maxillary sinus, 168 Extension by contiguity cause of sinus disease, 39 External operation on the ethmoid cells, 356 on the frontal sinus, 278 on the maxillary sinus, 190 on the sphenoid sinus, 402 Eye symptoms in accessory sinus disease, 97 F Faraci's bone-cutting forceps for sphenoid, Fever in sinus disease, 72

Foreign bodies in the sinuses, 41

Fovea ethmoidalis, 17, 305

Freeman's syringe, 182

opening maxillary sinus through,

Fossa, canine, 107

ATTA	1112
Frontal bone, 15	Frontal sinus
orbital plate of, 16	221
sinus, 201	in cl
absence of, 201	pa
anatomy of, 201	deviatio
anterior wall of, 203	217
Beck's ostcoplastic resection of, 295	diagnos of ch
blood supply, 212 boundaries of, 203	differen
catheterization of, 248	dilatati
Citelli's method of operating on, 296	dizzines
communication with nose, 206	externa
comparison of methods of operating,	acute
297	externa
dehiscence in walls of, 204	eye in
development of, 23	fistula
dilatation of the walls of, 258	general Cond's
enclosed cell within, 206 extent of normal, 202	Good's Halle's
failure of one side, 202	lieadacl
Good's intranasal operation on, 274	in ch
Halle's intranasal operation on, 271	indicat
hydrops of, 259	opera
indications for radical operation on,	Ingals'
278	269
inferior wall of, 203	intracr
Ingals's intranasal operation on,	}
269	tre
irrigation of, 248 Killian's operation on, 281	in ch dia
Knapp's operation on, 285	Killian
mucocele of, 258	ım
mucosa of, 212	Knapp'
osteoplastic resection of, 293	Lothro
ostium of, 206	nasal s
posterior wall of, 204	in
pyocele of, 259	ædema e
radical or modified Killian operation on, 286	olfactor operatio
untoward results following, 299	orbital
deaths following, 302	in
relation to ethmoid labyrinth, 209	osteomy
to hiatus semilunaris, 208	patho
relative size and shape of, 202	symp
septa in, 204	osteopla
septum of, 202	pain in
deviations in, 202 sounding, 212	in ch patholo
difficulties encountered, 214	of ch
technique of, 213	periosti
superciliary ridges as clue to size,	pressure
202	in
syphilis of, 255	prognos
thickness of walls, 203	of chi
transillumination of, 252	radical
tuberculosis of, 255 sinusitis, acute, 216	t
ætiology of, 216	aft
of chronic, 237	secretio
Beck's osteoplastic resection for,	in ch
295	Sullivar
caries and necrosis in, 227	tendern
caused by disease in neighboring	in ch
sinuses, 209	Thomps
chronic, 237	opera
Citelli's method for, 296	transill

sitis, complications in acute, hronic, 256, 259, 260 this of infection, 256 ion of the nasal septum in, sis of acute, 219 hronic, 247 ntial diagnosis, 253 ion of anterior wall, 251 ss and vertigo, 246 al appearance of sinus in the, 225 al symptoms of, 250 acute, 223 formation in, 251 l disturbances in, 251 intranasal operation for, 274 intranasal operation for, 271 che in acute, 221 bronic, 241 tions for external radical ation, 278 's intranasal operation for, ranial complications in acute, eatment of, 230 hronic, 260 agnosis of, 262 n's operation for, 281 toward results, 299 's operation for, 285 p's operation for, 294 symptoms in acute, 224 chronic, 243 of upper eyelid in chronic, 243 ry disturbances, 225, 244 ons, comparative value, 277 complications in acute, 229 chronic, 259 velitis in, 228 ology, 228 otoms, 229 astic resection for, 293 the acute, 221 ronic, 241 ogy of acute, 218 hronic, 239 itis and ostitis in, 227 e in sinus in positive, 238 negative, 239 sis of acute, 226 ronic, 254 or modified Killian operation for, 286 ter-treatment, 292 on in acute, 224 ronic, 243 n's rasps, 276 ness in acute, 223 ronic, 242 son's modification of Good's ation for, 275 lumination in, 252

426 INDEX

Frontal sinusitis, treatment of acute, 230 of chronic, 262 of operative, 233 ultimate condition, 304 X-rays in, 253 Fronto-ethmoidal cells, 320 Function of accessory sinuses, 25

G

Gastrie disturbances due to sinus suppuration, 70 General symptoms of sinus disease, 72 Good's operation on the frontal sinus, 273 Grünwald's forceps, 351 Guisez's external operation on the ethmoid labyrinth, 357

\mathbf{H}

Hajek-Claus bone forceps, 198 operation on posterior sphenoidal labyrinth, 355 Hajek's instruments for ethmoid, 350 modified sphenoid punch, 412 sphenoidal forceps, 404 operation on ethmoid, 350 Halle's operation on the frontal sinus, 271 Hartmann's cutting forceps, 236 operation on the frontal sinus, 281 Headache in sinus disease, 54 cause of, 55 character, 56 lack of constancy, 55 localization, 57 periodicity, 57 variations in intensity, 57 Hiatus maxillaris, 5 semilunaris, 17 atypical ending, 19 topographical anatomy of, 17. typical ending, 19 Hoarseness, 69 Huskiness of voice, 69 Hyperplasias and hypertrophies of the nasal mucosa as an ætiological factor in causation, 38 Hyperplastic cthmoiditis, 328

I

Indigestion due to sinus disease, 70 Inferior meatus of nose, 3, 11 turbinate, 5 Influenza as an ætiological factor, 35 Infraction of middle turbinate, 2 lnfra-orbital canal, 108 foramen, 108 recess, 108 Infundibular cells, 209 Infundibulum, 19, 122 Ingals's operation on the frontal sinus, 269 Intellectual disturbances, 71 Intracranial complications of sinus disease, 98 ethmoid, 348 frontal, 230

Intracranial complications, maxillary, 146 sphenoid, 401 Iris, changes in, 98 Irrigation of sinuses, frontal, 248 maxillary, 169 sphenoid, 403

J

Jansen's operation on the frontal sinus, 280 on the sphenoid sinus, 414

K

Killian nasal speculum, 2

Killian's operation on the frontal sinus, 281, 298
untoward results following, 299
Knapp's operation on the frontal sinus, 285
Krause-Mikulicz operation on the maxillary sinus, 180
Krause's operation on the maxillary sinus, 172
Kulmt's operation on the frontal sinus, 280

L
Lachrymal bone, 10

Lamina cribrosa, 17
papyracea, 16
perpendicularis, 16
Laryngeal affections as a symptom, 68
Latent empyema, 54, 340
Lateral wall of nose, 1, 3, 4
Lichtwitz's needle for puncture of maxillary sinus, 169
Lining membrane of sinuses, 47
Lue's operation on the ethmoid labyrinth, 353
on the frontal sinus, 279

N

Maxilla, superior, 4 Maxillary sinus, 107 accessory ostium of, 9, 112 atiology of, disease of, 121 teeth in, 123 alveolar boundary of, 109 anatomy of, 119 anomalics of, 112, 114 anterior wall of, 108 blood supply, 119 Caldwell-Luc method of operating on, 190 capacity, of, 107 caseous degeneration, 134 catheterization of, 167 cholesteatoma formation, 136 closed empyema, 140 contamination of, from overlying sinuses, 127 cysts, 130

Dahmer's method of operating, 183

Denker's method of operating on,

deliiscences in walls of, 109

196

III	1321
Maxillary sinus, dentigerous eysts, 131	Maxillary sinusitis, complications of orbi-
development of, 22	tal, 146
dimensions of, 107	eonservative treatment in, 167
double, 117	Cowper's method in, 138, 178
empyema in posterior half of, 397	Dalimer's method, 183
fistula in mouth following opera-	after-treatment, 185
tion, 199	diagnosis of, 73, 137, 154, 155
floor of, 109	differential diagnosis, 154, 155
foreign bodies, 128	dilatation of antrum, 153
interior of, 110	general disturbances, 145
irrigation of, 167	indications for treatment, 155
Krause-Mikulicz method of operat-	inferior nasal passage opening
ing on, 180	through, 180
Krause's method of operating on,	irrigation in, 172
172	Krause-Mikulicz operation, 180
latent empyema, 130	advantages of, 182
likened uuto a pyramid, 107	after-treatment, 181
malignant tumors of, 129, 130	middle nasal passage opening
mucocele of, 136	through, 179
mucoid cysts of, 130	mild case of, 147
nasal wall of, 111	moderate case of, 147
relation to nasal structures,	nasal symptoms of acute, 143
111	of chronic, 147
needle puncture with lavage, 168	nasopharynx in, 151
through inferior meatus, 169	needle puncture technique, 168
through middle meatus, 173 osteomyelitis of, 129	middle meatus, 173 nervous manifestations in, 152
ostium of, 9, 112	olfactory disturbances, 152
relation of, to internal wall, 112,	operative treatment for, 178
167	choice of, 156
over-development, 113	orbital complications, 153
partial septa in, 117	preturbinal method, 187
polyps, 135	after-treatment, 188
posterior wall of, 108	prognosis, 155
preturbinal method of operating on,	radical operation, results of, 199,
187	200
relation of floor to teeth, 109	eauses of failure, 197
relative importance of walls, 107	secretion in, 144, 149
Röntgen ray, 142	severe case of, 148
relation to lachrymo-nasal canal,	symptoms of acute, 143
119	of chronic, 147
roof of, 108	syringing through ostium, 167
sounding, 120, 167	teeth in, rôle of, 124
stone formation in, 136	treatment of, 171
suction or negative pressure, 142	trocar through inferior nasal pass-
superior wall, 108 surgical anatomy of lateral wall,	age, 177
119	untoward sequelæ following the
symptoms of disease in, 143	radical operation, 199 Maxillo-orbital cells, 321
syphilis, 129	Meatus of nose, 3
transillumination of, 140	Meningitis, 101
value of, 141	Middle nasal passage, 3, 11
traumatism of, 128	turbinate, 2
tuberculosis, 129, 130	cell in, 12
under-development of, 115	in empyema of, 341
X-ray in diagnosis, 142	infraction of, 233
sinusitis, acute inflammation of, 143	lamella of, 308
etiology of, 121	removal of, 235
Caldwell-Luc method, 190	Mosher's operation on ethnoid, 353
after-treatment, 195	Mucocele of sinuses, 51
modification of, 198	ethmoidal, 342
under local anæsthesia, 194	frontal, 259
Canfield's operation for, 185	maxillary, 136
chronic, 147	Mucous membrane of nose, 21
eomplications of, 146, 153	changes in, 47, 62
of by cyst formation, 154	of sinuses, 48
of meningeal, 146	Multiple sinusitis, 417
	1

N

Nasal discharge in sinus suppuration, 60 fontanelles, 10 mucosa, 21 polyps, 63 passages, 3 inferior, 11 middle, 11 superior, 12 roof, 10 speculum of Killian, 2 spine, superior, 207 wall, lateral, 4 Nasofrontal duct, 206, 208, 308 boundaries of, 208 formation of, 207 ostia of, 208 Necrosing ethmoiditis, 329 Necrosis of sinus walls, 257 Needle puncture of maxillary sinus, 168 Negative pressure as a means of diagnosis, 84 treatment, 88 Nervous disturbances, 73 Neuralgia in sinus disease, 56 Normal mechanism of drainage, 26 of frontal sinus, 27 of maxillary sinus, 27 of sphenoid sinus, 28 Obturator for maxillary sinus, 178 Œdema of upper eyelid, 260 Ogston-Luc operation on the frontal sinus, Ogston's operation on the frontal sinus, Olfactory fissure, 12 Optic nerve, relation of posterior ethmoid cells to, 323 of sphenoid sinus to, 373 Orbital complications of sinus disease, 97 of ethmoid sinus, 346 of frontal sinus, 229 of maxillary sinus, 153 of sphenoid sinus, 399 symptoms of, 97 those caused by pressure, 99 by toxins, 100

P

of posterior ethmoid cells, 12, 311

in superior nasal passage, 12 of accessory maxillary sinus, 9, 167

of anterior ethmoid cells, 21, 310

of maxillary sinus, 9, 20, 112

plate of maxillary sinus, 107

Ostium in middle nasal passage, 12

in olfactory fissure, 12

of frontal sinus, 20, 206

Ostcomyelitis of frontal bone, 228, 301

Pain in sinus affections, 54 Palate bone, 10

of sphenoid, 12

Pansinusitis, 417 Pars membranacea, 9 Pathological changes in the mucous membrane of the sinuses, 47 of chronic sinus disease, 49 of differential diagnosis, 50 of ethmoiditis, hyperplastic, 328 of suppurative, 344 of frontal, 218, 239 of maxillary cysts, 130 of sphenoidal, 372, 379, 380 Pharyngeal affections as a symptom, 70 Pharyngitis sicea, 68 lateralis, 68 Physiology of the accessory sinuses, 25 of the ethmoid cells, 324 Pneumonia as an ætiological factor, 31, 35 Polyps, choanal, 66 formation of, 65 relation of, to sinus disease, 63 Posterior group of ethmoid cells, 311 of sinuses, 12 Postmortem examination of the accessory sinuses, 46 Pre-ethmoidal recess, 311 Preturbinal method of operating on the maxillary sinus, 187 Privat's syringe for subperiosteal injections, 183 Processus uncinatus of ethmoid bone, 7, Psychical disturbances, 71 Ptervgoid process, 11 Pus as a symptom of sinus disease, 60 in middle nasal passage, 74 in nasopharynx, 382 in olfactory fissure, 76 in superior nasal passage, 76 Pyocele, 61 Radical operation on the ethmoid cells, 356 on the frontal sinus, 286 on the maxillary sinus, 190 on the sphenoid sinus, 408 Recessus spheno-ethmoidalis, 309 Relation of floor of maxillary sinus to the teeth, 110 of frontal sinus to anterior ethmoid cells, 209 of sinuses to optic nerve, 92 to brain, 92 to orbital cavity, 92 Retrobulbar neuritis, 100, 399 Riedel's method of operation on the frontal

8

Rôle of the sinuses during respiration, 26 Röntgen rays as a means of diagnosis, 81 ethmoid sinus, 83

frontal sinus, 81

maxillary sinus, 83

sphenoid sinus, 84

sinus, 281

Scarlet fever as an actiological factor, 37 Schleich's anæsthesia in intranasal operations on the maxillary sinus, 194

429

Secretion in sinus disease, importance of,	Sphenoid sinusitis, histopathology of
53	acute, 379
purulent, in the nose, 60	of chronic, 380
Septa in the frontal sinus, 204, 205	intracranial complications, 390, 401
in the maxillary sinus, 110, 117	mental symptoms of chronic, 379
in the sphenoid sinus, 376	nasal symptoms of chronic, 382
Septum between frontal sinuses, 202	objective symptoms of, 383
between sphenoid sinuses, 374	ocular symptoms, 385
Sexual apparatus, 73	pathology of acute, 379
Sinuses, anterior (first series), 2	of chronic, 381
posterior (second series), 3	prognosis of chronic, 397
Sinusitis e sinuitide, 42	secretion in chronic, 384
Sore throat as a symptom, 68	symptoms of acute, 379
Sphenoid sinus, 369	of chronic, 381
absence of, 369	throat symptoms of chronic, 382, 385
anatomy of, 369	treatment of acute, 380
anomalies of, 375	of chronic, 402
anterior wall of, 370	use of Killian speculum in, 388 Spheno-ethmoidal cell, 376
arterial supply of, 378	empyema of, 397
capacity of, 369 catheterization of, 393, 403	recess, 309, 371
Jacob's method, 393	Spheno-palatine artery, 21
compared to cube, 370	Stone formation in maxillary sinus, 136
eularging ostium of, 404	Streptococci and staphylococci, 31
external wall, 374	Suction or negative pressure in sinus dis-
Grayson's operation, 393	ease, 84
Halle's operation, 413	Superior uasal passage, 12
indications for radical operation on,	turbinate, 309
406	lamella of, 309
inferior wall, 374	Suppuration in sinuses, ætiology of, 34
irrigation, of 403	bacteriology of, 28
Jansen's method, 414	diagnosis of anterior group, 73
mucosa of, 377	of posterior group, 76
mucocele of, 390	pathology of, 47
operation on, through maxillary	Supreme turbinate, 13
route, 414	Surgical anatomy of the lateral wall of the
ostium of, 371	nose, 119
diaphragmatic, 372	Symptoms of sinus inflammation, 54
over-reabsorption of, 367	Syphilis as a cansative factor, 39
pars ethmoidalis, 375	_
pars nasalis of, 371	T
posterior wall of, 372	Taptas's operation on the frontal sinus, 281
radical operation on, 408	Teeth in relation to floor of maxillary
after-treatment, 412	sinus, 109
relation to ethmoid capsule, 376 to optic nerve, 373	Tenderness over sinus as a symptom, 59
to pituitary body, 373	Thompson's nasal scissors, 233
septum of, 374	Thomson's modification of Good's opera-
absence of, 369	tion on the frontal sinus, 275
deviation of, 368, 374	Thrombosis of cavernous sinus, 400
sounding the, 391	mechanism of infection, 400
superior wall, 373	treatment, 402
veins of, 378	Tic douloureux, 57
sinusitis,	Transillumination as a means of diagnosis,
acute, 378	78
ætiology, acute, 378	in ethmoid cells, 339
chronie, 380	in frontal sinus, 252
ultimate condition of operated	in maxillary sinus, 140
sinus, 413	Traumatism as an ætiological factor, 41
cacosmia as a symptom of, 384	Treatment of sinus disease, 86
chronic, 380	acute, 86
complications of, 398	by vaccine therapy, 91
process of infection, 399	chronic, 90
diagnosis of acute, 379	ethmoidal, 327, 332, 349
of chronic, 387	frontal, 230, 232, 262
differential diagnosis, 394	maxillary, 167
headache in chronic, 383	sphenoidal, 380, 391, 402

430 INDEX

Trochlea, resection of, in operation on frontal sinus, 284
Tuberculosis, 39
Turbinates, inferior, 5
middle, 2, 12
superior, 12
supreme, 13

U

Uncinate process, 7, 120 cell in, 316 lamella of, 307 resection of, 266 V

Vaccine treatment of sinus disease, 91 Verkasung (metamorphosis of secretion into cheesy mass), 52, 134 Vertigo as a symptom, 70

II

Wagener's antrum punch, 182 Welhelmenski's trocar; 180

N

X-rays as a means of diagnosis, 81 maxillary sinus, 142









WV 340 S628c 1923

51630810R

310300201

NLM 05270028 d

NATIONAL LIBRARY OF MEDICINE